Case Report

Multiple and bilateral benign cystic teratomas of ovary with broad ligament leiomyoma: a case report

Choukimath S.M^{1*}, Ramalingappa C.A²

¹Sumukh Prayogalaya, Neeligin Road, New cotton market, Hubli-580029. ²Sushrut Multispeciality Hospital, Vidyanagar, Hubli, India.

*Corresponding author: choukimathsm@gmail.com

Received: 26.05.12; Accepted: 20.06.12

ABSTRACT

Background: Benign cystic teratoma is the most common tumor of ovary. Though bilateralism is seen in 10-15% of the cases, bilateral and multiple benign cystic teratomas are rare and very few cases have been reported in the literature. Aim: We present a case of bilateral and multiple benign cystic teratomas with a broad ligament leiomyoma. Case findings: A 38 -year- old female presented with lower abdominal pain of 5 months duration. Ultrasonography of abdomen showed bilateral multiple adnexal cystic masses with multiple hyper-echoic solid components. Laparoscopy was done. There were bilateral tumors, two on right side and three on left side. Posterior surface of the uterus showed a fibroid. Ovarian cystectomy and myomectomy was done under general anesthesia with preservation of both ovaries. Report of bilateral and multiple benign cystic teratomas with broad ligament fibroid was given. Conclusion: When teratomas are multiple and bilateral, recurrence in the form of a dermoid cyst (3%) or immature teratoma (2-2.6%) in the residual ipsilateral ovary is most frequent. Due to the rarity and increased recurrence rate, we are presenting this case.

Key words: Ovary, tumors, benign, cystic, teratoma, leiomyoma

INTRODUCTION

Tumors of the ovary are common form of neoplasm in women.^[1] World Health Organization's histological classification separates ovarian neoplasm according to the most probable tissue of origin, from one of the three ovarian components: surface epithelial tumors, sex cord stromal tumors and germ cell tumors.^[2] Among the three main groups, epithelial tumors are the most common comprising of 58% of the all ovarian tumors. Benign cystic teratoma, a germ cell tumor is the most common comprising of 32% of all ovarian tumors.^[3] Even though bilateralism is seen in 10-15% of the cases, bilateral and multiple ovarian benign cystic teratomas are rare. Very few cases are reported in the literature.^[4]

CASE REPORT

A 38 year old female had lower abdominal pain of 5 months duration. It was mild dull aching situated at

Int J Med Biomed Res 2012;1(2):158-160

lower abdomen. Also complained of epigastic pain, retrosternal burning sensation and nausea of 2 months duration. Aggravated during empty stomach and relieved after taking food. No radiation or referred pain. Not associated with vomiting, constipation or bleeding. Pre-operative antacid treatment relieved the epigastric pain. Clinical examination was normal. Routine investigations showed hemoglobin of 12.8 gm%, Total WBC count of 7,600/cmm, Differential count of neutrophils:68%, lymphocytes:29%,monocytes:02%, eosinophils:1%. ESR:22 mm/1st hour. HIV and HBsAg were negative.

Ultrasonography of abdomen showed bilateral multiple adnexal cystic masses with multiple hyperechoic solid components. Laparoscopic ovarian cystectomy and myomectomy was done under general anesthesia. There were bilateral tumors, two on right side and three on left side. Gross specimen showed multiple cystic gray white bits larger measuring 4x3x3 cms.

Cut section showed cysts filled with pultaceous material and hairs. There were Rokitansky protuberances. One of the nodules was fibroid measuring 3x2x1 cms. Cut section was gray white and firm with whorled areas [Figure 1]. Microscopy from all five cysts showed stratified squamous, columnar epithelium, sebaceous glands, fibrofatty tissue and cartilage [Figure 2]. Fibroid showed spindle cells arranged in interlacing bundles and fascicles. Report of bilateral and multiple benign cystic teratomas with broad ligament fibroid was given.



Figure 1: Gross appearance of five cystic gray brown, benign cystic teratomas and single gray white and firm, leiomyoma.

DISCUSSION

The word teratoma is derived from Greek 'teras' which means the 'Monster' coined by Virchow.^[5] Teratomas are classified into three groups as mature, immature and monodermal teratomas. Most of the teratomas have 46xx karyotype and thought to develop by parthenogenesis from a single haploid germ cell.^[6] Most of these tumors are found in the age group of 20-50 yrs.^[7] and 5-20% in postmenopausal women.^[8] They are cystic and rarely solid derived from one or more of the embryonic germ layers, ectoderm, endoderm and mesoderm. Mature cystic teratomas account for 27-44% of all the ovarian tumors and up to 58% of the

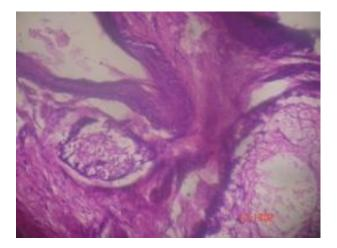

Figure 2: Microscopic picture showing stratified squamous epithelium, sebaceous glands and fibrofatty tissue.

benign tumors.^[9] Most of the cystic teratomas present with a mass, but at least 25% are discovered incidentally.^[10] Size of these tumors varies from 0.5-40 cms with smooth external surface and is filled with sebaceous material and hairs. A nodule composed of fat tissue with teeth and bone protrudes into the cyst and is called as Rokitansky protuberance. Recent WHO fascicle has described the following complications- torsion of the pedicle in 10-15 % of the cases, tumor rupture in 1% of cases, infection of the tumour in 1% of cases and hemolytic anemia in rare cases.^[2] The present case was presented with the lower abdominal pain. There were bilateral and multiple tumors, two on right side and three on left side. Posterior surface of the uterus showed a fibroid.

CONCLUSION

When the benign cystic teratomas are multiple and bilateral, recurrence in the form of a dermoid cyst (3%) or immature teratoma (2-2.6%) in the residual ipsilateral ovary are most frequent.^[11,12] Even though it is benign tumor, because of these complications close follow up of patients is required.

REFERENCES

1. Young RH, Clement PB, Suilly RE. The ovary. In: Sternberg S (Eds). Diagnostic surgical pathology. New York. Ravan press, 1994;pp 2195.

2. Fattaneh AT, Peter D. WHO classification of tumors of the breast and female genital organs. Lyon France.2002:114-115.

3. Russel P, Painter DM. The pathological assessment of ovarian neoplasms: The germ cell tumors. Pathology 1982;14:47-72.

4. Rakesh S, Satinder S, Chaitali M, Vimee B. Multiple and bilateral dermoids. Journal of Minimally Invasive Gynecology 2010;17:235-238.

5. Pantoja E, Noy MA, Axtmayer RW, Colon FE, Pelegrina I. Ovarian dermoids and their complications.

Comprehensive historical review. Obstet Gynecol Surv 1975;1:1-20.

6. Vortmeyer AO, Devouassoux-Shisheboran M, Li G. Microdissection based analysis of mature ovarian teratoma. Am J Pathol1999;154:987-991.

7. Ayhon A, Bukulmez O, Genc C. Mature cystic teratoma of the ovary: case series from one institute over 34 yrs.. Eur J Obstet Gynecol Reprod Biol 2000;88:153-157.

8. Wei F, Jiang Z. Yan C. Analysis of 20 mature ovarian cystic teratomas cases in postmenopausal women. Chin Med J(Engl).2001;114:137-138.

9. Koolings PP, Cambell K, Mishell DR, Grimes DA. Relative frequency of primary ovarian neoplasm; a 10 years review. Obset Gynecol 1989;74;921-926.

10. Comerci JT, Liccardi F, Berg PA, Gregori C, Breen JL. Mature cystic teratoma; a clinicopathological evaluation of 517 cases and review of literature. Obstet Gyneccol 1994;84:22-28.

11. Anteby EY, Ron M, Revel A, Shimonovitz S, Ariel I, Horwitz A. Germ cell tumors of ovary arising after dermoid cyst resection; a long term follow up study. Obstet Gyneccol 1994;83;605-608.

12. Yanai-Inbar I, Scully RE. Relation of ovarian dermoid cyst and immature teratomas; an analysis of 350 cases of immature teratoma and 10 cases of dermoid cyst with microscopic foci of immature tissue. Int J Gynecol Pathol 1987;6:203-21.



How to cite this article: Choukimath S.M, Ramalingappa C.A. Multiple and bilateral benign cystic teratomas of ovary with broad ligament leiomyoma: a case report. Int J Med Biomed Res 2012;1(2):158-160.

Conflict of Interest: None declared