Intubation without muscle relaxation for suspension laryngoscopy: A randomized, controlled study

L Pang¹, YY Zhuang^{1,2}, S Dong¹, HC Ma¹, HS Ma³, YF Wang⁴

Departments of Anesthesiology, ¹The First Hospital of Jilin University, Changchun, ²Tangdu Hospital, The Fourth Military Medical University, Xi'an, ³Dongying Peoples' Hospital, Dongying, ⁴Department of Gastroenterology, The Second Hospital of Jilin University, Changchun, China

Abstract

Objective and Aim: The objective of the following study is to examine the effectiveness and safety of suspension laryngoscopy under intubation with propofol and remifentanil alone for vocal fold nodule (VFN) excision.

Materials and Methods: A total of 40 patients were equally and randomly assigned to elective VFN excision using suspension laryngoscopy under intubation with propofol and remiferitanil alone (Group A) or with supplementary cisatracurium (Group B).

Results: Intubation time was significantly longer in Group A than in Group B (300.0 \pm 30.0 s vs. 265.2 \pm 38.7 s, P = 0.003). The two groups showed similar Cormack-Lehane classifications, intubation conditions and ease of suspension laryngoscopy. Both groups showed favorable cardiopulmonary safety profiles. Post-anesthesia recovery was significantly more rapid in Group A than in Group B, in terms of times to spontaneous breathing return (7.2 \pm 1.4 min vs. 10.9 \pm 1.6 min, P < 0.001), consciousness return (7.4 \pm 1.5 min vs. 12.3 \pm 1.8 min, P < 0.001), removal of tracheal intubation (8.1 \pm 1.5 min vs. 13.2 \pm 1.7 min, P < 0.001) and operating room discharge (12.7 \pm 1.4 min vs. 22.1 \pm 1.3 min, P < 0.001).

Conclusion: Use of propofol and remifentanil alone provides favorable intubation and anesthesia conditions for suspension laryngoscopic VFN excision and accelerates post-anesthesia recovery.

Key words: Endotracheal intubation, muscle relaxant, propofol, randomized controlled study, remifentanil, suspension laryngoscopy, vocal fold nodule

Date of Acceptance: 12-Nov-2013

Introduction

Vocal fold nodule (VFN) is a common laryngological condition that mainly occurs secondary to chronic abusive voice practice and inflammation.^[1] The most frequently reported chief complaint is hoarseness of speech, which rarely harms the patient's general well-being but impairs his/her activities of daily life, especially for professionals depending on voice and speech.^[2] The basic treatment for VFN consists of vocal training, speech therapy and, more importantly, vocal rest. Medical intervention is required in some cases, but the therapeutic effect is believed to be limited. In contrast, VFN excision, a minor

Address for correspondence: Dr. Yan-Fen Wang, Department of Gastroenterology, The Second Hospital of Jilin University, Changchun 130021, China. E-mail: polly_sd@sina.com laryngological procedure, achieves a definitive treatment outcome.^[3] Multiple laryngoscopic techniques, including direct, indirect, electronic and fiber-optic laryngoscopies, have been used for VFN excision in current practice.^[3] The selection of a specific laryngoscopic technique depends mainly on the location and pathology of the disease.^[3]

Suspension laryngoscopy is a laryngological technique that enables clear visualization of the laryngeal anatomy and precise excision of vocal fold lesions, especially refractory

Access this article online				
Quick Response Code:	Website: www.njcponline.com			
	DOI : 10.4103/1119-3077.134038			
	PMID: 24909469			

or recurrent VFNs.^[4] The incorporation of laser ablation in suspension laryngoscopy preserves the normal vocal fold mucosae and minimizes the risk of VFN recurrence.^[5] A review of the current literature regarding the laryngoscopic treatment of VFNs showed that suspension laryngoscopy is more effective and has a better safety profile than other laryngoscopic techniques.^[6]

Suspension laryngoscopy is inevitably subject to some technical problems, especially with respect to anesthesia management.^[7] VFN excision using suspension laryngoscopy is highly irritative, but can be completed within a short period of time.^[7] This short operative time requires rapid induction, maintenance and recovery of anesthesia, a challenge that anesthesiologists resolve by using superficial anesthesia or, more frequently, general anesthesia with rapid induction and intubation, which normally requires muscle relaxant supplementation.^[8] However, the use of neuromuscular blockers (NMBs) is risky in patients undergoing suspension laryngoscopy due to the limited time period available for anesthesia management. Recovery from muscle relaxation also prolongs anesthesia and operating turnover times.

Intubation without muscle relaxation (IWMR) has been developed in current adult and pediatric practice.^[9] The administration of a combined regimen of propofol, a short-acting intravenous hypnotic agent and remifentanil, a potent ultra-short-acting synthetic opioid analgesic, has been recommended for patients scheduled for brief operations under IWMR.^[10] This combined anesthetic modality offers a favorable condition for intubation and laryngoscopic procedures.^[10,11] Recent studies have also shown that the combined modality is associated with a better cardiopulmonary safety profile than the administration of propofol or remifentanil alone.^[10,11] However, a knowledge gap exists in the current literature regarding the safety and effectiveness of IWMR for VFN excision using suspension laryngoscopy. We thus investigated the anesthetic effectiveness and safety of IWMR in patients with VFNs undergoing suspension larvngoscopic excision in a patient-blinded, randomized, controlled study.

Materials and Methods

Patient enrollment and assignment

This study protocol was approved by the institutional review board at the First Hospital of Jilin University and was performed in accordance with the Declaration of Helsinki. Patients with VFNs were prospectively and consecutively enrolled at the First Hospital of Jilin University between July 2010 and January 2011. All subjects provided voluntary written informed consent prior to enrollment. The inclusion criteria were: Age 18-65 years, body mass index (BMI) of 18.5-25 kg/m², Class I or II physical status according to the

American Society of Anesthesiologists (ASA), Mallampati class (a measure predicting the ease of intubation) I or II,^[12] and scheduling for elective suspension laryngoscopic excision under IWMR. The exclusion criteria were: A medical history of myopathy; a known history of allergy to propofol and/or remifentanil or drug abuse; and/or a previous history of upper respiratory tract infection within 3 weeks of enrollment, gastrointestinal reflux, intracranial pathology, suspected difficult airway, or serious cardiopulmonary or hepatorenal insufficiency.

A computer-generated random number table was used to randomly and equally assign subjects to IWMR with propofol/remifentanil alone (Group A) or tracheal intubation with propofol/remifentanil and additional cisatracurium (Group B). All operations were performed by an assigned team of head and neck surgeons assisted by resident surgeons, anesthesiologists, surgical nurses, clinical pathologists and research nurses. Patients were blinded to the treatment assignment throughout the study.

Anesthetic technique

All patients were premedicated with 0.5 mg intramuscular atropine sulfate (Harvest Pharmaceutical Co., Ltd, Shanghai, China) 30 min prior to the operation. Intravenous access was established and an automated non-invasive monitoring system (Philips Medical Systems, Herrsching, Germany) equipped with an electrocardiograph, automatic cuff inflation/deflation sphygmomanometer and pulse oximeter was used to continuously measure the patient's heart rate (HR), mean arterial pressure (MAP) and blood oxygen saturation (SpO₂). Midazolam (0.03 mg/kg; Nhwa Pharmaceutical Co., Ltd., Xuzhou, China) was administered for the induction of anesthesia, followed by a target-controlled infusion (TCI) of $3.0 \,\mu g/mL$ propofol (AstraZeneca UK Limited, London, UK) and 5.0 ng/mL remifentanil hydrochloride (Humanwell Pharmaceutical Co., Ltd., Yichang, China) using a TCI syringe pump system (SLGO Medical Technology Co., Ltd., Beijing, China). Patients in Group A were medicated with normal saline as placebo (Kelun Pharmaceutical Co., Ltd., Chengdu, China) and those in Group B with 0.1 mg/kg cisatracurium besilate (Hengrui Pharmaceutical Co., Ltd., Lianyungang, China), in accordance with the treatment assignment. Prior to intubation, patients received superficial anesthesia with 10 mg/mL tetracaine (Jiuxu Pharmaceutical Co., Ltd., Jinhua, China). An independent anesthetist performed tracheal intubation within 5 min of superficial anesthesia for patients in Group A or at the time of the first twitch response (T₁) maximum depression rate <5%for patients in Group B. An automatic neuromuscular conductivity monitor (Axon Systems Ltd., Inning, Germany) was used to determine the level of muscle relaxation. The TCI of propofol and remifentanil was adjusted according to HR and MAP monitoring during suspension laryngoscopy, whereas intravenous remifentanil was uptitrated by 1 ng/mL, but no more than 2 ng/mL. Supplementary $1 \times ED_{95}$ cisatracurium besilate was given if the T₁ maximum depression rate was>10%.

Post-anesthesia management

Following VFN excision, the intravenous medication was withdrawn immediately in patients in Group A. For patients in Group B, intravenous propofol and remifentanil were downtitrated to 2 μ g/mL and 2 ng/mL, respectively; the intravenous medication was withdrawn and residual muscle relaxants were antagonized using intravenous neostigmine (Ange Pharmaceutical Co. Ltd, Huai'an, China) when the train-of-four (TOF) response manifested as one or two twitches. Tracheal intubation was removed when the patient exhibited normal swallowing and coughing reflexes, voluntary eye opening in response to vocal stimulation, tidal volume >5 mL/kg and a respiratory rate of 10-20 breaths/min. The patient was discharged from the operating room (OR) when he or she showed normal vital signs and respiration and coughing reflexes, remained alert and oriented and maintained an $SpO_2 > 94\%$ while breathing air for 3 min consecutively. In addition, patients in Group B were required to have a TOF ratio >0.9, which was depressed following TOF peripheral nerve stimulation.

Outcome measures

The primary outcome measures were post-anesthesia recovery times, including the times from induction to spontaneous breathing return, consciousness return, removal of tracheal intubation and OR discharge. The secondary outcome measures included HR and MAP prior to (T_0) and following (T_1) induction, as well as at the times of intubation (T_2) , laryngoscope insertion (T_3) and withdrawal (T_{4}) , tracheal extubation (T_{5}) and OR discharge (T_6) . Other secondary measures included intubation time from induction to the completion of intubation; operative time; Cormack-Lehane classification,^[13] which describes the laryngeal view on laryngoscopy; and overall intubation condition assessment,^[14] number of intubation attempts, ease of suspension laryngoscopy^[15] and Observer's Assessment of Alertness/Sedation (OAA/S) Scale^[16] scores at T_5 and T_6 .

Statistical analysis

The SPSS 13.0 software package (SPSS Inc., Chicago, IL, USA) was used for statistical analysis. All continuous data are expressed as means \pm standard deviations and differences in means were analyzed using Student's *t*-test for two independent samples or one-way analysis of variance for multiple independent samples. All categorical data are expressed as *n* (%) and intergroup differences were examined using Fisher's exact probability test. For two-tailed tests, a *P* value was considered to be statistically significant if <0.05.

Results

A total of 40 patients with VFNs, consisting of 17 males and 23 females, were included in this study and equally assigned to the two treatment arms. The patients' demographic data are shown in Table 1. The two groups were comparable in terms of age, sex, height, weight, BMI and ASA classification (P > 0.05).

Intubation conditions are shown in Table 2. Laryngoscope introduction and endotracheal intubation were completed successfully completed in a single attempt in all patients. Visualization of the vocal cord was determined to be very satisfactory and satisfactory in 80% (32/40) and 20% (8/40) of patients, respectively. Intubation time was significantly longer in Group A than in Group B (300.0 \pm 30.0 s vs. 265.2 \pm 38.7 s, P = 0.003), whereas overall operative

Table 1: Demographic data of patients $(n=40)$			
scheduled for elective suspension laryngoscopic			
excision of vocal fold nodules			

Group A (n=20)	Group B (n=20)	P value
43.3±6.7	45.2±7.4	0.399
11/9	6/14	0.200
166.6±5.6	164.0 ± 6.2	0.177
64.6±7.9	63.8±9.5	0.759
23.3 ± 3.1	23.7±2.8	0.739
12 (60.0)	10 (50.0)	0.751
8 (40.0)	10 (50.0)	
	(n=20) 43.3±6.7 11/9 166.6±5.6 64.6±7.9 23.3±3.1 12 (60.0) 8 (40.0)	(n=20) $(n=20)$ 43.3±6.7 45.2±7.4 11/9 6/14 166.6±5.6 164.0±6.2 64.6±7.9 63.8±9.5 23.3±3.1 23.7±2.8 12 (60.0) 10 (50.0)

Group A=Patients undergoing intubation with propofol/remifentanil but without muscle relaxants, Group B=Patients undergoing intubation with propofol/remifentanil and additional cisatracurium, ASA=American Society of Anesthesiologists

Table 2: Intubation conditions and ease of suspensionlaryngoscopy without and with muscle relaxants						
Parameters	Group A (n=20)	Group B (<i>n</i> =20)	P value			
Intubation time, s	300.0±30.0	265.2±38.7	0.003			
Operative time, min	7.2 ± 2.5	6.8±7.2	0.589			
Cormack-Lehane classification, <i>n</i> (%)						
Class 1	15 (75.0)	16 (80.0)	0.705			
Class 2	5 (25.0)	4 (20.0)				
Overall intubation condition, <i>n</i> (%)						
Excellent	17 (85.0)	20 (100.0)	0.072			
Good	3 (15.0)	0 (0.0)				
Ease of suspension laryngoscopy, n (%)						
Very satisfactory	16 (80.0)	17 (85.0)	0.677			
Satisfactory	4 (20.0)	3 (15.0)				

Group A=Patients undergoing intubation with propofol/remifentanil but without muscle relaxants, Group B=Patients undergoing intubation with propofol/remifentanil and additional cisatracurium

time (interval between laryngoscope introduction and completion of suspension laryngoscopy) was comparable between groups (7.2 \pm 2.5 min vs. 6.8 \pm 7.2 min, P = 0.589). Groups A and B also exhibited similar Cormack-Lehane classifications (Class 1, 75.0% vs. 80.0%; Class 2, 25.0% vs. 20.0%; P = 0.705). Intubation conditions were excellent in nearly all patients, except in 3 patients in Group A with good intubation conditions (excellent, 85.0% vs. 100.0%; good, 15.0% vs. 0.0%; P = 0.702). In addition, surgeon-assessed ease of suspension laryngoscopy was comparable between groups (very satisfactory, 80.0% vs. 85.0%; satisfactory, 20.0% vs. 15.0%; P = 0.677). No laryngeal spasm occurred in any patient.

Peri-anesthesia hemodynamic changes are plotted in Figure 1. No significant difference in HR was found between groups at any timepoint (P > 0.05). Moreover, the two groups showed comparable MAPs at all timepoints (all P > 0.05), except at the time of extubation (T_5), when MAP was significantly lower in Group A than in Group B (94.7 ± 3.8 mmHg vs. 99.6 ± 9.0 mmHg, P = 0.031). In Group A, HRs were stable compared with baseline (T_0) values at all timepoints, except for a significantly lower HR at T_1 (67.5 ± 6.4 bpm vs. 76.2 ± 5.8 bpm, P < 0.001); however, MAPs were significantly lower than baseline at most timepoints following induction (T_1 – T_4 , T_6 ; all P < 0.05), except at T_5 (94.7 ± 3.8 mmHg vs. 96.1 ± 8.3 mmHg, P = 0.497).

Table 3: Post-anesthesia recovery times and OAA/S scores (mean \pm SD) of patients (n=40) undergoing suspension laryngoscopic excision of vocal fold nodules

Parameters	Group A (n=20)	Group B (n=20)	P value
Time to (min)			
Spontaneous breathing return	7.2 ± 1.4	10.9±1.6	< 0.001
Consciousness return	7.4±1.5	12.3±1.8	< 0.001
Extubation	8.1±1.5	13.2 ± 1.7	< 0.001
Operating room discharge	12.7 ± 1.4	22.1±1.3	< 0.001
OAA/S score at			
Extubation	4.4 ± 0.8	4.5 ± 0.8	0.836
Operating room discharge	4.8±0.4	4.8±0.4	0.714

 $\mathsf{OAA/S}{=}\mathsf{Observer's}$ assessment of alertness/sedation scale, $\mathsf{SD}{=}\mathsf{Standard}$ deviation

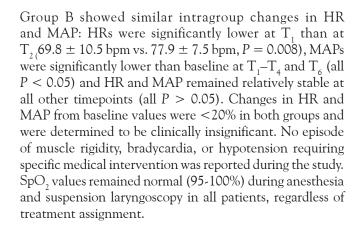

Post-anesthesia recovery times are shown in Table 3. Post-anesthesia recovery was significantly more rapid in Group A than in Group B in terms of times to spontaneous breathing return (7.2 \pm 1.4 min vs. 10.9 \pm 1.6 min, P < 0.001), consciousness return (7.4 \pm 1.5 min vs. 12.3 \pm 1.8 min, P < 0.001), removal of tracheal intubation (8.1 \pm 1.5 min vs. 13.2 \pm 1.7 min, P < 0.001) and OR discharge (12.7 \pm 1.4 min vs. 22.1 \pm 1.3 min, P < 0.001). However, OAA/S scores were comparable between groups at T_5 (4.4 \pm 0.8 vs. 4.5 \pm 0.8, P = 0.836) and T_6 (4.8 \pm 0.4 vs. 4.8 \pm 0.4, P = 0.714).

Discussion

Suspension laryngoscopy normally offers an excellent view of the laryngeal anatomy, but requires delicate peri-anesthesia management in current practice.^[7] Non-depolarizing NMBs are used adjunctively in general anesthesia to facilitate endotracheal intubation and to maintain skeletal muscle relaxation in laryngeal intervention. The most serious safety concerns regarding the use of NMBs in endotracheal intubation and general anesthesia for suspension laryngoscopy are delayed breathing recovery and respiratory impairment following extubation due to residual NMBs.^[17] The TOF response is commonly used for NMB monitoring, which requires the use of a delicate NMB monitoring system.^[18] Recovery from NMBs prolongs the anesthesia time and increases medical cost, especially for a minor laryngeal operation such as suspension

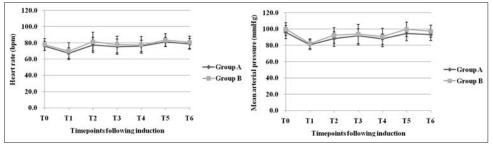

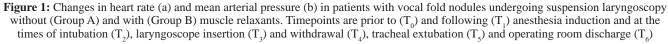

laryngoscopy. Thus, the proper use of NMBs plays a critical role in the effectiveness and safety of VFN excision using suspension laryngoscopy. Multiple modified IWMR regimens have been proposed for laryngoscopic surgery.^[10,11] Our primary study finding was that endotracheal intubation with propofol and remifentanil alone yielded favorable anesthesia and surgical outcomes, comparable with those achieved with NMB supplementation, in patients undergoing suspension laryngoscopic VFN excision. In addition, this anesthetic technique significantly shortened the post-anesthesia recovery time.

The use of NMBs is believed to reduce the time required for endotracheal intubation, but the difference is only 35 s and is not clinically significant. Moreover, the number and success rate of intubation attempts are similar between patients undergoing IWMR and those receiving NMBs. The absence of NMBs does not impair the endoscopic view of the larvngeal structures, clear visualization of which is essential for definitive and safe VFN excision using suspension laryngoscopy. Precise excision also minimizes the risks of iatrogenic injury and disease recurrence. The intubation condition is known to be closely associated with the depth of anesthesia at the time of intubation.^[19] Although the intubation conditions are excellent in a smaller percentage of patients undergoing IWMR with propofol and remifentanil alone, this situation does not increase the difficulty of intubation in terms of the clinical outcome. From the point of view of otorhinolaryngologists, IWMR with propofol and remifentanil alone also facilitates the performance of suspension laryngoscopy. Patients remain well sedated and the vocal folds remain static, although suspension laryngoscopy without the use of NMBs can be stressful. Choking occurs frequently during IWMR,^[20] but this adverse event can be prevented by administering superficial tetracaine prior to the procedure. Only four of our patients experienced mild choking during IWMR, probably due to an incomplete superficial blockade, whereas no limb or vocal fold movement was observed.

The primary safety concerns in the use of a combined regimen of propofol and remifentanil are sympathetic nervous system hypotonia, respiratory depression and muscle rigidity.^[21] However, our hemodynamic data demonstrate that IWMR with propofol and remifentanil alone provided favorable hemodynamic stability, similar to that achieved with NMB supplementation. The risk of adverse effects depends primarily on the dose and infusion rate of propofol and remifentanil.^[22] We used optimal doses of 3.0 µg/mL propofol and 5.0 ng/mL remifentanil by TCI in this study, as recommended by previous reports for adult patients.^[23] This combined anesthetic modality maintained an adequate depth of anesthesia, with hemodynamic changes remaining within 20% of baseline values following intubation with and without NMBs. However, the absence of NMBs in patients undergoing IWMR can maximize the safety of the combined propofol and remifentanil modality because NMBs such as cisatracurium can multiply the adverse effects of the two drugs, such as hypotension, respiratory depression and histamine release, although these effects have been rarely reported.^[22]

The most striking benefit of IWMR compared with intubation with NMBs for patients undergoing suspension laryngoscopic excision is the significant acceleration of post-anesthesia recovery, due primarily to rapid muscle tone recovery. This favorable effect further shortens the times required for consciousness return, tracheal extubation and OR discharge. No muscle relaxant antagonist administration is required in patients undergoing IWMR. This technique is expected to reduce patients' physical and psychological stress, as well as medical costs related to general anesthesia with intubation.

We acknowledge that this study had some limitations. Firstly, the sample size was relatively small; the study included only 40 patients with VFNs who were scheduled for suspension laryngoscopic excision. Secondly, the investigators were not blinded to the treatment assignment, as required by the institutional protocol due to safety concerns regarding NMB use; thus, the study data were likely confounded by the investigators' bias. Thirdly, we were unable to stratify our patients according to the complexity of VFN excision due to the small sample size. As the great majority of our patients did not have complex vocal fold disease, it remains unknown whether IWMR with propofol and remifentanil alone can be attempted in patients with VFNs requiring longer intubation due to complex laryngeal conditions. Fourthly, the eligibility criteria for intubation, extubation and OR discharge were mainly based on predefined TOF ratio cutoffs, whereas the TOF ratio is known to be highly variable among individuals and not always accurately predictive of NMB residual.

Conclusion

The combined regimen of propofol and remifentanil provides favorable intubation and anesthesia conditions for subsequent suspension laryngoscopic VFN excision, similar to the modality with NMB supplementation. The two anesthetic techniques exhibited good cardiopulmonary safety profiles, but IWMR with propofol and remifentanil alone significantly shortened post-anesthesia recovery times from induction to extubation and OR discharge. Large-scale, double-blind, randomized, controlled trials are required to further validate the benefits of IWMR with propofol and remifentanil alone in patients with VFNs undergoing suspension laryngoscopic excision.

Acknowledgement

We thank Medjaden Bioscience Limited for assisting in the preparation of this manuscript.

References

- Wallis L, Jackson-Menaldi C, Holland W, Giraldo A.Vocal fold nodule vs. vocal fold polyp: Answer from surgical pathologist and voice pathologist point of view. J Voice 2004;18:125-9.
- Petrović-Lazić M, Babac S, Vuković M, Kosanović R, Ivanković Z. Acoustic voice analysis of patients with vocal fold polyp. J Voice 2011;25:94-7.
- 3. Altman KW.Vocal fold masses. Otolaryngol Clin North Am 2007;40:1091-108, viii.
- Rosen CA, Andrade Filho PA, Scheffel L, Buckmire R. Oropharyngeal complications of suspension laryngoscopy: A prospective study. Laryngoscope 2005;115:1681-4.
- Hochman II, Zeitels SM. Phonomicrosurgical management of vocal fold polyps: The subepithelial microflap resection technique. J Voice 2000;14:112-8.
- Zeitels SM, Burns JA, Dailey SH. Suspension laryngoscopy revisited. Ann Otol Rhinol Laryngol 2004;113:16-22.
- Bo L, Wang B, Shu SY. Anesthesia management in pediatric patients with laryngeal papillomatosis undergoing suspension laryngoscopic surgery and a review of the literature. Int J Pediatr Otorhinolaryngol 2011;75:1442-5.
- Tang F, Li SQ, Chen LH, Miao CH. The comparison of various ventilation modes and the association of risk factors with CO₂ retention during suspension laryngoscopy. Laryngoscope 2011;121:503-8.
- Erhan E, Ugur G, Alper I, Gunusen I, Ozyar B. Tracheal intubation without muscle relaxants: Remifentanil or alfentanil in combination with propofol. Eur J Anaesthesiol 2003;20:37-43.
- Trabold F, Casetta M, Duranteau J, Albaladejo P, Mazoit JX, Samii K, et al. Propofol and remifentanil for intubation without muscle relaxant: The effect of the order of injection. Acta Anaesthesiol Scand 2004;48:35-9.
- Begec Z, Demirbilek S, Ozturk E, Erdil F, Ersoy MO. Remifentanil and propofol for tracheal intubation without muscle relaxant in children: The effects of ketamine. Eur J Anaesthesiol 2009;26:213-7.
- Hegde HV, Prasad KC, Bhat MT, Hegde JS, Santhosh Mysore Cb, YaliwalVG, et al. Airway difficulty in Mallampati 'class zero' patients: A prospective double-blind observational study. Eur J Anaesthesiol 2012;29:338-42.
- Krage R, van Rijn C, van Groeningen D, Loer SA, Schwarte LA, Schober P. Cormack-Lehane classification revisited. Br J Anaesth 2010;105:220-7.
- Helbo-Hansen S, Ravlo O, Trap-Andersen S. The influence of alfentanil on the intubating conditions after priming with vecuronium. Acta Anaesthesiol Scand

1988;32:41-4.

- Mendes Neto JA, Pinna BR, Caporrino Neto J, Pedroso JE. Comparison between telelaryngoscopy and suspension laryngoscopy in the diagnosis of benign vocal fold lesions. Braz J Otorhinolaryngol 2008;74:869-75.
- Chernik DA, Gillings D, Laine H, Hendler J, Silver JM, Davidson AB, et al. Validity and reliability of the Observer's Assessment of Alertness/Sedation Scale: Study with intravenous midazolam. J Clin Psychopharmacol 1990;10:244-51.
- Bissinger U, Schimek F, Lenz G. Postoperative residual paralysis and respiratory status: A comparative study of pancuronium and vecuronium. Physiol Res 2000;49:455-62.
- Kopman AF, Yee PS, Neuman GG. Relationship of the train-of-four fade ratio to clinical signs and symptoms of residual paralysis in awake volunteers. Anesthesiology 1997;86:765-71.
- Lien CA. Development and potential clinical impairment of ultra-short-acting neuromuscular blocking agents. Br J Anaesth 2011;107 Suppl 1:i60-71.
- 20. Baillard C, Adnet F, Borron SW, Racine SX, Ait Kaci F, Fournier JL, et al. Tracheal intubation in routine practice with and without muscular relaxation: An observational study. Eur J Anaesthesiol 2005;22:672-7.
- Wei LX, Deng XM, Wang L, Sui JH, Zhang YM, Tong SY, *et al.* Induction of tracheal intubation without muscle relaxant by target controlled infusion of propofol combined with remifentanil in children. Zhongguo Yi Xue Ke Xue Yuan Xue Bao 2011;33:440-4.
- Blair JM, Hill DA, Wilson CM, Fee JP. Assessment of tracheal intubation in children after induction with propofol and different doses of remifentanil. Anaesthesia 2004;59:27-33.
- Kim WJ, Choi SS, Kim DH, Seo HJ, Suk EH, Ku SW, et al. The effects of sevoflurane with propofol and remifentanil on tracheal intubation conditions without neuromuscular blocking agents. Korean J Anesthesiol 2010;59:87-91.

How to cite this article: Pang L, Zhuang YY, Dong S, Ma HC, Ma HS, Wang YF. Intubation without muscle relaxation for suspension laryngoscopy: A randomized, controlled study. Niger J Clin Pract 2014;17:456-61.

Source of Support: This work was supported by Jilin Provincial Department of Science and Technology under the International Collaborative Initiative (#20110759), **Conflict of Interest:** None declared.