The use of special stains in liver biopsy interpretation: Implications for the management of liver disease in Nigeria

N Orah, O Rotimi¹, FB Abdulkareem

Department of Anatomic and Molecular Pathology, Lagos University Teaching Hospital, Ikeja, Lagos, Nigeria, ¹Department of Histopathology, St James's University Hospital, Leeds, UK

Abstract

Context: The evaluation of a liver biopsy requires the use of stains other than routine hematoxylin and eosin (H and E) to highlight many important features.

Aims: Most Nigerian Histopathology Departments do not routinely perform special stains (personal communication by authors). This study aims to re-evaluate a set of liver biopsies which has been diagnosed solely on H and E stains by performing a standard set of special stains on them.

Settings and Design: This is a retrospective analysis.

Materials and Methods: The formalin fixed paraffin embedded blocks of liver biopsies reported in two histopathology laboratories between 2008 and 2013 were retrieved. These were stained with H and E and the following standard special stains for liver tissue histology – Perl's Prussian blue, reticulin, Sirius red, Shikata orcein, and periodic acid-Schiff with diastase. The stained slides were re-analyzed.

Statistical Analysis Used: No formal statistical analysis was performed, but results are summarized and tabulated by summary statistics, where appropriate.

Results: Seventy-four liver biopsy paraffin blocks were received in the laboratories. Fifty-three (71.6%) were suitable for analysis out of which 51 (68.9%) had their clinical details retrievable. In 29 cases (56.9%), Perl's stain was positive for iron pigment within the hepatocytes with 17 (58.6%) of these being Grade 1, 7 (24.1%) Grade 2, and 5 (17.2%) Grade 3. Shikata orcein revealed hepatitis B viral surface antigen in 15 (29.4%) of the cases while copper-associated protein was demonstrable in 6 (11.8%) of the cases. The discovery of stainable iron implies some degree of disturbance of iron metabolism, and a Grade 3 stainable iron requires investigation for genetic hemochromatosis. The demonstration of copper-associated proteins suggests biliary disease in a noncirrhotic liver which also requires further investigation. **Conclusion:** This study confirms the need to routinely perform special stains in reporting liver biopsies to fully investigate and manage patients and their relatives.

Key words: Biliary disease, iron overload, liver biopsy, special stains

Date of Acceptance: 03-Dec-2015

Address for correspondence: Dr. O Rotimi, Department of Histopathology, St James's University Hospital, Leeds, UK. E-mail: olorunda.rotimi@nhs.net

Access this article online				
Quick Response Code:	Website: www.njcponline.com			
	DOI : 10.4103/1119-3077.183309			
	PMID: 27251972			

This is an open access article distributed under the terms of the Creative Commons Attribution-NonCommercial-ShareAlike 3.0 License, which allows others to remix, tweak, and build upon the work non-commercially, as long as the author is credited and the new creations are licensed under the identical terms.

For reprints contact: reprints@medknow.com

How to cite this article: Orah N, Rotimi O, Abdulkareem FB. The use of special stains in liver biopsy interpretation: Implications for the management of liver disease in Nigeria. Niger J Clin Pract 2016;19:523-9.

Introduction

Ever since Erlich performed the first liver aspirate in 1883 and the first percutaneous liver biopsy was performed in the 1920s, liver biopsy has become established as the gold standard for the diagnosis and staging of liver diseases.^[1]

Previous studies from Nigeria show that the most common histologic diagnoses of biopsies from patients with chronic liver disease are mainly chronic hepatitis, hepatocellular carcinoma (HCC), cirrhosis, and metastatic carcinoma with varying proportions from hospital to hospital.^[2] Alcoholic liver disease and nonalcoholic fatty liver disease are quite rarely reported in the studies.^[2]

Liver biopsies are useful in diagnosing the disease, determining the severity of disease and the suitability of patients for treatment. The severity of hepatitis and cirrhosis is determined based on the degree of inflammation, and fibrosis present in the specimen.

The evaluation of a liver biopsy requires the use of stains other than routine hematoxylin and eosin (H and E) to highlight the architecture, degree of fibrosis, and some important features including viral inclusions and pigments. The role of special stains, such as periodic acid-Schiff with diastase (PASD), Perl's Prussian blue, Shikata orcein, reticulin and Sirius red/trichrome stains, in evaluating liver biopsies is crucial and cannot be over-emphasized. It is even recommended that these stains should be re-classified as "routine" and not "special" since they are essential for liver biopsy interpretation.^[3] Inter- and intra-observer variability in the H and E assessment of fibrosis in liver biopsies is another good reason for the use of a collagen stain such as Sirius red or trichrome in reporting biopsies.^[4]

In most Departments of Histopathology in Nigeria, these stains are not routinely performed on liver biopsies (personal communication by authors), and diagnosis is made purely based on the H and E. This study aims to re-evaluate a set of liver biopsies which has been diagnosed solely on H and E stains by performing a standard set of special stains on them and see if there are any differences in the diagnoses.

Materials and Methods

The formalin fixed paraffin embedded (FFPE) blocks of liver biopsies reported in two large histopathology laboratories in Lagos between 2008 and 2013 were retrieved. These have been reported by many different pathologists using H and E staining only and various grading and staging systems for chronic hepatitis including Scheuer, Metavir, and Ishak had been used. Fresh histology slides were made and stained with H and E and with the following special stains: PASD, Shikata orcein, reticulin, Perl's Prussian blue, and Sirius red. The slides were then re-examined by two pathologists who were blinded to the original diagnoses and clinical details of each patient to avoid bias. Comparisons were then made between the original H and E diagnosis, and the diagnosis reached after examination with special stains. Staging and grading of fibrosis and inflammation were done with the Ishak scoring system.

Exempted from the study were slides with too little tissue left in the paraffin blocks. Biopsies with <6 portal tracts were considered inadequate but reported on in the presence of significant findings. In assessing the number of portal tracts, we counted them on H and E and then used PASD stain to corroborate the count. The UK Royal College of Pathologists (RCPath) guidelines suggests a minimum of six portal tracts and a length of 1 cm per biopsy.^[5]

The "special" stains that were used in this study and their purposes are as follows:

- Sirius red: It helps in staging fibrosis by staining collagen fibers red. Sirius red stains type 1 and 3 collagen found in the portal tract and can be used to correlate portal tract count done on H and E. It has also been found to be more useful than trichrome in computer-assisted fibrosis imaging techniques and correlates better with serum markers of fibrosis.^[4,6] It also stains bile green and amyloid protein red
- Shikata orcein: This demonstrates hepatitis B surface antigen (HBsAg) inclusions and copper-associated protein within hepatocytes. It can also be used to date fibrosis based on the presence of elastic fibers which are laid down in old fibrous tissue
- PASD: This demonstrates α -1-antitrypsin globules within the hepatocytes and ceroid bodies (residual bodies) within Kupffer cells. It also outlines the basement membranes of biliary ducts
- Perl's Prussian blue stain: This identifies in ferric iron (Fe) pigment. In our study, the iron deposits in hepatocytes were graded from grades 0 to 4 in increasing order of severity with 0 being absent and 4 representing intensely clumped iron within the cells. Where possible, iron found predominantly in Kupffer cells was differentiated from that predominantly within the hepatocytes
- Reticulin: This stains the normal reticulin framework of the liver and, therefore, highlights areas of reticulin collapse and reticulin deficiency.

Results

Seventy-four liver biopsy paraffin blocks were received in the laboratories between January 2008 and December 2013. Fifty-three paraffin blocks (71.6%) were suitable for analysis out of which, only 51 (68.9%) had their clinical details retrievable.

The ages of the patients ranged from 33 days to 75 years with an average age of 59 years. There were 41 males (80.4%) and 10 females (19.6%). Of the 51 cases analyzed, 30 were judged to be adequate with six or more portal tracts. Twenty-one had fewer portal tracts and were potentially inadequate for re-analysis; however, in nine of these, there were significant findings worth commenting upon.

Table 1 shows a summary of the diagnoses made before and after special stains were used.

Table 1: Summary of diagnosis before and after								
special stains								
Diagnosis after special stains	n (%)	Initial diagnosis	n (%)					
Chronic (viral) hepatitis	27 (53)	Chronic (viral) hepatitis	34 (66.7)					
Cirrhosis	6 (11.8)	Cirrhosis	5 (9.8)					
Malignant	3 (5.9)	Malignant	3 (5.9)					
Suspected hydatid disease	2 (3.9)	Reactive	2 (3.9)					
Extramedullary hematopoiesis	2 (3.9)	Sickler with acute liver cell injury and sinusoidal congestion	1 (2)					
Clinicopathological correlation required	2 (3.9)	Fatty change	1 (2)					
Vascular etiology	2 (3.9)	Sinusoidal lymphocytosis	1 (2)					
Normal	1 (2)	Normal	1 (2)					
Primary sclerosing cholangitis	1 (2)	Sclerosing cholangitis	1 (2)					
Inadequate	10 (19.6)	Biliary atresia	1 (2)					
Note that there may be overlapping diagnoses								

The age and sex of eight selected cases with significant discrepancies between the original and reviewed diagnoses and the clinical information provided on the request cards are displayed in Table 2.

The use of special stains also revealed important results including pigments and viral inclusions that were not part of the original H and E diagnoses. In 29 cases (56.9%), Perl's stain was positive for iron pigment predominantly in the hepatocytes with 17 (58.6%) being Grade 1, 7 (24.1%) Grade 2, and 5 (17.2%) Grade 3. In four cases, the iron pigments were predominantly in Kupffer cells.

Shikata orcein revealed HBsAg in 15 (29.4%) of the cases while copper-associated proteins were positive in 6 (11.8%)

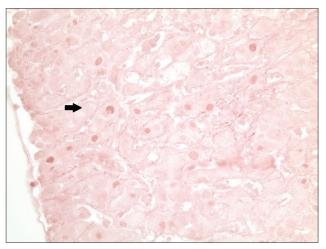

Figure 1: Positive Shikata stain for hepatitis B surface antigen (Shikata, ×200)

Age	Sex	Clinical hx	Original diagnosis	Reviewed diagnosis
48	Male	НСС	Mild chronic hepatitis, inactive	Suspicious for extramedullary hematopoiesis, Suspicious for sepsis
			Iron in Kupffer cells	
75 Male	Male	Suspicious for PLCC, hepatic mass and CT-scan	Normal	Inadequate biopsy. Suspicious for peliosis hepatis
	features of HCC		Grade 3 iron	
34	Male	Chronic HBV infection with intrahepatic mass lesion seen on ultrasound*	Chronic hepatitis with moderate necroinflammation, moderate fibrosis (G2S2) probably due to HCV infection	Chronic HBV hepatitis with significant necroinflammation and fibrosis (G6S5), Grade 2 iron. Active steatohepatitis
25	Male	Chronic HBV infection with elevated liver enzymes	Chronic hepatitis with Scheuer grade 1/4 and stage 1/4	Normal biopsy
41	Male	Infiltrative liver disease unknown cause	Fatty change	Zone 3 vascular pathology (veno-occlusive disease). Suspicious for heart failure. Grade 1 iron
35	Female	HBV, elevated LFTs	Reactive	chronic hepatitis G2S0, Grade 1 iron
36	Male	Chronic HBV infection with	Chronic hepatitis with moderate	Suspicious for hydatid cyst
		high viremia and minimally elevated LFT	necroinflammation and portal-portal fibrosis (scheuer activity grade 3/4 and stage 2/4)	B11/634
47	Female	Chronic disease with severe anemia of 5 months	Chronic hepatitis, mild necroinflammation, minimal fibrosis	Extramedullary hematopoiesis. Iron in Kupffer cells

HBV=Hepatitis B virus; LFT=Liver function test; HCC=Hepatocellular carcinoma; CT=Computed tomography; PLCC=Primary liver cell carcinoma

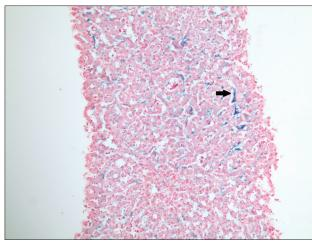

Figure 2: Same sample as A, arrow shows positive Perl reaction within the Kupffer cells. (Perls, ×100)

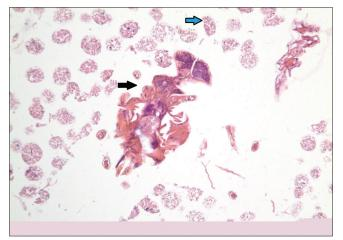

Figure 4: Hydatid cyst (black arrow) and daughter cysts (blue arrow)

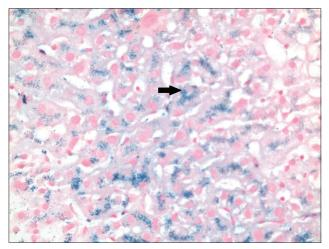

Figure 6: Same sample as in E. Arrow shows Grade 3 iron in hepatocytes (Perls, ×40)

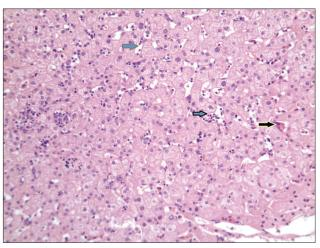

Figure 3: Arrow shows hematopoietic cells in the sinuses of the liver. Black arrow indicates the hemopoietic cells; the yellow outlined arrow indicates a megakaryocyte (H and E, ×400)

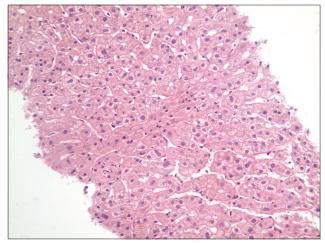

Figure 5: Apparently "normal" histology (H and E, ×100)

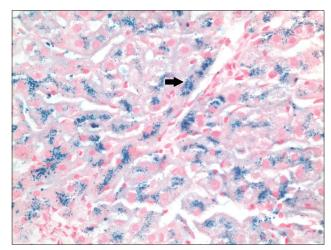

Figure 7: Same sample as in E. Arrow shows Grade 3 iron in hepatocytes (Perls, ×400)

of the cases. Figures 1-7 show selected photomicrographs of our findings.

Discussion

The male to female ratio in our study was 4:1. This is similar to the ratio seen in other studies on liver biopsies in the Nigerian literature, for example, Abdulkareem *et al.* reported a ratio of $3:1,^{[2]}$ while Ndububa *et al.* reported a ratio of $1.5:1.^{[7]}$

The limitations of this method of study include inadequate quantity of tissue left in the paraffin blocks due to the effect of cutting fresh sections after trimming. This limits interpretation and may account for nine inadequate sections. However, these inadequacies should not deter from reporting the cases as the use of special stains can still highlight important features such as iron, copper, or HBsAg. Another limitation is that this is a retrospective work on a highly selected group of patients and, therefore, generalization cannot be made of the results. We reviewed them blindly to minimize bias, but this limits clinicopathological correlation which is very important in liver biopsy interpretation.

The prevalent hepatic finding in our study being chronic hepatitis is also as described in other African literature.^[2,7,8] We found that chronic hepatitis from hepatitis B virus (HBV) infection was more common than that from hepatitis C virus (HCV) in this series. This is in keeping with serologic studies done in various parts of Nigeria on patients presenting with liver disease showing HBV as more prevalent than HCV.^[9] This also points to the leading role of HBV in the causation of liver disease in Nigeria.^[9,10]

In this study, the importance and indispensability of using special stains in liver biopsy interpretation were highlighted in the number of biopsies that were positive for iron pigment, copper-associated proteins, and for HBsAg viral inclusions which are not visible on routine H and E examinations.

In this study, a good proportion of the biopsies (56.9%) were positive for iron pigment mostly within the hepatocytes. All the patients with Grade 3 (100%) and six of Grade 2 iron (85.7%) were male. This agrees with the male predominance found by Barton *et al.* in their study on hepatic iron deposition in Africans.^[11]

The deposition of iron in the Kupffer cells can be seen in hemosiderosis which may result from repeated blood transfusions in sickle cell disease patients as was seen in one of the cases. Studies have shown that the presence of iron as hemosiderin granules in liver biopsies is of important clinical significance. In patients with sickle cell disease or β -thalassemia receiving red blood cell transfusions for a long period, a precise knowledge of the liver iron concentration (LIC) is essential for treatment.^[12] The LIC can be assessed from FFPE liver biopsies.

The demonstration of stainable iron in liver tissue has important clinical associations and may be the sole cause of liver disease or may be contributing to liver damage in the presence of another known disease. For example, Grade 3 iron deposition in a male patient raises a strong suggestion of genetic hemochromatosis which requires further investigations. Missense mutations of the hemojuvelin gene HJV on Ch1q^[13] or the erythroid-specific 5-aminolevulinate synthase gene ALAS2 on ChX^[14,15] has been reported in African Americans with predominant hepatocyte iron deposition.

Furthermore, the association of hemosiderosis with the inheritance of the Q248H missense mutation of the ferroportin 1 gene (FPN1) has been reported in African Americans.^[16] Barton *et al.* found that 2 of 13 (15.4%) African American iron-overload index patients and 2 of 39 (5.1%) African American control subjects who reside in central Alabama were heterozygous for *FPN1 Q248H*.^[16] However, performing DNA analyses to detect mutation of iron-associated genes is beyond the scope of this work.

It has been said that a greater proportion of African Americans than persons of other races responds to chronic hepatitis C infection with an increase in iron stores, after adjustment for age, alcohol intake, gender, menopausal status, education, body mass index, and poverty index.^[17] Majority of the present subjects who had heavy iron staining had hepatic inflammation. It is possible that some of these subjects had viral hepatitis C or significant alcohol although this is unproven.

Ioannou *et al.* described significantly elevated markers of iron overload in the serum of subjects who consumed more than two alcoholic drinks/day.^[18] We did not have significant information on the request forms to include alcohol as a significant factor in the iron deposition found in these patients.

Iron deposition in the Kupffer cells is said to worsen inflammation and fibrosis in patients with nonalcoholic fatty liver disease.^[19] In a study involving patients with chronic active hepatitis C,^[20] liver iron accumulation was significantly associated with increased histological activity and cirrhosis while a study involving patients with HBV infection^[21] showed that iron deposition was associated with higher activity and fibrosis. From these studies, it can be implied that iron deposition in a virus-infected liver may lead to accelerated decompensation. Further studies^[22] point to liver iron deposition as being associated with accelerated decompensation and decreased survival in patients with cirrhosis. The synergistic effects of HBV or HCV infection, alcohol, and iron deposition may lead to accelerated development of fibrosis and cirrhosis. This shows the importance of detecting iron deposition in liver biopsies as its presence implies the need for closer follow-up of the patient. Iron also independently increases the risk of HCC and may act synergistically with other causes in malignant transformation of hepatocytes

The use of Shikata orcein serves a triple function in the assessment of liver biopsies as previously mentioned. With the advent of immunostaining for assessment of HBsAg and HBcAg, the high cost and nonavailability of these markers leave low resource laboratories with no choice but to use Shikata orcein. Through its use, we were able to identify 15 HBsAg positive cases (without any clinical information) and this makes for good clinicopathological correlation. It can also be useful in the exceptional case where serum markers for HBV have not been done. Weak positive staining of hepatic parenchyma should be evaluated with caution when serologic tests for HBsAg are negative. It may warrant repeated serologic testing.^[23]

Although the concentration of copper-associated protein cannot be quantitatively determined by orcein staining, positive hepatocytes give a useful clue to the possible presence of biliary disease (such as primary biliary cirrhosis and primary sclerosing cholangitis) and metabolic disorder of copper metabolism (Wilson's disease) in a noncirrhotic liver. Increased copper concentration in hepatocytes has been described in primary biliary cirrhosis.^[24] The demonstration of copper-associated protein is therefore a useful re-assuring result in evaluating biliary disease as demonstrated in one of the cases reviewed.

PASD identified ceroid bodies in the Kupffer cells and this implies ongoing or recent hepatocyte damage and this was positive in eight cases. No case of alpha-1-antitrypsin deficiency was detected, but larger population studies may find that this condition is not as rare among Nigerians as we are wont to believe.

Most of the discrepancies seen between the original and reviewed diagnosis were related to the grading of inflammation and staging of fibrosis and the nonreporting of liver pigments. Discrepancies in fibrosis staging accounted for 58% of inter-observer variability seen by Colling *et al.* in an assessment of discrepancy in liver biopsy reporting between their specialist and other general practice centers.^[25] Although the staging of fibrosis in biopsies is said to be prone to inter-observer variability even among "experts,"^[25] the use of such terms as "mild," "moderate," "severe" as grades for fibrosis should be avoided as they only serve to deepen variability among pathologists. However, because the clinicians appreciate such terminologies,^[24] we recommend that these terms be used only after a fibrosis score has been assigned in the pathology report. It is worthy of note that in most of our subjects with discrepancy in staging, the fibrosis was understaged. Moreover, it is best for a unit to decide on a staging and grading system in discussion with the clinicians and such should be used consistently.

More serious discrepancies most commonly result from a lack of expertise^[24] and are likely to have major clinical impact in the management of patients in the absence of proper follow-up. The development of expertise in liver biopsy reporting requires considerable experience. Maintenance of this expertise requires continuous exposure to a minimum number of cases each year. Measures that have been proposed by the UK RCPath^[25] which can be adapted to our environment include having a named team lead for liver pathology in each center, external quality assessment participation, and a minimum annual exposure to liver biopsy cases (20 slides per pathologist suggested). Other suggestions are consensus reporting for liver pathologies and external audit of a sample of cases (about 10%). Centers without sufficient numbers of liver biopsies can send their FFPE samples to better-equipped centers (with clear criteria for referral).^[24]

Conclusion

The use of special stains in liver biopsy interpretation has gone beyond being an adjunct to being a necessity. In our study, it was remarkably useful in counting portal tracts, highlighting basement membranes, HBsAg inclusions, copper and ferric iron pigments, ceroid bodies, and in the reproducible staging of fibrosis. It is easy to use and affordable. We suggest that liver biopsies should not be reported without the use of special stains as this does not help patient management nor does it improve pathology practice.

Financial support and sponsorship Nil.

Conflicts of interest

There are no conflicts of interest.

References

- Saleh HA, Abu-Rashed AH. Liver biopsy remains the gold standard for evaluation of chronic hepatitis and fibrosis. J Gastrointestin Liver Dis 2007;16:425-6.
- Abdulkareem FB, Banjo AA, Elesha SO, Daramola AO. Histopathological study of liver diseases at the Lagos University Teaching Hospital, Nigeria (1989-2000). Niger Postgrad Med J 2006;13:41-6.
- 3. Brunt EM. Pathology of fatty liver disease. Mod Pathol 2007;20 Suppl 1:S40-8.
- Germani G, Hytiroglou P, Fotiadu A, Burroughs AK, Dhillon AP. Assessment of fibrosis and cirrhosis in liver biopsies: An update. Semin Liver Dis 2011;31:82-90.
- The Royal College of Pathologists. Tissue Pathways for Liver Biopsies for the Investigation of Medical Disease and Focal Lesions. Available from: http://www. rcpath.org/publications-media/publications/datasets/Liver.htm. [Last updated on 2012 June, last cited on 2015 Jul].

- Huang Y, de Boer WB, Adams LA, MacQuillan G, Rossi E, Rigby P, et al. Image analysis of liver collagen using sirius red is more accurate and correlates better with serum fibrosis markers than trichrome. Liver Int 2013;33:1249-56.
- Ndububa DA, Ojo OS, Adetiloye VA, Durosinmi MA, Olasode BJ, Famurewa OC, et al. Chronic hepatitis in Nigerian patients: A study of 70 biopsy-proven cases. West Afr J Med 2005;24:107-11.
- Ugiagbe EE, Udoh MO. The histopathological pattern of liver biopsies at the University of Benin Teaching Hospital. Niger J Clin Pract 2013;16:526-9.
- Nwokediuko SC, Osuala PC, Uduma UV, Alaneme AK, Onwuka CC, Mesigo C. Pattern of liver disease admissions in a Nigerian tertiary hospital. Niger J Clin Pract 2013;16:339-42.
- Mustapha SK, Pindiga UH. The prevalence of hepatitis B virus in patients with hepatocellular carcinoma in Gombe, North Eastern Nigeria. Sahel Med J 2004;6:104-6.
- Barton JC, Acton RT, Richardson AK, Brissie RM. Stainable hepatic iron in 341 African American adults at coroner/medical examiner autopsy. BMC Clin Pathol 2005;5:2.
- Butensky E, Fischer R, Hudes M, Schumacher L, Williams R, Moyer TP, et al. Variability in hepatic iron concentration in percutaneous needle biopsy specimens from patients with transfusional hemosiderosis. Am J Clin Pathol 2005;123:146-52.
- Lee PL, Barton JC, Brandhagen D, Beutler E. Hemojuvelin (HJV) mutations in persons of European, African-American and Asian ancestry with adult onset haemochromatosis. Br J Haematol 2004;127:224-9.
- Collins TS, Arcasoy MO. Iron overload due to X-linked sideroblastic anemia in an African American man. Am J Med 2004;116:501-2.
- Barton JC, Lee PL, Bertoli LF, Beutler E. Iron overload in an African American woman with SS hemoglobinopathy and a promoter mutation in the X-linked erythroid-specific 5-aminolevulinate synthase (ALAS2) gene. Blood Cells Mol Dis 2005;34:226-8.
- Barton JC, Acton RT, Rivers CA, Bertoli LF, Gelbart T, West C, et al. Genotypic and phenotypic heterogeneity of African Americans with primary

iron overload. Blood Cells Mol Dis 2003;31:310-9.

- Ioannou GN, Dominitz JA, Weiss NS, Heagerty PJ, Kowdley KV. Racial differences in the relationship between hepatitis C infection and iron stores. Hepatology 2003;37:795-801.
- Ioannou GN, Dominitz JA, Weiss NS, Heagerty PJ, Kowdley KV. The effect of alcohol consumption on the prevalence of iron overload, iron deficiency, and iron deficiency anemia. Gastroenterology 2004;126:1293-301.
- Nelson JE, Wilson L, Brunt EM, Yeh MM, Kleiner DE, Unalp-Arida A, et al. Relationship between the pattern of hepatic iron deposition and histological severity in nonalcoholic fatty liver disease. Hepatology 2011;53:448-57.
- Hézode C, Cazeneuve C, Coué O, Roudot-Thoraval F, Lonjon I, Bastie A, et al. Liver iron accumulation in patients with chronic active hepatitis C: Prevalence and role of hemochromatosis gene mutations and relationship with hepatic histological lesions. J Hepatol 1999;31:979-84.
- Martinelli AL, Filho AB, Franco RF, Tavella MH, Ramalho LN, Zucoloto S, et al. Liver iron deposits in hepatitis B patients: Association with severity of liver disease but not with hemochromatosis gene mutations. J Gastroenterol Hepatol 2004;19:1036-41.
- Kayali Z, Ranguelov R, Mitros F, Shufelt C, Elmi F, Rayhill SC, et al. Hemosiderosis is associated with accelerated decompensation and decreased survival in patients with cirrhosis. Liver Int 2005;25:41-8.
- Kostich ND, Ingham CD. Detection of hepatitis B surface antigen by means of orcein staining of liver. Am J Clin Pathol 1977;67:20-30.
- Colling R, Verrill C, Fryer E, Wang LM, Fleming K. Discrepancy rates in liver biopsy reporting. J Clin Pathol 2014;67:825-7.
- Jain S, Scheuer PJ, Archer B, Newman SP, Sherlock S. Histological demonstration of copper and copper-associated protein in chronic liver diseases. J Clin Pathol 1978;31:784-90.