Case Report

Esophageal carcinoma complicating achalasia, 25 years after esophagomyotomy

A.O Adeyinka and P.O Ibinaiye

Dept of Radiology, University College Hospital Ibadan, Nigeria Request for reprints: Adeyinka A.O Dept of Radiology University College Hospital Ibadan.

Abstract

The development of Esophageal carcinoma with achalasia long after adequate surgical treatment is a rare occurrence which is seldom documented in clinical reports. We present a report of oeseophageal Carcinoma in an 82year old woman with achalasia of the esophagus 25 years after esophagomyotomy. Serial Imaging and Endoscopic examinations revealed the malignant transformation of the achalasia. This emphasizes the need for life long surveillance in the management of cancer oesophagus.

Introduction

The first case of achalasia complicated by esophageal carcinoma was reported in 1872¹. Since this initial observation, numerous case reports and retrospective reviews have appeared to seemingly substantiate the validity of this association, with the reported frequency of associated esophageal cancer in subjects with achalasia being as high as $20\%^{-2}$, although most series have found a lower frequency in the order of 5% ^{3-7.}Treatment of achalasia, an incurable disorder of motility, offers at least partial esophageal symptomatic relief for most patients⁸. Although this abnormality affects both the esophageal body and the lower esophageal sphincter, therapy is directed only at the sphincter⁸. Some degree of stasis usually persists despite adequate treatment and relief of symptoms. or recurrent symptoms include Complications dysphagia, esophageal reflux, stricture and carcinoma This case report suggests that long term surveillance of the patient with achalasia is essential even after successful treatment.

Case Report

A. M. is an 82 year old woman who was admitted to the surgical ward via the surgical outpatient clinic with 1year history of dysphagia, associated weight loss and regurgitation. Twenty five years previously

, a clinical and radiological diagnosis of esophageal Achalasia was made, with marked retention and seen on Barium Swallow esophageal dilation examination (fig. 1). She subsequently under went esophagomyotomy at University College Hospital, Ibadan. During routine follow up examination 5 years after the operation, Barium Swallow (fig. 2.) showed moderate dilation of the esophagus with trickling of barium into the stomach and some esophageal retention Flexible esophago-gastro-duodenoscopy was carried out which showed cobble stone appearance of lower esophageal mucosa plus food debris. Biopsy taken during this procedure revealed chronic oesophagitis. The patient was lost to follow up until 25 years later with a most recent presentation of abrupt onset of dysphagia, weight-loss and regurgitation. Barium Swallow (fig.3) obtained showed a filling defect on the right lateral lower border of the esophagus suggestive of neoplasm. The proximal esophagus was moderately dilated. Endoscopic examination of the esophagus disclosed esophageal dilation and a stricture at 35cm from the A biopsy of the lesion revealed incisor teeth. squamous cell carcinoma. The patient underwent a Stamm's feeding gastrostomy and was scheduled for esophagectomy, cervical esophagogastrostomy and pyloromyotomy, but died shortly before surgery.

retention of barium Barium trickling into the stomach

Fig. 2: Barium swallow (5 years post-surgery

Moderate dilatation of the oesophagus with

Fig. 1 Barium swallow (before surgery) showing marked dilatation of the entire esophagus with marked retention of barium

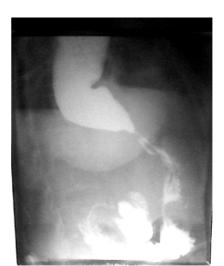

Fig. 3 Barium swallow (25 years post surgery): Filling defect seen on the R lateral lower border of the oesophageal wall

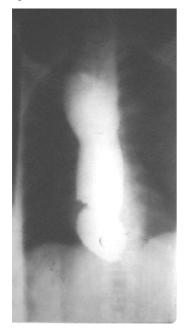

Discussion

The association of carcinoma of the esophagus with achalasia, first reported by Fagge¹ in 1872, appears to be well established. Subsequent reports have appeared in the literature, and reviewed by several authors ³⁻⁷. The reported incidence varies widely, presumably reflecting disparate methods of study and referral patterns. In their review, Bolivar and Herendeen ⁸ cited the frequency of occurrence of clinically determined carcinoma in achalasia to be 0-7.7%, but found a higher incidence of 20-29% at

autopsy. Wychulis and associates ⁹ reported on 1,318 patients treated for esophageal achalasia at the Mayo clinic for an average of 13 years per patient. Carcinoma developed in seven of these patients, an incidence almost seven times that in the general population. In Nigeria, Pindiga analysed retrospectively 177 histologically confirmed cases of oesophageal carcinoma seen in the University College Hospital Ibadan, over a period of 30 years. They found out that none was associated with achalasia. The patient in this report presented with oesophageal Carcinoma complicating achalasia and this was probably one of the few cases seen over a period of 36 years. This confirmed the rarity of this lesion.Carcinoma of the esophagus arises at an earlier age in person with achalasia than it does in persons with a normal esophagus¹¹. In one large review¹², cancer developed in patients whose average age was 48 years in contrast to an average age of 62 years in the normal population; this is in contrast with this case report presented aged 82 years. Reports of carcinoma in patients younger than aged 40 years

with achalasia are common. In a collected review of the literature ^{12,} symptoms of achalasia preceded the development of carcinoma by an average of 17 years. Others 9 have found this duration to be considerably longer which is in agreement with the case presented, with a duration of 25 years.

The cause of carcinoma occurring in achalasia is unknown. The commonest view, however, is that chronic irritation resulting from stasis is the major factor. In 1975, Hankins ¹³ indicated that stasis plays an important role in the development of carcinoma in achalasia. He observed that malignant change was found in the dilated esophageal pouch and not at the stenotic portion of the esophagus. Rake ² found undetected carcinoma in three of 15 patients who died of achalasia. Diffuse mucosal inflammation and ulceration, corresponding to the height of the column of stagnating material, were present in the majority of patients. Epithelial over growths or papillomas were found in some patients. Rake 2 proposed that these changes eventually resulted in malignant degeneration. Studies ¹⁴ show that treatment with Heller's esophagomyotomy and dilation offers good to excellent results in a majority of patients. The results of treatment, however, are usually based on subjective criteria and do not reflect the degree of retention of material in the esophagus¹⁵. Once megaesophagus has developed stasis is usually incompletely relieved by myotomy. Some authors 5, 8 have expressed the belief that treatment

REFERENCES

- Fagge C. H. A case of simple stenosis of the esophagus followed by epithelioma. Guy's Hosp. Rep., 1872;17:413
- Rake G. W. On the pathology of achalasia of the cardia. Guy's Hosp. Rep., 1927; 77:141-150

Joske R. A. and Benedict E. B. The role of benign esophageal obstruction in the development of carcinoma of the esophagus. Gastro enterology , 1959; 36:749-755

- Camava- Lopes L. H. Carcinoma of the esophagus as a complication of megaesophagus: An analysis of seven cases. AMJ Dig. Dis., 1961; 742-756
- 4. Barrett M.R Achalasia of the cardia: Reflection upon a clinical study of over 100 cases. Br Med. J., 1964; 5391: 1135-1140
- Lorta –Jacob J. L, Richard CA, Feket F. Cardiospasm and esophagus carcinoma: Report of 24 cases. Surgery, 1969; 66:969
- Cater R., Brewer L .A. Achalasia and esophagus carcinoma. AMJ Surgery, 1975; 130: 114-120
- Bolivar JC, Herendeen TL. Carcinoma of the esophagus and achalasia. Ann. Thorac Surg., 1970; 10:81-89
- Wychulis AR., Woolama GL., Andersen HA . Achalasia and carcinoma of the esophagus. JAMA, 1971; 215:1638-1641

with Heller's myotomy does not protect against the development of carcinoma. Others ^{6,7,9}, holding the opposite view, have advocated early surgical treatment.

Lortat – Jacob 6 observed that in 24 patients with carcinoma associated with achalasia, nine patients had had a prior Heller operation, but the myotomy was inadequate with remaining esophageal stasis and dilatation.

Manometric and radiologic studies are often lacking. When reported, the duration of symptoms before operation is frequently lengthy, while the interval between operation and diagnosis of carcinoma is brief. This patient differs in that the interval between operations and the diagnosis of cancer is relatively long. Anima ¹⁶ documented that long-term and periodic X-ray and endoscopic observation of the disease course is important, and iodine staining is indispensable. Whether treated by operation or not, patients should receive longterm regular endoscopic and histologic surveillance. Although published reports indicate an average of 17 years from the onset of symptoms to the development of carcinoma, the time period has a wide range and much shorter intervals have been reported 9,12. A reasonable surveillance includes endoscopy with multiple random biopsies every three to five years after adequate dilation or surgery could be beneficial⁹

- Pindiga H.U., Akang F.F., Thomas J.O., Aghadiuno P.U. Carcinoma of the Oesophagus in Ibadan. East African Medical Journal, 1997; 74 (5): 307 – 310.
- 10. Frederick WH., Alan T and Ellis FH. Carcinoma associated with achalasia occurrence 23 years after esophagomyotomy. Dig., Dis., Sci., 1984; 29(11): 1066-1069
- Just-Viera JO and Height C. Achalasia and carcinoma of the oesophagus. Surg., Gynecol Obstet., 1969; 128:1081-1095.
- Hankins JR, and McLaughlin JS. The association of carcinoma of the esophagus with achalasia. J. Thorac Cardiovasc Surg., 1975; 69:355-360
- Ellis FH Jr. and Olsen AM. Achalasia of the esophagus.Philadelphia, WB Saunders 1969
- 14. Vantrapen G and Hellemans J.Treatment of achalasia and related motor disorders. Gastro enterology, 1980; 79:144-154
- Arima M. Tasaki K, Tobita K. X-ray and endoscopic diagnosis of esophagus achalasia. Journal of Japan surgical society, 2000; 101(4):327-332.