

Case report

Fatal intoxication caused by the application of the multiple transdermal patches of fentanyl

Issam Serghini^{1,&}, Youssef Qamouss¹, Mohamed Zoubir¹, Jaafar Salim Lalaoui¹, Mohamed Boughalem¹

¹Pôle Anesthésie-Réanimation, Hôpital Militaire Avicenne, Faculté de Médecine et de Pharmacie, Université Cadi Ayyad, 40010 Marrakech, Maroc

[&]Corresponding author: Issam Serghini, Pôle Anesthésie-Réanimation, Hôpital Militaire Avicenne, Faculté de Médecine et de Pharmacie, Université Cadi Ayyad, 40010 Marrakech, Maroc

Key words: Fentanyl, transdermal patch, respiratory insufficiency, fatal intoxication

Received: 04/12/2014 - Accepted: 29/12/2014 - Published: 07/01/2015

Abstract

Fentanyl (N-phenyl-N-(1-2-phenylethyl-4-piperidyl)propanamide) is a potent synthetic narcotic analgesic. He has an analgesic effect 100 times greater than that of morphine. The use of transdermal fentanyl delivery systems has increased over recent years especially in patients with chronic pain who are already treated with high doses of morphine or it is derivate. However, many cases of fentanyl intoxication through a variety of transdermal systems have been reported. This paper reports a fatality due to excessive administered Fentanyl Sandoz® Matrix 50µg/h transdermal therapeutic systems.

Pan African Medical Journal. 2015; 20:21 doi:10.11604/pamj.2015.20.21.5886

This article is available online at: <http://www.panafrican-med-journal.com/content/article/20/21/full/>

© Issam Serghini et al. The Pan African Medical Journal - ISSN 1937-8688. This is an Open Access article distributed under the terms of the Creative Commons Attribution License (<http://creativecommons.org/licenses/by/2.0>), which permits unrestricted use, distribution, and reproduction in any medium, provided the original work is properly cited.

Introduction

Fentanyl is a potent opioid narcotic which was first synthesised by Janssen in 1959. The drug is a μ -opioid receptor agonist and is estimated to be 80 times more potent than morphine as analgesic. Fentanyl in a rate controlling membrane (RCM) transdermal patch form has been available since the early 1990s for outpatient management of chronic pain. Fatalities associated with misuse or overuse of fentanyl patches have been reported [1].

Patient and observation

We report the case of a 73-year-old Moroccan woman weighing 81.8 kg, who was admitted to our Emergency department exhibiting a comatose state, that she had developed 6 hours previously. She had a history of asthma and rheumatic pain. Her medications were Salbutamol by inhalation as needed for asthma and nonsteroidal anti-inflammatory drugs as needed for the rheumatic pain. On examination, the first neurologic investigation confirmed a GCS-Score of 3, her pupils were pinpoint and the head atraumatic. The respiratory rate 10 breaths per minute, and the oxygen saturation 85% while she was breathing 4 liters of oxygen by nasal. The blood pressure was 80/60 mmHg, the heart rate was 42 beats/min. The temperature was 37.3°C. During the initial resuscitation, she was intubated without difficulty using rapid sequence intubation and she was placed on mechanical ventilation. The Biochemistry results demonstrated a metabolic acidosis (pH 7.18 ; HCO₃⁻ : 12 mmol/l) with hyperlactatemia (13 mmol/l) and acute renal failure (creatinine : 481 μ mol/l), and a high potassium level of 5.9 mmol/l. The lumbar puncture was normal. The Computed tomography scan of the brain was normal. Upon detailed physical examination, we found 8 fentanyl transdermal therapeutic systems (fentanyl Sandoz 50 μ g/h) : 2 patch attached to her back (**Figure 1**) and 2 at her left leg (**Figure 2**). Summing up the symptoms of respiratory insufficiency, bradycardia, hypotension, unconsciousness, and miosis, we diagnosed opioid intoxication by a fentanyl patch. The resuscitation was immediately initiated. Because the patient was already intubated, we did not administer naloxone as antagonist concerning the short duration of action. During the next 6 hours, the blood pressure was stabilized with high doses of epinephrine 5 mg/h to reach an MAP of \approx 75 mmHg, but the patient was anuric with persistent renal failure (plasma creatinine 515 μ mol/l). Decision was made with the nephrologist to start a continuous veno-venous hemodialysis (CVVH). The evolution was good. The patient was weaned from the mechanical ventilator and extubated after 4 days. She reported that her friend, who had colon cancer gave her a few patches to decrease her chronic rheumatic pain. The patient discharged from the hospital after 7 days without sequelae.

Discussion

Fentanyl is a pure and selective opioid μ receptor agonist that is 80-100 times more potent than morphine [2]. Fentanyl is administered via intravenous, epidural, transmucosal, and transdermal routes. Fentanyl Sandoz® Matrix is a transdermal system that provides continuous systemic delivery of fentanyl, a potent opioid analgesic, for up to 72 hours. The patches are available as 2.1, 4.2, 6.3, 8.4, 12.6 and 16.8 mg patches that deliver 12, 25, 37, 50, 75 and 100 μ g/h, respectively. Since its introduction, transdermal fentanyl has been widely used for the management of chronic pain in patients that require opiate analgesia that cannot be managed adequately with less intensive analgesic therapy [3]. However, many cases of fentanyl intoxication through a variety of transdermal

systems have been reported. Abusers have shown a variety of methods to violate the transdermal system, thus delivering fentanyl in an uncontrolled manner, sometimes yielding a fatal outcome [4]. Marquardt et al reported a case of fatal fentanyl poisoning in which the drug was scraped from the patch, heated, then inhaled [5]. DeSio reported a case of intravenous abuse of fentanyl after aspiration of the drug from patch [6]. Edinboro reported a fatal fentanyl intoxication caused by the application of multiple transdermal patches [7]. Kramer reported a fatality in a patient with respiratory arrest who was found to have a patch in the buccal cavity and a second patch on the thigh [8]. Parucker reported a case of intentional oral ingestion of the contents of the patch that resulted in respiratory arrest. The patient had apparently bitten a patch [9]. Flanagan reported a case of fatal fentanyl poisoning where the decedent, a funeral home employee, apparently obtained the drug from a fentanyl patch that had been on deceased patient [10].

These case reports show the transdermal fentanyl system can be abused [4]. Respiratory depression, and to a lesser degree, circulatory depression are chief hazards of opiate agonist therapy. Opiate agonist overdose usually produces central nervous system depression that ranges from stupor to profound coma ; respiratory depression ; cold, clammy skin and/or hypothermia ; bradycardia and hypotension [4]. In particular, a patient with asthma or another pulmonary disease may be at risk of respiratory depression at a lower fentanyl concentration. In general, respiratory depression occurs in opioid-naïve patients after acute fentanyl administration, in contrast to chronic management of pain, which has no significant risk of respiratory depression due to the patient's tolerance for the drug [11]. In our case report, the patient was naive opiate and had a history of pulmonary disease. Treatment of opiate agonist overdose includes reestablishment of adequate respiratory exchange by maintaining an adequate patent airway.

Other immediate supportive and symptomatic treatment should be initiated based on the presentation. Respiratory depression may be treated with parenteral naloxone hydrochloride [4]. Naloxone, a pure opioid antagonist, can effectively reverse respiratory depression and therefore prevent death. In this case, because the patient was already intubated, we did not administer naloxone as antidote concerning the short duration of action. Additionally, response to naloxone is helpful for making the diagnosis and thereby preventing an unnecessary examination [12]. Therefore, removal of the patch does not result in complete elimination of exposure to fentanyl, and the adverse effects, especially respiratory depression, can re-occur. Therefore, physicians must closely observe patients with significant symptoms of opioid intoxication due to transdermal fentanyl, such as respiratory depression or central nervous system depression, for at least 24 h after removal of the patch [12].

Conclusion

The case history and toxicological findings of a fatal fentanyl intoxication due to the application of multiple transdermal patches are presented. This case demonstrates the need for caution in self-administration of transdermal fentanyl patches, in particular, the dangers inherent in the application of multiple patches which can result in the release of potentially toxic or lethal doses.

Competing interests

The authors declare competing interest.

Authors contributions

All authors contributed to the management of the patient and to the writing of the article. They all agree with its content. All authors read and agreed to the final version of this manuscript and equally contributed to its content and to the management of the case.

Figures

Figure 1: 2 patch attached to her back

Figure 2: 2 patch attached to her left leg

References

1. Coopman V, Cordonnier J, Pien K, Varenberghb DV. LC MS/MS analysis of fentanyl and norfentanyl in a fatality due to application of multiple Durogesic® transdermal therapeutic systems. *Forensic Science International*. 2007 Jul 4;169(2-3):223-7. **PubMed | Google Scholar**
2. Bullingham RES. *Opiate analgesia*. London, UK: Saunders; 1983. **Google Scholar**
3. Roy SD, Flynn GL. Transdermal delivery of narcotic analgesics: comparative permeabilities of narcotic analgesics through human cadaver skin. *Pharm Res*. 1989 Oct;6(10):825-32. **PubMed | Google Scholar**
4. Mary Lynn Arvanitis and coll. Transdermal fentanyl abuse and misuse. *American Journal of Emergency Medicine*. 2002; 20(1):58-59. **PubMed | Google Scholar**
5. Marquaardt KA, Tharratt RS. Inhalation abuse of fentanyl patch. *J Toxicol Clin Toxicol*. 1994;32(1):75-8. **PubMed | Google Scholar**
6. DeSio JM, Bacon DR, Peer G, Lema MJ. Intravenous abuse of transdermal fentanyl therapy in a chronic pain patient. *Anesthesiology*. 1993 Nov;79(5):1139-41. **PubMed | Google Scholar**
7. Edinboro LE, Poklis A, Trautman D, Lowry S, Backer R, Harvey CM. Fatal fentanyl intoxication following excessive transdermal application. *J Forensic Sci*. 1997 Jul;42(4):741-3. **PubMed | Google Scholar**
8. Kramer C, Tawney M. A fatal overdose of transdermally administered fentanyl. *J Am Osteopath Assoc*. 1998 Jul;98(7):385-6. **PubMed | Google Scholar**
9. Purucker M, Swann W. Potential for duragesic patch abuse. *Ann Emerg Med*. 2000 Mar;35(3):314. **PubMed | Google Scholar**
10. Marquaardt KA1, Tharratt RS, Musallam NA. Fentanyl remaining in a transdermal system following three days of continuous use. *Ann Pharmacother*. 1995 Oct;29(10):969-71. **PubMed | Google Scholar**
11. Inturrisi CE. Clinical pharmacology of opioids for pain. *Clin J Pain*. 2002; 18:S3-13. **PubMed | Google Scholar**
12. Moon JM, Chun BJ. Fentanyl Intoxication Caused by Abuse of Transdermal Fentanyl. *Journal of Emergency Medicine*. 2011 Jan;40(1):37-40. **Google Scholar**



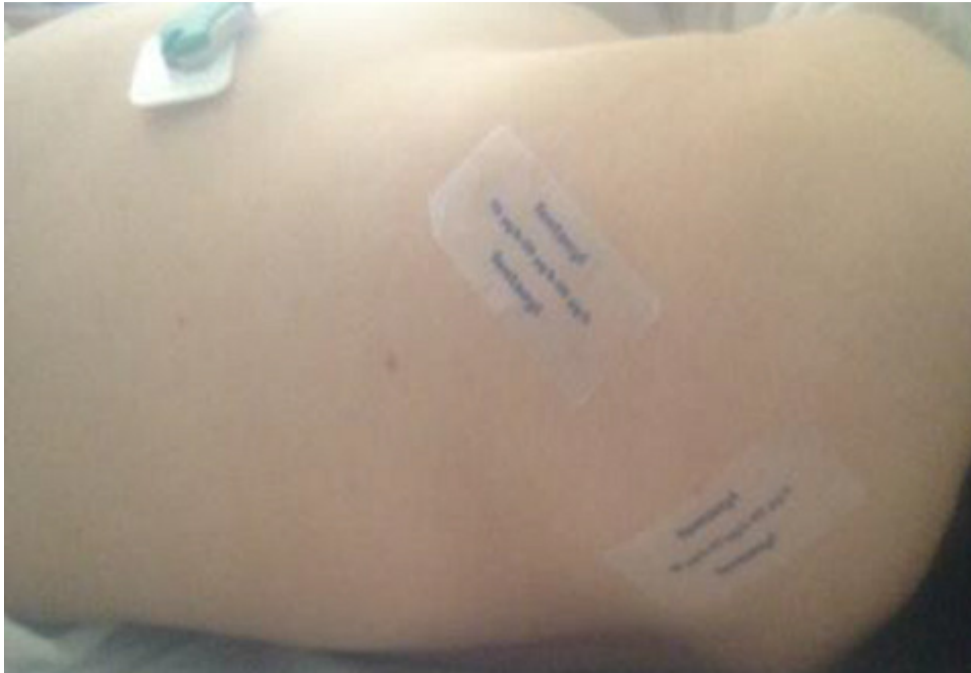

Figure 1: 2 patch attached to her back



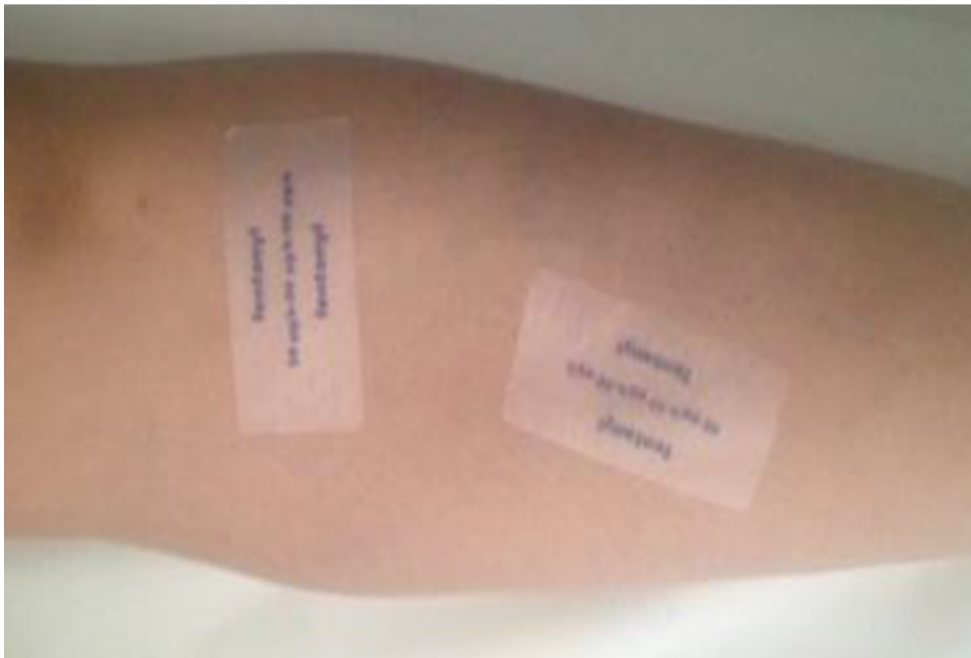

Figure 2: 2 patch attached to her left leg