

Heart disease among children with HIV/AIDS attending the paediatric infectious disease clinic at Mulago Hospital

S. Lubega¹, G.W. Zirembuzi² P. Lwabi³

1. Paediatrician, Department of Paediatrics and Child Health/ Uganda Heart Institute, Mulago hospital.
2. Senior Consultant Paediatrician, Department of Paediatrics and Child Health, Mulago hospital. Director, Uganda Heart Institute.
3. Consultant Paediatrician/Cardiologist, Department of Paediatrics and Child Health/ Uganda Heart Institute, Mulago hospital.

Abstract

Background: There are very few published studies of heart disease in HIV infected children living in sub-Saharan Africa, a region with more than 50% of the world's population of HIV infected patients.

Objectives: To determine the prevalence, and describe the type and clinical presentation of heart disease among children with HIV attending an ambulatory clinic.

Methodology: Two hundred and thirty (230) HIV infected children attending the Paediatric Infectious Disease Clinic at Mulago hospital were recruited by simple random sampling in a cross-sectional study. The children were evaluated clinically, and investigated by electrocardiography and echocardiography.

Results: Thirty-two children (13.9%) had asymptomatic HIV disease, 156 (67.8%) had AIDS related complex while 42 (18.3%) had AIDS. Heart abnormalities were detected in 51% of the children (40.0% by echocardiography alone and 26.5% by electrocardiography alone). Heart abnormalities were most prevalent in children with AIDS (76.2%) and least prevalent in children with asymptomatic HIV disease (25.0%). The abnormalities included; Sinus tachycardia (21%), left ventricular systolic dysfunction (17%), right ventricular dilatation (14%), congenital heart disease (4.8%), dilated cardiomyopathy (3.0%), pericarditis (2.2%) and cor pulmonale (1.3%). Children with left ventricular systolic dysfunction significantly had easy fatigability, dyspnoea on exertion and tachypnoea. Other heart abnormalities presented with non-specific clinical features.

Conclusions: Heart abnormalities were common especially in children with symptomatic HIV disease and included sinus tachycardia, left ventricular systolic dysfunction and right ventricular dilatation. The detected heart abnormalities, except left ventricular systolic dysfunction, had non-specific clinical features.

African Health Sciences 2005; 5(3):219-226

Introduction

HIV/AIDS is an important cause of childhood morbidity and mortality affecting more than 1.3 million children worldwide and 0.1 million children below 15 years in Uganda by the end of year 2001¹.

The currently available anti-retroviral (ARV) drugs and treatment of opportunistic infections have converted HIV infection into a chronic illness². All body systems, including the cardiovascular system, may be affected by HIV disease². There are still

very few HIV infected children accessing anti-retroviral therapy at the moment in developing countries because of financial constraints. Since ARV drugs do not eliminate the HIV from the body, their use may simply postpone the development of heart disease, yet some of these drugs like zidovudine are cardiotoxic themselves and have been associated with heart disease^{3,4}.

As pulmonary diseases in HIV disease are more effectively prevented and treated, the proportional morbidity and mortality of heart diseases among children with HIV/AIDS increases^{5,6}. Most of the published studies about heart disease in HIV/AIDS have been done in adults. The few published studies of heart disease among HIV infected children have used small sample sizes (of less than 50)⁸⁻¹² or were highly selective (including only children with symptomatic HIV disease or those who were very sick)

Correspondence author:

Dr Sulaiman Lubega
Department of Paediatrics and Child Health,
Uganda Heart Institute, Mulago Hospital
Kampala
Email: lubsk2001@yahoo.com

^{8,10,11}. In many clinical situations, HIV infected children are not routinely evaluated by echocardiography. Previous studies have shown that heart diseases in HIV/AIDS patients are usually subclinical but may be severe. When the signs and symptoms of cardiac dysfunction are present, they are non-specific and often attributed to non-cardiac pathologies especially pulmonary disease ^{7,8}.

Objectives

1. To determine the prevalence of heart disease,
2. To describe the spectrum of heart diseases using echocardiography and electrocardiography,
3. And to describe the presenting signs and symptoms of the heart diseases among HIV infected children attending the Paediatric Infectious Disease Clinic at Mulago hospital.

Methods

Patients and Study centre

Two hundred thirty (230) HIV infected children were recruited by simple random sampling in a cross-sectional study between September 2002 and February 2003. All children had confirmed HIV status and were attending the Paediatric Infectious Disease Clinic (PIDC) at Mulago hospital on out patient basis. Only one child was on ARV drugs (zidovudine, lamivudine and nevirapine) for 2 weeks before being recruited in this study. All the children were evaluated clinically in PIDC and investigated by electrocardiography (ECG) and echocardiography (echo) in Uganda Heart Institute, which is also in Mulago hospital.

Echocardiography (2-Dimensional, M-mode and Doppler evaluation)

A cardiologist using the Hewlett Packard Sonos 1000 model echo machine did M-mode and 2-dimensional echocardiography following the criteria of the American Society of Echocardiography. The transducer frequency was 3.5 or 5 MHz depending on the need. The subcostal view was got with the patient lying supine and was used mainly to assess anatomic relations and presence of congenital abnormalities. Parasternal and apical views were obtained with the patient in the left lateral or supine position depending on what gave the best view. Long parasternal views with M-mode were used for measuring the heart chamber dimensions in diastole and systole. Left ventricular fractional shortening (LVFS) was automatically computed by the machine

and is the quickest and, for clinical purposes, usually sufficient to assess left ventricular function. All measurements were done twice and an average taken for intra-rater reliability. It was not possible to assess ventricular diastolic function because of time limitation.

Doppler and color flow studies were done to study valve and orifice pressure gradient and directionality of blood flow. Continuous Doppler recordings were obtained, with the sample volume located between the tips of the valve. Regurgitation was considered mild if the back flow seen on colour Doppler did not reach the middle, moderate if the flow reached the middle, and severe if it exceeded the middle of the receiving chamber.

Mode of diagnosis on echo

Left ventricular systolic dysfunction was defined as left ventricular fractional shortening <28%.

Dilated cardiomyopathy was defined as left ventricular systolic dysfunction with bi-ventricular or left ventricular enlargement.

Pericardial effusion (PE) was diagnosed when the effusion measured more than 4mm.

Prolapsed mitral valve was diagnosed on the basis of: (i) thickening of the valve; (ii) left atrial systolic dislocation of one or both mitral leaflets from the mitral valve ring plane.

Electrocardiography (ECG)

The 12-lead standard ECG was done using the Hewlett Packard M1700A3412A08047 ECG machine.

Haemoglobin

(Hb) estimation was done using a colorimeter in the PIDC.

Data Analysis

Data was entered using EPI-INFO 2000 and analysed using SPSS 10.0 computer software packages. Tests of significance were the Chi-square or Fisher exact test (whenever the expected frequency in one of the cells was less than 5) and odds ratios for categorical variables, and Analysis of variance or Student's *t*-test for continuous variables. Differences between groups were considered significant at $p < 0.05$.

Ethical consideration

Permission to carry out the study was obtained from the Department of Paediatrics and Child Health (Mulago hospital), Makerere University, Faculty of Medicine Research and Ethics Committee and Uganda National Council for Science and Technology.

Informed consent was obtained from the caretakers of the children who participated in the study.

Results

Two hundred and thirty (230) HIV infected children were recruited, of whom 112 were males and 118 were females. The children had a mean age of 6.8 years (range 10 months to 16 years, SD = 3.6 years). The mean haemoglobin concentration of all the children was 11.85g/dl (SD=1.66g/dl). There was no statistically significant difference between the mean age and mean haemoglobin of the children with and without heart abnormalities. Thirty-two children (13.9%) had asymptomatic HIV disease, 156 (67.8%) had mild to moderately symptomatic HIV referred to as AIDS related complex (ARC) in this study while 42 (18.3%) had late symptomatic HIV disease (Acquired Immune Deficiency Syndrome -AIDS).

Table 1 shows the baseline characteristics of the 230 children studied. Heart abnormalities were significantly more common among children with symptomatic HIV compared to those with asymptomatic HIV disease ($p=0.001$).

Table 1: Baseline characteristics of the 230 HIV infected children

Characteristic s	Total N= 230(%)	Heart abnormality		Odds ratio (95% CI)
		Yes n=118(%)	No n=112(%)	
Sex:				
Female	118 (51.3)	67 (56.8)	51 (45.5)	1.57 (0.93-2.64)
Male	112 (48.7)	51 (43.2)	61 (54.5)	
HIV Classification				
Symtomatic HIV	198 (86.1)	110 (93.2)	88 (78.6)	3.75 (1.51-9.59)
Asymtomatic HIV	32 (13.9)	8 (6.8)	24 (21.4)	
Nutrition status				
Wasting = Yes	21 (9.1)	10 (8.5)	11 (9.8)	0.85 (0.35-2.09)
Stunting = Yes	95 (41.3)	52 (44.1)	43 (38.4)	1.26 (0.74-2.14)

Prevalence of heart disease:

Of the 230 children studied, heart abnormalities were detected by echo in 92 (40.0%) and by ECG in 61 (26.5%). Both echo and ECG were abnormal in 35 (15.2%) children. Overall, heart abnormalities were detected in 118 (51.3%) children by echo and/or ECG.

Figure 1 shows that echo abnormalities were significantly more frequent in children with AIDS than in those with ARC ($p=0.000$), and more in children with ARC than asymptomatic HIV disease ($p=0.037$). ECG abnormalities were also significantly more common in children with AIDS than asymptomatic HIV disease ($p=0.028$) but not between children with AIDS and ARC or ARC and asymptomatic HIV disease.

Types of heart abnormalities detected:

Of 230 HIV infected children studied, 40 (17.4%) had left ventricular systolic dysfunction (LVD), 32 (13.9%) had right ventricular (RV) dilatation, 11 (4.8%) had congenital heart diseases (CHD), 7 (3.0%)

had dilated cardiomyopathy (DCM) and 5 (2.2%) had Pericardial effusion (PE) (Table 2). Only LVD and DCM were significantly associated with having AIDS. Most of the abnormalities were found in children with ARC and AIDS. Among the children with CHD, 8 had atrial septal defect (ASD) while 3 had prolapsed mitral valve disease. No patient had vegetations seen on the heart valves.

Figure 1: Frequency of abnormal Echo / ECG according to HIV classification

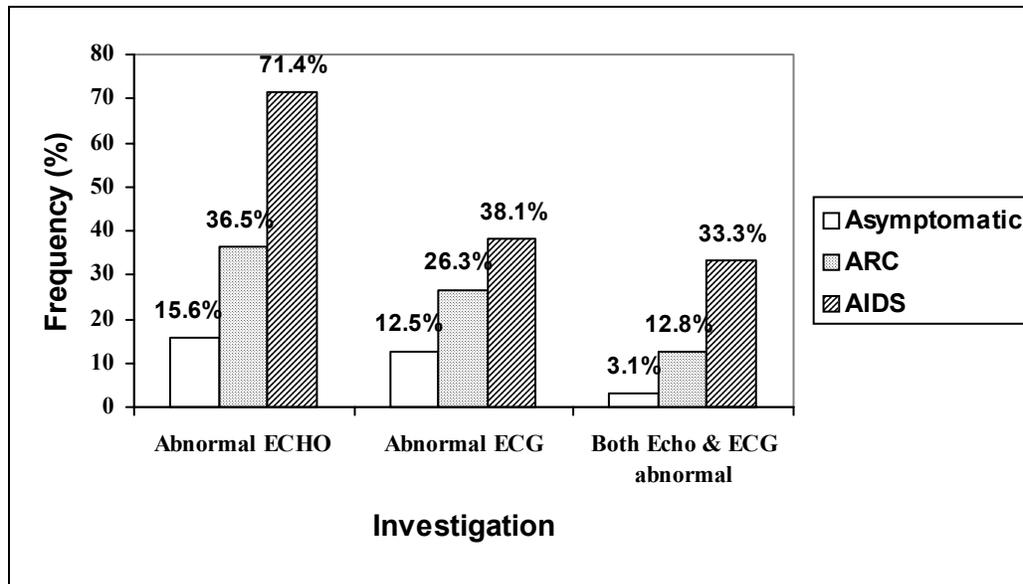

Table 2: Heart diseases detected by echocardiography according to HIV classification

Heart abnormalities	HIV Clinical stage			P-Value
	Asymptomatic N= 32(%)	ARC n=156(%)	AIDS n=422(%)	
A. Congenital Heart disease n=11	1 (3.1)	8 (5.1)	2 (4.8)	1.000
B. LVD (LVFS<28%), n=40	0 (0.0)	22 (14.1)	18 (43.6)	0.000
C. Dilated Cardiomyopathy, n=7	0 (0.0)	3 (1.9)	4 (9.5)	0.038
D. Right Ventricular Dilatation, n=32	3 (9.4)	22 (14.1)	7 (16.7)	0.663
E. Pericardial Effusion (PE), n=5	0 (0.0)	4 (2.6)	1 (2.4)	1.000

Doppler and colour flow mapping:

Three children had pulmonary hypertension indirectly measured by doppler as tricuspid regurgitation of ≥ 30 mm Hg. All these children had symptomatic HIV disease (1 had ARC and 2 had AIDS). Of these, 2 had RV dilatation on echo but normal ECG while the third had RVH on ECG but no RV dilatation detected on echo. These 3 children were diagnosed to have cor pulmonale. Mild mitral regurgitation was found in 2 out of the 3 children with prolapsed mitral valve disease.

Electrocardiographic findings:

Sinus tachycardia was the most frequent ECG abnormality detected and was found in 48 (20.9%) out of the 230 children studied (Table 3). Other abnormalities were rare. The frequency of sinus tachycardia among children with ARC (21.2%) and AIDS (33.3%) was significantly higher than that of children with asymptomatic HIV disease (3.1%) [$p=0.015$, $p=0.001$ respectively]. This difference remained significant even after controlling for temperature and haemoglobin concentration. The frequency of sinus tachycardia in children with ARC and that in children with AIDS was not significantly different ($p=0.100$). Of the 6 patients with right ventricular hypertrophy (RVH), 1 had cor pulmonale while another 3 had RV dilatation on echo.

Table 3: Heart abnormalities detected by ECG according to HIV classification

Abnormalities	HIV Clinical stage			P-Value
	Asymptomatic N= 32(%)	ARC n=156(%)	AIDS n=422(%)	
Sinus tachycardia, n=48	1 (3.1)	33 (21.1)	14 (33.3)	0.007
Right ventricular hypertrophy, n=6	0 (0.0)	5 (3.2)	1 (2.4)	#
Left ventricular hypertrophy, n=3	1 (3.1)	2 (1.3)	0(0.0)	#
Partial right bundle branch block, n=6	2 (6.3)	4(2.6)	0 (0.0)	#
Ventricular ectopic beats, n=1	0 (0.0)	1 (0.6)	0 (0.0)	#

p value not calculated because of very small numbers

Clinical presentation of the children with heart diseases:

Clinically, only 5 children were suspected to have heart disease before the investigations. One of these had muffled heart sounds due to a moderate pericardial effusion (the child with endomyocardial fibrosis), another had a history of paroxysmal nocturnal dyspnoea, while the other 3 had loud pulmonary component of the second heart sound due to cor pulmonale. All the children had normal blood pressure and jugular venous pressures. The position of the apex beat was normal in all children including those with heart dilatation detected on echo. None of the children had hyperactive precordium, or heart murmurs. Three of the children studied had pedal oedema and this was

thought to be nutritional because these children were wasted, had hypo-albuminaemia, and had normal ECG and echo.

Of all the clinical features, only easy fatigability, dyspnoea on exertion and tachypnoea were significantly associated with LVD (Table 4). On logistic regression, only dyspnoea on exertion remained significantly associated with LVD. Only one of the children with LVD had a history of paroxysmal nocturnal dyspnoea. None of these children had oedema or gallop rhythm. Of the 40 children with LVD, 7 had either left ventricular dilatation or global heart dilatation and were thus diagnosed to have dilated cardiomyopathy (DCM). Almost all the children with DCM had easy fatigability, dyspnoea on exertion, cough, tachypnoea, tachycardia and hepatomegally.

Table 4: Clinical presentation of the children with LV systolic dysfunction

Clinical presentation	LVD present		Odds ratio (95% CI)
	Yes N= 40(%)	No n=190(%)	
Chronic cough, n=48	31 (77.5)	118 (62.1)	1.10 (0.95-4.67)
Difficulty in breathing, n=40	10 (25)	30 (15.8)	1.78 (0.79-4.02)
Easy fatigability, n=103	29 (72.5)	74 (38.9)	4.13 (1.95 - 8.77)
Dyspnoea on exertion, n=66	30 (75.0)	35(18.4)	13.29 (5.95-26.69)
Tachypnoea, n= 106	25 (62.5)	81(42.6)	2.24 (1.11 - 4.52)
Tachycardi, n=57	14 (35.0)	43 (22.6)	1.84 (0.88 - 3.83)

None of the clinical features shown in table 5 was significantly associated with RV dilatation. All the 3 children with cor pulmonale had symptomatic HIV disease and had a history of chronic cough, easy fatigability, digital clubbing and loud pulmonary component of second heart sound.

Table 5: Clinical presentation of the children with RV systolic dilatation

Clinical features	RV dilatation		Odds ratio (95% CI)
	Yes N= 32(%)	No n=198(%)	
Chronic cough, n=149	31 (77.5)	118 (62.1)	1.10 (0.95 - 4.67)
Tachypnoea, n=106	11 (34.4)	95 (48.0)	0.57 (0.26 - 1.24)
Tachycardi, n=57	8 (25.0)	49 (24.7)	1.01 (0.39 - 2.57)
Hepatomegally, n=73	13 (40.6)	60(30.3)	1.57 (0.73 - 3.39)
Digital clubbing, n= 37	5 (15.6)	32(16.2)	0.96 (0.34 - 2.68)
Loud P2, n=5	2 (6.3)	3 (1.5)	4.33 (0.70 - 27.01)

Pericardial effusion (PE)

One child with PE had muffled heart sounds on clinical examination and this child had moderate pericardial effusion and right ventricular endomyocardial fibrosis on echo. The other 4 children with PE were identified only on echo. None of the children with PE had a pericardial rub or tamponade. One of children with PE had chest pain and this child also had pneumonia confirmed on chest X-ray and was being investigated for PTB.

Discussion

Worldwide, the extent of, and factors associated with cardiac abnormalities in pediatric HIV are yet to be fully known. Few studies⁸⁻¹³ of cardiac abnormalities in HIV infected children have been published and most of these studies have been based on echo and ECG findings.

Prevalence and type of heart abnormalities detected:

The prevalence of heart abnormalities detected by echo alone among HIV positive children in this study was 40%. This prevalence falls within the range of 18% to 78% reported by previous studies⁸⁻¹². And the abnormalities detected were significantly more prevalent in children with AIDS (71.4%) compared to those with ARC (36.5%) or asymptomatic HIV disease (15.6%). The higher prevalence of heart

abnormalities among children with AIDS is possibly due to the higher occurrence, during this stage of illness, of infections like *Epstein-Barr virus*, *Cytomegalovirus*, and *Cryptococcus neoformans*¹⁴, and malignancies like Kaposi's sarcoma¹⁵ that are known to cause heart disease.

Congenital heart disease (CHD) was found in 5% of all the children studied, a figure that is slightly higher than that from previous studies 2-3%^{8,12,17} and higher than that found in the general population of 0.8%¹⁶. The commonest congenital heart abnormality detected in this study was atrial septal defect and none of the children had a ventricular septal defect while previous studies^{8,12,17} reported ventricular septal defect as the commonest.

Our study found left ventricular systolic dysfunction (LVD) in 17% of HIV infected children, a prevalence that is within the range of 5% to 65% found in previous studies^{9-12,18,19}, and similar to other studies the occurrence of LVD was significantly associated with HIV disease progression.

Prospective studies^{10,22} have shown that LVD may progress to dilated cardiomyopathy (DCM). The prevalence of DCM in this study (3.0%), was lower than that reported by Sherron (45%)¹⁰ and Lipshultz (16%)¹².

The prevalence of RV dilatation of 14% in this study is slightly lower than that obtained by Kavanaugh-McHugh²³ of 18% and much lower than that reported by Bannerman *et al.*⁸ of 48%. Bannerman *et al.*⁸ studied HIV infected children who were admitted in hospital most of whom had cough and respiratory distress unlike the current study.

The prevalence of cor pulmonale in children with HIV in this study of 1.3% is lower than that reported by previous studies of 4% to 48%^{8,10,23}. Pericardial effusion (PE) was seen in 5 out of the 230 children (2.2%) and all these children had symptomatic HIV disease. Previous studies⁹⁻¹² have reported PE in 14% to 60% of HIV infected children while Starc *et al.*¹⁸ found no PE in 201 children with HIV, majority of whom having symptomatic HIV disease. Chest X-rays of all children with PE showed cardiomegaly.

Similar to previous studies, none of the children with HIV had rheumatic heart disease. The relationship between rheumatic heart disease and HIV infection is yet to be determined.

The prevalence of ECG abnormalities detected in this study was 26.5%, which is lower than that previously reported by Issenberg *et al.* (55%)¹⁰ and much lower than that of Lipshultz *et al.*¹² (93%) who used 24-hour ambulatory ECG in addition to the standard 12 lead ECG. Sinus tachycardia was the commonest ECG abnormality detected similar to other studies^{10,12}. The frequency of sinus tachycardia among children with ARC (21.2%) and AIDS (33.3%) was significantly higher than that of children with asymptomatic HIV disease (3.1%) even after adjusting for haemoglobin concentration and fever in a multivariate analysis. The autonomic imbalance and neuropathy, which are present in early HIV infection and progress with worsening HIV disease⁹, are possible explanations for the sinus tachycardia. Other ECG abnormalities were rare and asymptomatic.

In general, previous studies⁶⁻¹³ that recruited only children with symptomatic HIV disease or were prospective in nature or used children who were admitted in hospital reported higher prevalence of LVD, RV dilatation, pericarditis and ECG abnormalities compared to the current study.

Clinical features

All the children with CHD were asymptomatic and detected only on echocardiography.

In our study, easy fatigability, dyspnoea on exertion, tachypnoea were significantly associated with LVD. Dyspnoea on exertion was the only clinical feature independently associated with LVD on logistic regression. Eight HIV infected children with LVD previously studied by Stewart²⁰ all had chronic cough, tachycardia, tachypnoea, hepatosplenomegaly and difficulty in breathing.

The clinical features of the children with RV dilatation in this study were non-specific. Bannerman *et al.*⁸ previously found that RV dilatation and hypertrophy were significantly associated with chronic cough, respiratory distress and cyanosis.

All the 3 children with cor pulmonale in this study had chronic cough, easy fatigability, loud P2 and digital clubbing, and had received a full course of anti-tuberculous drugs at least once with little or no improvement.

Of the 5 children with PE in this study, only one child with moderate PE and endomyocardial fibrosis was clinically suspected before echocardiography on the basis of muffled heart sounds. One of the children with PE had disseminated Kaposi's sarcoma. Four of the 5 children with PE had chronic cough and were being investigated for pulmonary tuberculosis, but none of them had fibrinous strands in the PE on echo that are characteristic of tuberculosis²⁴.

Conclusions

1. Over 50% of children in this study had heart disease and those mostly affected had symptomatic HIV disease.
2. The commonest heart abnormalities detected were sinus tachycardia (21%), LVD (17%) and RV dilatation (14%).
3. The clinical features of heart abnormalities in children with HIV infection were non-specific. However, children with symptomatic HIV disease having easy fatigability and dyspnoea on exertion were likely to have LV systolic dysfunction.

Recommendations

1. Children with symptomatic HIV infection should be evaluated for heart diseases.
2. Left ventricular systolic dysfunction should be highly suspected in children with symptomatic HIV disease having easy fatigability and dyspnoea on exertion.

Acknowledgements

The Austrian government through Horizont 3000 and the Nuffield foundation funded this research. We are grateful to the staff of the Department of Paediatrics & Child Health, Makerere University, PIDC and Uganda Heart Institute for their assistance during the research.

References

1. HIV/AIDS surveillance report June 2002, UNAIDS/WHO/CDC/CSR/EDC/ end 2001. Ministry of health, Uganda; pg. 22-26.
2. Lepage P, Spira R, Kalibala S, *et al.* Care of HIV infected children in developing countries. *Pediatr Infect Dis J* 1998; 17: 581-586.
3. Herskowitz A, Sharon B, Willoughby, *et al.* Cardiomyopathy associated with anti retroviral therapy in patients with HIV infection. *Ann Int Med* 1992; 116: 311-313.
4. Domanski MJ, Sloas MM, Follmann DA, *et al.* Effect of zidovudine and didanosine treatment on heart function in children infected with human immunodeficiency virus. *J Pediatr* 1995; 127: 137-146.
5. Langston C, Cooper ER, Goldfarb J, *et al.* HIV-related mortality in infants and children: data from the pediatric pulmonary and cardiovascular complications of vertically transmitted HIV (P²C²) Study. *Pediatrics* 2001; 107: 328-238.
6. Luginbuhl LM, Orav EJ, McIntosh K, *et al.* Cardiac morbidity and related mortality in children with symptomatic HIV infection. *JAMA* 1993; 269: 2869-2875.
7. De Castro S, Migiliau G., Silvestri A., *et al.* Heart involvement in AIDS: a prospective study during various stages of the disease. *Eur Heart J* 1992; 13: 1452-1459.
8. Bannerman C, Chitsike I. Cor pulmonale in children with HIV infection. *Ann Trop Paediatr* 1995; 15: 129-134.
9. Plein D, Van Camp G, Cosyns B, *et al.* Cardiac and autonomic evaluation in a pediatric population with human immunodeficiency virus. *Clin Cardiol.* 1999 Jan; 22:33-36.
10. Sherron P, Pickoff AS, Ferrer PL, *et al.* Echocardiographic evaluation of myocardial function in pediatric AIDS patients. *Am Heart J* 1985; 110: 710.
11. Issenberg HJ, Charytan M, Rubenstein A. Cardiac involvement in children with Acquired Immune Deficiency Syndrome. *Am Heart J* 1985; 110: 710.
12. Lipschultz SE, Canock S, Sanders P, *et al.* Cardiovascular manifestations of HIV infection in infants and children. *Am J Cardiol* 1989; 63: 1489-1497.
13. Lipschultz SE, Easley KA, Orav EJ, *et al.* Left ventricular structure and function in children infected with Human Immunodeficiency Virus: the prospective P2C2 HIV Multicenter Study. *Circulation* 1998; 97: 1246-1256.
14. Lewis W, Grody WW. AIDS and the heart: review and consideration of pathogenetic mechanisms. *Cardiovascular Pathol* 1992; 1: 53-65.
15. Steigman CK, Anderson DW, Maher AM, *et al.* Fatal cardiac tamponade in AIDS and epicardial kaposi's sarcoma. *Am Heart J* 1989; 116: 1105-1107.
16. Antia AU, Wilkinson JL, Jaiyesimi F. The cardiovascular system. Paediatrics in the tropics. Blackwell. London. 1991; chapter 11: pg. 233-273.
17. Vogel RL., Alboliras E.T., McSherry G.D., *et al.* Congenital heart defects in children of HIV positive mothers. *Circulation* 1988; 78: II-17.
18. Starc TJ, Lipschultz SE, Easley K, *et al.* Incidence of cardiac abnormalities in children with HIV infection: the prospective P2C2 HIV study. *J Pediatr* 2002; 141; 327-335.
19. Lipschultz SE, Luginbuhl LM, McIntosh K, *et al.* Cardiac morbidity and mortality in children with HIV infection. *Circulation* 1992; 86: I-362.
20. Stewart JM, Kaul A, Gromisch DS, *et al.* Symptomatic cardiac dysfunction in children with human immunodeficiency virus infection. *Am Heart J* 1989; 117: 140-144.
21. Lepage P, Spira R, Kalibala S, *et al.* Care of HIV infected children in developing countries. *Pediatr Infect Dis J* 1998; 17: 581-586.
22. Steinhertz L, Brochstein J, Robins J. Cardiac involvement in Congenital Acquired Immunodeficiency Syndrome. *Am J Dis Child* 1986; 140: 1241-1244.
23. Kavanaugh-McHugh AL, Ruff AJ, Rowe S, *et al.* Cardiac abnormalities in a multi-center interventional study of children with symptomatic HIV infection. The ACTG 043. *Pediatr Res* 1991; 28: 1040.
24. Chia BL, Choo M, Tan A, *et al.* Echocardiographic abnormalities in tuberculous pericardial effusion. *Am Heart J* 1984; 107: 1034.
25. Anderson DW, Virmani R. Emerging patterns of heart disease in HIV infection. *Human Pathol* 1990; 21: 253-259.