

Afr. J. Biomed. Res. Vol. 26 (May 2023); 291-296

Research article

# Effects of *Vernonia amygdalina* Delile and *Baccharoides tenoreana* Olive on Biochemical and Histological Markers of Liver and Kidney damage in Alloxan-Induced Diabetic Rats

## \*Attama S.C.<sup>1,3</sup>, Aba P.E.<sup>1</sup>, Asuzu C.U.<sup>2</sup>, Asuzu I.U.<sup>1</sup>

<sup>1</sup>Department of Veterinary Physiology and Pharmacology, University of Nigeria, Nsukka, Nigeria. <sup>2</sup>Department of Plant Science and Biotechnology, University of Nigeria, Nsukka, Nigeria. <sup>3</sup>Department of Veterinary Pharmacology and Toxicology, Federal University of Agriculture, Abeokuta, Nigeria.

## ABSTRACT

This study assessed the status of the liver and the kidneys following injury by alloxan monohydrate and treatment with *Vernonia amygdalina* (VA) and *Baccharoides tenoreana* (BT). Total of 30 male Albino Wistar rats assigned into 6 groups (A-F) of 5 rats per group were used. Forty-eight hours following administration of alloxan monohydrate to groups B-F rats, groups C-E were treated with VA, BT and combination of VA and BT respectively while group F rats received glibenclamide. Both groups A and B were administered distilled water. The treatments were daily for 21 days. On day 21, serum samples for determination of hepato-renal biochemical indices were collected. The liver and kidney tissues were also collected. The results indicated significantly elevated activities of ALT, ALP and levels of Creatinine and urea in group B rats (induced untreated) compared to the normal control group while the groups treated with the extracts especially VA showed significantly reduced activities and levels of the analytes when compared to those of the induced untreated group. Liver and kidney photomicrographs of induced untreated rats showed degenerations and necrosis of the hepatocytes and tubular epithelial cells respectively while those of the rats treated with the extracts appeared comparable to those of the normal control rats. Both VA and BT protected the liver and kidney against injury by alloxan monohydrate separately; however, combination of VA and BT did not offer a better protection.

Keywords: Vernonia amygdalina, Baccharoides tenoreana, Alloxan, Hepato-renal damage markers, Histopathology,

\*Author for correspondence: Email: samuelchijioke16@gmail.com; Tel: +234-7039516482

Received: August 2022; Accepted: January 2023

DOI: 10.4314/ajbr.v26i2.19

## **INTRODUCTION**

The liver and the kidneys are very important organs in the body. The liver cells (hepatocytes) are saddled with the responsibility biotransformation of of xenobiotics. detoxification harmful substances, of storage and immunological functions (Aba and Asuzu, 2015). The kidneys on the other hand, mainly play excretory role and maintains homeostasis. They are important in excretion of urea in the form of urine and in tubular reabsorption of water and electrolytes (Marseric, 2009).

Serum biochemical markers of hepato-renal injuries or dysfunctions have been well studied. Insults to hepatocytes usually manifest in the form of elevated serum activities of certain enzymes that are usually resident in the hepatocytes. These enzymes include: Alanine aminotransferase, Aspartate aminotransferase and alkaline phosphatase (Ramaiah, 2011; Udem and Asogwa, 2011). They can as well manifest in the form of compromised functions. For instance, the inability of the liver to conjugate bilirubin or synthesize albumin will show as unconjugated hyperbilirubinaemia or hypoalbuminaemia respectively (Thapa and Walia, 2007). Creatinine and urea are usually the indicators of renal damage. Under physiologic conditions, the kidneys excrete urea and clear the plasma of creatinine (Marseric, 2009). However, when the kidneys are compromised, the plasma levels of creatinine and urea buildup (Braide and Anika, 2009).

Diabetes mellitus is a metabolic disease that has been shown to affect the kidneys (diabetic nephropathy) and the liver (diabetic hepatopathy) (Sara *et al.*, 2012). Alloxan monohydrate is a diabetogenic substance used to induce experimental Diabetes mellitus (Lenson, 2008). It generates free radicals that destroy the pancreatic islet cells including beta cells that are responsible for insulin production. Insulin is a hormone that literally "drags" glucose from the blood circulation to the cells (Akuodor, 2014). Thus reduced insulin production entails accumulation of glucose in the blood (hyperglycemia) which occasions Diabetes mellitus (Lenson, 2008). Studies have also shown that the free radicals generated by alloxan monohydrate are also capable of attacking other organs such as the liver and kidneys (El –Demardash *et al.*, 2005).

Vernonia amygdalina and Baccharoides tenoreana are tropical African vegetables that belong to the family Asteraceae or Compositae (Burkil, 2000). They are known as bitter leaf in English. However, the latter is less bitter than the former (Ijeh and Egedigwe, 2010). The vegetables have enormous nutritional and medicinal properties. Other researchers reported that Vernonia amygdalina possesses phytochemicals such as flavonoids, saponins, tannins, steroids, alkaloids, triterpenoids, reducing sugar and cardiac glycosides while Baccharoides tenoreana possesses saponins, tannins, anthraquinones, cardenolides (Ogundare et al., 2010; Usunobun, 2016; Eze et al., 2020). When these phytochemicals are ingested by animals, they exhibit various pharmacological and biochemical actions (Usunobun et al., 2015). Flavonoids for instance have been reported to interfere with the activities of the enzymes involved in ROS generation, quenching of free radicals, chelating transition metals and rendering them redox inactive in the fenton reaction (Aiyegoro and Okoh, 2009; Omoregie et al., 2011).

Studies show that *Vernonia amygdalina* possesses both hypoglycemic and antioxidant activities (Aba and Okenwa-Ani, 2015). Anti-diabetic effects of *Baccharoides tenoreana* have been also documented (Attama *et al.*, 2021). This study was undertaken to investigate a possible hepato-renal protection of alloxan-induced rats treated with aqueous extracts of *Vernonia amygdalina* and *Baccharoides tenoreana* separately and in combination and to compare the strengths of such protections.

## MATERIALS AND METHODS

**Reagents and chemicals:** This study was carried out using these chemicals and reagents: Alloxan monohydrate (Sigma Aldrich, UK); Glibenclamide (Hovid Hong Kong); Aminotransferase activity assay kit (ab105135) (Biovison, Abcam company, Cambridge UK); Alkaline phosphatase kit (ab83369) (Biovison, Abcam company, Cambridge UK); Bilirubin assay kit (Sigma Aldrich, UK); Creatinine assay kit (Sigma Aldrich, UK); Urea assay kit (Sigma Aldrich, UK) . All the chemicals used are of good analytical grades.

**Experimental animals:** Thirty male Albino Wistar rats weighing between 170-190 g were used for this study. The rats were purchased from the laboratory animal house belonging to the Department of Veterinary Physiology and Pharmacology, University of Nigeria Nsukka. They were acclimatized for a period of two weeks, during which they were kept in a stainless wire mesh cage and fed with grower feed (Vital<sup>®</sup>) and clean water *ad libitum*.

**Ethical approval:** Ethical approval was given by the Institutional Animal Care and Use Committee, Faculty of Veterinary Medicine, University of Nigeria Nsukka with the approval number: FVM-UNN-IACUC-2020-0266.

**Plant collection and extraction:** *Vernonia amygdalina* and *Baccharoides tenoreana* leaves were collected and extracted according to the method described in our previous study (Attama *et al.*, 2021). Briefly, the leaves were purchased during rainy season from Ogige Market, Nsukka and

identified at Bioresources Development and Conservation Programme (BDCP), Aku Road, Nsukka, Enugu State, Nigeria. The Voucher Specimens (V. amygdalina: INTERCEED/41 B. tenoreana: INTERCEED/2619) were kept at the herbarium. Nsukka is located between Latitude 6° 5' and 6° 24' north and Longitude7° 23' and 7° 45' east in the south-east geopolitical zone (Federal Republic of Nigeria official gazette). The leaves were dried and pulverized into powder after removal of any foreign matter. Cold maceration method using distilled water was used. The pulverized materials were soaked in distilled water for 48 h with intermittent shaking after every 2 h. Thereafter, they were filtered using NO 1 Whiteman filter paper to obtain the filtrate (aqueous extract). The aqueous extract was lyophilized and kept in airtight amber colored bottles and stored in refrigerator at 4 °C pending use.

The aqueous leave extracts of VA and BT gave a yield of 12.4 g (6.20% w/w) and 12.7 g (6.35% w/w) respectively.

Experimental protocol: The experimental procedure adopted in this study is similar to the one reported in our previous study [20]. Briefly, the rats (30) were assigned into six (6) groups of five (5) rats in each group. Alloxan monohydrate was intraperitoneally administered to groups B-F at the dose of 160 mg/kg following 16 h fasting, while rats in group A served as normal control. Forty eight hours (48 h) following alloxan monohydrate administration and upon confirmation of fasting blood glucose level  $\geq$  126 mg/dl, the rats were treated as shown in Table 1. The treatments were administered daily for 21 days via the oral route. At the end of 21 days duration of the study, serum samples for the assay of biomarkers of hepato-renal damage (Alanine aminotransferase, Alkaline phosphatase, total and direct bilirubin, Creatinine, Urea) were collected. The liver and kidney tissues were also collected for histopathology studies.

Table 1

Experimental grouping and treatments

Group	Treatment					
А	Un-induced but treated with 10 ml/kg distilled water					
	(Normal control)					
В	Induced and treated with 10 ml/kg distilled water					
	(Negative control)					
С	Induced and treated with 200 mg/kg Vernonia					
	amygdalina					
D	Induced and treated with 200 mg/kg Baccharoides					
	tenoreana					
Е	Induced and treated with 100 mg/kg Vernonia					
	amygdalina & 100 mg/kg Baccharoides tenoreana					
F	Induced and treated with 2 mg/kg Glibenclamide					
	(Standard control)					

**Sample collections:** Blood samples for determination of serum biochemical markers of liver (alanine aminotransferase, alkaline phosphatase, total and direct bilirubin) and kidney (creatinine, urea) damages were collected via the retrobulbar plexus of the medial canthus of the eye. The blood samples were centrifuged at 10,000 g for 10 min. Thereafter, the sera for determination of the parameters were decanted. The liver and kidney tissues were excised for histopathology studies

following humane euthanasia of the rats under chloroform anaesthesia.

## RESULTS

**Determination of serum biochemical parameters: Serum** Alanine aminotransferase (ALT) activity was determined by the Reitman-Frankel spectrophotometric method (Reitman and Frankel, 1957; Colville, 2002; Aba and Okorie- Kanu, 2017). The phenolphthalein monophosphate method was used to determine the alkaline phosphatase (ALP) activity (Klein *et al.*, 1960; Coville, 2002). Conjugated and total bilirubins were assayed according to the method of Doumas *et al.* (1971). The creatinine assay was according to the method of Blass *et al.* (1974). Serum urea was assayed according to Urease-Berthelot Method (Fawcett and Scott, 1960; Drury *et al.*, 1967).

**Histopathological investigation:** The histopathological studies of the liver and kidney tissues were done using the method of Drury *et al.* (1967).

**Data analysis:** The data generated for this study were analyzed using SPSS version 20 of One-way Analysis of Variance (ANOVA). Duncan's Multiple Range post hoc test was used to separate the variant means. P < 0.05 was accepted as being significant. Results were expressed as Mean  $\pm$  standard error of the mean (SEM) and presented in tables.

The Effects of the aqueous leaf extract of Vernonia amygdalina and Baccharoides tenoreana on liver and kidney function of alloxan-induced diabetic rats: The alanine aminotransferase (ALT) and alkaline phosphatase (ALP) activities of the diabetic untreated rats (group B) were significantly (p<0.05) higher than those of the normal control rats (group A) and the group treated with Vernonia amygdalina. The ALP activity of the group treated with VA or the combination of VA and BT was statistically similar (p>0.05) to that of the negative control rats. The direct bilirubin values were significantly (p<0.05) higher in the treated groups compared to the negative control group. The creatinine and urea values of the negative control rats were significantly (p<0.05) higher than those of the normal control, VA and glibenclamide-treated groups (Table 2).

The in vitro Antioxidant activity of Vernonia amygdalina and Baccharoides tenoreana using DPPH model: Results of the *in vitro* antioxidant activities using DPPH model showed that the antioxidant activities of both VA and VC aqueous extracts were linear in increasing concentrationdependent manner. The antioxidant activities of VA and VC at 400  $\mu$ g/ml were 60.87% and 48.84% respectively while ascorbic acid; the standard reference recorded an antioxidant activity of 91.68% at 400  $\mu$ g/ml (Fig 1).

## Table 2:

The effects of the aqueous leaf extract of *Vernonia amygdalina* and *Baccharoides tenoreana* on liver and kidney function of alloxan-induced diabetic rats.

GROUP	ALT (Iµ/L)	ALP (Iµ/L)	D.BIL (mg/dl)	T. BIL (mg/dl)	UREA (mg/dl)	CREAT (mg/dl)
А	26.67 ±1.70 <sup>a</sup>	$48.00\pm2.00^{\mathrm{a}}$	1.35±0.00°	2.46±0.07 <sup>a</sup>	44.00±3.6 <sup>a</sup>	1.53±0.09 <sup>a</sup>
В	$38.33\pm3.71^d$	61.67±1.33°	0.92±0.05 <sup>a</sup>	2.84±0.07 <sup>b</sup>	100.00±4.36 <sup>e</sup>	$3.00 \pm 0.15^{d}$
С	$28.00\pm3.21^{b}$	52.33±1.67 <sup>b</sup>	1.31±0.06 <sup>bc</sup>	2.57±0.16 <sup>ab</sup>	71.33±5.78°	2.37±0.28°
D	35.33±2.40°	56.33±2.03 <sup>bc</sup>	1.19±0.02 <sup>b</sup>	2.68±0.14 <sup>ab</sup>	83.33±4.81 <sup>d</sup>	2.63±0.12 <sup>cd</sup>
Е	$35.33 \pm 2.40^{\circ}$	59.57±2.60°	1.18±0.02 <sup>b</sup>	2.82±0.00 <sup>ab</sup>	95.00±2.08 <sup>de</sup>	2.67±0.12 <sup>cd</sup>
F	27.33 ±2.20 <sup>ab</sup>	48.00±2.52 <sup>a</sup>	1.33±0.05°	2.55±0.16 <sup>ab</sup>	61.67±2.33 <sup>b</sup>	1.97±0.14 <sup>b</sup>

Superscripts a, b, c, d and e indicate significant difference at  $P \le 0.05$  down the columns (across the groups). ALT: Alanine aminotransferase; ALP: Alkaline phosphatase; D. BIL: Direct Bilirubin; T. BIL: Total Bilirubin; CREAT: Creatinine.

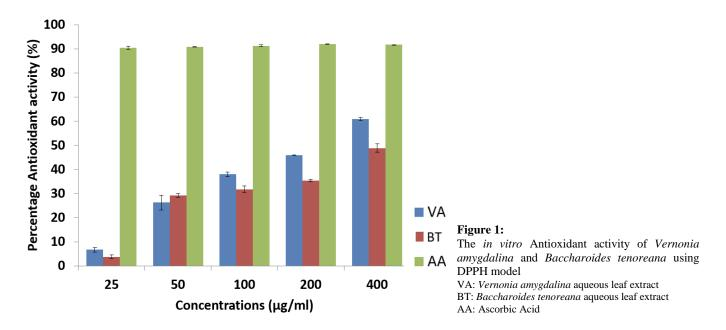

Afr. J. Biomed. Res. Vol. 26, No.2 (May) 2023

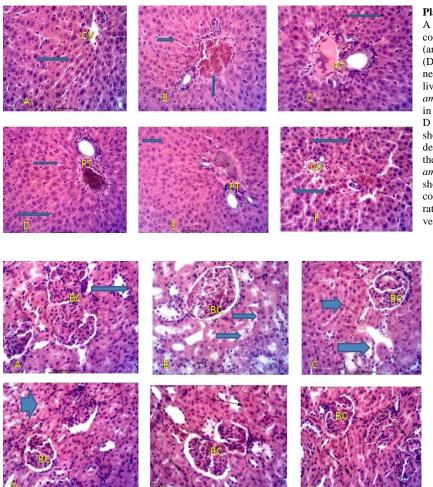

#### Plate 1

A -Photomicrograph of the liver of group A rats (Normal control) showing central vein (CV) and hepatocytes in cords (arrows); B -Photomicrograph of the liver of group B rats (Diabetic untreated) showing few areas of degeneration and necrosis of hepatocytes (arrows); C -Photomicrograph of the liver of group C rats (Diabetic + 200 mg/kg of Vernonia amygdalina) showing the portal triad (PT) and hepatocytes in cords (arrows); D –Photomicrograph of the liver of group D rats (Diabetic + 200 mg/kg of Baccharoides tenoreana) showing some components of the portal triad (PT) and few degenerate hepatocytes (arrows); E -Photomicrograph of the liver of group E rats (Diabetic + 100 mg/kg of Vernonia amygdalina & 100 mg/kg of Baccharoides tenoreana ) showing the portal triad and few degenerate hepatocytes in cords (arrows); F - Photomicrograph of the liver of group F rats (Diabetic + 2 mg/kg Glibenclamide) showing the central vein and hepatocytes in cords (arrows). H&E X400

#### Plate 1

(arrows.). H&E X400

A: Photomicrograph of kidney of group A rats (Normal control) showing the bowman's corpuscles (BC), B: Photomicrograph of kidney of group B rats (Diabetic untreated) showing the bowman's corpuscles (BC) and areas of convoluted tubular epithelial cell necrosis (arrows), C: Photomicrograph of kidney of group C rats (Diabetic + 200 mg/kg of Vernonia amygdalina) showing the bowman's corpuscles (BC) and convoluted tubules with normal epithelial cells (arrows), D: Photomicrograph of kidney of group D rats (Diabetic + 200 mg/kg of Baccharoides tenoreana) showing the bowman's corpuscles (BC) and convoluted tubules with few necrotic epithelial cells (arrows), E: Photomicrograph of kidney of group E rats (Diabetic + 100 mg/kg of Vernonia amygdalina & Baccharoides tenoreana) showing the bowman's corpuscles (BC) and convoluted tubules with normal epithelial cells (arrows), F: Photomicrograph of the kidney of group F rats (Diabetic + 2 mg/kg Glibenclamide) showing the bowman's corpuscles (BC) and convoluted tubules with normal epithelial cells

The liver photomicrograph of alloxan-induced diabetic rats treated with aqueous leaf extract of Vernonia amygdalina and Baccharoides tenoreana: The liver photomicrograph of the group B rats showed areas of degeneration and necrosis of the hepatocytes. The hepatocytes of the glibenclamide-treated rats (group F) and those treated with VA (group C) appeared normal and comparable to that of the normal control rats. Few areas of hepatocyte degenerations were seen in the group treated with BT and combinations of VA and BT (Plate 1).

The Kidney photomicrograph of alloxan-induced diabetic rats treated with aqueous leaf extract of Vernonia amygdalina and Baccharoides tenoreana: The results of the kidney photomicrograph of the diabetic untreated rats showed tubular epithelial degenerations and necrosis. Few areas of degenerations were also seen in the kidney photomicrograph of the rats treated with BT. The renal histo-architecture of the normal control rats were similar to those treated with VA and glibenclamide (Plate 2).

## DISCUSSION

Increase in the activities of ALT and ALP in the alloxaninduced and untreated rats (group B) indicate a harmful effect of alloxan monohydrate in the hepatocytes. Studies had earlier shown that the free radicals emanating from alloxan monohydrate could cause harm to the liver (El -Demardash et al., 2005). Vernonia amygdalina (VA) ameliorated the damaging effects of alloxan monohydrate in the liver as evidenced by reduced activities of ALT and ALP in the VAtreated rats (Onvema et al., 2006; Palsamy and Subramanian, 2008). Other researchers have also submitted the ameliorative effects of VA in alloxan-induced diabetic rats (Atangwho et al., 2007; Aba and Okenwa- Ani, 2015). Antioxidant and hepatoprotective effects of VA have also been reported (Minari, 2012). The mitigation of hepatic injury by the aqueous extract of VA could be attributed to the antioxidant properties possessed by VA.

The present study reports the antioxidant activity of VA at 400 g/ml using DPPH model to be 60.87%. Antioxidants are known to mop up free radicals or reactive oxygen species (Devasagayam et al., 2004). These activities of VA seem to have been dampened when combined with Baccharoides tenoreana (BT). We submit that this could probably be because the antioxidant potential of the aqueous extract of the BT was way below that of the VA as also reported by the present study. The aqueous extract of BT recorded antioxidant activity of 48.84% on DPPH photometric assay method.

Direct bilirubin values of all the treated rats were significantly higher when compared to that of the negative

control rats. This indicates that the extracts (VA and BT) improved hepatic function of conjugation. Bilirubin is a byproduct of RBC metabolism. The unconjugated bilirubin is carried by albumin to the liver for conjugation into bilirubin diglucuronide (direct or conjugated bilirubin) (Murray, 2000; Thapa and Walia, 2007). Elevating the values of direct bilirubin by the aqueous extract of VA and BT implies that the extract improved hepatic function.

The values of creatinine and urea were significantly raised in the alloxan-induced rats than in the treated groups. Creatinine and urea are reliable markers of kidney functions (Mukinda and Eagles, 2010). Elevations in the plasma levels of urea and creatinine only portends kidney damage. The rats treated with the extracts (VA and BT) and glibenclamide recorded significantly lower plasma levels of urea and creatinine indicating mitigation of kidney damage. This finding is in agreement with the submissions of other researchers who also reported the positive/curative effects of *Vernonia amygdalina* on the kidneys of diabetic rats (Onyema *et al.*, 2006). The rats treated with combination of VA and BT however, did not show a better protection when compared to either of the extracts alone.

The photomicrographs of both the liver and the kidneys of the induced untreated rats (group B) present lesions of degeneration and necrosis of the hepatocytes and renal tubular epithelial cells respectively. This implies that alloxan monohydrate is capable of causing degenerative and necrotic injuries to both the liver and the kidneys. The finding is also in alliance with the submissions of earlier researchers (El -Demardash et al., 2005; Onyema et al., 2006). The observations of reduced and or absence of lesions in the liver and kidney photomicrographs of the induced and treated groups also show that the aqueous extracts mitigated hepatorenal injuries occasioned by alloxan monohydrate administration. However, the aqueous extract VA appeared to be more effective in protecting injuries to the liver and kidney histo-architectures when compared to its counterpart, the BT alone and in combination with VA.

In conclusion, the aqueous extracts of *Vernonia* amygdalina delile and *Baccharoides tenoreana olive* mitigated hepato-renal injuries occasioned by administration of alloxan monohydrate. The protection given by *Vernonia* amygdalina delile however, was more pronounced compared to that offered by either *Baccharoides tenoreana olive* separately or in combination with *Vernonia* amygdalina.

## Author's contributions:

This work was carried out in collaboration between all authors. PE and SC conceptualized this project, IU and PE drafted the experimental design. SC performed the literature search. PE, SC and CU set up all the laboratory experiments, collected the raw data and also drafted the first manuscript. PE and IU managed manuscript revisions. SC and PE performed data analysis. PE, SC, CU and IU participated in final manuscript writing and revisions. All authors read and approved the final manuscript.

## Acknowledgements

The authors would like to acknowledge the assistances offered by the staff of the Department of Veterinary Physiology and Pharmacology and those of the Plant Science and Biotechnology, University of Nigeria, Nsukka.

## REFERENCES

Aba PE and Okorie-kanu CO (2017). Changes in some biochemical parameters of alloxanized rats administered with varying concentrations of quail egg solution. Journal of complementary and integrative medicine 14(3):0018.

Aba PE, Asuzu, IU (2015). Effects of Administration of Methanol Root Bark Extract of Cussonia arborea on Serum Biochemical Markers of Liver Damage and Histomorphology of Liver of Alloxan-induced Diabetic Rats. British J. Pharmaceut. Res 8(6):1-10.

Aba PE, Okenwa-Ani CP (2015). Biochemical Effects of Methanolic Extracts of Vernonia amygdalina and Gongronema latifolia on Alloxan-induced Diabetic Rats. British J. Pharmaceut. Res 9(2):1-10.

**Aiyegoro OA & Okoh AI (2009).** Phytochemical screening and polyphenolic antioxidant activity of aqueous crude leave extract of *Helichrysum pedunculatum*. Intl J of Mol Sci 10:4990-5001.

Akuodor GC, Udia PM, Bassey A, Chilaka KC, Okozie OA (2014). Antihyperglycemic and Antihyperlipidemic Properties of Aqueous Root Extract of *Icacina senegalensis* in Alloxan-induced Diabetic Rats. J. Acute Dis 99-103.

**Atangwho IJ, Ebong PE, Eteng MU, Eyong EU, Obi AU** (2007). Effect of *Vernonia amygdalina* Del Leaf on Kidney Function of Diabetic Rats; Int. J. Pharm. 3(2):143-148.

Attama S C, Aba PE, Asuzu CU, Asuzu IU (2021). Comparative studies on the hypoglycemic and antioxidant activities of *Vernonia amygdalina* delile and *Baccharoides tenoreana* olive in alloxan-induced hyperglycemic rats. Clinical Phytoscience 7: 91.

**Blass KG, Thiebert RJ, Lam LK (1974).** A Study of the Mechanism of the Jaffe Reaction: J Clin Biochem 12:336 – 343. **Braide LM, Anika SM (2009).** Environmental Toxicology, 1<sup>st</sup> edition SNAAP Press Ltd, Enugu Pp 89-99

**Burkill HM (2000).** The Useful Plants of West Tropical Africa, 2<sup>nd</sup> edn, Vol. 5, RoyalBotanic Gardens: Kew, United Kingdom

**Colville J (2000).** Blood Chemistry In Laboratory Procedures for Veterinary Technicians, 4<sup>th</sup> dn. Hendrix CM, Mosby, St. Louis, pp 75 – 103.

**Devasagayam TP, Tilak JC, Boloor KK, Sane KS, Ghaskadbi SS, Lele RD (2004).** Free Radicals and Antioxidants in Human Health: Current Status and Future. Prosp. JAPI. 52:794-804.

**Doumas BT, Perry BW, Sasse EA, Straumfjord Jr JV (1971).** Standardization in Bilirubin Assays: Evaluation of Selection Methods and Stability of Bilirubin Solutions. Clin. Chem 19:984-993.

**Drury RA, Wallington A, Cameroun SR (1967).** "In: Carlleton's Histological Techniques". Oxford University press, New York, pp 1-420.

**El** –**Demardash FM, Yousy MV, EL-waga NIA (2005).** Biochemical Study on the Hypoglycaemic effects of Onion and Garlic in Alloxan-induced Diabetic Rats. Food chem.. Toxicity 43:57-63.

**Eze JC, Nwankwo NE, Okeke ES, Onwudiwe NN (2020).** Schistosomiasis prevention option: toxicological evaluation of Vernonia on the tissues of bulinus truncatus at different pH conditions. Heliyon 6(8):04796.

Fawcett JK, Scott JE (1960). A Rapid and Precise Method for the Determination of Urea. J Clin. Pathol 13:156-159.

**Federal Republic of Nigeria Official Gazette (2009).** The Federal Government Printer Lagos. FGP 95/62007/1000

**Ijeh II, Egedigwe AC (2010).** Effect of Dietary Incorporation of *Vernonia colorata* (Willd) Leaves on Blood Lipid Profile of Albino rats. Int. J Biol. Chem 4(1):100-106.

Klein B, Read PA, Babson AL (1960). Rapid Method for the Quantitative Determination of Serum Alkaline Phosphatase. Clin. Chem 6:269-275.

**Lensen S (2008).** Mechanism of Alloxan and Streptozocin induced diabetes. Diabetologia 51(2):216-226.

**Marseric, O (2009).** Glucose control by the kidney: an emerging target in diabetes. Am. J. Kidney Dis 53:875-883.

Minari JB (2012). Hepatoprotective effect of Methanolic extract of *Vernonia amygdalina* Leaf. J. Nat. Prod 5:188-192.

**Mukinda JT, Eagles FK (2010).** Acute and subchronic Oral Toxicity Profile of Aqueous Extract of *Pohygala fruitcosa* in Female Mice and Rats. J. Ethnopharmacol 128:236-240.

**Murray RK (2000).** Porphyrins and Bile Pigment: In metabolism of Proteins and Amino Acids. Harpers Biochemistry, 25<sup>th</sup> edition, Mc Graw-Hill Publishers 359-374

**Ogundare AO, Adetuyi FC, Akinyosoye FA (2010).** Antimicrobial activities of *Vernonia tenoreana*. African Journal of Biotech. 5(18): 1663-1668.

**Omoregie ES, Osagie AU, Iruolaje EO (2011).** *In vitro* antioxidant activity and the effect of methanolic extracts of some local plants on nutritionally stressed rats. Pharmacologyonline 1:23-56. doi:

**Onyema OO, Farombi EO, Emerole GO, Ukoha AI, Onyeze GO (2006).** Effect of Vitamin E on Monosodium Glutamate Induced Hepatotoxicity and Oxidative Stress in Rats. Indian J. Biochem. Biophys 43:20-24.

**Palsamy P and Subramanian S (2008).** Resverastrol, a natural phytoalexin, normalizes hyperglycemia in streptozotocinnicotinamide induced experimental diabetic rats. Biomedicine And Pharmacotherapy 62(9):598-605.

**Ramaiah, SK (2011).** Preclinical safety assessment: current gaps, challenges and approaches in identifying translatable biomarkers of drug-induced liver damage. Clin. Lab. med. 31:161-172.

**Reitman S, Frankel S (1957).** A Colorimetric Method for Determination of Serum Glutamic Oxaloacetic and Glutamic Pyruvic Transaminase. American J. Clin. Pathol 28:56 – 62.

**Sara M, Luca M, Francesco V, Giacomo L, Fabio M (2012).** Glycogenic Hepatopathy Associated with Type 1 Diabetes Mellitus as a Cause of Recurrent Liver Damage. Annals Hepatol 11(4):554-558.

Thapa, BR, Walia A (2007). Liver Function Tests and their Interpretation. Indian J. Pediatr 74:663-671.

**Udem SC and Asogwa O (2011).** Effects of haematological and biochemical parameters in albino mice fed Ipoma batatas leaf aqueous extract. Comparative Clin. Path. 20(5):475-479.

**Usunobun U, Okolie PN (2016).** Phytochemical analysis and proximate composition of *Vernonia amygdalina*. International Journal of Scientific World 4(1): 11-14.

Usunobun U, Okolie PN, Anyawu GO, Adegbeji AJ, Egbarevba ME (2015). Phytochemical screening and proximate composition of Annona muricata leaves. Europian Journal of Botany Plant Science and Phytology 2(1):18-28.