CASE REPORT / CAS CLINIQUES

A CASE OF ISCHAEMIC STROKE FOLLOWING CERASTES CERASTES SNAKE BITE IN LIBYA

UN CAS RARE D'ACCIDENT VASCULAIRE CEREBRAL ISCHEMIQUE APRES MORSURE DE SERPENT CERASTES CERASTES EN LIBYE

OZEN Selin ¹ GUZEL Sukran ¹

> Başkent University Faculty of Medicine, Department of Physical Medicine and Rehabilitation, Ankara, Turkey

E-Mail Contact - OZEN Selin:selinhassan@hotmail.com

Keywords: C.cerastes, hemiplegia, ischaemia, snake, stroke,

ABSTRACT

Background:

Cerastes cerastes is a venomous species of viper native to the deserts of northern Africa and parts of the Middle East. Reported cases of ischaemic stroke following a Cerastes cerastes bite are extremely few. Here we describe a case of ischaemic stroke occurring four days after envenomation by C.cerastes.

Case presentation:

A 26-year-old male was admitted to our rehabilitation unit with a history of ischaemic stroke and right sided hemiplegia. Four months previously he had been bitten by a C.cerastes viper in Libya. Four days after envenomation the patient developed sudden onset of aphasia and right sided weakness. Brain magnetic resonance imaging (MRI) revealed ischaemia in the territory of the left middle cerebral artery. On admission to our hospital, routine blood tests, coagulopathy and vasculitis screening was normal. Colour doppler ultrasound imaging of the carotid and vertebral arteries, MR angiography, transthoracic and transoesophageal echocardiography and Holter electrocardiogram were normal. A daily dose of aspirin 100 mg and physical therapy program was commenced.

Conclusion:

Only three cases of ischaemic stroke following C.cerastes bite have been reported in the literature. Hypotension, endothelial injury, hypercoagulability and vasculitis have been suggested as possible mechanisms for its occurrence. This probable case of stroke due to envenomation shows that stroke may occur as late as four days after the snake bit and highlights the importance of early administration of antivenom. Patient education on this subject maybe considered an important public health issue in areas of Africa and Asia in which viper bites occur.

INTRODUCTION

Cerastes cerastes, also known as the horned desert viper, is a venomous species of viper native to the deserts of northern Africa and parts of the Middle East which has also been sighted in the Indian subcontinent (9,4). A handful of cases of ischaemic stroke occurring after viper envenomation have been reported in the literature (6,13,15). However, reported cases of ischaemic stroke following a C.cerastes bite are extremely few.

Here we describe a case of ischaemic stroke ensuing four days after envenomation which highlights the importance of administering antivenom as soon as possible, even if the patient is initially asymptomatic, in order to reduce the risk of development of rare but significant neurological sequelae.

CASE PRESENTATION

A twenty-six-year-old male was admitted to our rehabilitation unit with a history of ischaemic stroke and right sided hemiplegia. Four months previously he had been working in a desert in western Libya when he was bitten on the medial aspect of his left foot by a horned desert viper. Four days later, the patient experienced sudden onset of right sided weakness with difficulty in speaking and was admitted to hospital. Brain magnetic resonance imaging (MRI) revealed ischaemia in the territory of the left middle cerebral artery (Figure 1). The patient was treated in the intensive care unit. Details of the patient's initial investigatory findings and the treatment applied were unobtainable. The patient had no significant past medical history.

On admission to our clinic, examination revealed a motor aphasia with a right sided hemiplegia. According to the Brunnstrom recovery stages (3), the motor function of the right upper extremity was stage 2, right hand stage 2 and right lower extremity stage 3. According to the modified Ashworth scale (2), there was grade two spasticity of the right elbow flexors and extensors, grade 1 spasticity of the right finger flexors and grade 2 spasticity of the ankle plantar flexors. The patient was able to walk unaided with right sided foot drop.

Routine blood tests were normal. Ferritin, vitamin B12 and homocysteine levels were within the normal range. Coagulation screening including prothrombin time, fibrinogen levels, factor V, VIII, anti thrombin III, protein C and S levels were within the normal range. Active protein C resistance ratio was slightly above the normal limit at 1.24 (normal range 0.8-1.2). The patient had a borderline positive anti-nuclear antibody test (1/100 nucleolar +), and was negative for rheumatoid factor and anti-cyclic citrullinated peptide antibodies. Anti-extractable nuclear antigen antibodies (anti Sjögren syndrome A [Ro], Anti Sjögren syndrome B [La], anti-double stranded deoxyribonucleic acid, anti-Smith, anti-ribonucleoprotein) and human leukocyte antigen B27 surface antigen were also negative. Antineutrophil cytoplasmic antibody (cANCA, pANCA) titres were low and anticardiolipin IgG and IgM antibodies and lupus anticoagulant screening was negative. Following consultation with the Neurology department, colour doppler ultrasound imaging of the carotid and vertebral arteries, echocardiography (echo) and twenty-four hour Holter electrocardiogram were performed, all of which were normal. A transoesophageal echocardiogram was also performed to clearly view the posterior cardiac structures and rule out the presence of a patent foramen ovale. A brain MRI revealed findings consistent with chronic ischaemia in the territory of the left middle cerebral artery (Fig.1). A daily dose of aspirin 100 mg was commenced. The patient commenced a physical therapy program of range of motion, strengthening and stretching exercises alongside robotic gait training.

DISCUSSION

Taxonomically, C.cerastes belongs to the family of Viperidae and inhabits North Africa from Morocco in the northwest through Libya to Egypt in the northeast and parts of the Arabian Peninsula. Human envenomation by Viperidae resulting in haemorrhagic stroke has been widely described in the literature and is thought to occur due to disturbances in coagulation (1,16). In a study on the incidence of Bothrops Viperidae envenomation and stroke, 2.3% of bitten patients developed haemorrhagic stroke (1). However, in the same study only 0.3% of patients developed ischaemic stroke. Furthermore, only three cases of stroke following C.Cerastes Viperidae envenomation have been reported in the literature (17).

Not only is ischaemic stroke following viper envenomation rare, but the onset of stroke is mostly not within the first eight hours of the bite (1). In the patient presented here, ischaemic stroke developed as long as four days after envenomation. Hypotension, endothelial injury, hypercoagulability and vasculitis have been suggested as possible mechanisms for stroke occurrence (14,15), however this topic is still under debate (7,11). In this case, the presence of large vessel infarct is more suggestive of venom induced thrombosis rather than hypotension or vasculitis. Metalloproteinases present in snake venom activate factor X and serine proteases which are prothrombin activators. Snake venom C-type lectins can also have procoagulant properties and may trigger platelet aggregation (5).

Despite the onset of stroke occurring after envenomation, we must acknowledge that the detailed investigation into stroke aetiology took place four months' post stroke. Therefore, despite the normal laboratory findings, coagulopathy and vasculitis following envenomation cannot be ruled out as possible mechanisms for stroke occurrence. In addition, even though the chronology of events suggests that the most likely cause of stroke is envenomation, as the detailed investigatory work up was delayed, and in the absence of cerebral angiography, other stroke aetiologies such as cerebral artery stenosis, transient arrhythmias and meningovasculitis cannot be ruled out (8,18,12).

CONCLUSION

This probable case of stroke secondary to envenomation highlights that ischaemic stroke may occur even days after a C.cerastes bite in an otherwise healthy individual and underlines the importance of early administration of antivenom. Patient education on this subject maybe considered an important public health issue in areas of Africa and Asia in which vipers and viper bites are rife. Further work into the pathophysiology of stroke onset is necessary in order to develop better drug treatment.

Acknowledgment

We would like to acknowledge the Baskent University Faculty of Medicine Department of Physical and Rehabilitation Medicine

Authors' consent

All authors read and approved the manuscript for publication.

Ethics approval and consent to participate

Authors' institution does not require ethical approval for publication of a single case report. Written informed consent was obtained from the patient.

Consent for publication

Written informed consent for publication of clinical details and images was obtained from the patient.

Competing interests

The authors declare that they have no competing interests.

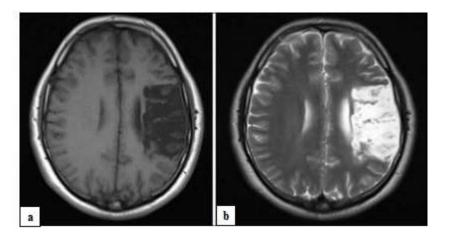

Figure 1: T1 (a) and T2 (b) weighted magnetic resonance images of the brain showing a chronic infarct in the territory of the left middle cerebral artery

REFERENCES

- 1. BENJAMÍN JM, CHÍPPAUX JP, TAMOU-SAMBO B, AKPAKPA OC, MASSOUGBODJÍ A. Successful Management of Two Patients with Intracranial Hemorrhage due to Carpet Viper (Echis ocellatus) Envenomation in a Limited-Resource Environment. Wilderness Environ Med. 2019;30(3):295-301.
- BOHANNON RW, SMITH MB. Interrater reliability of a modified Ashworth scale of muscle spasticity. Phys Ther. 1987;67:206-7.
- 3. BRUNNSTROM S. Motor testing procedures in hemiplegia: based on sequential recovery stages. Phys Ther. 1966;46(4):357-75.
- 4. DAİLY AAJ. (10.09.2019). [online] Available at: https://epaper.dailyaaj.com.pk/main/epaper. [Accessed 20.03.2918].
- 5. DOLEY R, KINI RM. Protein complexes in snake venom. Cell Mol Life Sci. 2009;66:2851-71.
- 6. GAWARAMMANA I, MENDIS S, JEGANATHAN K. Acute ischemic strokes due to bites by Daboia russelli in Sri Lanka First authenticated case series. Toxicon. 2009;54:421-8.
- 7. HOSKOTE SS, IYER VR, KOTHARI VM, SANGHVI DA. Bilateral anterior cerebral artery infarction following viper bite. J Assoc Physicians India. 2009;57:67-9.
- 8. KLOPFENSTEIN JD, PONCE FA, KIM LJ, ALBUQUERQUE FC, NAKAJI P, SPETZLER RF. Middle cerebral artery stenosis: endovascular and surgical options. Skull Base. 2005;15(3):175-89.
- 9. MCDIARMID RW, CAMPBELL JA, TOURÉ T. Snake Species of the World: A Taxonomic and Geographic Reference. 1st ed. Volume 1. Washington: Herpetologists' League 1999.
- 10. MOSQUERA A, IDROVO LA, TAFUR A, DEL BRUTTO OH. Stroke following Bothrops spp. snakebite. Neurology. 2003;60:1577-80.
- 11. MUGUNDHAN K, THRUVARUTCHELVAN K, SIVAKUMAR S. Posterior circulating stroke in a young male following snake bite. J Assoc Physicians India. 2008;56:713
- 12. NORRIS JW, FROGGATT GM, HACHINSKI VC. Cardiac arrhythmias in acute stroke. Stroke. 1978;9:392-6.
- 13. PAL J, MONDAL S, SINHA D, ETE T, ATANU CHAKRABORTY, ARIJIT NAG, GOURANGA SARKAR, BIKRAM SAHA. Cerebral infarction: An unusual manifestation of viper snake bite. Int J Med Sci. 2014;2:1180-3.
- 14. PANICKER JN, MADHUSUDANAN S. Cerebral infarction in a young male following viper envenomation. J Assoc Physicians India. 2000;48:744-5.
- 15. PAUL G, PAUL BS, PURI S. Snake bite and stroke: Our experience of two cases. Indian J Crit Care Med. 2014;18:257-8.
- 16. PÉREZ-GÓMEZ AS, MONTEIRO WM, JOÃO GAP, SOUSA JDB, SAFE IP, DAMÍAN MM, SACHETT JAG, SÍLVA IMD. Hemorrhagic stroke following viper bites and delayed antivenom administration: three case reports from the Western Brazilian Amazon. Rev Soc Bras Med Trop. 2019;18:52.
- 17. REBAHI H, NEJMI H, ABOUELHASSAN T, HASNI K, SAMKAOUI MA. Severe Envenomation by Cerastes cerastes viper: an unusual mechanism of acute ischemic stroke. J Stroke Cerebrovasc Dis. 2014;23(1):169-72.
- 18. REY V, DU PASQUIER R, MUEHL A, PÉTER O, MICHEL P. Multiple ischemic strokes due to Borrelia garinii meningovasculitis. Rev Neurol (Paris). 2010;166(11):931-4.