## CASE REPORT/CAS CLINIQUE

# PRIMARY CEREBELLAR GLIOBLASTOMA MULTIFORME WITH UNCHARACTERISTIC CLINICAL AND IMAGING FEATURES

## GLIOBLASTOME MULTIFORME CEREBELLEUX AVEC DES SIGNES CLINIQUES ATYPIQUES

KITUNGUU Peter Kithikii <sup>1</sup> KANJA Simon <sup>2</sup> OKEMWA MINDA Parmenas <sup>3</sup> ODHIAMBO OTIENO Alfred <sup>4</sup> MWANG'OMBE Nimrod Junius <sup>1</sup>

- 1. Division of Neurosurgery, Department of Surgery, Kenyatta National Hospital, University of Nairobi, Nairobi, Kenya
- 2. Department of Neurosurgery , Kenyatta National Hospital, Nairobi, Kenya
- 3. Department of Pathology, University of Nairobi, Nairobi, Kenya
- 4. Department of Diagnostic Imaging and Radiation Medicine, University of Nairobi, Kenya

E-Mail Contact - KITUNGUU Peter Kithikii : pkitunguu (at) hotmail (dot) com

*Mots clés :* Glioblastome, Cervelet *Key words:* Cerebellum, Glioblastoma, Posterior fossa

# ABSTRACT

# Introduction

Cerebellarglioblastomamultiforme (GBM) is a very uncommon adult lesion. We present a case ofcerebellar GBM and review their clinical, imaging and pathological features.

## Case presentation

We report the case of a 30 year-old Kenyan femalewith progressive headache and coordination deficits. A neurologic examination revealed the presence of cerebellar signs. Computed tomography (CT) demonstrated a well circumscribed, hemorrhagic lesion in the posterior fossa with minimalperilesionaloedemaand mild enhancement with contrast. On magnetic resonance imaging (MRI) the mass was hyperintense on T1-weighted, hypointense on T2-wieghted with minimal adjacent edema, showed blooming on gradient sequence and no restriction with diffusion. The mass had mild enhancement with gadolinium contrast. Suboccipitalcraniotomy was carried with pathologic examination revealing a highly cellular tumor with marked nuclear atypia, numerous mitoses and areas of necrosis.

## Conclusions

We report an unusual case of cerebellargliobastoma with atypical imaging findings. Cerebellarglioblastoma multiforme should be considered in the differential diagnosis of a cerebellar mass lesion.

# RESUME

# Introduction

Le glioblastome multiforme cérébelleuse (GBM) est une lésion très rare. Nous présentons un cas de GBM avec une revue clinique, radiologique et anatomo-pathologique.

# Présentation de cas

Nous rapportons le cas d'une femme kényane âgée 30 années avec des maux de tête et des déficits de coordination progressifs. Un examen neurologique a révélé la présence des signes cérébelleux. La tomodensitométrie (TDM) a visualisé une lésion bien circonscrite, hémorragique dans la fosse postérieure sans œdème péri lésionnel non rehaussé par le contraste. Sur l'imagerie par résonance magnétique (IRM) la masse était hyper intenses en T1, hypo intense en T2 avec un œdème adjacente minime, a montré la floraison sur la séquence gradient et aucune restriction à la diffusion. La masse n'a pas augmenté avec un contraste de gadolinium. Une craniotomie sous-occipitale a été réalisée avec exérèse de la tumeur. L'examen pathologique a révélé une tumeur très cellulaire avec atypies nucléaires marquées, nombreuses mitoses et des zones de nécrose.

# Conclusions

Nous rapportons un cas inhabituel de gliobastoma cérébelleux avec les résultats d'imagerie atypiques. Cérébelleuse glioblastome multiforme devrait être considérée dans le diagnostic différentiel d'une lésion de masse cérébelleuse.

# INTRODUCTION

Glioblastomas constitute approximately 15%-20% of all intracranial tumors (6) and generally occur in the fifth and sixth decades. These infiltrating tumors are located in the deep white matter or in the deep gray matter neighboring white matter, mainly in cerebral hemispheres and usually develop secondary to diffuse or anaplasticastrocytomas but can sometimes occur primarily (14)Occurrence of primary cerebellarglioblastoma multiforme (GBM) in adults is extremely rare; few cases have been published so far (3,6,2, 10,13, 9). In this paper, clinical features, imaging and pathologicalfindings of primary cerebellar GBM in a patient are reported.

# Case Report

A 30 yr old female patient, MW, presented with a 3 week history of progressively increasing headaches, vomiting and visual blurring. This was associated with a sudden exacerbation in the headache, loss of consciousness and subsequent progressive coordination deficits. Physical examination was remarkable for diplopia, papilledema and truncal ataxia.

Non contrast-enhanced computed tomography (CT) demonstrated a well circumscribed, hemorrhagic lesion in the posterior fossa with little perilesionaloedema. The massenhanced minimally with contrast and compressed the 4th ventricle with resultant dilatation of the proximal ventricular system. Magnetic resonance imaging (MRI) demonstrated a midline cerebellar mass that washyperintense on T1-weighted, predominantly hypointense on T2-wieghted with minimal adjacent edema and hypointense on FLAIR (Figures1-3). It showed blooming on gradient sequence and no restriction with diffusion. The mass had minimal enhancement after administration of gadolinium.

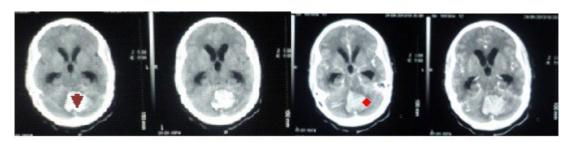

Figure 1: Pre- and post-contrast computed tomography (CT) showing a well circumscribed, hemorrhagic lesion in the posterior fossa (arrow head) with minimal perilesionaloedema and mild contrast enhancement (star). There is associated third and lateral ventriculomegaly

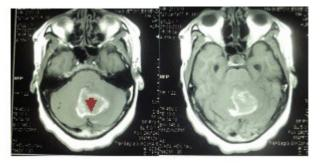

Figure 2: Pre- and post- contrast enhanced T1 weighted MRI images showing a hyperintense midline cerebellar mass with a hypointense core (arrow-head), minimal perilesional edema and mild enhancement with contrast.

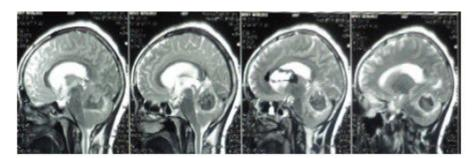

Figure 3: T-2 weighted sagittalimages showing a heterogenous but predominantly hypointenseinfratentorial mass with effacement of the 4th ventricle and proximal ventriculomegaly

The patient underwent suboccipital craniotomy and gross total resection of the mass was achieved. Pathologic examination revealed a highly cellular tumor with marked nuclear atypia, numerous mitoses and areas of necrosis. There was considerable nuclear and cytoplasmicpleomorphism, with multinucleated, giant cells and hemosiderin-laden macrophages (figures 4-5).

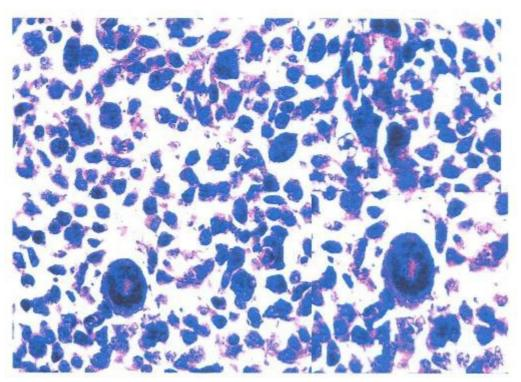

Figure4: Photomicrograph showing a highly cellular tumor with marked nuclear atypia, numerous mitoses and multinucleated giant cells (inset).

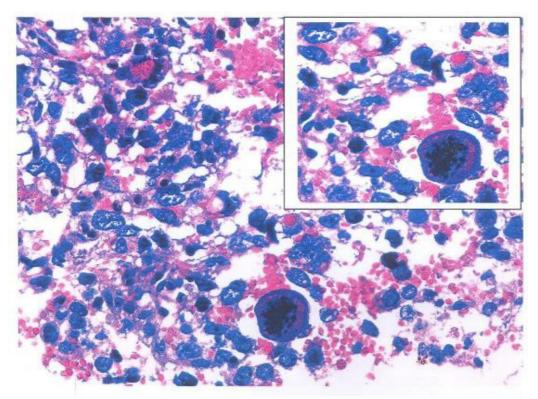

Figure 5: Photomicrograph demonstrating nuclear and cytoplasmicpleomorphism, features of intratumoral hemorrhage and multinucleated giant cells (inset).

The post-operative course was uneventful with the patient being admitted in the neuro-intensive care unit for overnight observation and discharged on the 7th post-operative day through the radiotherapy unit for wholebrain radiotherapy. The patient is on follow-up at our out-patient neurosurgical clinic for 7 months with a good outcome and no recurrence, however close monitoring is being observed.

## DISCUSSION

Glioblastoma, the most frequent tumor among all primarytumors of the central nervous system in adults, has a frequency of 50% (2,13). However, adult cerebellarGBM is extremely rare, accounting for 0.24% to 3.8% ofall intracranial glioblastomas( 2,3,7,9,10,13). From 1975 to2011, 170 articles and abstracts about cerebellum glioblastomawere published, according to a search of theMedline database. The male-to-female ratio is 2:1 (7). Cerebellarglioblastoma can be seen in all age groups. About 70% of lesions occur in adults with a medianage of 46.7 years while 30% were noted in children (Demiret al2005; Mattoset al2006). As with our patient, localization is generally median or paramedian with apossible extension to the fourth ventricle (7). The tumoris infiltrative and usually is localized in the deep whitematter (7).

The clinical features of patients with cerebellar GBM are similar to those of other aggressive fast growing infratentorial tumors. Signs and symptoms include headache, nausea, vomiting, and cerebellar dysfunction including ataxia, imbalance and unsteady gait (1,4,10,12). Non-enhanced CT scan findings of GBM may include a heterogeneous poorly marginated mass; internal areas of low or fluid attenuation that are the foci of necrosis (present in as many as 95% of GBMs); internal areas of high attenuation that are the foci of hemorrhage or, rarely, calcifications. There may be significant mass effect and perilesionaledema.Enhanced CT scans display significant enhancement with findings such as irregularity and heterogeneity. In contrast, for our patient, the non contrast-enhanced computed tomography (CT) demonstrated a well circumscribed, hemorrhagic lesion in the posterior fossa with minimalperilesionaloedema and did not enhance avidly post contrast administration.

The imaging features of cerebellar GBM are described as nonspecific (2,7,13). Lesions may occur laterally in the cerebellar hemispheres or in the midline within the vermis. The lesions are typically infiltrating with indistinct margins. Signal characteristics are heterogenous, often with necrotic and cystic components. A thick and irregular wall is commonly seen. However, irregular peripheral enhancement is consistently described following contrast administration. Edema is usually present and obstructive hydrocephalus is common (2,7,13). This is in contradistinction to the imaging findings in our case where the features of

### African Journal of Neurological Sciences

perilesional edema and contrast uptake were sublte.

Additionally, MRI has a highest degree of confidence in the diagnosis of glioblastomamultiforme (GBM; malignant glioma). MRI findings demonstrate a heterogeneous mass that is generally of low signal intensity on T1-weighted images and high signal intensity on T2-weighted images. There are internal cystic areas, areas of high signal intensity on T1 (hemorrhagic foci), neovascularity, necrotic foci, significant peritumoralvasogenic edema, and significant mass effect. Irregular but intense enhancement after the administration of gadolinium-based contrast material (same pattern as with enhanced CT scanning) is also found (2,7). However, the patient being presented did not conform to these described findings. Magnetic resonance imaging (MRI) demonstrated a midline cerebellar mass that was hyperintense on T1 with minimal adjacent edema, blooming on gradient sequence and no restriction with diffusion. The mass had minimal enhancement with gadolinium contrast.

The histology and biology of cerebellar GBM is similar to that of cerebral GBM [3]. This includes malignant tumor cells, mitoses, hypercellularity, pleomorphism and neoangiogenesis. The presence of necrosis helps differentiate GBM from anaplasticastrocytoma or from well-differentiated astrocytoma (Luccarelliet al 1980; Georges et al 1983; Katz et al 1995; Rizket al 1994). The case being presented exhibited these features as well as considerable nuclear and cytoplasmicpleomorphism, with multinucleated, giant cells and hemosiderin-laden macrophages.

As with any GBM and any malignant brain tumor, cerebellar GBM has a very poor prognosis. This is attributed to rapid tumor progression, locally aggressive behavior as well as the common findings of CSF pathway spread (8). Early intervention including aggressive surgery as well as aggressive radiation and chemotherapy (2,5,13,16) have been advocated to increase the disease free interval and to prolong survival. Despite these measures; however, survival of patients with cerebellar GBM is very poor, in the range of 3-22 months (2,13).

This case is an unusual presentation due to the presence of significant hemorrhage, well-defined margins, minimal contrast enhancement and minimal edema. There were few features helpful in making the correct specific prospective diagnosis of glioblastomamultiforme. However, GBM should be included in the differential diagnosis of a hemorrhagic infratentorial mass with rapid progression of clinical findings as well as imaging findings considered atypical for the common entities that occur in the posterior fossa.

## REFERENCES

- 1. CHIN HW, MARUYAMA Y, TIBBS P. Cerebellarglioblastoma in childhood. J Neuro-Oncol 1984; 2: 79-84.
- 1. DEMIR MK, HAKAN T, AKINCI O, BERKMAN Z.Primary cerebellarglioblastomamultiforme. DiagnIntervRadiol2005;11:83-86.
- 2. DOHMANN GJ, DUNSMORE RH.Glioblastomamultiforme of the cerebellum. SurgNeurol1975;3:219-223.
- GEORGES PM, NOTERMAN J, FLAMENT-DURAND J. Glioblastoma of the cerebellum in children and adolescents. J Neuro-Oncol 1983; 1:275-8.
- 4. GEYER JR, FINLAY JL, BOYETT JM, et al. Survival of infants with malignantastrocytomas. Cancer 1995; 75:1045-50.
- 5. GRAHOVAC G, TOMAC D, LAMBASA S.Cerebellarglioblastomas: pathophysiology, clinical presentation and management. ActaNeurochir2009;151:653-657.
- 6. HUR H, JUNG S, JUNG TY, KIM IY.Cerebellarglioblastomamultiforme in an adult. J Korean Neurosurg Soc 2008;43:194-197.
- 7. KATZ DŠ, POE LB, WINFIELD JA, et al. A rare case of cerebellarglioblastomamultiforme in childhood: MR imaging. ClinImag 1995; 19: 162-4.
- 8. KULKARNI AV, BECKER LE, JAY V, ARMSTRONG DC, DRAKE JM.Primary cerebellarglioblastomasmultiforme in children. Report of four cases. J Neurosurg1999;90:546-550.
- KUROIWĂ T, NUMAGUCHI Y, ROTHMAN MI, ZOARSKI GH, MORIKAWA M, ZAGARDO MT, KRISTT DA.Posterior fossaglioblastomamultiforme: MR findings. AJNR Am J Neuroradiol1995;16:583-589.
- 10.KUROIWA T, NUMAGUCHI Y, ROTHMAN MI, et al. Posterior FossaGlioblastomaMultiforme: MR Findings. Am J Neuroradiol 1995;16:583-9.
- 11.LUCCARELLI G. Glioblastomamultiforme of the cerebellum: description of three cases. ActaNeurochir 1980;53:107-16.
- 12.MATTOS JP, MARENCO HA, CAMPOS JM, FARIA AV, QUEIROZ LS, BORGES G, DE OLIVEIRA E.Cerebellarglioblastomamultiforme in adult. ArqNeuropsiquiatr2006;64:132-135.
- 13.OHGAKI H, KLEIHUES P.Genetic pathways to primary and secondary glioblastoma. Am J Pathol2007;170:1445-1453.
- 14.RIZK T, REMOND J, ALHAYEK G. Malignant astrocytoma of the cerebellum. Neurochirurgie 1994;40(2): 121-6.
- 15.WISOFF JH, BOYETT JM, BERGER MS. Current neurosurgical management and the impact of the extent of resection in the treatment of malignant gliomas of childhood. J Neurosurg 1998;89.