Raeesdana et al., Afr J Tradit Complement Altern Med., (2018) 15 (1): 26-33

https://doi.org/10.21010/ajtcam.v15i1.3

CHEMICAL COMPOSITION OF ESSENTIAL OIL AND EVALUATION OF ACUTE AND SUB-ACUTE TOXICITY OF *DOREMA AMMONIACUM* D. DON. OLEO-GUM-RESIN IN RATS

Azade Raeesdana¹, Mohammad Hosein Farzaei^{2, 3}, Mohsen Amini⁴, Roja Rahimi^{1*}

¹Department of Traditional Pharmacy, School of Traditional Medicine, Tehran, Iran. ²Pharmaceutical Sciences Research Center, Kermanshah University of Medical Sciences, Kermanshah, Iran. ³Medical Biology Research Center, Kermanshah University of Medical Sciences, Kermanshah, Iran. ⁴Department of Medicinal Chemistry, Faculty of Pharmacy, Tehran University of Medical Sciences, Tehran, Iran

*Corresponding Author Email: rojarahimi@gmail.com

Article History

Received: May. 19, 2017

Revised Received: Sept. 8, 2017

Accepted: Sept. 13, 2017.

Published Online: Dec. 29. 2017

Abstract

Background: *Dorema Ammoniacum* is a perennial herb which has been used in Persian Traditional Medicine for different indications, including gastrointestinal disorders and sciatica. Despite numerous medicinal uses, there is a lack of toxicological studies on *Dorema Ammoniacum*; therefore, the aim of the present study is to investigate its possible toxic effects as well as the determining chemical composition of its essential oil.

Materials and Methods: Acute toxicity study was performed by administration of single increasing geometric doses of oleo-gum-resin solution (1250, 2500, and 5000 mg/kg) to Wistar rats. For sub-acute toxicity study, repeated doses of oleo-gum-resin solution (100, 200 and 500 mg/kg) were administered orally to rats for 4 weeks. At the end of the treatment, histopathological studies, hematological assessments, and biochemical parameters were performed.

Results: GC-MS was performed to determine the chemical composition of the essential oil. Acute toxicity results demonstrated no mortality, and the Median Lethal Dose (LD50) was greater than 5000 mg/kg. Sub-acute treatment did not show any significant changes in biochemical and hematological parameters at any doses compared to the control group. Histopathological analysis of the organs revealed varying effects. At the level of the liver, vacuolar degeneration and mild inflammation at 200 and 500 mg/kg doses were observed. At the level of kidney, congestion of glomeruli and a widening of the urinary space at 500mg/kg were observed compared to the control group. The principle components of the essential oil were Cuperene (14.31%) and β -Funebrene (12.74%).

Conclusion: The results suggest that the acute administration of the oleo-gum-resin of *D. Ammoniacum* is not accompanied with signs of toxicity; however, its administration over the long term might associate with renal toxicity and hepatotoxicity.

Keywords: gum ammoniac, toxicity, hematology, histopathology, biochemistry

Introduction

The genus *Dorema* from Apiaceae family includes 12 species that are mainly distributed in central and southwest Asia. In Iran, this genus is represented by seven species, one of which is *Dorema Ammoniacum* D. Don. (Flora of the U.S.S.R, 1974). *D. Ammoniacum* is a monocarpic perennial plant which grows up to 2.5m high in Iran, Afghanistan, Pakistan, and North India. In Iran, it is known by the local Persian names of "Oshagh", "Vasha", "Kandal", "Koma-Kandal" (Mozaffarian, 2008). Its naturally-exuding oleo-gum-resin latex, commonly known as gum ammoniacum, is found in cavities, stems, roots, and petioles. It serves as an antispasmodic, expectorant, carminative, diaphoretic, mild diuretic, poultice, stimulant, antimicrobial, spleen and liver tonic, anticancer, and vasodilator (V M Flora of Iran, Eskandani et al., 2014, Javadi et al., 2015, Naghibi et al., 2015, Sharafzadeh et al., 2012). Recently, a low cytotoxic activity was detected for the essential oil of *D. Ammoniacum* fruit. Several studies have proved significant antimicrobial activity of the fruit essential

oil and oleo-gum-resin from *D. ammoniacum* (Rajani et al., 2002, Shahidi et al., 2002, Yousefzadi et al., 2011). Abizadeh et al. reported that oleo-gum-resin has anticonvulsant effect on PTZ- induced model of epilepsy (Abizadeh et al., 2014). Since there is a lack of toxicological studies despite the various pharmacological activities, this study is designed to evaluate acute and sub-acute toxicity of *D. Ammoniacum* oleo-gum-resin. Moreover, due to the lack of studies on the chemical constituents of gum ammoniac, the chemical composition of the essential oil of the mentioned oleo-gum-resin has also been investigated.

Materials and Methods Test Substance

The oleo-gum-resin (DAOGR) was purchased from the market, and was authenticated by the botanist as *Dorema Ammoniacum* D. Don. (voucher number: PMP-823). Afterwards, DAOGR was grounded, sieved from mesh 30, and dissolved in distilled water for oral administration.

The Composition the Essential Oil of DAOGR

The essential oil of oleo-gum-resin was obtained by steam-distillation method using Clevenger apparatus. The essential oil was analyzed by using an Agilent 7890 gas chromatography (GC) system equipped with a HP5 column (30 m× 0.25mm, film thickness 0.25 μ m). The column temperature was programmed from 60 °C to 250 °C, and being held for 5 minutes at a rate of 3 °C/min; it also was programmed to 300 °C, and being held for 3 minutes at a rate of 10 °C/min. The injector temperature was set at 290 °C. Helium was used as a carrier gas with a flow rate of 0.8 mL/min. Mass spectroscopy was Agilent 5973 model mass detector with electron ionization (EI) system with ionization energy of 70 eV, and the ionization source temperature was set to 220 °C. For GC and GC-MS analysis, 1 μ L of the essential oil dissolved in hexane was injected by the split mode (1:25). Electronic integration of the FID peak areas was used for determination of the quantitative data. MSD Chemstation software (Aglient Technologies) was used for data analysis. Components were identified by using their retention times to n -alkanes compared to those of Wiley 275 library and those described by Adams (Farzaei et al., 2014; Adams, 2004).

Animals

Eighty healthy, 8-week-old Wistar albino rats consisting of 40 males $(230 \pm 5 \text{ g})$ and 40 females $(210 \pm 5 \text{ g})$ were selected from the animal lab of the Faculty of Pharmacy at Tehran University of Medical Sciences, Tehran, Iran. The animals were housed in a room temperature $(22 \pm 2^{\circ}\text{C})$, a relative humidity of $50\pm20\%$, and 12h/12h light/darkness, and were fed with commercial standard rat chow and water ad libitum. All the ethical guidelines for use of laboratory animals were followed carefully, and the study was ethically approved by TUMS (Tehran University of Medical Sciences) Review Board. Following several days of acclimatization, rats were randomly assigned to control and experimental groups.

Acute oral toxicity

Forty rats were randomly divided into four groups, each of which consisting of ten animals (n=5 male and n=5 females): a control (Group 1) and three dose level groups (Group 2, 3, and 4) received a single dose of 1250, 2500 and 5000 mg/kg body weight, respectively. DAOGR was administered once by oral gavage at 10ml/kg body weight while distilled water was administered to control group. After administration, the animals were first observed every half hour for 4 hour, and daily thereafter. Changes in eyes, skin and fur, and mucus membrane (nasal), as well as the behavioral changes such as salivation, diarrhea, and body weight were observed and recorded separately for each animal in comparison to the controls during the experiment. On day 14, after administration, the animals were sacrificed by chloroform inhalation, and their external surface, thoracic organs, and abdominal organs and contents were macroscopically examined (kebede et al., 2016, Lee et al., 2015).

Four-week Repeated-dose Oral Toxicity (Sub-acute Toxicity)

The remaining rats were randomly distributed into four groups (n=5 males and 5 females/ group): a control (Group 1) and three dose level groups (Groups 2, 3, and 4) were administered 100, 200, and 500mg/kg body weight/day, respectively. DAOGR was administered by oral gavage at 10ml/kg body weight on a daily basis for 4 weeks. The control animals were treated with the same volume of distilled water.

In vivo Observation

During the experiment, the animals were observed for signs of toxicity and mortality twice a day. Detailed toxicological signs were assessed and recorded, including changes in skin and fur, eyes, mucous membranes, manure, behavioral patterns, etc. (Lee et al., 2015, Xie et al., 2013).

Ophthalmoscopy

Eye examination was performed shortly before the start of the experiment and prior to its termination according to the methods prescribed by Lee et al., 2015 (Lee et al., 2015).

Body Weight: The body weight was measured at the onset and once a week during the experiment.

Food Intake

The amounts of food were weighed before being supplied to each cage, and their remnants were also measured the next day. The differences were reported as daily feed consumption.

Hematology and Serum Biochemistry

Hematological and biochemical parameters have been assessed according to methods described previously (Lee et al., 2015, Xie et al., 2013).

Organ Weights

At the end of the treatment period, all male and female rats were anesthetized by chloroform. The anesthetized animals were sacrificed, and then decapitated for blood collection. Complete gross postmortem examination was performed on all animals. All organs were carefully examined macroscopically. Afterwards, the liver, lungs, heart, kidneys, spleen, and stomach were separated and after fat removal, all of their connective tissues and blood were weighed (Lee et al., 2015, Xie et al., 2013).

Histopathology

Hematoxylin and eosin staining was used for microscopic examination of organs, including brain, thyroid glands, stomach, small intestine, large intestine, pancreas, lungs, spleen, kidneys, liver, heart, bladder, testes, ovaries, uterus, and prostate gland (Lee et al., 2015, Xie et al., 2013).

Statistical Analysis

The data are expressed as the means \pm SEM. The data were analyzed by the one-way analysis of variance (ANOVA) followed by Fisher's Least significant difference test using SPSS program. Data from male and female animals were analyzed separately. A P<0.05 was considered significant.

Results

The Essential Oil Yield and Composition

The yield of essential oil extraction was 0.6% seperately. Forty-two constituents were identified that represented 60.05% of the total oil. The chemical composition of the essential oil is demonstrated in table 1. The principle components of the essential oil were Cuperene (14.31%) and β -Funebrene (12.74%).

	Retention Time	Area% A1	Compound	
1	17.87	14.31	Cuparene	
2	15,65	12.74	β-Funebrene	
3	16,38	9.21	Barbatene	
4	17,27	7.46	Germacrene D	
5	10,98	6.68	Z-Ocimenone	
6	17.92	4.91	Bisabolene	
7	16,58	4.25	α-Humulene	
8	16,67	3.85	Amorpha-4,11-diene	
9	11.17	3.31	E-Ocimenone	
10	8.34	3.23	2,6-Dimethyl3,5,7-octatriene-2-ol,,Z,Z	
11	17.18	3.13	β-Chamigrene	
12	4.2	2.89	α-Pinene	
13	16.33	2.5	Guaiadiene	
14	11.02	2.43	Thymol methylether	
15	15.03	2.38	β-elemene	
16	15.74	2.13	Trans-caryophyllene	
17	17.71	1.83	Himachalene	
18	18.24	1.68	δ-Cadinene	
19	10.36	1.49	2,6-Dimethyl3,5,7-octatriene-2-ol,,E,E	
20	14.62	1.36	α-Copaene	
21	16.45	1.31	β-Selinene	
22	17.59	1.27	α-Selinene	
23	16.73	0.56	Acoradiene	
24	15.79	0.56	Cedrene	
25	18.47	0.55	γ-Cuprenene	
26	16.19	0.54	Elemene	
27	4.96	0.45	β-pinene	
28	18.39	0.44	Dauca-4(11),8-diene	
29	19.04	0.35	Dauca-4(11),8-diene	
30	14.85	0.34	β-burbonene	
31	16.88	0.33	Aromadendrene	
32	21.8	0.28	Bulnesol	
33	17.38	0.27	β-selinene	
34	16.03	0.27	Thujopsene	
35	8.1	0.24	2,6-Dimethyl1,3(E)-5(Z),octatetraene	
36	19.9	0.14	Caryophyllene oxide	
37	9.26	0.13	Dimercaprol	
38	10.12	0.07	Myrtenol	
39	13,92	0.05	a-cubebene	
40	5.88	0.03	p-cymene	
41	5.96	0.02	Limonene	
42	4.06	0.02	α-thujene	

Acute Oral Toxicity Evaluation

No animal death was recorded during the experiment. The animals did not manifest any significant DAOGRrelated effects evident concerning the toxicological signs, body weight changes, and macroscopic findings at any time of observations and at any administered doses. Autopsy results showed no remarkable changes or lesions in any animal.

Repeated Dose 28-Day Oral Toxicity (Sub-acute Toxicity) General Appearance, Body Weight, Food Intake, and Water Consumption

In sub-acute toxicity study, no death or remarkable changes of toxicological signs associated with the administration of DAOGR were observed during the experiment at any administered doses. In addition, there were no statistically significant changes in body weight in the DAOGR-treated groups compared to the control group. No statistically significant differences in food consumption of male rats were recorded between the control and treatment group; however, a statistically significant increase in food consumption was observed in the 200mg/kg-administered female groups on week 2 and 4 compared to control group (P<0.05).

Hematological and Biochemical Findings

There were no significant changes in the hematological or biochemical parameters in rats after 28 days of DAOGR treatment (Table 2).

Table 2: Hematolog	ical and bioche	emical parameters of	f sub-acute oral admi	nistration of DAOG	R (4 weeks)
	Sex	Dose 0	Dose 100	Dose 200	Dose 500
RBC (M/µL)	Male	9.2±1.17	9.2±2.27	8.4±2.33	8.9±2.29
	Female	9.3±0.98	9.1±2.13	9.2±2.31	9.1±2.2
Hb (g/dl)	Male	16.7±2.1	16.9±1.4	14.9±4.5	15.7±4.3
	Female	16.3±1.1	15.9±0.87	15.9±3.5	15.7±4.3
НСТ	Male	46.5±4.6	48.5±3.9	41.9±12.7	43.3±12.2
(%)	Female	45.5±3.1	46.5±4.2	46.7±5.1	44±6.3
MCV	Male	50.6±1.8	52.8±2.9	50.2±14.3	48.8±13.6
(fl)	Female	51.1±2.5	48.8±3.2	49.1±3.6	52.3±5.6
MCH	Male	18.1±0.28	18.3±0.58	17.8±5.1	17.6±4.9
(pg)	Female	18.2±0.67	18.1±0.29	18.8±4.3	17.6±3.3
Platelet count	Male	448.6±78.5	613.7±70.4	501.8±158.5	481.2±152.6
(1000/µL)	Female	538.5±45.1	593.3±56.1	532.5±134	498.5±96
WBC	Male	8.3±1.6	7.5±2.1	7.8±2.7	9.4±3.04
(1000/µL)	Female	8.1±0.4	7.5±2.1	6.8±3.1	7.4±3.2
LYM	Male	79.3±3.01	71.8±9.1	67.7±20.6	69.03±9.9
(%)	Female	69.3±7.1	71.6±8.5	68.7±10.1	69.4±5.8
MON	Male	5.27±3.01	6.8±2.06	6.48±2.4	5.02±2.4
(%%)	Female	6.88±1.4	6.02±3.45	6.48±1.1	6.02±3.7
PT (s)	Male	11.5±0.9	12.1±0.7	12.1±0.4	11.9±0.3
~ /	Female	10.1±0.8	9.1±0.4	9.2±0.3	8.9±0.4
Blood Sugar	Male	156.3±13.5	167.3±46.3	170.3±46.2	144.1±45.5
(mg/dl)	Female	160.1±11.2	170.4±21.3	170.4±11.3	156.2±46.2
Blood Urea	Male	50.66±2.6	63.2±16.1	54.7±15.2	55.7±14.9
Nitrogen(mg/dl)	Female	54.7±16.1	56.2±3.1	61.3±15.1	55.7±14.5
Cholesterol	Male	65±4.3	81.6±20	59.7±19.5	56.5±18.9
(mg/dl)	Female	67±11.1	69.2±6.6	58.3±14	58.2±11.5
Triglycerides	Male	156±47.9	143.4±41.6	147.1±39.8	146±38.9
(mg/dl)	Female	147.4±19.1	146±50.2	147.1±36	156±28.4
AST (U/L)	Male	131±18.5	114.5±32.4	118.2±32.4	129.5±33.6
	Female	124±26.1	128.2±22.4	119.5±22.1	118.1±41.1
ALT (U/L)	Male	44±5.4	33.8±6.7	41.8±9.9	46.7±11.5
	Female	43±2.4	43.8±3.5	41.8±6.9	44.7±2.4
ALP (U/L)	Male	350.3±88.8	312.3±96.8	457.2±133.7	391.6±135.3
	Female	368±56.1	380.6±76	417.1±78.4	407.2±102.5
Total Protein	Male	6.7±0.3	7.7±1.8	6.3±1.8	6.5±1.8
(g/dl)	Female	7.1±1.3	6.3±0.8	6.5±1.2	7.1±0.3
LDH(U/L)	Male	1292.5±305.8	998.3±347.7	1046.8±356.2	1029±382.9
· /	Female	999.8±361.7	1045.8±344.5	1019±412.9	1020.8±350.2
CREA (mg/dl)	Male	0.63±0.04	0.7±0.17	0.63±0.17	0.62±0.17
× U /	Female	0.58±0.09	0.63±0.07	0.58±0.07	0.61±0.16

Organ Weight

The organ weight changes were not considered to be associated with the toxicological changes between the control group and DAOGR-treated group at the end of the experiment for either gender.

Histopathology Findings

Histopathology analysis of organs' portions after treatment with DAOGR revealed varying effects. The major pathological findings included some toxicity signs in the liver and the kidneys. At the level of the liver, vacuolar degenerescence and mild inflammation at 200 and 500 mg/kg doses were observed. At the level of the kidneys, congestion of glomeruli and a widening of the urinary space at 500mg/kg dose in comparison to the control group were observed (Figure 1).

Discussion and Conclusion

Despite a wide variety of preclinical and clinical studies to evaluate efficacy of medicinal herbs, the number of investigations addressing their safety and toxicity are few (Xie et al., 2013). Because of the extensive use of DAOGR in Persian Traditional Medicine, this study intends to evaluate its safety through oral acute and sub-acute (repeated Dose 28-Day) toxicity tests. Before safety evaluation, the chemical composition of DAOGR's essential oil was identified by GC-MS. As mentioned eralier, the principle components of essential oil were cuparene (14.31%) and β -Funebrene (12.74%). There are several published papers which describe the structure of some other chemical compounds from *Dorema Ammoniacum*. A spiro-chromene derivative, doremone A, dashamirone, and ammoresinol were identified as major compounds in dichloromethane extract of gum resin via HPLC assay analysis (Adhami et al., 2013). The chemical composition of the essential oil from *Dorema Ammoniacum* oleo-gum-resin has been investigated in this study for the first time. The chemical composition of the essential oil from *Dorema Ammoniacum* oleo-gum-resen has been investigated in this study for the first time. The chemical composition of the essential oil from *Dorema Glabrum* revealed delta-Cadinene (12.77%) as the main component of the root that is followed by beta-bisabolene (7.48%), alpha-Fenchyl acetate (6.32%), and Copaene (5.68%) (Asnaashari et al., 2011); while elemicin (38.6%) and myristicin (14.3%) were reported as main compounds of aerial parts (Delnavazi et al., 2015). The investigation of *Dorema Aucheri*'s essential oil revealed β -caryophyllene, thymol, β -gurjunene, carvacrol, and cuparene as the major components (Akbarian et al., 2016).

The acute toxicity study showed no DAOGR-related mortality or adverse effects at any doses by oral administration during 14 days. Also, normal body weight gains were observed in the males and females of all dose groups, and the changes in body weight were not significant at any doses.

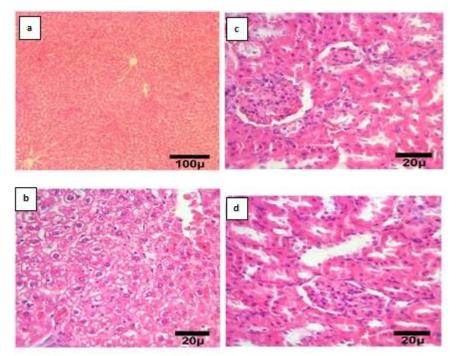

Figure 1: Histology of organs of rats exposed to DAOGR for 28 days. a) Liver: vacuolar degenerescence \times 100; b) Liver: vacuolar degenerescence \times 400; c) kidney: congestion of glomeruli; d) kidney: widening of the urinary space

The results suggested that acute administration of the oleo-gum-resin of *D. Ammoniacum* is not associated with signs of toxicity, and it leads to estimation of Median Lethal Dose (LD50) DAOGR higher than 5000 mg/kg in rats.

Daily oral administration of DAOGR for 28 days had no effect on body weight, food and water consumption, absolute and relative organ weight, as well as the hematology test. However, histopathological examination of animal groups receiving the oleo-gum-resin for 28 days demonstrated some signs of hepatotoxicity and kidney toxicity. Vacuolar degenerescence in the liver section could be due to the inflammation or blockage role of the DAOGR on the walls of blood vessels. The congestion of glomeruli and widening of the urinary tract may be due to the effect of DAOGR on capillary constriction to decrease glomeruli filtration. Mostafavi et al. showed that intraperitoneal injection of *Dorema Aucheri* leaves extract caused necrosis, inflammation of the liver tissue, cell proliferation, cholestasis, and significant increase in release of liver enzymes (ALP, SGPT and SGOT) and bilirubin in mice (Mostafavi et al., 2013). However, Ahangarpour et al. demonstrated hepatoprotective effects of *Dorema Aucheri* leaves hydroalcoholic extract in nicotinamide-streptozotocin induced type 2 diabetic rats at dose of 200 mg/kg for 4 weeks by reversing back the elevated level of liver enzymes (SGOT and SGPT) (Ahangarpour et al., 2014).

In conclusion, it seems that DAOGR is safe in acute administration, however, long term use might be associated with sign of hepatotoxicity and kidney toxicity. Sub-chronic studies are recommended to confirm obtained results.

Acknowledgement: This study has been partially supported by Tehran University of Medical Sciences (TUMS); Grant No. 93-03-86-27155.

Conflict of Interest: The authors declare that they have no conflict of interest.

References

- 1. Abizadeh, M., Hosseinmardi, N., Ebrahimi, S., Janahmadi, M., Shojaii, A., Motamedi, F. (2014). The effect of Dorema ammoniacum pretreatment on the progression of seizures induced by chemical kindling in rats. Pajoohande., 19: 228-234.
- 2. Adhami, H-R., Lutz, J., Kählig, H., Zehl, M., Krenn, L. (2013). Compounds from gum ammoniacum with acetylcholinesterase inhibitory activity. Sci. Pharm., 81: 793-806.
- 3. Ahangarpour, A., Teymuri Zamaneh, H., Jabari, A., Nia, H.M., Heidari, H. (2014). Antidiabetic and hypolipidemic effects of Dorema aucheri hydroalcoholic leave extract in streptozotocin-nicotinamide induced type 2 diabetes in male rats. Iran. J. Basic. Med. Sci., 17: 808.
- Akbarian, A., Rahimmalek, M., Sabzalian, M.R. (2016). Variation in Essential Oil Yield and Composition of Dorema aucheri Boiss., an Endemic Medicinal Plant Collected from Wild Populations in Natural Habitats. Chem. Biodivers., 13: 1756-1766.
- 5. Asnaashari, S., Dadizadeh, E., Talebpour, A.H., Eskandani, M., Nazemiyeh, H. (2011). Free radical scavenging potential and essential oil composition of the Dorema glabrum Fisch. CA mey roots from Iran. BioImpacts., 1: 241-244.
- 6. Delnavazi, M-R., Hadjiakhoondi. A., Delazar. A., Ajani, Y., Tavakoli, S., Yassa, N. (2015). Phytochemical and Antioxidant Investigation of the Aerial Parts of Dorema glabrum Fisch. & CA Mey. Iran. J. Pharm. Res., 14: 925.
- 7. Eskandani, M., Dadizadeh, E., Hamishehkar, H., Nazemiyeh, H., Barar, J. (2014). Geno/cytotoxicty and Apoptotic Properties of Phenolic Compounds from the Seeds of Dorema Glabrum Fisch. CA. BioImpacts., 4: 191.
- Farzaei, M.H., Rahimi, R., Attar, F., Siavoshi, F., Saniee, P., Hajimahmoodi, M., Mirnezami, T., Khanavi, M. (2014). Chemical composition, antioxidant and antimicrobial activity of essential oil and extracts of Tragopogon graminifolius, a medicinal herb from Iran. Nat. Prod. Commun., 9: 121-124.
- 9. Flora of the U.S.S.R. (Translated from Russia). (1974). Jerusalam, Israel: Keterpress.
- 10. Javadi, B., Iranshahy, M., Emami, S.A. (2015). Anticancer Plants in Islamic Traditional Medicine. In: Complementary Therapies for the Body, Mind and Soul, In Tech, Croatia. 119.
- 11. Kebede, S., Afework, M., Debella, A., Ergete, W., Makonnen, E. (2016). Toxicological study of the butanol fractionated root extract of Asparagus africanus Lam., on some blood parameter and histopathology of liver and kidney in mice. BMC. Res. notes., 9: 49.
- 12. Lee, J.S., Kim, Y.H., Kim, D.B., Shin, G.H., Lee, J-H., Cho, J.H., Lee, B.Y., Lee, O.H. (2015). Acute and subchronic (28 days) oral toxicity studies of Codonopsis lanceolata extract in Sprague–Dawley rats. Regul Toxicol Pharmacol., 71: 491-497.
- Mostafavi, S.H., Fazilati, M., Mostafavi, S.A., Vahhabi, M.R., Mostafavi, F., Omidvarinia, S., Zandi-Atashbar, N., Derakhshanian, H., Hajipoor, A.R. (2013). Hepatotoxicity of Dorema aucheri (Bilhar) in albino mice. Arch Iran Med. 16: 530-532.

- 14. Mozaffarian, V. (2008). Flora of Iran. Tehran, Iran: Forest & Ranglands Research Institute Press.
- 15. Naghibi, F., Ghafari, S., Esmaeili, S., Jenett-Siems, K. (2015). Naghibione; A Novel Sesquiterpenoid with Antiplasmodial Effect from Dorema hyrcanum Koso-Pol. Root, a Plant Used in Traditional Medicine. Iran. J. Pharm. Res., 14: 961.
- Rajani, M., Saxena, N., Ravishankara, M., Desai, N., Padh, H. (2002). Evaluation of the antimicrobial activity of ammoniacum gum from Dorema ammoniacum. Pharm biol., 40: 534-541.
- 17. Adams, R.P. (2004). Identification of Essential Oil Components by Gas Chromatography/ Quadrupole Mass Spectroscopy. J. Am. Soc. Mass. Spectrom., 16: 1902-1903.
- Hahidi, Gh.H., Moein, M.R., Foroumadi, A.R., Rokhbakhsh, Zamin. F. (2002). Cytotoxic activity of medicinal plants used in Iranian traditional medicine on two strains of Saccharomyces cerevisiae. DARU. J. Pharm. Sci., 10: 162-164.
- 19. Sharafzadeh, S., Alizadeh, O. (2012). Some Medicinal Plants Cultivated in Iran. J. Appl. Pharm. Sci., 2: 134-137.
- Xie, J.H., Chen, Y.L., Wu, Q.H., Wu, J., Su, J.Y., Cao, H.Y., Li, Y.C., Li, Y.S., Liao, J.B., Lai, X.P., Huang, P., Su, Z.R. (2013).. Gastroprotective and anti-Helicobacter pylori potential of herbal formula HZJW: safety and efficacy assessment. BMC. Complement. Altern. Med., 13: 119.
- 21. Yousefzadi, M., Heidari, M., Akbarpour, M., Mirjalili, M.H., Zeinali, A., Parsa, M. (2011). In vitro cytotoxic activity of the essential oil of Dorema ammoniacum D. Don. Middle. East. J. Sci. Res., 7: 511-514.