

# Pan African Urological Surgeons' Association

# **African Journal of Urology**

www.ees.elsevier.com/afju www.sciencedirect.com



# Penile hair coil strangulation of the child

A. Ksia\*, M. Ben Saad, A. Zrig, K. Maazoun, L. Sahnoun, R. Laamir, J. Chahed, I. Krichene, M. Mekki, M. Belguith, A. Nouri

Department of Pediatric Surgery, Fattouma Bourguiba Hospital, Medical School of Monastir, University of Monastir, Tunisia

Received 18 October 2012; received in revised form 5 November 2012; accepted 3 December 2012

#### KEYWORDS

Child; Penis; Surgery; Hair coil strangulation

#### Abstract

We report the case of a child with a delayed presentation of penile strangulation with a coil of hair that resulted in a complete transection of the urethra. Hair coil strangulation of the penis is uncommon. It is also known as penile Tourniquet syndrome. It has been reported with circumcised and uncircumcised penises and it can lead to serious complications like the amputation of the penis. Prompt diagnosis and treatment are necessary to prevent complications.

© 2013 Production and hosting by Elsevier B.V. on behalf of Pan African Urological Surgeons' Association.

### Case report

An eight year-old-circumcised boy was referred to our department because of a progressive onset of a penile pain and swelling. Physical examination revealed a hair coiled tightly around the coronal sulcus causing a complete section of the urethra (Figs. 1 and 2). The patient was otherwise well. All routine biological investigations were within normal limits.

The coil of hair was removed surgically under general anesthesia. We started by the dissection of both openings of the urethra.

Then we performed urethroplasty over a feeding tube (10 Fr) using interrupted PDS 6/0 sutures. After that, a tension free anastomosis between the glans and the cavernosal bodies was realized using PDS 5/0 interrupted sutures. Finally, we brought the skin closer to the glans by PDS 6/0 interrupted sutures. The child had local antiseptic treatment until the inflammation disappeared and the skin completely healed.

Six months later the patient presented with a urethrocutaneous fistula that was repaired surgically and the child was able to pass urine normally. After 4 years, the follow-up was uneventful and the cosmetic result was good (Fig. 3).

E-mail address: amineks@yahoo.fr (A. Ksia).

Peer review under responsibility of Pan African Urological Surgeons' Association.



## Production and hosting by Elsevier

 $1110\text{-}5704 \ @\ 2013$  Production and hosting by Elsevier B.V. on behalf of Pan African Urological Surgeons' Association. http://dx.doi.org/10.1016/j.afju.2012.11.003

### Discussion

Hair thread Tourniquet syndrome is rare. It was first time reported in literature in 1755 [1]. Predisposing factors include circumcision, mental retardation, enuresis and low socio-economic status. Although it is reported almost exclusively in circumcised boys, Imran et al. reported a single case of penile strangulation with complete urethral transection and corporal injury in an uncircumcised boy inflicted by ligation of thread at the base of the penis. The repair to the urethra and corpora cavernosa was performed

<sup>\*</sup> Tel.: +21 697523763.

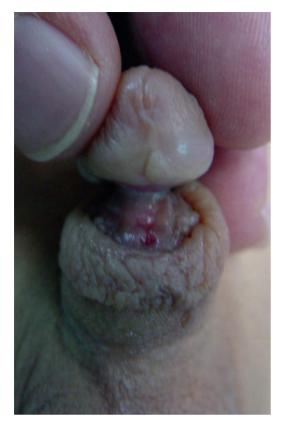

Figure 1 Subtotal amputation of the corpus spongiosum.

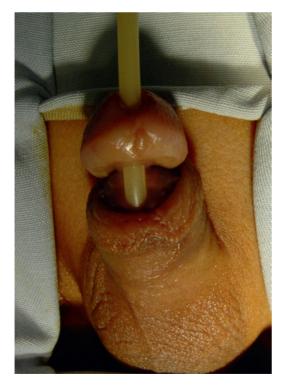

Figure 2 Subtotal amputation of the corpus spongiosum.

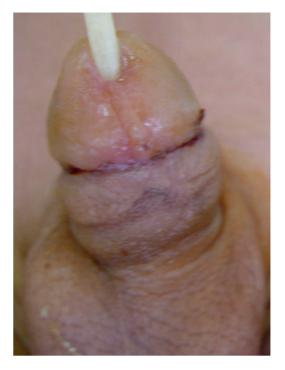

**Figure 3** Surgical correction of subtotal amputation of the corpus spongiosum.

successfully with no complications in a 6-month follow-up period [2].

The syndrome is quiet rare in the occidental world, with scarce reports in the literature; however, the penile tourniquet injuries among adolescents and adults are described frequently in the literature of the occidental world. Jennifer and Jean [3] reported a coronal urethrocutaneous fistula in a 30-year-old man with neglected retained ring of condom at the coronal sulcus causing the fistula; unawareness of the possibility of this syndrome led to a delay in the diagnosis and definitive management. Frank et al. [4] reported penile strangulation by different metallic and nonmetallic objects among adolescents and adults with the concept of helping improve erection in some of them and with autoerotic intentions in others.

The clinical signs are penile acute pain and edema. Delayed presentation is associated with skin degloving, disruption of corporeal bodies and the transection of the urethra. We may even find a total amputation of the penis [5,6].

Because hair is extremely thin and lies in a groove of edematous and swollen tissues, the diagnosis can be easily missed for balanitis [7].

Bashir and El-Barbary have classified the injuries into 4 grades. In Grade I, only the superficial skin is injured. Grade II corresponds to the presence of an urethal fistula. In Grade III we find a subtotal amputation of the corpus spongiosum. Grade IV corresponds to the section of the glans [8].

In the majority of the reported cases, the constrictive injury is located in the coronal sulcus. The coil of hair can be so deeply embedded in the skin that the physical examination shows no foreign body coiled around the penis. Consequently, this diagnosis should be suspected whenever there is unexplained pain and swelling of the penis.

A. Ksia et al.

The treatment consists in removing the coil of hair and repairing the urethral damages [9]. In children presenting with urethral fistula, either direct closure of the urethral fistula or closure by a well vascularized penile dartos-based flap was done [10]. Kirtane and Samuel adopted the Koff technique of urethral mobilization, where they discarded the glanular urethra and use the fistula as the final meatus [11].

For the severe cases of penile injury with a glans hanging to the penis by a very slim pedicle, El Bahnasawy and Harouchi recommended staged repair with glans anastomosis to the corpus first, and urethroplasty at a later stage [12,13]. Badawy et al repaired the damages in a single stage, even for the sever form. However, he started by dorsal dissection of the sulcus created by the hair coil, and he fixed the raw surface of the glans to the corpus cavernosum to support the glans before doing the ventral dissection of the urethra and glanular wings [10].

Postoperative complications include urethro-cutaneous fistula, chordee, urethral stricture, skin necrosis and gangrene of the shaft and glans.

#### Conclusion

34

Hair coil strangulation of the penis is rare and its consequences can be serious. Early recognition and prompt removal of the coil of hair along with an appropriate pre and post operative care are necessary to minimize morbidity.

#### **Conflict of interest**

None.

#### References

- Ivanovski O, Stankov O, Kuzmanoski M, et al. Penile strangulation: two case reports and review of literature. Journal of Sexual Medicine 2007;4(6 (November)):1775–8.
- [2] Imran D, Ahmed J, Shah T. Delayed presentation of pediatric penile constrictive band injury. British Journal of Plastic Surgery 2003;56:300-1.
- [3] Jeniffer AT, Jean FE. Urethrocutaneous fistula due to a retained ring of condom. Urology 2000;56:508i-10i.
- [4] Frank GE, Gabriel S, Peter A, et al. Treatment of penile strangulation caused by constricting devices. Urology 2002;59:137xiii-40xiii.
- [5] Haddad FS. Penile strangulation by human hair, report of three cases and review of the literature. Urologia Internationalis 1982;37(6):375–88.
- [6] Lopes RI, Lopes SI, Lopes RN. Chronic penile strangulation. International Brazilian Society of Urology 2003;29(4 (July–August)):
- [7] Chaware SM, Gajbhiye R, Singh AK. Penile tourniquet injury due to a coil of hair. Indian Journal of Plastic Surgery 2006;39:70–2.
- [8] Bashir AY, El-Barbary M. Hair coil strangulation of the penis. Journal of the Royal College of Surgeons of Edinburgh 1980;25:47–51.
- [9] Narasimhan KL, Pimpalwar A, Singh Y, et al. Hair coil penile injury in children with underlying urological problems. Indian Journal of Urology 2000;16:164–5.
- [10] Badawy H, Soliman A, Ouf A, et al. progressive hair coil penile Tourniquet syndrome: multicenter experience with 25 cases. Journal of Pediatric Surgery 2010;45:1514–8.
- [11] Kirtane JM, Samuel KV. Hair coil strangulation of the penis. Journal of Pediatric Surgery 1994;29(10):1317–8.
- [12] El Bahnasawy MS, Elsherbiny MT. Pediatric penile trauma. BJU International 2002:90:92–6.
- [13] Harouchi A, El-Andaloussi ME, Benhayoun N. Les strangulations du gland par cheveu. International Maghreb Medical 1980;2: 19–26.