Idiopathic perinatal hepatic infarct as a cause of liver mass

Josep Marti^a, Anshu Trivedi^b, Ally Rosen^c, Ronen Arnon^a, Swan N. Thung^b and Myron Schwartz^a

We present the case of a 2-week-old male infant who presented with an asymptomatic liver mass and underwent surgical resection because of suspicion of malignancy after extensive radiological study with ultrasonography, computed tomography, and MRI. Pathological examination revealed a peripheral hepatic infarct with calcifications and a rim of peripheral organization suggestive of being at least 2 weeks old. This case reviews the scarce cases of hepatic infarct in newborns and highlights the fact that, although untreated perinatal hepatic infarction usually progresses to atrophy of the affected area with compensation by the unaffected liver, surgical resection remains an option in cases of complications or uncertain

diagnosis. Ann Pediatr Surg 12:167-169 © 2016 Annals of Pediatric Surgery.

Annals of Pediatric Surgery 2016, 12:167-169

Keywords: diagnosis, infarct, liver, newborn, surgery, treatment

^aRecanati-Miller Transplantation Institute, ^bDivision of Liver Pathology, The Lillian and Henry Stratton - Hans Popper Department of Pathology and ^cDepartment of Radiology, Icahn School of Medicine at Mount Sinai, New York, New York, USA

Correspondence to Josep Marti, MD, PhD, Recanati-Miller Transplantation Institute, Icahn School of Medicine at Mount Sinai, 1 Gustave L. Levy Place, PO Box 1104, New York, NY 10029-6574, USA Tel: +1 212 659 8522; fax: +1 212 348 2474; e-mail: josepmartis@yahoo.es

Received 9 July 2016 accepted 11 July 2016

Introduction

Hepatic masses are uncommon in the perinatal period but they are associated with significant morbidity and mortality in affected patients [1–4]. We report the case of an unusual benign entity to raise awareness about the importance of the newborn's clinical history details when performing differential diagnosis of neonatal liver masses.

Clinical history

The patient was a 2-week-old male who was transferred to our institution for evaluation of a liver mass diagnosed by ultrasound, which was performed because of findings of hypospadias and a right neck skin tag. The patient was one of the twins, born at 36.6 weeks of gestation via elective cesarean section with Apgar scores of 8 and 9. On physical examination, apart from the findings that led to the ultrasound study, jaundice was noted and the liver was palpable 4–5 cm below the right costal margin.

Repeat noncontrasted Doppler ultrasound performed at our institution demonstrated a mass in the posterior right lobe of the liver measuring $3.3 \times 1.9 \times 2.6$ cm with an ill-defined margin, heterogeneous echogenicity, and little vascular flow within the mass. Computed tomography scan showed a heterogeneous, predominantly hypodense mass, measuring approximately $3.0 \times 1.9 \times 2.4$ cm in the posterior right hepatic lobe (segments VI and VII) with peripheral and patchy internal enhancement on arterial phase imaging and with further filling on delayed phase images, suggesting the diagnosis of hemangioendothelioma with an area of necrosis. We subsequently performed MRI, which demonstrated a mass in the right posterior liver with hypointensity in T1 and hyperintensity in T2 (Fig. 1). Liver function tests showed normal aspartate aminotransferase, alanine aminotransferase, and alkaline phosphatase but elevated γ-glutamyl transpeptidase (412 IU/dl). Preoperative total bilirubin was 5.1 mg/dl, predominantly unconjugated; international normalized prothrombin ratio and serum

albumin were normal, and α -fetoprotein (corrected for gestational age) was 290 000 ng/dl.

After discussion with the family, it was decided to proceed with surgical resection because of suspicion of malignancy, particularly in view of the elevated α -fetoprotein. Right hepatic lobectomy was uneventful; there was no evidence of extrahepatic disease. There were no postoperative complications and the patient was discharged on postoperative day 6. Pathological examination revealed a peripheral hepatic infarct with calcifications and a rim of peripheral organization with fibroblasts and granulation tissue (Fig. 2). Although the exact age of the infarct is difficult to predict, it appeared to be at least 2 weeks old because of the fact that it showed peripheral organization.

Discussion

Perinatal hepatic infarction is a rare occurrence that has been described in association with congenital infection, intrauterine asphyxia, placental thrombosis, umbilical venous catheterization [5], congenital heart disease [4,6], maternal oxytocin overdose [7], and twin-to-twin transfusions [8-11]. Hypotheses about the mechanism of infarction include embolization of a placental thrombus via the umbilical vein and liver ischemia due to vasoconstriction or hypotension; specifically in twins, a transfer of thromboplastin-rich material via the placenta/ umbilical vein has been suggested [8]. Presentation of perinatal hepatic infarction ranges from an incidentally discovered asymptomatic finding to varying degrees of hepatic failure and portal hypertension, depending on the extent of infarction. In some cases, perinatal hepatic infarction has been associated with infarction of other organs including the brain [9].

The diagnosis of perinatal hepatic infarction is usually radiological, although some cases require confirmatory surgical exploration and pathological analysis. The most common initial study is ultrasound, which typically shows

Fig. 1

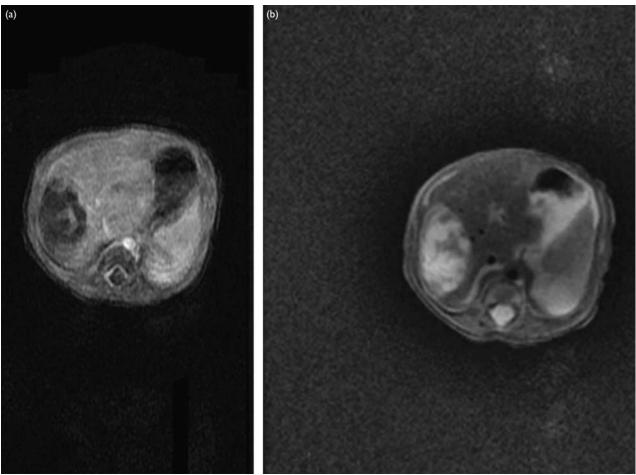

MRI scans showing a mass in the right posterior liver with hypointensity in T1 (a) and hyperintensity in T2 (b).

Fig. 2

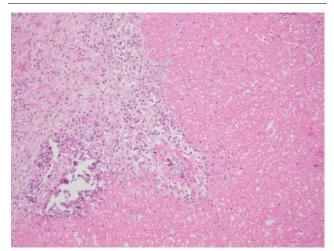

Edge of the liver infarct showing a rim of organization and calcification (hematoxylin and eosin, × 100).

a hypoechoic mass with or without a wedge-shaped distribution, depending on the affected vessel; flow within the mass is typically not observed on Doppler examination [9]. Computed tomography and MRI are the modalities of choice in the diagnosis of hepatic infarction, providing useful information regarding site, morphology, and extent of the lesion. Typically, a hypodense wedgeshaped lesion without contrast enhancement is seen, although rounded central or marginal lesions have also been observed [12-15]. Untreated, perinatal hepatic infarction progresses to atrophy of the affected area with compensation by the unaffected liver, provided that complications such as infection or hepatic failure do not alter its natural evolution; thus, when confidently diagnosed on imaging, close observation with supportive care is the treatment of choice [16]. As in our patient, interventional or surgical treatment is reserved to cases in which complications arise or the diagnosis is in doubt.

Acknowledgements Conflicts of interest

There are no conflicts of interest.

References

- Isaacs H Jr. Fetal and neonatal hepatic tumors. J Pediatr Surg 2007; 42:1797-1803.
- von Schweinitz D. Neonatal liver tumours. Semin Neonatol 2003; 8:403-410.
- Ruebner BH, Bhagavan BS, Greenfield AJ, Campbell P, Danks DM. Neonatal hepatic necrosis. Pediatrics 1969; 43:963-970.
- Hartveit F, Maehle B, Börsting S. Post-natal infarction of the right lobe of the liver. Acta Paediatr Scand 1974; 63:453-456.

- Wiedersberg H, Pawlowski P. Anemic necrosis of the liver after umbilical vein catheterization. Helv Paediatr Acta 1979; 34:53-62.
- Dahms BB, Boyd T, Redline RW. Severe perinatal liver disease associated with fetal thrombotic vasculopathy. Pediatr Dev Pathol 2002; 5:80-85.
- Robichaux WH, Perper JA, Knisely AS. Massive perinatal hepatic necrosis from maternal oxytocin overdose. Pediatr Pathol 1992; 12:761-765.
- Szymonowicz W, Preston H, Yu VY. The surviving monozygotic twin. Arch Dis Child 1986: 61:454-458.
- de Laveaucoupet J, Ciorascu R, Lacaze T, Roset F, Musset D, Labrune M. Hepatic and cerebral infarction in the survivor after the in utero death of a co-twin: sonographic pattern. Pediatr Radiol 1995; 25:211-213.
- Shaw S, Vashaw W, Haling J, Coen RW. Survival of a preterm twin following infarction of the right hepatic lobe. J Perinatol 2001; 21:65-67.
- O'Sullivan MJ, Dempsey EM, Kirwan WO, Ryan CA. Perinatal hepatic infarction in twin-twin transfusion. Prenat Diagn 2002; 22:430-432.
- Haaga JR, Morrison SC, County J, Fanaroff AA, Shah M. Infarction of the left hepatic lobe in a neonate on serial CTs: evolution of a pseudomass to atrophy. Pediatr Radiol 1991; 21:150-151.
- 13 Torabi M, Hosseinzadeh K, Federle MP. CT of nonneoplastic hepatic vascular and perfusion disorders. Radiographics 2008; 28:1967-1982.
- 14 Fields MS, Desai RK. Hepatic infarction: MRI appearance. Cleve Clin J Med 1991; 58:353-355.
- 15 Itai Y, Ohtomo K, Kokubo T, Minami M, Yoshida H. CT and MR imaging of postnecrotic liver scars. J Comput Assist Tomogr 1988; 12:971-975.
- Robbins C, Holzman IR. Diffuse hepatic infarction with complete recovery in a neonate. J Pediatr 1992; 120:786-788.