HOSTED BY

Contents lists available at ScienceDirect

Alexandria Journal of Medicine

journal homepage: http://www.elsevier.com/locate/ajme



Case Report

Broken Heart Syndrome - An intra operative complication



Zara Wani ^{a,*}, Meenaxi Sharma ^b

- ^a Deptt of Anaesthesiology & Critical Care, Nims Medical College & Hospital, Jaipur, India
- ^b Deptt of Anaesthesia & Critical Care, Nims Medical College & Hospital, Jaipur, India

ARTICLE INFO

Article history: Received 29 September 2016 Revised 10 February 2017 Accepted 16 February 2017 Available online 9 March 2017

Keywords:
Broken Heart Syndrome
Intraoperative myocardial infarction
Reversible myocardial infarction
Tako-Tsubo Cardiomyopathy
Stress related myocardial infarction

ABSTRACT

We report a case of Broken Heart Syndrome in a 56 year old Postmenopausal woman suffered while undergoing simple biopsy procedure for vocal cord polyp that lead to physical, mental and financial burden both for the patient as well as the doctors. A team of cardiologists based on clinical and echocardiographic findings made the diagnosis of this case.

© 2017 Alexandria University Faculty of Medicine. Production and hosting by Elsevier B.V. This is an open access article under the CC BY-NC-ND license (http://creativecommons.org/licenses/by-nc-nd/4.0/).

1. Introduction

Broken Heart Syndrome also known as the Transient Left Ventricular Apical Ballooning Syndrome (TLVAB), Tako-Tsubo Cardiomyopathy, Stress Cardiomyopathy¹ is an acute reversible left ventricular dysfunction in the absence of obstructive atherosclerotic coronary artery disease due to emotional or physical stress² usually affecting elderly post menopausal women.³ It mimics acute myocardial Infarction and acute coronary syndrome with characteristics features of typical chest pain, pulmonary edema, diaphoresis, cardiogenic shock along with ST elevation in electrocardiogram and raised cardiac enzymes.⁴ The pathophysiology of this syndrome involves coronary vascular dysfunction due to excessive sympathetic stimulation. This syndrome is characterized by a sudden onset of transient akinesia/hypokinesia of the left ventricle often involving all three major coronary artery territories in the absence of significant coronary artery stenosis. ⁴ This syndrome is widely misdiagnosed as acute myocardial infarction by physicians that lead to unnecessary interventions.⁵ As this syndrome is an Intra-operative complication⁵ due to stress, it has become a miserable experience for the anaesthetists, just as in our case. Beta-blockers⁵ and intensive care is the prime mode of treatment, which provides good recovery and relatively rare deaths.

Peer review under responsibility of Alexandria University Faculty of Medicine.

E-mail address: zarawani@yahoo.com (Z. Wani).

2. Case presentation

A 56-year old post-menopausal woman was presented to Otorhinolaryngology outdoor in National Institute of Medical Science, Jaipur with complaints of hoarseness of voice since 3 months. On laryngoscopic examination she was diagnosed with vocal cord polyp for which biopsy was planned to rule out malignancy. She was posted for biopsy in O.T. (Operation Theatre) next day. During elective intubation, patient suddenly became hemodynamically unstable and suffered Cardio-Pulmonary arrest for which she was resuscitated, revived and shifted to medical ICU (Intensive Care Unit) for further management. Patient was brought to us in cardiogenic shock (HR - 140/min, BP - 100/40 mm of Hg), frank ST elevation in anterior chest leads, raised cardiac enzymes (Troponin-T, CPK-MB, SGPT). 2D-Echo (Two dimensional echocardiography) findings reveal - akinetic LAD (Left Anterior Descending) territory with EF-35%, Central venous pressure was 19 mmHg and arterial blood gas analysis revealed metabolic acidosis (pH - 7.23, HCO $_3^-$ - 12 meq/L). On auscultation bilateral coarse crepitation's heard with normal heart sounds. However patient remained conscious co-operative with preserved urine output.

Her treatment was started with dopamine and dobutamine support to increase the cardiac output, guarded intravenous fluids with diuretics with strict monitoring of central venous pressure (CVP) maintaining it between 8 and 12 mmHg, routine arterial blood gas analysis and serum electrolytes in addition to cardio-protective dual anti-platelet drugs like aspirin and clopidogrel, statin, Low molecular weight Heparin along with broad spectrum antibiotic. Later patient was taken on Intra Aortic Balloon Pump

^{*} Corresponding author.

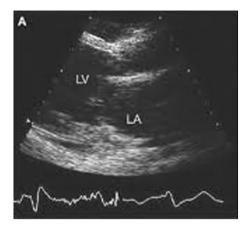

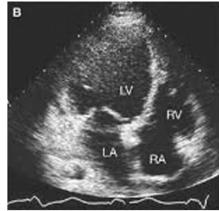

Fig. 1. Electrocardiogram of a patient with takotsubo cardiomyopathy demonstrating ST – Segment elevation in anterior and inferior leads and QT interval prolongation.

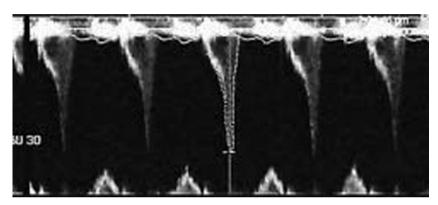

Fig. 2. 2-Dimensional echocardiography of a patient with left ventricle outflow tract obstruction.

support. After continuous monitoring for 48 h, patient showed improvement as her chest became clear and ionotropic supports came down and beta-blockers were added to treatment regimen. On 3rd day, her 2D-Echo was repeated which raised our eyebrows, as cardiac activity was absolutely normal (No regional wall motion abnormalities-RWMA, Ejection Fraction – 55%). She was shifted to catheterization laboratory for coronary arteriography, which further added to our surprise list as normal coronaries. Patient showed drastic improvement and was discharged on simple beta-blockers on day-7. The team of Cardiologists diagnosed this as 'Broken Heart Syndrome'.

3. Discussion

Broken Heart Syndrome/Stress induced Cardiomyopathy is an acute reversible condition first recognized in 1990s. 90% of the patients were women preferably post-menopausal between ages of 66 and 80 years.⁶ The mechanism of myocardial dysfunction in stress induced cardiomyopathy has not been fully elucidated, but a leading hypothesis suggests that a catecholamine surge resulting in regional microvascular dysfunction in susceptible patients, accompanied by cellular calcium overload.⁷ The most common area involved is left ventricle (LV) apex (hence the synonym apical ballooning syndrome), however RWMA (Regional Wall Motion Abnormality) is also seen in mid ventricular/other ventricular walls with compensatory hyperdynamic contraction of the basal LV segments with associated apical LV dyskinesia results in acute left ventricular outflow tract obstruction as in this case because of systolic anterior motion of the mitral valve with associated outflow tract gradient and hypotension.

The long term prognosis is good with mortality around 1–2% due to rare complications such as irreversible cardiogenic shock, LV rupture or embolization of LV thrombi, fatal arrhythmias and complete heart block.⁸ The association of this disease with QT interval prolongation in electrocardiogram has been noted hence drugs prolonging QT should be avoided along with strict monitoring of electrolyte levels. Recurrence is seen in 2–5% cases.⁹ Long term management with Beta-blockers is advised as treatment strategy to suppress cathecolamine surge and there is no need of anti-platelets and anti-coagulants (see Figs. 1 and 2).

4. Conclusion

Although rare, it is serious intra-operative complication which may lead to death if not managed properly. Hence operating surgeon, anaesthetist and attending physician/cardiologist should always keep this in mind while managing sudden cardiac dysfunction as an intraoperative complication. This is a disorder with very good prognosis with proper treatment guidelines as well as fatal prognosis with misdiagnosis/under diagnosis.

Acknowledgement

Thanks to Department of Medicine, Department of Cardiology, nursing Staff for their extra-ordinary care shown towards this patient.

References

1. Hansen PR. Stress induced "Tako-Tsubo" cardiomyopathy: you can die from a broken heart! *Ugeskr Laeger*. 2007;169:1209–1211.

- Wittstein IS. Acute stress cardiomyopathy. Curr Heart Fail Rep. 2008;2:61–68.
 Hedberg P et al.. "Broken heart" or Takotsubo cardiomyopathy mostly in postmenopausal women. Stress induced condition resembling acute myocardial infarction. Lakartidningen. 2007;104:3277-3282.
- 4. Middlemost S et al.. Takotsubo cardiomyopathy: acute and reversible cardiomyopathy mimicking acute myocardial infarction. Cardiovasc J Afr. 2008;19:33-38.
- 5. Liu S et al.. Perioperative transient left ventricular apical ballooning syndrome: Takotsubo cardiomyopathy: a review. J Clin Anesth. 2010;22:64-70.
- 6. Deshmukh A, Kumar G, Pant S, et al.. Prevalence of Takotsubo cardiomyopathy in United States. Am Heart J. 2012;164:66.
- 7. Wittstein IS. Stress cardiomyopathy: a syndrome of catecholamine mediated myocardial stunning? Cell Mol Neurobiol. 2012;32:847.
- Syed FF, Asirvatham SJ, Francis J. Arrythmia occurence with Takotsubo cardiomyopathy: a literature review. *Europace*. 2011;13:780–788.
 Parodi G, Bellandi B, Del Pace S, et al.. Natural history of Takotsubo cardiomyopathy. *Chest*. 2011;139:887–892.