



Surgical Measures to Reduce Infection in Open Colorectal Surgery

E.P. Weledji, M. N. Ngowe

Department of Surgery, Faculty of Health Sciences, University of Buea and Regional Hospital Buea, Cameroon.

Correspondence to: Dr E.P. Weledji, Email: elrovpat@vahoo.co.uk

Post-operative infection is an important complication of colorectal surgery and continued efforts are needed to minimize the risk of infection. A better understanding about susceptibility to infections will explain why a patient with minimal bacterial contamination at surgery may develop a pelvic abscess whereas another patient with massive faecal contamination after stercoral perforation of the colon may not develop infective complications. The most important factor in determining post-operative sepsis is the presence of viable organisms in the surgical field prior to wound closure. This review focuses on aspects of operative techniques that reduce infection in colorectal surgery. Despite antibiotic prophylaxis and therapy, the inadequate attention to technique and incorrect surgical decision making (i.e. surgeon-related factor) remain the single most important factor that can influence the morbidity and mortality from sepsis in colorectal surgery.

Introduction

Colorectal surgery is associated with a high sepsis rate which may lead to serious complications including death. Intra abdominal sepsis in colorectal surgery can occur either spontaneously (at time of the colorectal catastrophe) e.g. acute appendicitis or perforated diverticular disease or postoperatively (late) as a complication of surgery such as wound or deep abdominal infection. Postoperative sepsis is usually caused by anastomotic breakdown or a failure to eradicate infection at the original laparotomy due to inadequate elimination of sepsis, an unrecognized perforation or an infected haematoma 1,2,3 . The mortality from postoperative intra-abdominal sepsis is greater than 50% and the mortality increases with each operation to treat recurrent or persistent sepsis. Therefore, the best opportunity to eradicate infection is the first operation 1,4 .

Sepsis prevention in abdominal surgery depends upon:

- 1. The degree of contamination of the peritoneal cavity,
- 2. The preoperative status of the patient, and
- 3. Surgical technique. 1,3-5

In emergency colorectal surgery, for example colonic perforation, there is normally contamination of the peritoneal cavity and the mortality is greater than 50% despite systemic antibiotic therapy. In elective (planned) colorectal surgery generally considered as being 'clean-contaminated' the mortality is less than $1\%^{1,3}$. The normal gut micro flora may cause postoperative infection when allowed to spread from their normal site. Many older patients undergo relatively more complex and contaminated operations, and a greater proportion of elderly patients have major emergency procedures.

The most important prognostic factors in emergency colorectal surgery are the preoperative status related to age and faecal peritonitis. Together the mortality is greater than 60%³. Faecal peritonitis, because of bacteria load produces a rapid and profound systemic inflammatory response syndrome (SIRS) with consequent multiple organ failure to which the elderly patient more easily succumbs^{4,5,7,8}. A major factor predisposing to surgical site infection and delayed wound healing is immunodeficiency. Although surgical procedures can be safe and effective therapeutic modalities, the benefits of resolution of symptoms must be balanced against this risk. Aggressive surgical interventions must be undertaken with caution⁹. In the current highly active antiretroviral therapy (HAART) era, there is an improved surgical outcome as patients have an improved general resistance to infection and are nutritional better to withstand abdominal surgery. This is



supported by good preoperative and anaesthetic care along with the preventive measures against occupational HIV transmission⁹⁻¹¹.

According to the 'recommendations for best practice' from the Association of coloproctology of UK and Ireland, and the Scottish intercollegiate Guidelines Network (2001), surgeons should audit the outcome of their colorectal surgery. They should expect to achieve an operative mortality of less than 20% for emergency surgery and 5% for elective surgery for cancer; an overall leak rate below 4% for colonic resection, and wound infection rates after surgery for colorectal cancer should be less than $10\%^{12}$. Prophylactic antibiotic therapy is inferior to good surgical and aseptic technique.

The **aim** of this paper is to review and ascertain the rationale for the surgical (operative) measures taken in colorectal surgery to reduce post operative intra-abdominal sepsis and surgical site infection.

Methods

Electronic searches of the Medline (PubMed) database, Cochrane library, and science citation index were performed to identify original published studies on sepsis in abdominal/colorectal surgery and prevention. Relevant articles were searched from relevant chapters in specialized texts and all included.

The Intraoperative Setting

Intraoperative factors predisposing to infection include hypoxia, hypothermia, poor soft tissue handling, haematoma formation, a break in aseptic technique, poor wound closure and failure to remove devitalized tissues, or to irrigate appropriately^{5,6}. Surgical techniques are carried out under aseptic conditions. Asepsis involves the use of sterilized articles in contact with patient, antiseptically scrubbed hands covered with sterile gloves and antiseptically prepared skin. Surgical site infection is the third commonest nosocomial infection after urinary and respiratory tract infections^{1,2}. Skin preparation eliminates exogenous skin organisms which are an important source of post operative wound infection with substantial morbidity and mortality². The World health organization(WHO) in 1981 suggested antiseptic shower before operation which is still applied in many European countries, but a recent meta-analysis of preoperative antiseptic bathing have showed no evidence in its prevention of surgical site infection¹³. Shaving of the operative site traumatizes the skin and promotes colonization with microorganisms with a 6% post-operative wound infection rate. Use of depilatory cream or clipping with specially designed clippers is associated with lower infection rates of 0.6% and 1.7% respectively².

Face mask have been traditionally used since the early 20th century but its usefulness is not evidence- based. There has been no prospective randomized trial to show its benefit¹⁴. Few bacteria are dispersed from the mouth during normal breathing and quiet conversations, and it is argued that for general abdominal operations masks are not required.⁶ Antibiotic prophylaxis can reduce the wound sepsis rates if the appropriate antibiotics are suitably administered perioperatively as it provides a drug tissue concentration at the time of bacteria contamination during the surgical procedure sufficient to prevent bacterial growth¹⁵. The *surgical incision* in elective (planned) surgery simply requires it to be adequate but a midline incision is required in emergency surgery. A midline incision is simple and rapid, can be extended (providing access to all quadrants of the abdomen), avascular, entails minimal tissue trauma, easily repaired with mass closure, and does not prejudice the placement of a stoma^{3,20,24}. The importance of access is corroborated by the finding of a 40% sepsis rate using a small incision to remove a perforated appendix¹. Restricted exposure and access lead to inadequate surgery with incomplete peritoneal toilet and lavage and limited colonic mobilization.

Wound protection: 40% of dirty / contaminated abdominal surgery have wound infections despite antibiotic therapy¹⁻³. Contamination of the parietes cannot be avoided completely but the





degree of soiling (for instance by intestinal content) can be minimized. Preventive measures include mechanical barriers (absorbent wound towels, plastic ring drapes) and the use of an antiseptic- soaked gauze around a site of potential contamination, for example during anastomosis formation^{16,17}. However, there is no statistical evidence that the incidence of wound infection as distinct from contamination is thereby reduced⁶. Bacterial multiplication occurs in the moist conditions under adhesive drapes, therefore may be useful to hold other drapes and equipment in position, but is not justifiable microbiologically. Contamination of the abdominal parietes may be minimized by elevating the abdominal wall and aspirating pus and contaminated peritoneal fluid via a small incision in the peritoneum before it percolates over and inoculates the wound³.

Bacteriological examination of pus swabbed or collected from septic/ infected foci may indicate the aerobic or anaerobic organisms involved and their sensitivities. Peri-operative antibiotics will suffice if the culture is negative. ¹⁵ If heavily contaminated post-operative (therapeutic dose) antibiotics is required. ⁵

Peritoneal debridement may be required in the septic abdomen. It should not be very radical as iatrogenic injuries to bowel may occur. Loose fluid, non-viable tissue and loose debris are aspirated or mopped out. Adherent fibrin is removed when possible, but not if this traumatizes the underlying viscera. Gentle tissue handling prevents necrosis. Tissue that is bruised or well localized ischaemia develops is more likely to become infected. Extensive dissection to the septic focus is avoided^{3,6}.

Peritoneal lavage is done as soon as the abdomen is opened if gross peritoneal contamination and repeated until a clear return prior to closure¹⁸. Warm normal saline is usually used. Clinical trials have not shown a decreased mortality from using antiseptic solution. Instead antiseptic solutions for example Iodine can cause adhesions and can trigger an allergic reaction⁶. There is evidence that antibiotic lavage (e.g. tetracycline 1mg/ml) may supplement the mechanical saline effect. It has been shown to abolish the risk of bacteria dissemination, has low toxicity, reduces incidence of wound and intraperitoneal infection, permits safe radical surgery, reduces the requirement for post operative antibiotics and abolishes growth of bacteria in peritoneal fluid^{3,18}. Difficulty obtaining a suitable parenteral preparation of tetracycline has forced a change to cefotaxime as the lavage agent (1mg/ml, 0.9% saline) which had been use for many years in paediatric practice⁸. However, antibiotic lavage may also have the problem of causing adhesions and it is of concern if 'antibiotic' lavage is actually needed in the presence of systemic broad spectrum antibiotics^{5,15}.

Intestinal decompression is required in severe intestinal obstruction. This greatly improves access and reduce risk of intestinal perforation^{19,20}. This can be done by either suction aspiration of colonic gas using a 22g i/v cannula through the taenia or by Foley catheter decompression of large and small bowel. The latter is done by passing a Foley catheter via an enterotomy in the terminal ileum and pushed past the ileocaecal valve to anchor with its balloon in the caecum. It could also be used for colonic lavage²¹. Many surgeons carry out on-table colonic lavage of an obstructed left colon during emergency left- sided resection prior to anastomosis for fear of faecal soiling or stercoral perforation^{19,21}. As long as faecal soiling is technically avoided or minimized there is usually no need nor time for on- table colonic lavage especially in these ill patients²⁰.

Surgical Technique

In colorectal surgery adequate mobilization of the colon is essential so that there is redundant gut on at least one side of the anastomosis, so preventing tension at the suture line. Frequently, the inferior mesenteric vein also needs to be divided at the inferior border of the pancreas to gain further length²³⁻²⁵. A selective approach to mobilization is most likely to benefit patients with a high and difficult splenic flexure. The tumour location and the patient anatomy should play a major role in determining the surgeon's decision²⁶. The objectives of simply avoiding tension and maintaining a good blood supply are more important. *Careful handling of the cut ends of the bowel*





and gentle tying of anastomotic sutures so that the bowel ends are just approximated help to prevent tension and tissue necrosis. Overzealous tidying of bowel ends may devascularize the bowel ends^{27,28}. *Maintenance of gut perfusion* by preventing hypoxia and hypotension to which the large bowel is particularly sensitive is also important. When preparing the bowel for anastomosis, the bowel is transected obliquely and slightly backwards towards the antimesenteric border as the blood vessels run in that direction; otherwise an ischaemic tip may occur^{27,30}. Ensuring visible pulsation at the proximal anastomotic segment or visible bleeding at the cut ends is useful²⁹. There are numerous variations in *anastomotic technique*. Although no definite recommendations can be made regarding anastomotic technique, the interrupted serosubmucosal method is adaptable to all colonic anastomoses, and has the lowest reported leak rate of 0.5-3%^{12,35}.

Goligher had documented that most rectal anastomotic disruption occurs in the posterior aspect of the anastomosis.²⁸ Foster concluded that the poor blood supply to the posterior midline of the rectum leads to increased ischaemia and, therefore increased disruption of rectal anastomoses.³³ This is the reason why some authors prefer full-thickness interrupted vertical mattress suturing of the posterior wall of a colorectal anastomosis, approximating and inverting the mucosa intraluminally to act as a mucosal seal but a simple extramucosal suturing of the anterior layer.^{23,24,31} However, many surgeons currently opt to use the circular stapling end to end anastomosis (EEA) device as it is easier and quicker to perform.^{23-25,37} There is easier access with less trauma to the anal sphincter. It is preferred for patients in whom there may be tension in the mesentery on bringing the reservoir down to the anal level. After removal of the staple gun, the integrity of the anastomosis can be checked by direct palpation if within reach, and the mucosal doughnuts also checked for integrity.³⁷ The majority of randomized prospective studies found no difference in leak rate between stapled and hand-sewn anastomosis but more stenosis in the former.³⁸

Intraoperative detection of anastomotic dehiscence

Early detection of a leaking colorectal anastomosis is essential to prevent mortality and the earliest time to identify a leaking anastomosis is at its formation. Several studies advocate intraoperative air testing as a means of identifying the lack of integrity of a colorectal anastomosis.^{40,41} Beard et al found significantly higher clinical (4% vs 14%) and radiological (11% vs 29%) leak rates in patients who were not air tested.⁴¹ In this test, the patient's pelvis is filled with saline; the bowel proximal to the anastomosis is occluded, usually with a non crushing bowel clamp; and then air is insufflated usually with a proctoscope, through the anus, distending the colon and the anastomosis. The surgeon then checks for leakage of air through the anastomosis, which manifests itself as bubbles in the pelvic irrigation. When the precise site of leakage is identified, it can be repaired with Lembert sutures. If repair cannot be adequately done, a defunctioning stoma will prevent the sepsis that may develop from the leak.

Avoidance of anastomosis

As postoperative mortality from anastomotic leak is high, anastomosis is avoided when the risks of leakage are high. Anastomosis is avoided after emergency (I) sided colonic resection in the presence of major contamination and abscess formation. This is compounded by its tenuous blood supply.^{1,3,42} In these cases a Hartmann's procedure (resection of the rectal/ distal colon lesion, oversewing or exteriorization of the rectal stump and formation of a left iliac fossa colostomy) is the safest option. ^{3,43} However, it brings its own peculiar set of problems. A left iliac fossa colostomy brought out under tension can result in complications as problematic as poor anastomosis. Breakdown of the suture line on the rectal stump can lead to significant peritonitis particularly if the intraperitoneal portion is long and packed with stool. Reversal of Hartmann's is a difficult procedure with increased complications including anastomotic leakage. Thus 30-50% of Hartmann's procedures are never actually reversed.^{1-3,25} The recent systematic review comparing outcomes following primary resection and anastomosis (PRA) and Hartmann's procedure in emergency surgery for acute diverticulitis confirms the above observations.⁴⁶ The mortality after



PRA was 7.4% and Hartmann's 15.6% and these results have not improved over the intervening $25 vrs.^{45}$

Single stage procedure

Corroborated by the above observations and the fact that advocates of primary colon anastomosis achieve leak rates of less than 7%, the role of PRA during an emergency admission is increasingly being promoted even in the presence of diffuse or faecal peritonitis. 20,22,45 It however remains controversial and should be used selectively when circumstances are favourable. The increasing use of primary anastomosis probably reflects improvement in perioperative care which anticipate and treat cardiovascular instability and hypoxia promptly, promoting anastomotic healing in the critical first 48hrs after surgery^{5,8}.

The impact of faecal diversion

A covering defunctioning stoma is required if there is (a) gross contamination, (b) for a high velocity missile injury, (c) multiple injuries, (d) hypotension. ¹⁻⁷ A loop ileostomy is favoured to a loop transverse colostomy in defunctioning a distal colonic anastomosis especially because following its closure the blood supply to the distal colon is not compromised, whereas, the marginal artery is potentially at risk when the latter is closed or resected at the time of closure.²³⁻²⁵

The ileostomy can as well cause morbidity, both in its formation and in its closure accounting for 20% of complications. It is often difficult to get a loop of small bowel to reach the anterior abdominal wall after ileal pouch surgery where the small bowel mesentery is pulled taut across the posterior abdominal wall to allow the ileal pouch to reach the anus.⁴³

Proximal faecal diversion does not decrease the rate of anastomotic leak, but has been shown to decrease mortality and septic complications in those patients who do leak.¹ If an elective diversion is performed, stoma closure is performed 3 months after the initial procedure when closure is technically easier due to biological adhesiolysis. Patients who undergo emergent diversion for anastomotic leak have their stomas closed at some point after 3 months²². Some patients with significant prior co-morbidity or who may have been so debilitated by the postoperative complications will not be candidates for closure³₀. Residual pelvic inflammation or scarring from severe anastomotic leak may render the ultimate closure of a proximal colostomy not technically possible or desirable. Prior to closure of any diverting stoma, a water soluble contrast should document healing of the anastomosis³γ. A flexible endoscopic examination will also ensure that a stricture or stenosis has not formed during the period of diversion. If present, the stricture at the colorectal anastomosis must be treated by either endoscopic dilatation or resection. If a proximal anastomosis is performed with a distal stricture in place, the proximal anastomosis is at significantly increased risk of leak²²в.

Abdominal drainage

It is generally futile to attempt to drain an anastomosis or the general peritoneal cavity as an enterocutaneous fistula may ensue¹. The evidence is that drains may cause more problems than they solve if they are placed 'just in case' of a leak. The adhesions that occur in the healing process of the anastomosis or general peritoneal cavity will attract the peritoneal drain (foreign body) which may physically damage the anastomosis or small bowel. Secondly, the anastomosis needs to gain some extra blood supply, which it does by forming adhesions to adjacent vascular structures. If a piece of corrugated plastic is placed beside an anastomosis it will be unable to do this and a leak will be encouraged. The only exceptions to this are where the anastomosis is not watertight, such as with bile and urine, and a collection will interfere with healing⁵¹. Most surgeons are wary of the potential danger suction may do to an anastomosis. Redivac drains are deliberately not placed in the vicinity of anastomoses and are removed after 48hrs^{28,30}.





Drains have been shown to make no difference in the rate of anastomotic dehiscence^{1,47}. They can indeed mislead the surgeon as they easily get blocked. It is preferable for an anastomotic leak to reveal itself so that it can be managed accordingly. If there is no drain you can tell if an anastomosis has leaked by clinical signs backed by a water-soluble contrast study- the definitive investigation to determine if there is a leak¹. Vigilance in the post-operative period is the key, and to remember that anastomotic failure can occur. Large bore drains are useful in sepsis and a modified Foley catheter for continuous irrigation of especially perineal wounds⁴⁹. Saline irrigation is also sometimes infused through presacral drains to prevent large clots from forming and occluding the drains, thereby increasing their efficiency⁴⁷. Transabdominal closed-suction drainage of pelvis following abdominoperineal resection for malignancy is more effective than perineal drainage with respect to perineal wound healing and convenience to the patient⁵⁰. A perineally-placed drain almost always produces local sepsis and delayed healing of the perineal wound⁴⁸⁻⁵⁰.

Closure of the abdomen

Following saline/ antibiotic lavage, the contaminated drapes are discarded and instruments and gloves are changed. Optimum closure technique employs mass closure of the abdominal wall with a continuous monofilament suture which must persist in the wound for at least 6 months). Bites are placed at least 1cm from the wound edge and 1 cm apart taking the subcutaneous fat, anterior and posterior rectus sheath and peritoneum together^{51,52}. Incisional hernias or complete wound dehiscence ('burst abdomen') rarely occur using this biomechanically efficient mass closure technique with Jenkin's rule (4:1 ratio of length of suture to wound) as compared to interrupted suturing⁵¹. However, wound dehiscence may still be influenced by the premorbid state of the patient (malnutrition, sepsis, inoperable malignancy, chronic obstructive airway disease, morbid obesity, jaundice etc) and post operative wound infection⁵³. Mass closure technique is nevertheless still effective for a 'burst abdomen and dehiscence rarely recurs⁵¹.

Further lavage of the subcutaneous space with saline or antiseptic/ antibiotic (cefotaxime) precedes primary skin closure. This strategy even in 'dirty' surgery, is associated with low wound infection rate and routine delayed primary closure of contaminated wounds at first laparotomy is not necessary in civilian practice^{3,8}. Despite good antimicrobial coverage, the incidence of postoperative wound infection in elective colorectal surgery remains in the range of 5 - 10%¹. Systemic antibiotic prophylaxis reduces intra-operative contamination. Local antibiotic delivery to the wound site may help to reduce this rate even further. The implantation of a reabsorbable gentamicin-containing collagen sponge at the operation site in elective colorectal surgery can reduce the incidence of postoperative wound infection when used in association with systemic metronidazole prophylaxis active against anaerobes⁵⁴. If grossly contaminated the subcutaneous layer and skin may be left open. A small bore suction drain in the subcutaneous space may be useful in preventing wound infection especially in the obese^{3,6}. Following abdominal wound closure and dressing, the gauze- covered stoma if created is completed by mucocutaneous interrupted sutures and a stoma bag applied^{3,23-25}.

Conclusion

Intra abdominal sepsis is one of the most challenging situations in surgery. Sepsis and mortality in surgery is obviously commoner in emergency than elective abdominal surgery. The risk of post operative sepsis is related to the degree of contamination of the peritoneal cavity and the operation site. Antibiotics have only a secondary role in abdominal or wound sepsis and not a substitute for the eradication of the source of sepsis and thorough peritoneal or wound irrigation. Good surgical technique will avoid gross spillage from septic lesions or when the bowel is opened and prepared for anastomosis. Sepsis from inadequate attention to technique and incorrect surgical decision making (i.e. surgeon-related factor) remain the single most important factor that can influence the morbidity and mortality in abdominal surgery.





References

- 1. Krukowski ZH, Matheson NA. A ten year computerized audit of infection after abdominal surgery .*Br J Surg* 1988; 75: /857-61 (26)
- 2. Smyth EJ, Emmerson AM. Surgical infection surveillance, *J. Hosp infect* 2000; 45: 173-184(25)
- 3. Krukowski ZH, Matheson NA. Emergency surgery for diverticular disease complicated by generalized and faecal peritonitis: a review. *Br J Surgery* 1984;71: 921-7 (1)
- 4. Molloy RG, Mannick JA, Rodrick ML. Cytokines, sepsis and immunomodulation. *Br J of Surgery* 1993; 80: 289-97 (10)
- 5. Keighley MRB, Williams NS. Perioperative care, In: *Surgery of the anus, rectum and colon*, 2nd edn 1999: WB Saunders London -13
- 6. Hugh Dudley. Sepsis prevention in colorectal surgery (1983) In: *Rob & Smith Operative Surgery* 3, Colon, Rectum and anus: 4th Edn-9
- 7. Carey D, Manas kR, Delicata RJ. Shock. In: *Surgical emergencies* 1st edn (1999) (ed John Monson, Graeme Duthie, Kevin O'Malley) Blackwell science ltd, Oxford-11
- 8. Krukowski Z. Diverticular disease. In: *Colorectal surgery, a companion to surgical practice* 4th edn 2009 ed Robin Phillips; Saunders Elsevier- 45/2
- 9. Samuel Smit. Guidelines for surgery in the HIV patients. *Continuous Medical Education* (CME) 2010: Volume 28 No8
- 10. Weledji E.P., Kamga H.L, Assob N. J, Nsagha D.S. A critical review on HIV/AIDS and wound care. *Afr. J. Clin.Exp Microb.* 2012; vol13,no2 (66-73)
- 11. Horberg A.M, Hurley L.B. Klein D.B, Follansbee S.E, et al. Surgical outcomes in Human immunodeficiency virus infected patients in the era of highly active antiretroviral therapy. *Archives of Surgery 2006;* 141: 1238-1245
- 12. Association of Coloproctology of Great Britain and Ireland. Guidelines for the management of colorectal cancer, 3rd edⁿ. Assoc of Coloproctology of Gt Britain and Ireland, 2007 (31)
- 13. Webster J, S. Osborne, Meta-analysis of preoperative antiseptic bathing in the prevention of surgical site infection. *Br J Surgery* 2006; 93: 1335-1344
- 14. Allyson Lipp. Cochrane's systematic review: surgical face masks. *Nursing practice* 2002;198: 38-56
- 15. Song F, Glenney A.M (1998), Antimicrobial prophylaxis in colorectal surgery: a systematic review of randomized controlled trials. *Health Technol Assess* 1998; 2: 1-87 -36
- 16. Alexander-Williams ST, Oates GD, Brown PR, Abdominal wound infections and plastic wound guards. *Br J Surg* 1972; 59:142-146-43
- 17. Rachave D, Effect of plastic skin and wound drapes on the density of bacteria in operation wounds. *Br J Surgery* 1976; 63: 421-426-44
- 18. Krukowski ZH, Matheson NA, The management of peritoneal and parietal contamination in abdominal surgery. *British J. Surgery 1983;* 70: 440-441
- 19. Deans GT, Krukowski ZH, Irwin ST. Malignant obstruction of the (l) colon. *Br J. Surgery* 1994; 81: 1270-6-3
- 20. Dexter SP, Monson JR. Large bowel obstruction. In: Surgical Emergencies; Eds Monson, Duthrie, O'Malley 1st edn:Blackwell Science (1999)
- 21. Dudley HAF,Radcliffe AG, McGeehan D, Intraoperative irrigation of the colon to permit primary anastomosis. *Br J. Surg* 1980; 67: 80-81
- 22. The SCOTIA study group (1995). Subtotal colectomy versus on-table irrigation and anastomosis. *British Journal of Surgery* 1995; Dec 82(12): 1622-7
- 23. Steele RJC. Colonic cancer. In: *Colorectal Surgery* a companion to specialist surgical practice 2009 (ed Robin Phillips) 4th edn Saunders Elsevier



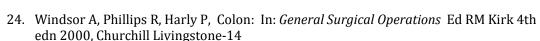

- 25. Phillips RKS. Rectal cancer. In *Colorectal Surgery* a companion to specialist surgical practice 4th edn 2009, Saunders elsevier London
- 26. Brennan M, Branniggan AE, Gleeson F et al. Routine mobilization of the splenic flexure is not necessary during anterior resection for rectal cancer. *Dis Colon Rectum* 2007; 50:302-7
- 27. O'kelly TJ, Krukowski ZH, Intestinal anastomosis, Surgery 1999; 17: (8) 197-200
- 28. Irvin TT, Goligher TC, Etiology of disruption of intestinal anastomoses, *Br J Surg* 1973; 60: 461-4-16
- 29. Hallbook O, Johansson k, Sjjodahl R. laser doppler blood flow measurement in rectal resection for carcinoma- comparison between the straight and colonic J pouch reconstruction. *Br J Surg* 1996; 83: 389-92
- 30. Moran BJ, Heald RJ. Risk factors for, and management of, anastomotic leakage in rectal surgery. *Colorectal Disease* 2001; 3:135-7
- 31. Leslie A, Steele RJC, The interrupted serosubmucosal anastomosis-still the gold standard, *Colorectal Dis*:2003; 5: 362-366
- 32. Halstead WS. Circular suture of the intestine : an experimental study, *Am J Med Sci* 1887; 94: 436-61
- 33. Foster MC, Lancaster JB, Leaper DJ, Leakage of low rectal anastomosis. An anastomotic explanation? *Dis Colon Rectum* 1984; 27:157-8
- 34. Goligher JC, Graham NG, De Dombal FT. Anastomotic dehiscence after anterior resection of rectum and sigmoid, *Br J Surg* 1970; 57: 109-18
- 35. Matheson NA, McIntosh CA, Krukowski ZH. Continuing experience with single layer appositional anastomosis in the large bowel. *Br J. Surg* 1985; 72: S104-6
- 36. Parks AG, Nicholls RJ. Proctocolectomy without ileostomy for ulcerative colitis. *BMJ* 1978;2:85-8
- 37. Heald RJ, Leicester RJ, The low stapled anastomosis, Dis colon Rectum 1981; 24: 437-44
- 38. Lovegrowe RE, Constantimides VA, Heriot AG et al, A comparison of hand –sewn vs stapled ileal pouch anal anastomosis (IPAA) following proctocolectomy: a meta analysis of 4183 patients. *Ann Surg* 2006; 244: 18-26
- 39. Weston Petrides G, Lovegrove RE. Comparison of outcomes after restorative proctocolectomy with or without defunctioning ileostomy. *Arch. Surg* 2008; 143:406-12
- 40. Davies AH, Bartolo DC, Richards AE, et al, Intraoperative air testing: an audit on rectal anastomosis. *Ann R Coll Surg Engl* 1988; 70:345-7
- 41. Beard JD, Nicholson MC, Sayers RD, Lloyd D, Everson NW. Intraoperatve air testing of colorectal anastomoses: a prospective randomized trial. *Br J. Surg* 1990; 77: 1095-7)
- 42. Thornton IJ, Barbul A, Healing in the gastrointestinal tract. *Surg Clin North Am* 1997; 77: 549-73
- 43. Hartman H. Nouveau procede d'ablation des cancers de la partie terminale du pelvien. *Congr Fr chir* 1923; 30: 411
- 44. Arumujam PJ, Bevan L, et al (2003) A prospective audit of stomas- analysis of risk factors and complications and their management. *Colorectal Dis* 2003; 5:49-52
- 45. Constatinides VA, Tekkis PP, Athanasion T et al, Primary resection with anastomosis vs Hartmann's procedure in non-elective surgery for acute colonic diverticulitis: a systematic review. *Dis Colon Rectum* 2006; 49: 966-81
- 46. Ambroselti P, Borst T, et al, Single stage excision anastomosis of (l) colonic obstruction: excision treated as an emergency; *Chirurgie* 1989; 115 (suppl2): FVII
- 47. Jesus EC, Karliczek A, Matos D et al, Prophylactic anastomotic drainage for colorectal surgery. *Cochrane Database . Syst Rev* 2004; 4: CD002100





- 48. Hilsabeck JR, The presacral space as a collector of fluid accumulations following rectal anastomosis; tolerance of rectal anastomosis to closed suction drainage. *Dis Colon Rectum* 1982; 25: 680-4
- 49. Gingold BS, Tagelman DG, The value of pelvic suction irrigation in reducing morbidity of low anterior resection of the rectum- a 10yr experience: *Surgery* 1982;91:394-8
- 50. Weledji EP, Palmer J, Audit of perineal wound healing after primary closure of the perineal wound without perineal drainage in abdominoperineal resection for malignancy. *Br J of Surgery* 2001; 88: 72
- 51. Jenkins TPN. The burst abdominal wound: a mechanical approach: *Br. J of Surgery* 1976; 63: 873-6
- 52. Wadstrom J, Gerdin B, Closure of the abdominal wall: how and why? *Acta chirurgica Scandinavia* 1990; 156:75-82
- 53. Rutten H. J.T, Nijhuis P.H. Prevention of wound infection in elective colorectal surgery by local application of a Gentamicin- containing collagen sponge. *Eur J Surg Supp* 1997; 578: 31-5