



Rare Occurrence: Buruli Ulcers in Gulu, Northern Uganda. A Case report.

D.L.Kitara¹, P.B. Bwangamoi²

¹Senior Lecturer, Department of Surgery, Faculty of Medicine

²Professor of Histopathology, Director of the institute of Research, Graduate studies & Staff Development, Gulu University,

Correspondence to: David L Kitara, Email: klagoro@yahoo.co.uk

A Buruli ulcer (BU) is a disease caused by infection with *Mycobacterium ulcerans*. It is one of the most neglected but treatable tropical diseases. The causative organism is from the family of mycobacteriacae which causes tuberculosis and leprosy. Buruli ulcer has received the least attention than these other two diseases. Its infection leads to extensive destruction of skin and soft tissue and formation of large ulcers usually on the legs or arms. Early diagnosis and treatment are vital in preventing such disabilities. We describe a case report of Buruli ulcer diagnosed using culture and histology and successfully managed in Gulu Regional Hospital using medical and surgical methods.

Introduction

In 1897, Sir Albert Cook, a British physician working at the Mengo Hospital in Kampala, Uganda, described skin ulcers that were consistent with Buruli ulcer (BU)¹. Buruli ulcer is caused by infection with *Mycobacterium ulcerans*¹. It is one of the most neglected but treatable tropical diseases^{1,2}. Infection leads to extensive destruction of skin and soft tissues with the formation of large ulcers usually on the limbs. Patients who are not treated early often suffer long-term functional disability such as restriction of joint movement as well as cosmetic problems^{1,2,3,4,5}. Early diagnosis and treatment are vital in preventing such disabilities^{6,7,8,9}. Buruli ulcer has been reported in over 30 countries mainly in the tropical and subtropical climates but it may also occur in some countries where it has not yet been recognized. Limited knowledge of the disease, its focal distribution and its occurrence mainly amongst poor rural communities contribute to low reporting of cases^{9,10}.

In 1948, Professor Peter MacCallum and his colleagues in Australia provided a detailed description of a similar disease among six patients from the Bairnsdale area near Melbourne^{9,10}. They were the first scientists to isolate the causative organism, *Mycobacterium ulcerans*⁹. In Southern Australia, the disease is still referred to as the Bairnsdale ulcer⁹. In the 1960s, many cases occurred in Buruli County (now called Nakasongola District) in Uganda, giving rise to the most widely used name for the disease – Buruli ulcers^{8,9}. Since the 60s, the disease has apparently disappeared from Uganda with the exception of few cases seen in the West Nile region. But since 1980, the disease has emerged rapidly in several parts of the world, particularly in West Africa⁹. We discuss in this paper, a case report of BU which was diagnosed and managed in Gulu Regional Hospital and make some suggestions on control strategy for the disease.

Case Report

DK a 25 year old male peasant farmer from Koch Goma Sub County in former Gulu District presented to Gulu Hospital Casualty unit during the night of February 2006 with a one month's history of an ulcer in the right thigh. He had moved to several health facilities for treatment but without any improvement. He gave a history that the ulcer started with a small itchy nodule at the right upper thigh. Because of scratching the nodule, it developed into an ulcer three weeks later. He reported to have been cultivating crops in the nearby swamps in his area. He also reported that very often he made sleeping mats from papyrus reeds which he normally collected from the swamps. The proceeds from the sale of the mats was his additional family income. He was in good general condition, afebrile and with a large elliptical ulcer measuring over 25cm in the longest diameter and was covering the anterior and medial portions of the thigh, non-tender, with undermining edges, the base was not fixed to the underlying structures and the floor of the ulcer was clean with just some few scabs and debris and the inguinal lymph nodes were not enlarged and non tender.





Table 1. Characteristic Features of Buruli Ulcers in DK

Characteristics	Present
Painless ulcer	+
Undermining edges	+
Lower limb (site)	+
No palpable inguinal nodes in the area	+
No generalized symptoms	+

^{+ =} is present in the case under review

Investigations

Swabs were taken from the floor and edges of the ulcer. One was used for general microscopy. Gram stain was performed for general bacterial infections while the Zhiel Neelsen (ZN) was performed specifically for the acid alcohol fast bacilli (AAFB). The other swabs were used for culture both for general bacteria on blood agar and MacConkey agar while the third swab was inoculated on Lowenstein Jensen medium for mycobacteria and incubated at 30°C. Both Gram and ZN stains revealed no mycobacterium. However the culture revealed the presence of mycobacterium ulcerans. Similarly, biopsy of the ulcer edges was done and the histology result was comparable with the culture results.

Treatment

The patient was treated with Rifampicin (450mg) and Streptomycin (15mg/kg) daily for eight weeks. When six weeks of treatment had elapsed, the ulcer was skin grafted and the rehabilitation process successfully conducted and patient discharged healed physically in 12 weeks.

Discussion

The true incidence of Buruli ulcers is not well known and although it was first described in Uganda in the sixties, it had literally been eradicated out from this country. This case is particularly interest to us because BU is a rare occurrence in this particular area of Uganda^{1,2,3}. Mycobacterium Ulcerans is an environmental mycobacterium. Recent information suggests that the organism does not live freely in the environment, as was previously thought, but is likely to occupy a specific niche within aquatic environments (e.g. small aquatic animals, biofilms) from where it is transmitted to humans by an unknown mechanism⁹.

Buruli ulcer often starts as a painless, mobile nodular swelling in the skin or may present as a large area of induration or diffuse swelling in the legs and arms^{9,10}. Because of the local immunosuppressive properties of mycolactone, or perhaps as a result of other unknown mechanisms, the disease progresses with no pain and fever, which may partly explain why those affected often, do not seek prompt treatment. However, without treatment, massive ulcers result, with the classical, undermined edges. Sometimes bone is affected causing gross deformities. When lesions heal, scarring may cause restricted movement of limbs and other permanent disabilities in about a quarter of patients¹⁰. Although slow growing, *M. ulcerans* can be cultured from human lesions on Lowenstein Jensen medium for mycobacteria, at incubation temperature between 29–33°C. *M. ulcerans* produces a destructive toxin, mycolactone, which causes tissue damage and inhibits the immune response. The toxic effects of mycolactone explain most of the virulence of this organism^{9,10}. This typically explains the experience DK had throughout the course of the disease up to the diagnosis.

The exact mode of transmission of BU is not known. Some patients state that lesions develop at the site of antecedent trauma¹⁰. Buruli ulcer frequently occurs near water bodies – slow flowing rivers, ponds, swamps, lakes and cases have also occurred following flooding^{9,10}. Exposure risk factors of economic and social activities that take place near water bodies are the major source of infections. The disease can affect any part of the body, but in about 90% of cases the lesions are on the limbs, with nearly 60% of all lesions on the lower





limbs. There is also no evidence that the disease can be transmitted from person to person ^{9,10}. In Uganda, sociocultural beliefs and practices strongly influence the health-seeking behaviours of people affected by BU. The first recourse is often traditional treatment. In addition to the high cost of surgical treatment, fear of surgery and concerns about the resulting scars and possible amputations may prevail^{1,2,3,4,5}. Disfiguration stigma is a problem that also prevents people from seeking early treatment. The long hospital stay, huge losses in productivity for adult patients which also affects children educational opportunities.

Recommended control strategies

Early clinical detection of cases at the community level, and community participation, Laboratory confirmation of cases, training of health workers and village health workers, case management (a combination of antibiotics, surgery and prevention of disability /rehabilitation), strengthening of health facilities, and monitoring and evaluation of control activities.

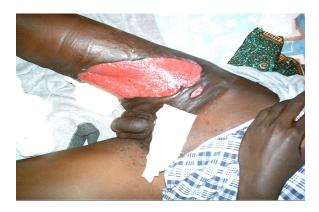

Figure 1. The case we reported for DK, 25 year old (Picture above reproduced with patient's permission)

References

- 1. Lunn, HF, Connor, DH, Wilks, NE, et al. Buruli (mycobacterial) ulceration in Uganda. (a new focus of Buruli ulcer in Madi district, Uganda): Report of a field study. *East Afr Med J* 1965; 42:275.
- 2. Clancey, JK, Dodge, OG, Lunn, HF, Oduori, ML. Mycobacterial skin ulcers in Uganda. *Lancet* 1961; 2:951.
- 3. Clancey, JK. Mycobacterial skin ulcers in Uganda: description of a new mycobacterium (Mycobacterium buruli). *J Pathol Bacteriol* 1964; 88:175.
- 4. Barker, DJ. Buruli disease in a district of Uganda. J Trop Med Hyg 1971; 74:260.
- 5. Barker, DJ. The distribution of Buruli disease in Uganda. Trans R Soc Trop Med Hyg 1972; 66:867.
- 6. Smith, PG, Revill, WD, Lukwago, E, Rykushin, YP. The protective effect of BCG against Mycobacterium ulcerans disease: a controlled trial in an endemic area of Uganda. *Trans R Soc Trop Med Hyg* 1977; 70:449.
- 7. Portaels, F, Aguiar, J, Debacker, M, et al. Mycobacterium bovis BCG vaccination as prophylaxis against Mycobacterium ulcerans osteomyelitis in Buruli ulcer disease. *Infect Immun* 2004; 72:62.
- 8. BCG vaccination against mycobacterium ulcerans infection (Buruli ulcer). First results of a trial in Uganda. *Lancet* 1969; 1:111.
- 9. Resolution WHA57.1 Surveillance and control of Mycobacterium ulcerans disease (Buruli ulcer). In: Fifty-seventh World Health Assembly, Geneva, 17–22 May 2004. Resolutions and decisions. Geneva, World Health Organization, 2004 (WHA57/2004/REC/1):1–2
- 10. Johnson, PD, Hayman, JA, Quek, TY, et al. Consensus recommendations for the diagnosis, treatment and control of Mycobacterium ulcerans infection (Bairnsdale or Buruli ulcer) in Victoria, Australia. *Med J* 2007; 186:64.





Multiple Facial Abscesses as an Adverse Outcome of Cosmetic Dermal Filling: A Case Report

S.A. Salati, B al Aithan

Department of Surgery, College of Medicine, Qassim University, KSA *Correspondence to:* Dr Sajad Ahmad Salati, Email: docsajad@gmail.com

Dermal fillers have been globally introduced over the last few decades as relatively harmless agents of body rejuvenation. But complications do occur if due care is not exercised. We treated one such case who reported with multiple facial abscesses after dermal filler injections.

Introduction

Dermal fillers have virtually revolutions the field of cosmetic surgery in recent times due to their ability to restore youthful appearances without undergoing any surgical operations. However the widespread use of these dermal fillers has brought in a new disease entity in form of dermal filler complications. Infection at the dermal filler site is one such important complication which is reported in literature. We present a a 39 years old lady who presented to us with multiple facial abscesses after injection of unknown dermal filler.

Case report

A 39 years old lady reported with left facial swelling and pain of 4 days duration. The patient initially denied any sort of intervention but after proper counseling, revealed the history of having received facial dermal filler injections at the hands of an uncertified practitioner. The patient was totally unaware of the nature of the dermal filler or the possible complications of the procedure. On examination, the patient was febrile and had erythema and tenderness over left side of face with pus pointing at one spot (Fig1). Laboratory works showed leucocytosis with shift to the left (WBC- 18200/cc with 91% Neutrophils). Imaging by ultrasound revealed multiple small abscesses over the left face ranging in size from 5mm to 7 mm (Fig2) and a single big abscess measuring 35mm x 29mm (Fig 3). The bigger abscess was stabbed and drained under conscious sedation. The abscess contained frank pus which grew Staphylococcus aureus sensitive to amoxicillin/clavulanic acid. After 8 days of antibiotic intake, the patient became asymptomatic and all features of inflammation subsided and there were no residual cosmetic deformities. She was followed up for 6 months and there were no further events.

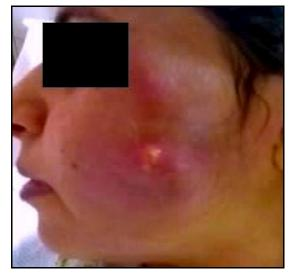

Figure 1. Left Facial Abscesses 7 Days after Dermal Filler Injections





(Online)

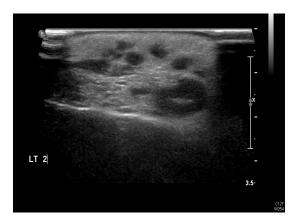

Figure 2. Ultasonography Image Showing a Multiple Superficial, Left Facial Abscesses

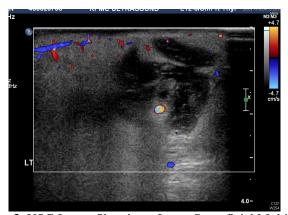

Figure 3. USG Image Showing a Large Superficial Multiloculated Facial Abscess

Discussion

Over the last two decades, there has been a revolution in the approach to facial rejuvenation due to evolution of wide range of dermal fillers. The fillers have gained unprecedented popularity due to the ability of regaining a more youthful appearance in aging population without the involvement of surgical blades, as well as the ease of office procedures without anesthesia offering minimal downtime and predictable results¹. The other major cause for this widespread use includes emergence of corporate culture which regards youthful labor as an asset and puts older ones at disadvantage and hence the urge of aging workers to seeks means of regaining a youthful look. In experienced hands, fillers of reputed companies have been found to be effective and extremely safe ². However, fillers are foreign bodies and need to be injected blindly at a certain level of the skin and hence have the potential to end up in wide range of complications ³ particularly in the hands of inexperienced. Most of the complications of fillers are self-limiting and mild including bruising, ecchymoses and burning sensation at the site of injection. However there are major adverse outcomes mentioned in literature which include injection site infection, allergic reactions, granuloma formation, angioembolisation, Tyndall effect, soft tissue necrosis, panniculitis and permanent scarring.

As far as the infection at filler site is concerned, it is generally reported to be result of breach of aseptic techniques and use of unsafe and spurious products by unqualified practitioners. This sort of malpractice is being widely reported due to ever increasing profitability of the dermal filler market. Our case had also been





treated by an unqualified person and that our case was neither aware of the nature of the product nor the adverse consequences of the procedure. In a series of post dermal filler granulomas published by Lombardi et al⁴, only 3 out of 11 patients were aware of the nature of injected filler.

In the infective complications which manifest within 2 weeks of injection, the causative bacteria are the usual flora like Staph. aureus, etc as was cultured in our case. However, in infections manifesting later on, even atypical Mycobacteria have been cultured by many workers ⁵. Buttock augmentation can get complicated with fecal flora like E.coli⁶. Dermal filling has also been reported to lead to reactivation of Herpes simplex infection. In chronic infections due to dermal fillers, some workers have proved the role of biofilms ⁷ particularly with hydrophobic silicone and combination gels. Management may be medical in form of specific antibiotics and psychological support or surgical in form of drainage of abscesses ⁸ or debridement and wound coverage as required.

The aspect which needs to be stressed is the importance of disseminating proper information about dermal fillers among general populations particularly with reference to complications so that the patients do not get exploited due to ignorance. There is also a need to educate the general practitioners and emergency physicians about this evolving branch so that the complications are properly detected and treated. For the physicians offering dermal filling services, it is recommended in literature that they should have a thorough knowledge of their characteristics and of the anatomy of the area to be treated and the proper techniques of filling to ensure correct administration and optimal aesthetic results ^{1,3,9} Prior to any treatment, details of the procedure, the desired effects, durability, and potential risks of the filler to be injected should be discussed with the patient and fully informed consent secured.

Acknowledgement

To our respected patient for allowing us to use the images for academic purposes.

References

- 1. Bassichis BA. Facial dermal fillers: selection of appropriate products and techniques. Aesthet Surg J. 2008; 28(3):335-47.
- 2. Alam M, Dover JS. Management of complications and sequelae with temporary injectable fillers. Plast Reconstr Surg 2007; 120 (Suppl 6):98s-105s.
- 3. Lafaille P, Benedetto A. Fillers: contraindications, side effects and precautions. Cutan Aesthet Surg. 2010; 3(1):16-9.
- 4. Lombardi T, Samson J, Plantier F, Husson C, Küffer R. Orofacial granulomas after injection of cosmetic fillers. Histopathologic and clinical study of 11 cases. J Oral Pathol Med. 2004; 33(2):115-20.
- 5. Toy BR, Frank PJ. Outbreak of Mycobacterium abscesses infection after soft tissue augmentation. Dermatol Surg. 2003; 29 (9):971-73.
- Campana M, Lazzeri D, Rosato L, Perello R, et al. Late-onset gluteal Escherichia coli abscess formation 7 years after soft tissue augmentation with Bio-Alcamid in a HIV-positive patient. J Plast Reconstr Aesthet Surg. 2010; 63(9):e709-10.
- 7. Christensen L, Breiting V, Janssen M, Vuust J, Hogdall E Adverse reactions to injectable soft tissue permanent fillers. Aesthetic Plast Surg. 2005; 29(1):34-48.
- 8. Goldan O, Georgiou I, Farber N, Winkler E, Haik J, Orenstein A Late-onset facial abscess formation after cosmetic soft tissue augmentation with bio-alcamid. Aesthet Surg J. 2007; 27(4):416-18.
- 9. Cohen JL. Understanding, avoiding, and managing dermal filler complications. Dermatol Surg 2008; 34 (Suppl.1):s92-99