

Ain Shams University

The Egyptian Journal of Medical Human Genetics

www.ejmhg.eg.net www.sciencedirect.com



ORIGINAL ARTICLE

Interleukin 6 (IL₆) as a predictor outcome in patients with compensated cirrhosis and symptomatic gall stones after cholecystectomy

Elham Ragab^a, Asmaa Hegazy^{b,*}, Mosaad Morshed^c, Saleh El-Awadi^c, Wael Khafagi^c, Ahmad Moatamed^c

^a Clinical Pathology Department, Faculty of Medicine, Mansoura University, Egypt

^b Internal Medicine Department, Faculty of Medicine, Mansoura University, Egypt

^c General Surgery Department, Faculty of Medicine, Mansoura University, Egypt

Received 15 November 2011; accepted 12 January 2012 Available online 15 May 2012

KEYWORDS	
KE I WORDS	Abstract Compensated cirrhosis means that the liver is heavily scarred but can still perform many
Interleukin 6;	important functions; many peoples with compensated cirrhosis have gall bladder stones. The advan-
Liver cirrhosis;	tages of laparoscopic cholecystectomy (LC) for most patients have been extensively published.
Cholecystectomy	However its benefits and successful use in patients with cirrhosis are less documented.
	The study compromised 50 patients with symptomatic gallstone in compensated liver disease and
	undergone either open cholecystectomy (OC) or laparoscopic cholecystectomy. These patients were
	randomized into two groups: Group I included 24 patients who underwent OC, and group II
	included 26 patients who underwent LC. Patient's age, sex, clinical presentation and Child-Tur-
	cotte-Pugh (CTP) class were documented. No patients in this study had CTP class c cirrhosis.
	IL-6 was measured by ELISA, postoperative pain (measured by Visual analog scale), hospital
	stay, blood loss, recovery time (return to work), and liver function tests were documented.
	IL-6 was significantly lowered at 6th hour and 12th hour post operative in LC group. Mean surgical
	time was significantly longer in OC than LC group, (mean \pm SD, 96.6 \pm 32 vs 58.7 \pm 23.8 min,
	P = 0.037). No patients in group II required any blood replacement in contrast to 9 patients

* Corresponding author. Tel.: +20 0119334743. E-mail address: Asmaahegazy@live.com (A. Hegazy).

1110-8630 @ 2012 Ain Shams University. Production and hosting by Elsevier B.V. All rights reserved.

Peer review under responsibility of Ain Shams University. http://dx.doi.org/10.1016/j.ejmhg.2012.03.004



Production and hosting by Elsevier

(37.5%) in group I. Intraoperative bleeding remained significantly higher in group I (P = 0.043). No patients in group II had wound complications compared with 5 patients (29.14%) in group I. Group I had significantly longer hospital stay than group II, mean 9.0 + 1.3 days (median 7) vs 2.3 days + 1.9 (median 2.5); P = 0.001.

Our results were demonstrated that laparoscopic cholecystectomy can be performed safely in patients with CTP class A and B cirrhosis. IL-6 was more significantly, increased post operatively in open cholecystectomy than laparoscopic one and it correlated well with intensity of operative trauma.

© 2012 Ain Shams University. Production and hosting by Elsevier B.V. All rights reserved.

1. Introduction

Hepatitis C virus (HCV) infection affects an estimated 170 million individuals worldwide, and 5 million in the United States, where it is currently recognized as the most prevalent bloodborne infection and the leading indication for a liver transplant [1].

Treatment of HCV with pegylated interferon- α -2a is successful in eradicating virus from only 30% to 80% of those treated, with individuals infected with the more resilient geno-type-1 virus having markedly lower response rates than those with non-genotype-1 infections. Additionally, differences in outcome have been described by race, with African Americans having significantly lower response rates than Caucasian Americans [2–4].

Expressed in a number of different cell types, including, hepatocytes, macrophages, B-cells and T-cells, interleukin-6 (IL-6) is a pleiotropic cytokine important in the immunologic response to infections. IL-6 plays an important role in HCV infection as well as the response to IFN therapy. In addition to interacting with crucial components of the interferon response pathways, IL-6 is an activator of acute phase proteins in hepatocytes. A recent study has suggested the potential importance of IL-6 in the treatment response of HCV patients to interferon-based therapy [5].

It has been reported that the degree of post operative inflammation is reduced after laparoscopic surgery. Other groups also observed significantly better preservation of lymphocytes subpopulations, neutrophil function, and cell-mediated immunity after laparoscopic vs open colorectal surgery. Furthermore, it has been observed that cell-mediated immunity, as assessed by delayed-type hypersensitivity testing in humans, is better preserved after laparoscopic vs open colorectal resection. This lesser degree of operative stress was also confirmed by experimental animal studies by Matthias et al. [6]. Infection with hepatitis C virus (HCV) has become the most important public health problem in Egypt.

There is a high incidence of anti-HCV seropositivity among the Egyptian population, with an overall age-adjusted prevalence of HCV antibodies of 21.9% [7]. Schistosoma mansoni (SM) is endemic in Egypt. The prevalence of Schistosoma mansoni in the Nile River Delta extends to 45% of the population [8]. Chronic viral hepatitis C and infection with SM are the two major causes of chronic liver disease in Egypt [9].

Gallstones are twice more prevalent in patients with cirrhosis than in the general population [10]. Factors implicated in the higher incidence of gall stone formation include hypersplenism, increased levels of estrogen, and increased intravascular hemolysis with reduction in gall bladder emptying and motility [11,12]. The technical challenge and risk of performing open cholecystectomy (OC) in patients with compensated cirrhosis and symptomatic gall stone disease have been well documented [13,14]. The severity of cirrhosis assessed with Child-Turcotte-Pugh (CTP) classification, is a major determinant in deciding which treatment approach is optimal. Since the introduction of laparoscopic cholecystectomy (LC), a controversy regarding which procedure is preferable for patients with cirrhosis has arisen [15,16].

Several studies reported good results and suggested liberal use of LC in patients with early-stage cirrhosis and symptomatic gall stone disease [17,18]. No definite data have been offered to prove LC should be the first surgical line in patients with cirrhosis [19]. The present study is a prospective analysis comparing the results of OC and LC in patients with compensated cirrhosis and symptomatic gall stone disease. The purpose of this study was to compare the risks and benefits of performing open cholecystectomy (OC) and laparoscopic cholecystectomy (LC) in patients with compensated cirrhosis, and role of IL-6 post operative.

2. Patients and methods

This study included 50 patients with hepatic cirrhosis and symptomatic gall stones disease who underwent cholecystectomy at Mansoura University Hospital, Mansoura, Egypt. These patients were subjected to a thorough history and clinical examination focused on manifestation of gall stone disease and chronic liver disease.

The following laboratory investigations were performed: urine and stool analysis; liver function tests (serum bilirubin, ALT, AST, prothrombin time, INR and serum albumin); whole blood picture; kidney function tests; HCV and HBV markers.

The diagnosis of schistomiasis was based upon positive stool analysis or positive rectal snip for schistosomal egg. A history of repeated antischistosomal treatment and/or positive indirect hemagglutination assay (IHA) for schistomiasis indicated previous exposure [20]. Patients positive for schistosoma mansoni (SM) with negative viral markers were considered pure SM. Patients with positive anti HCV antibodies, high liver enzymes, positive HCV by RT-PCR, and negative for schistomiasis were assigned to the pure HCV group. Patients positive for both HCV and schistomiasis constituted up the mixed (HCV + S) group. Patients positive for HBV and negative for HCV are considered pure HBV group. Patients positive for both HCV and HBV made up the mixed (HCV + HBV) group.

HCV-RNA analysis was done on serum samples that had been stored at -70 °C immediately after collection. In brief,

extracted RNA was converted into cDNA that was used as a template for PCR amplification using primer sequences derived from highly conserved 5'-non-coding region of the genome (outer primers: sense 5'-CCA TGG CGT TAG TAT GAG TG-3, anti-sense 5' TGC TCA TGG TGC ACG GTC TA-3 and inner primers: sense 5'-AGA GCC ATA GTG TGC GG-3', anti-sense 5'-CTT TCG CGA CCC AAC ACT AC-3').

HCV genotypes for all patients were performed by reverse transcription polymerase chain reaction (RT-PCR) using specific primers. The typing assay is based on a first outer PCR utilizing consensus primers to amplify the 284 bp segment of the HCV core gene. Thereafter 1.0 ml of the first PCR product is used as a target in a second PCR with one consensus upstream primer and four type specific downstream primers, each giving a product of a type specific size.

Genotypes of HCV were distinguished from each other by the size of product: 52 bp for type I, 141 bp for type II, 173 bp for type III, and 126 bp for type IV. The diagnosis of cirrhosis had been proven on clinical basis, laboratory results, macroscopic intra-operative appearance and liver biopsy (15 patients preoperative and 13 patients intra-operative). The prepared slides were examined by a pathologist to detect and stage fibrosis as described by Knodel et al. [21] and the histopathologic activity index based on the assessment of portal inflammatory infiltrate, interface hepatitis and parenchymal necrosis (Figs. 1–4). The diagnosis of gall bladder lithiasis had been determined in all patients by clinical history and abdominal ultrasonography.

Pathological processing for liver biopsy specimen was as follows: 4 mm sections were prepared from paraffin blocks and stained for hematoxyline and eosin stain, masson trichrom. Reticulin, PAS and PAS-diastase stains.

HBsAg and HBcAg immunochemistry were applied routinely to all liver biopsy specimens. Monoclonal antibody to HBsAg and polyclonal antibody for HBcAg were applied (Zymed, South San Francisco, CA). Any positive cases for HBV were excluded. Prepared slides from liver biopsy specimen were examined blindly by the pathologist. Degree of necroinflammatory injury and stage of fibrosis were assessed according to [21], however, with modification. Histologic activity index (HAI) is based upon the assessment of portal inflammatory infiltrate, interface hepatitis and parenchymal necrosis, with score range from 0 to 18. It was considered as

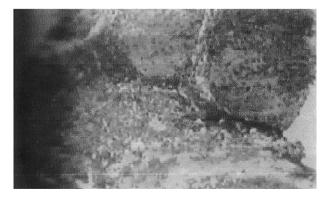

Figure 1 A case of chronic hepatitis with marked activity and cirrhosis showing interface hepatitis with marked lymphocytic infiltration (H & $E \times 40$).

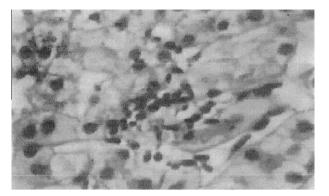

Figure 2 A case of hepatitis C showing focal liver cell necrosis replaced by inflammatory cells (H & $E \times 100$).

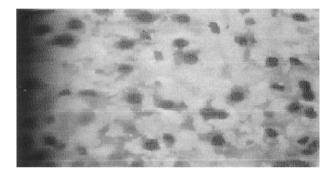

Figure 3 A case of hepatitis B showing ground glass hepatocytes (H & $E \times 100$).

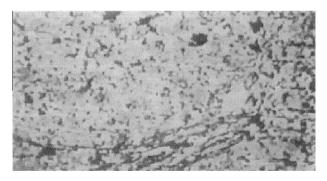

Figure 4 Liver biopsy with Schistosomal granuloma with central bilharzial ovum in the portal area (H & $E \times 100$).

minimal (1–3), mild (4–8), moderate (9–12) and severe (13– 18). Fibrosis is staged separately on a scale of 0–4, corresponding to absent fibrosis up to cirrhosis (based on Desmet system). Randomization was carried out using presealed envelops immediately before the surgery.

The Child-Turcotte-Pugh classification system was used to assess the severity of cirrhosis. No patients in this study had CTP class C cirrhosis. All operations were performed under general anesthesia; hepatotoxic drugs were avoided. Estimated intra-operative bleeding was recorded from surgical reports, and blood loss was classified as less than 200 ml, 200–500 ml, and more than 500 ml. Blood replacement was also documented. Surgical and anesthetic times were documented as intraoperative findings, perioperative complications, and length of hospital stay. A standard laparoscopic procedure was used for all patients, as described by [22].

Conventional cholecystectomy employed a 13 cm subcostal incision (10 patients) or upper right paramedian incision (14 patients). Post operative subjective pain score on mobilization using the VAS (Visual analog scale) was recorded on the 1st, 3rd, 7th, post operative days [23]. Also the serum interleukin-6 was measured at the 6 h, and the 12 h, post operative using immunoassay.

IL-6 assay by ELISA (Titrezyme perspective biosystem): 2 ml of blood sample was withdrawn from all subjects under sterile condition, centrifuged at 3000 rpm for 15 min and the non-hemolyzed serum was separated and preserved at -70 °C till cytokine assay. Circulating serum IL-6 level was determined using ELISA assays as described by the manufacturer. The patients are followed up weekly for the 1st month, monthly for the first three months and every three months for a range of 12 months to 36 months, clinically, laboratory (liver function test) and radiological (abdominal ultrasound). Statistical comparison between the OC and LC groups was made with Fisher's exact test for variables with continuous or ordinal distribution.

3. Results

The patients demographic data, and clinical presentation of gall bladder disease, etiology of liver disease, and its severity are shown (Tables 1–3). Three cases were converted from laparoscopic into open cholecystectomy (one patient due to dense vascular adhesions, patients due to difficult dissection of Calôts triangle and another patient due to uncontrollable liver bed bleeding). Table 4 showed shortened surgical time and hospital stay for LC group in comparison to OC group (P < 0.05). There was a significant intraoperative blood loss in OC group (P < 0.05). Ten patients were in need of blood transfusion ranging from 1 to 2 units, but the estimated post operative blood loss was statistically insignificant reduced pain (subjective) score in LC group and similarly less burden on the patients metabolic response as reflected by lowered

Table 2 Eti	ology of	liver	disease.
-------------	----------	-------	----------

Etiology	OC gro	up	LC group	
	n (24)	%	n (26)	%
Mixed HBV & HCV	3	12.5	3	11.54
Pure HBV	1	4.17	2	7.69
Pure schistosomal	3	12.5	4	15.38
Pure HCV	9	37.5	11	42.31
Mixed schistosomal & HCV	7	29.17	7	26.92
HCV = hepatitis C virus				

HBV = hepatitis B virus.

T-11.	2	C	 	 - :

Table 3	Severity of hepatic	cirrnosis.		
CTP	OC group		LC group	
	n (24)	%	n (26)	%
A	17	71	22	85
В	7	29	4	15
С	0	0	0	0

CTP = Child-Turcotte-Pugh.

Table 4	Surgical	time and	hospital	stay.

0	1		
	OC group	LC group	P value
	n (24)	n (26)	
Surgical time (min	ı)		
Mean ± SD	96.6 ± 32	58.7 ± 23.8	< 0.05
Range	50.0-137	47–116	
Hospital stay (day	,)		
Mean + SD	9.0 ± 1.3	2.3 ± 1.9	< 0.05
Range	3–7	1-8	

IL-6 level at the 6th hour and the 12th hour post operative (P < 0.05). No operative mortality in both groups. Lastly Table 7 showed patients morbidity which is more frequent in OC group than LC group (P < 0.05), with statistically significant difference as regard to readmission in OC group (three patients with encephalopathy, one patient with ascetic fluid

Patients	OC group		LC group		P value
	n (24)	%	n (26)	%	
Age					
Mean + SD	42.3 + 15.3		40.6 + 14.1		NS
Sex					
Male	10	41.7	10	38.5	NS
Female	14	58.3	16	61.5	
Clinical presentation					
Acute cholecystitis	2.0	8.3	1	3.8	NS
Biliary colic	22.0	91.7	25	96.2	

NS = non-significant.

OC = open cholecystectomy.

LC = laparoscopic cholecystectomy.

 Table 5
 Intra & post operative blood loss (mL).

	OC grou	OC group		LC group	
	n (24)	%	n (26)	%	
Intra opera	tive loss				
< 200	9	37.5	20	76.9	$< 0.05^{*}$
200-500	6	25	4	15.4	
> 500	9	37.5	2	7.7	
Blood trans	fusion				
Yes	10	41.7	0	0.0	$< 0.05^{*}$
No	14	58.3	26	100	
Post operat	ive loss				
< 200	20	83.33	25	96.15	NS
200-500	2	8.3	1	3.84	
> 500	2	8.3	0	0	

* = Significant.

leak, one patient with wound hemorrhage, and one patient with wound infection necessitating debridment) and deterioration of liver function in OC group. Although bile leakage was more common in LC group (11.5%) but it showed no significant value.

4. Discussion

Chronic liver disease represents a major cause of morbidity and mortality worldwide. The major etiologies are chronic infection with hepatitis B (HBV) and C (HCV) viruses, and alcoholic and non-alcoholic fatty liver disease. Chronic hepatitis B and C are the leading causes of cirrhosis and of hepatocellular carcinoma worldwide. Approximately 400 million people are chronically infected with HBV and 25–40% of them die of cirrhosis and of its end-stage complications [24].

HBV is the most important carcinogen after tobacco and the incidence of hepatocellular carcinoma is 300,000 cases per year [25]. Chronic hepatitis C is a major health concern with around 200 million individuals affected worldwide, with a greater prevalence in Western countries. Natural history studies indicate that advanced fibrosis and cirrhosis develop in about 20–40% of patients with chronic viral hepatitis [12].

Since the first laparoscopic hepatic lobectomy performed by Reich in 1991, the laparoscopic operation procedure has been practiced in the hepatobilliary surgery [16,26]. Because of the abundant blood supply for the liver and pneumoperitoneum, hemorrhage and gas embolism often occur during operation [27]. Laparoscopic hepatic lobectomy is an operation procedure with high difficulties and risks [28].

However, in recent years, with the development of laparoscopic instrument and operative skills, laparoscopic hepatic lobectomy has gradually become a common operation procedure in clinical practice [29,26]. It has many advantages over the traditional open operation. In the traditional open operation, T-pieces should be placed in the common bile duct to drain the bile after exploration of the common bile duct, which provides channels for surgeon to take out the possible remnant gallstones. However, it also bring about heavy burdens on the patients, such as prolonged hospitalization time, unbalance

	OC group		LC group		P value
	Mean	\pm SD	Mean	\pm SD	
Post operative pain					
lst day	8.7	0.77	3.9	0.41	< 0.05
3rd day	5.46	0.47	2.1	0.35	< 0.05
7th day	4.41	0.73	1.3	0.48	< 0.05
Post operative IL-6	Mean	Range	Mean	Range	
6th hour	1150	1250-750	450	550-450	< 0.05
12th hour	900	1100-700	400	500-320	< 0.05

Table 7 Patients morbidity.

	OC group		LC group		P value
	n (24)	%	n (26)	%	
Morbidity	16	60	8	30.7	< 0.05
Pulmonary infection	3	12.5	1	3.8	NS
Urine retention	2	8.3	0	0	NS
Deterioration of liver function	8	40	4	15.4	< 0.05
Ascitic fluid leak	4	16.7	1	3.8	NS
Bile leakage	1	4.2	4	11.5	NS
Encephalopathy	1	4.2	0	0	NS
Wound complications					
Hemorrhage	2	8.3	1	3.8	NS
Infection	5	20.8	0	0	< 0.5
Readmission	6	25	0	0	< 0.5
Incisional hernia	4	16.7	0	0	

NS = non-significant.

P < 0.05 = significant.

between electrolytes and digestive dysfunction caused by the T-piece, complicated care for the T-piece. Researchers have tried to solve these problems for a long time. In the early 1980s, open cholecystectomy in patients with cirrhosis was associated with a post operative mortality ranging from 7% to 26% [30–33]. Excessive blood loss, post operative liver failure, and sepsis were responsible for most of these deaths [34].

The importance of stratifying patients according to CTP criteria as a method to predict perioperative complications was clearly demonstrated. By the late 1980s better surgical results had been published for cirrhotic patients with normal hepatic synthetic function who underwent elective cholecystectomy [10,13]. Open cholecystectomy was subsequently considered an acceptable therapeutic option in patients with CTP class A and B cirrhosis. If the patient had class C cirrhosis and symptomatic gallstone disease, attempts were made to improve the patient's hepatic function and control of ascitis to allow for a safer elective operation [35,36]. Since the introduction of LC, question of whether cirrhotic patients might benefit from this less invasive approach has been arisen, but not fully answered. Several recent studies [32,37,35,38,14] have demonstrated that LC in Child A and B cirrhosis was safer and better tolerable than OC.

There were less incision-related complications, no mortality, low morbidity, shorter operative time and hospital stay and fewer transfusion requirements [18,19]. In this study the absence of mortality and low morbidity in the laparoscopic group confirms the privileged indication of laparoscopic cholecystectomy in cirrhotic patients, also the low conversion rate was similar to non-cirrhotic patients which narrow the spectrum of conversion and enhance laparoscopist to maintain that low conversion threshold. These data also confirmed by Marino, and Saeki et al. [37,39]. Also the shortened surgical time of laparoscopic group with meticulous surgical procedure and the shortened hospital stay is related to less morbidity and better local and systemic responses (physiologic, immunologic and metabolic) to this minimal invasive surgery [18].

In this study the reduced blood loss in the laparoscopic group, whether operative or postoperative, is related to the meticulous dissection (magnified surgical field) and the pneumoperitoneum barohemostatic effect. These data correlate with the finding of [15,19,40,38]. The serum II-6 level postoperatively was significantly increased, more in open cholecystectomy than laparoscopic one. These data proved that the serum IL-6 correlates well with the intensity of operative trauma [41– 43]. The low subjective pain threshold and low objective interleukin 6 levels in LC group signify less body physiologic response to this minimal invasive procedure and support its liberal use in these fragile patients as reported by [44,6]. Similarly the absence of intraoperative intestinal retraction and less pain in the laparoscopic group explain the low occurrence of postoperative ileus and urine retention [45]. Moreover the absence of parietal incision in the laparoscopic group declines the incidence of pulmonary complications, incisional hernia, and readmission. These findings also reported by [46].

Also the reduced bleeding, intraoperative and postoperative, minimal dissection and shorter operative time explain the lack of deterioration in liver function [47,14]. Nevertheless the shortened hospital stay, less morbidity and absent readmission decrease the total patient costs similar to those reported by [48]. Lastly laparoscopy as an alternative to open cholecystectomy is both beneficial to the patient and the surgeon. Laparoscopic cholecystectomy in cirrhotic patients prevents the hypervascular adhesions that contraindicate orthotopic liver transplant [49] and lessen the contamination risk to the medical and paramedical personnel [50].

5. Conclusion

An elective LC should be considered for every patient with CTP class A or B cirrhosis and symptomatic gallstone to prevent minimized biliary tract complications and the procedure had a better outcome (less mortality and morbidity), shortened operative time and less hospital stay, tolerable loco-systemic body response, wide range of safety (neither decomposition nor prevent orthotopic liver transplant), less economic, and preserve surgeon's safety.

References

- [1] Brown RS. Hepatitis C and liver transplantation. Nature 2005;436:973–8.
- [2] Conjeevaram HS et al.. Peginterferon and ribavirin treatment in African American and Caucasian American patients with hepatitis C genotype 1. Gastroenterology 2006;131:470–7.
- [3] Jeffers LJ, Cassidy W, Howell CD, Hu S, Reddy KR. Peginterferon alfa-2a (40 kDa) and ribavirin for black American patients with chronic HCV genotype 1. Hepatology 2004;39:1702–8.
- [4] Muir AJ, Bornstein JD, Killenberg PG. Peginterferon alfa-2a and ribavirin for the treatment of chronic hepatitis C in black and non-hispanic whites. N Engl J Med 2004;350:2265–71.
- [5] Huang Y et al.. Defective hepatic response to interferon and activation of suppressor of cytokine signaling 3 in chronic hepatitis C. Gastroenterology 2007;132:733–44.
- [6] Matthias WW, Hüttl TP, Winter H, Spelsberg F, Angele MK, Heiss MM, Jauch KW. Immunological effect of laparoscopic vs open colorectal surgery. Arch Surg 2005;140:692–7.
- [7] Frank C, Mohammed MK, et al.. The role of parenteral antischistosomal therapy in the spread of hepatitis C virus in Egypt. Lancet 2000;355:887–91.
- [8] Cline BL, Richards FO, El Alawy MA, et al.. 1983 Nile Delta schistomiasis survey: 48 years after. Scott Am J Trop Med Hyg 1989;41:56–62.
- [9] Halim AB, Garry RF, Dash S. Effect of schistomiasis and hepatitis on liver disease. Am J Trop Med Hyg 1999:915–20.
- [10] Bloch RS, Allaben RD, Walt AJ. Cholecystectomy in patients with cirrhosis. A surgical challenge. Arch Surg 1985;120:669–72.
- [11] Conte D, Barisani D, et al.. Cholelithiasis in cirrhosis: analysis of 500 cases. Gastroenterology 1991;86:1629–32.
- [12] Sebastiani G. Non-invasive assessment of liver fibrosis in chronic liver disease: implementation in clinical practice and decisional algorithms. World J Gastroenterol 2009;15(18):2190–203.
- [13] Kogut K, Aragoni T, Ackerman NB, et al.. Cholecystectomy in patients with mild cirrhosis. A more favorable situation. Arch Surg 1985;120:1310–1.
- [14] Carswell KA, Sagias FG, Murgatroyd B, Rela M, Heaton N, Patel AG. Laparoscopic versus open left lateral segmentectomy. BMC Surg 2009;9:14.
- [15] Yardel MA, Tsuge H, Mimura J, et al.. Laparoscopic cholecystectomy in cirrhotic patients: expanding indications. Surg Lparosc Endosc 1993;3:180–3.
- [16] Kokkalera U, Ghellai A, Vandermeer TJ. Laparoscopic hepatic caudate lobectomy. J Laparaendosc Adv Surg Tech A 2007;17:36–8.
- [17] Gugenheim J, Casaccia Jr M, Mazza D, et al. Laparascopic cholecystectomy in cirrhotic patients. HPB Surg 1991;10:79–82.
- [18] Daniak CN, Pereetz D, Fine JM, Wang Y, Meinke AK, Hale WB. Factors associated with time to laparoscopic cholecystectomy for acute cholecystitis. World J Gastroenterol 2008;14(7):1084–90.

- [19] Zhang K, Zhang SG, Jiang Y, Gao PF, Xie HY, Xie ZH. Laparoscopic hepatic left lateral lobectomy combined with fiber choledochoscopic exploration of the common bile duct and traditional open operation. World J Gastroenterol 2008;14(7):1133–6.
- [20] Gui M, Shi Y, Idris M, et al.. Reactivity of Schistosoma japonicum and S. mansoni in indirect haemagglutinin (HIA) with sera of patients homologous and heterologous schistosomiasis. Ann Trop Med Parasitol 1991;85:599–604.
- [21] Knodell RG, Ishak KG, Black W, et al.. Formulation and application of a numerical scoring system for assessing histological activity in symptomatic chronic active hepatitis. Hepatology 1981;1:431–5.
- [22] Doubois F, Icard P, Bertholet G. Coelioscopic cholecystectomy. Ann Surg 1990;211:60–2.
- [23] Huskisson EC. Measurement of pain. Lancet 1974:1127-31.
- [24] Sorrell MF, Belongia EA, Costa J, Gareen IF, Grem JL, Inadomi JM, Kern ER, McHugh JA, Peterson GM, Rein MF, Strader DB, Trotter HT. National Institute of Health Consensus Development Conference Statement: management of hepatitis B. Ann Intern Med 2009;150:104–10.
- [25] Lai CL, Ratziu V, Yeun MF, Poynard T. Viral hepatitis B. Lancet. 2003;362:2089–94.
- [26] Lin E, Gonzalez R, Venkatesh KR, Mattar SG, Bowers SP, Fugate KM, Heffron TG, Smith CD. Can current technology be integrated to facilitate laparoscopic living donor hepatectomy? Surg Endosc 2003;17:750–3.
- [27] Robles R, Abellan B, Marin C, Fernandez JA, Ramirez P, Morales D, Ramirez M, Sanchez F, Parilla P. Laparoscopic resection of colid liver tumors. Presentation of our experience. Cir Esp 2005;78:238–45.
- [28] Geiger TM, Tebb ZD, Sato E, Miedema BW, Awad ZT. Laparoscopic resection of colon cancer and synchronous liver metastasis. J Laparoendosc Adv Surg Tech A 2006;16:51–3.
- [29] Pardo F, Rotellar F, Valenti V, Pastor C, Poveda I, Marti-Cruchaga P, Zozaya G. Hepatic and pancreatic laparoscopic surgery. An Sist Sanit Navar 2005;28(3):51–9.
- [30] Olonval P, Navez B, Cambier E, et al.. Is laparoscopic cholecystectomy effective and reliable in acute cholecystitis? Results of a postoperative study of 221 pathologically documented cases. Ann Chir 1997;51:689–96.
- [31] Schwartz SI. Biliary tract surgery: a critical combination. Surgery 1981;90:577–83.
- [32] Aranha GV, Sntag SJ, Greenlee HB. Cholecystectomy in cirrhotic patients: a formidable operation. Am J Surg 1982;143:55–60.
- [33] D' Albuquerque LA, de Miranda MP, Genzini T. Laparoscopic cholecystectomy in cirrhotic patients. Surg Laparosc Endosc 1995;47:272–6.
- [34] Cherqui D, Laurent A, Tayar C, Chang S, Van Nhieu JT, Loriau J, Karoui M, Duvoux C, Dhumeaux D, Fagniez PL. Laparoscopic liver resection for peripheral hepatocellular carcinoma in patients with chronic liver disease. Ann Surg 2006;243:499–506.

- [35] Lacy AM, Balaguer C, Andrade E, et al.. Laparoscopic cholecystectomy in cirrhotic patients. Indication or contraindication? Surg Endosc 1995;9:407–8.
- [36] Hilal MA, Harb A, Zeidan B, Steadman B, Primrose JN, Pearce NW. Hepatic splenosis mimicking HCC in a patient with hepatitis C liver cirrhosis and mildly raised alpha feto protein; the important role of explorative laparoscopy. World J Surg Oncol 2009;7:1.
- [37] Marino M, Garouti G, et al.. Laparascopic cholecystectomy contra indication or privileged indication? Surg Laparosc Endosc Percutan Tech 2000;10(6):360–3.
- [38] Yardel MA, Koksoy C, Aras N, et al.. A laparoscopic versus open cholecystectomy in cirrhotic patients: a prospective study. Surg Laparosc Endosc 1997;7:483–6.
- [39] Saeki H, Korenga D, Yamaga H, Marawati K, Orita H, Itasaks H, et al.. A comparison of open and laparoscopic cholecystectomy for patients with cirrhosis. Surg Today 1997;27:411–3.
- [40] Mamada Y, Yoshida H, Taniai N, Mizuguchi Y, Kakinuma D, Ishikawa Y, Yokomuro S, Arima Y, Akimaru K, Tajiri T. The usefulness of laparoscopic hepatectomy. J Nippon Med Sch 2007;74:158–62.
- [41] Gebhard F, Pfetsch H, et al.. Is interleukin-6 an early marker of injury severity following major trauma in humans? Arch Surg 2000;135:292–5.
- [42] Biffi WL, Moore EE, et al.. Interleukin-6 in the injured patient. Marker of injury or mediator of inflammatory? Ann Surg 1990;224:647–64.
- [43] Feldmann G, Nischalke HD, Nattermann J, Banas B, Berg T, Teschendorf C, Schmiegel W, Dührsen U, Halangk J, Iwan A, Sauerbruch T, Caselmann WH, Spengler U. Induction of interleukin-6 Hepatitis C virus core protein in hepatitis C-associated mixed cryoglobulinemia and B-cell non-Hodgkin's lymphoma. Clin Cancer Res 2006;1(15):12.
- [44] Schafer M, Krahenhuni L, Farhadi J, et al.. Cholelithiasis laparoscopy or laparotomy? Surg Laparos Endosc 1998;55:110–5.
- [45] Luk JM, Tung PH, Wong KF, Chan KL, Law S, Wong J. Laparoscopic surgery induced interleukin-6 in serum and gut mucosa: implications of peritoneum integrity and gas factors. Surg Endosc 2009;23:370–6.
- [46] Poggio JL, Rowland CM, Gores GJ, et al.. A comparison of open and laparoscopic cholecystectomy in cirrhotic patients. Surgery 2001;127(4):405–11.
- [47] Angrisani, Corcione F, Vencenti R. Gallstone in cirrhotic revisited by a laparoscopic view. J Laparos Endosc Ads Surg Tech 1997;7:213–20.
- [48] Sleeman D, Namias N, Levi D, et al.. Laparoscopic cholecystectomy in cirrhotic patients. J Am Collsing 1998;187(4):400–3.
- [49] Mansour A, Shayani V, Pickleman J. Abdominal operations in patients with cirrhosis still a major surgical challenge. Surgery 1997;122:730–6.
- [50] Barks En, New man L, Luas S. Reduction of HIV transmission during laparoscopic procedure. Surg Laparosc Endosc 1993;3:2–5.