

## CASE REPORT

# Uncommon Pathogen *Bacillus Cereus* Causing Subdural Empyema in a Child

Prastiya Indra Gunawan<sup>1\*</sup>, Leny Kartina<sup>1</sup>, Dwiyantri Puspitasari<sup>1</sup>, Erny Erny<sup>2</sup>

### OPEN ACCESS

Citation: Prastiya Indra Gunawan, Leny Kartina, Dwiyantri Puspitasari, Erny Erny. Uncommon Pathogen *Bacillus Cereus* Causing Subdural Empyema in a Child. *Ethiopian J Health Sci*. 2017;28(1):97. doi:<http://dx.doi.org/10.4314/ejhs.v28i1.12>

2

Received: July 21, 2017

Accepted: July 24, 2017

Published: January 1, 2018

Copyright: © 2018 Prastiya I.G., et al.

This is an open access article distributed under the terms of the [Creative Commons Attribution License](#), which permits unrestricted use, distribution, and reproduction in any medium, provided the original author and source are credited.

Funding: Nil

**Competing Interests:** The authors declare that this manuscript was approved by all authors in its form and that no competing interest exists.

### Affiliation and Correspondence:

<sup>1</sup>Department of Child Health, Airlangga University College of Medicine, Dr Soetomo Hospital, Surabaya, Indonesia

<sup>2</sup>Department of Child Health, Wijaya Kusuma College of Medicine, Surabaya, Indonesia

\*Email: [prastiya\\_ig@yahoo.co.id](mailto:prastiya_ig@yahoo.co.id)

### ABSTRACT

**BACKGROUND:** Subdural empyema (SDE) in children is a severe intracranial infection. Many pathogens can cause SDE.

**CASE DETAILS:** In this article we present a 15-month old Indonesian boy diagnosed as SDE based on the clinical symptoms and neuroimaging. A complete blood count showed white blood cell count of  $13.800/mm^3$  and the CRP level was 8.3 mg/L. Craniotomy following burr hole drainage procedure was performed to decrease intracranial pressure. The liquor culture indicated *Bacillus cereus*. A meropenem injection and metronidazole infusion were administered appropriately with antibiotic sensitivity for several weeks. Immediate initiation of appropriate antibiotic therapy related to an accelerated surgical drainage can improve the outcome.

**CONCLUSION:** The combination of medication and surgery treatment for *Bacillus cereus* in SDE resulted in a good response, leaving neurological sequelae.

**KEYWORDS:** Subdural empyema, children, *bacillus cereus*

### INTRODUCTION

Subdural empyema (SDE) is a collection of purulent material between the dura mater and the arachnoid mater that usually occurs secondary to middle ear infection, meningitis, brain surgery, paranasal sinusitis, head trauma, or via hematogenous spread. The classic clinical syndrome is an acute febrile illness punctuated by rapid progressive neurological alterations and sometimes leads to coma with fatal outcome (1). Subdural empyema is a severe intracranial infection accounting for 15% to 25% of pyogenic suppurations and causing a mortality rate of approximately 15% to 40%. However, early detection, prompt removal of the site of infection, subdural pus drainage, and appropriate systemic antibiotic treatment may improve morbidity and mortality rate (1). Many pathogens can cause SDE, depending on the age of the patient and the route of the infection (1,2).

*Bacillus cereus* is a ubiquitous, spore-forming, motile, facultatively anaerobic, gram positive microorganism in which the spores are relatively resistant to extreme environmental conditions such as heating, freezing, drying and radiation (2). The usual form

of the disease in the natural host is mild and self-limited. However, in the immunocompromised host, it can cause severe infection including bacteremia, pneumonia, endocarditis, meningitis, brain abscesses and gas gangrene (2). Here, we report uncommon pathogen *Bacillus cereus* that caused subdural empyema in a child.

### CASE REPORT

A 15-month old, previously healthy Indonesian boy with body weight 9.4 kg, experienced prolonged high-grade fever, projectile vomiting, generalized tonic seizure and reduction in consciousness. The patient had a history of several hospitalizations due to recurrent pneumonia, acute diarrhea with dehydration, hyperpyrexia, seizures, and unconsciousness. A 2 kg weight loss had been noted over the last two months of fever period. The bodyweight percentile decreased from 40th percentile to 5th percentile. The body length was in the 74th percentile. He could sit with assistance. The development of milestone was delayed. There was no history of hydrocephalus, neonatal infection or intrauterine infection. He was lethargic, with GCS 12, equally dilated pupils and slight left hemiparesis with an increase in physiological reflexes and spasticity. A complete blood count showed a white blood cell count of  $13.800/\text{mm}^3$  and a platelet count of  $503.000/\text{mm}^3$ ; the CRP level was 8.3 mg/L. A head MRI with contrast showed bilateral subdural empyema in the frontotemporoparietooccipital region, slight parenchymal hemorrhage, communicating hydrocephalus and meningoencephalitis (Figure 1). Intravenous ceftriaxone was regulated based on an empirical treatment of SDE. A craniotomy was performed following a burr hole drainage procedure to decrease the intracranial pressure. Liquor analysis demonstrated a purulent liquid, and the gram-positive microbe *Bacillus cereus* was identified from the culture. The histology of the empyema's wall supported a process of suppurative inflammation. A retroviral screening test was not performed. A decision to change the antibiotic was considered since ceftriaxone is known to be resistant to *Bacillus cereus*. Meropenem injection and metronidazole infusion

were then administered according to the sensitivity of bacteria. The antibiotics were given for 42 consecutive days.



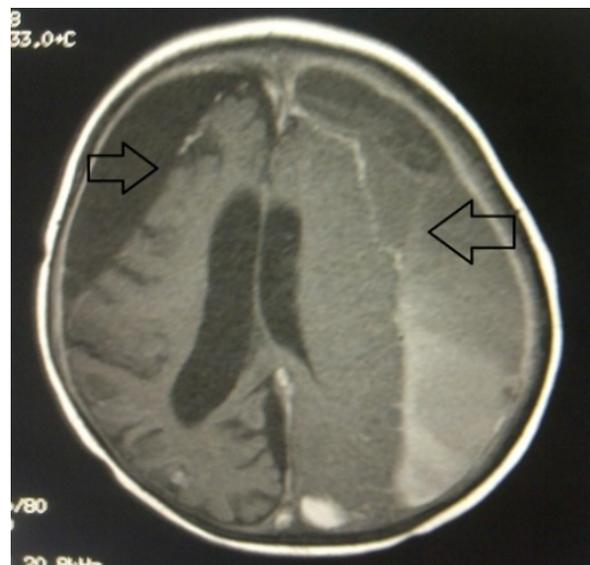

**Figure 1:** Head MRI with contrast showing bilateral subdural empyema in the frontotemporoparietooccipital region (arrows), slight parenchymal hemorrhage, communicating hydrocephalus and meningoencephalitis

An evaluation using head CT scan was performed after six weeks of treatment. This showed the left subdural hygroma frontotemporoparietal region, communicating hydrocephalus and left temporoparietal defect (Figure 2). Lumbar puncture revealed clear fluid, average cell count, glucose level of 43 g/L, protein level of 21 g/L with no microbes in gram staining. The patient was discharged, leaving spasticity in the extremities. The patient was then scheduled in a rehabilitation program.



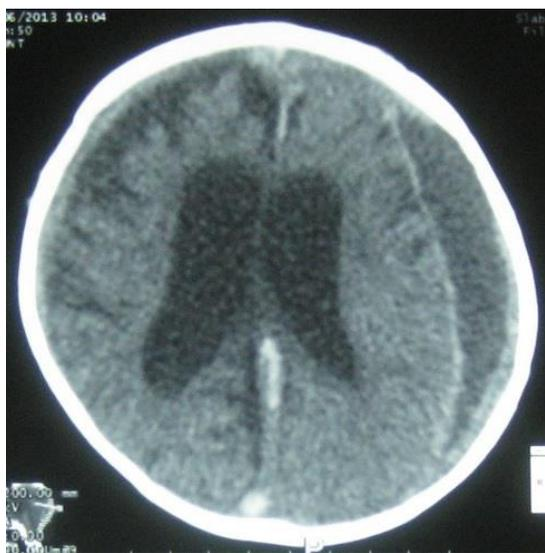

**Figure 2:** Head CT Scan after treatm

## DISCUSSION

Common causative organisms in intracranial SDE are anaerobes such as *streptococci*, *staphylococci*, *Haemophilus influenza*, *Streptococcus pneumonia*, and other gram-negative bacilli (1). *Bacillus cereus* has emerged as one of the new aerobic or facultative anaerobic gram-positive pathogens; it has spore-forming rods, is ubiquitous in the environment and may be part of the normal flora, particularly in patients with prolonged hospitalization (2,3). The presence of *B. cereus* in CSF must be evaluated regarding whether it is a contaminant or pathogenic microbe. The isolation of *B. cereus* in the CSF culture from an immunocompromised patient should not be viewed routinely as a contaminant but as a potential pathogen (2,3). Predisposing risk factors for opportunistic *B. cereus* infections include an altered host barrier defense, thereby permitting *B. cereus* an unconventional route of entry such as via traumatic and surgical wounds, intravenous drug use, burns, hemodialysis and indwelling catheters (3). Other factors include impaired neutrophil killing secondary to meningitis, paranasal sinusitis, middle ear infection, trauma, brain surgery, or via hematogenous spread (2,3). Our patient was suspected of being in an immunocompromised condition based on the

clinical setting of recurrent infection, antibiotic therapy, and weight loss, although specific markers were not clearly identified. A history of indwelling catheters possibly played an important role in the development of *B. cereus* infections. The clinical manifestation supported the possibility of intracranial infection.

Ceftriaxone injection as empirical treatment was changed to meropenem injection and metronidazole infusion after neurosurgical drainage. *Bacillus cereus* isolates were susceptible to cefepime, carbapenems, aminoglycosides and vancomycin. Meropenem is part of the carbapenems group, which is highly resistant to degradation by the  $\beta$ -lactamases that have been reported among *B. cereus* strains (3,4). Metronidazole was also given in subdural empyema as this can reduce the mortality rate of intracranial suppuration from 42% to 9.7% (1,3). Intravenous antibiotics can be administered for three to six weeks on either an inpatient or outpatient basis. The duration of antibiotic treatment differs between practices. For instance, one method proposes a minimum of two weeks using the intravenous route, followed by six weeks of oral therapy (3).

A burr hole surgical procedure was performed in the operating room. A craniotomy procedure was then conducted, given the amount of pus production following burr hole surgery (5). In some situations, burr holes are recommended over craniotomies, for instance, in patients with para falcine empyemas or sepsis. Other indications for the use of burr holes include emergency conditions and those in which the patient is considered to be frail. The disadvantages of a burr hole are that the technique is not optimal for multi-loculated subdural fluid collections, and that it may lead to secondary injury of the cortex, thereby possibly exacerbating infections.

This condition is rare; only 11 reports of brain abscess and one report of *B. cereus* meningitis in children have previously been made. This infection has the potential to cause brain empyema in immunocompromised patients (4). The immediate initiation of antibiotic therapy related to an accelerated surgical drainage can improve the outcome of these patients. On

follow-up, spasticity remained a problem following intracranial infection. Physical therapy was instituted to preserve muscles strength from the beginning.

In conclusion, SDE can be life-threatening if not managed properly. *Bacillus cereus* is a rare pathogenic bacteria as the cause of SDE. In this case, combined management using surgical procedures and antibiotics resulted in a good response, leaving neurological sequelae.

#### ACKNOWLEDGEMENT

The authors would thank to Pherenice Charisti for helping managing the case.

#### REFERENCES

1. Hendaus MA. Subdural empyema in children. *Glob J Health Sci* 2013;5:54-59.
2. Kotiranta A, Lounatmaa K, Haapasalo M. Epidemiology and pathogenesis of *Bacillus cereus* infections. *Microbes and infection* 2000; 2:189-198.
3. Jenson HB, Levy SR, Duncan C, McIntosh S. Treatment of multiple brain abscesses caused by *Bacillus cereus*. *Pediatr Infect Dis J* 1989;8:795-798.
4. Barrie D, Wilson JA, Hoffman PN, Kramer JM. *Bacillus cereus* meningitis in two neurosurgical patients: an investigation into the source of the organism. *J Infect* 1992;25:291-297.
5. Gunawan PI, Suryaningtyas W. Giant subdural empyema following ventriculo-peritoneal shunt in a child. *Pan Afr Med J* 2017;26:120.