Review article

Immune-pathophysiology and -therapy of childhood purpura

Safinaz A Elhabashy

Professor of Pediatrics, Ain Shams University, Cairo

Childhood purpura - Overview

Purpura (from the Latin, purpura, meaning "purple") is the appearance of red or purple discolorations on the skin that do not blanch on applying pressure. They are caused by bleeding underneath the skin. Purpura measure 0.3-1cm, while petechiae measure less than 3mm and ecchymoses greater than 1cm¹. The integrity of the vascular system depends on three interacting elements: platelets, plasma coagulation factors and blood vessels. All three elements are required for proper hemostasis, but the pattern of bleeding depends to some extent on the specific defect. In general, platelet disorders manifest petechiae, mucosal bleeding (wet purpura) or, rarely, central nervous system bleeding; coagulation disorders present as ecchymoses or hemarthrosis; and vasculitic disorders present with palpable purpura². Purpura may be secondary to thrombocytopenia, platelet dysfunction, coagulation factor deficiency or vascular defect as shown in table 1.

A thorough history (Table 2) and a careful physical examination (Table 3) are critical first steps in the evaluation of children with purpura³. When the history and physical examination suggest the presence of a bleeding disorder, laboratory screening studies may include a complete blood count, peripheral blood smear, prothrombin time (PT) and activated partial thromboplastin time (aPTT). With few exceptions, these studies should identify most hemostatic defects (Figure 1)⁴.

Pathogenesis	Etiology
I-Platelet disorders	
a) Immune destruction	
-Primary (idiopathic)	
-Secondary	Drugs (penicillin, valproic acid, quinidine, sulfonamides, cimetidine and heparin.)
	Infections (immunodeficiency virus, cytomegalovirus and herpesvirus) Connective tissue diseases (systemic lupus erythematosus)
	Post-transfusion
	Neonatal allo- and iso-immunization
	Hemolytic-uremic syndrome
b) Non immune destruction	Thrombotic thrombocytopenic purpura
	Disseminated intravascular coagulopathy.
c) Decreased platelet production	
-Congenital syndromes	Thrombocytopenia absent radii (TAR) syndrome
e engennen synen ennes	Fanconi anemia
	Wiskott-Aldrich syndrome
	Congenital amegakaryocytic thrombocytopenia
-Acquired causes	Drugs (alkylating agents, antimetabolites, anticonvulsants, chlorothiazide
nequirea causes	diuretics and estrogens)
	Infections (TORCH, septicemia)
	Malignancies (leukemia, histiocytosis, neuroblastoma,)
	Others (storage diseases, osteopetrosis,)
d) Sequestration of platelets.	Splenomegaly
	Giant hemangioma
e)Platelet dysfunction	Č
-Congenital etiologies.	Glanzmann's thrombasthenia
	Bernard-Soulier disease
	Storage pool disease
-Acquired causes	Drugs
*	Uremia

II- Vascular factors	
a) Congenital causes	Hereditary hemorrhagic telangiectasia
	Ehlers-Danlos syndrome
b) Acquired causes	Henoch-Schönlein purpura,
(vasculogenic purpura):	Drugs (atropine and chloral hydrate)
	Infections (measles, scarlet fever, typhoid, meningococcemia, rickettsial
	diseases)
	Mechanical (violent coughing, vomiting, child abuse) Psychogenic
	conditions.
III- Coagulation factor deficiencies	
a) Hereditary	
b) Acquired	Disseminated intravascular coagulopathy,
	Circulating anticoagulants,
	Liver disease,
	Vitamin K deficiency, uremia.

 $(Leung and Chan, 2001)^3$.

Historical data	Possible etiology	
Age of Onset		
Birth	Intrauterine infection, maternal idiopathic thrombocytopenic purpura, maternal systemic lupus erythematosus, maternal medication, TAR syndrome, congenital amegakaryocytic thrombocytopenia	
to 4 years Idiopathic thrombocytopenic purpura		
4 to 7 years	Henoch-Schönlein purpura	
Onset/chronicity		
Acute onset	Idiopathic thrombocytopenic purpura, Henoch-Schönlein purpura, medication, mechanical cause	
Long duration	Abnormality of platelets, coagulopathy	
Pattern of bleeding		
Mucosal bleeding	Thrombocytopenia, von Willebrand's disease	
Intramuscular and intra-articular bleeding	Hemophilia	
Associated symptoms		
Abdominal pain, blood in stools, joint pain	Henoch-Schönlein purpura	
Lethargy, fever, bone pain	Leukemia	
Intermittent fever, musculoskeletal symptoms	Systemic lupus erythematosus	
Lethargy, polyuria, polydipsia, failure to thrive	Uremia	
Purpura, but otherwise healthy	Idiopathic thrombocytopenic purpura	
Drug use		
Alkylating agents	Thrombocytopenia	
Antimetabolites	Thrombocytopenia	
Past health		
Antecedent viral infection, especially an upper respiratory tract infection	Idiopathic thrombocytopenic purpura, Henoch-Schönlein purpura	
Systemic lupus erythematosus	Systemic lupus erythematosus	
Liver disease	Cirrhosis or chronic hepatitis	
Renal disease	Chronic renal failure	
Family history		
von Willebrand's disease	von Willebrand's disease	
TAR syndrome	TAR syndrome	
Wiskott-Aldrich syndrome	Wiskott-Aldrich syndrome	
Maternal history		
Maternal idiopathic thrombocytopenic purpura	Immune thrombocytopenia	
Maternal systemic lupus erythematosus	Immune thrombocytopenia	

Table 2: Findings of the history and possible etiologies of purpura.

(Leung and Chan, 2001)³.

Physical findings	Possible etiology	
General findings		
Poor growth	Chronis disorder	
Fever	Infection	
hypertension	Chronic renal failure, renal vasculitis	
Characteristics of purpura		
Location on lower extremities	Henoch-Schönlein purpura	
Location on palms and soles	Rickettsial infection	
Palpable purpura	Vasculitis	
Associated signs		
Arthritis, abdominal tenderness, subcutaneous edema, scrotal swelling	Henoch-Schönlein purpura	
Hemarthrosis	Hemophilia	
Butterfly rash, pallor, arthritis, lymphadenopathy	Systemic lupus erythematosus	
Lymphadenopathy	Infection, drugs, malignancy	
Jaundice, spider angioma, palmar erythema, hepatosplenomegaly	Liver disease	
Pallor, lethargy, generalized bone tenderness, hepatosplenomegaly,	Leukemia	
lymphadenopathy		
Skeletal anomalies	TAR syndrome, Fanconi's syndrome	
Pallor, café au lait spots, short stature	Fanconi's syndrome	
Telangiectasia	Hereditary hemorrhagic telangiectasia	
Hyperelasticity of skin, hypermobility of joints	Ehlers-Danlos syndrome	

Table 3: Physical findings and possible etiologies of purpura.

 $(Leung and Chan, 2001)^3$.

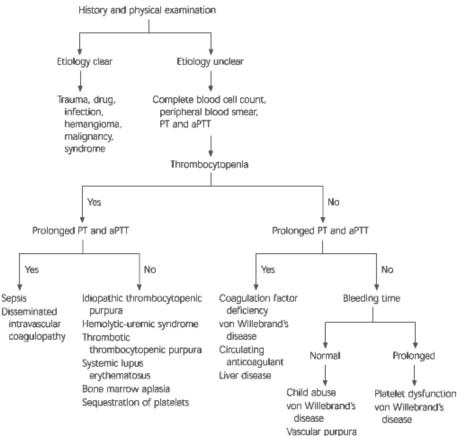

(PT = prothrombin time; aPTT = activated partial thromboplastin time)

Figure 1. Algorithm for the diagnosis of purpura in children. $(From \ Cohen, 1993)^4$.

Patho-physiology of immune purpura Immune thrombocytopenic purpura (ITP):

The appearance of antibodies against blood cells, including platelets, is often associated with viral infections. Viral disease may change the complex immune response of the host at different levels. Antigen-presenting cells may be disturbed; T cells may be influenced by altered cytokine production and release, thus disturbing further activation of the network of the immune system; B cells may produce increased amounts of antibodies and, as one of the consequences, the feedback mechanism of the immune system may be dysregulated⁵.

For example, Epstein-Barr viruses (EBV) stimulate B lymphocytes to enhanced production of antibodies which cross-react with normal tissue proteins exhibiting configurations similar to those of the infectious agent⁶. This corresponds to molecular mimicry. Agranulocytosis due to EBV infection has been observed also in conjunction with bone marrow hypoplasia⁷. Cytomegalovirus (CMV) protein is similar to the human leucocyte antigen (HLA)-DR β -chain protein, and shares a common epitope with it⁸. Thrombocytopenia has been observed in both congenital and acquired CMV infection. CMV infection is known to induce multiple autoantibodies⁹, and human CMV can suppress haematopoiesis¹⁰. Human parvovirus (B19) inhibits hematopoietic colony formation in Thrombocytopenia, neutropenia vitro. and erythrocytopenia, as well as pancytopenia due to parvovirus infection, have been reported¹¹.

Evidence for platelet destruction in ITP includes the following: (1) infusion of ITP blood or plasma into normal recipients may result in there is thrombocytopenia; (2) decreased intravascular survival of radiolabeled platelets in most ITP patients; (3) morphologic and in vitro evidence of platelet phagocytosis can be demonstrated; and (4) cytotoxic T cells can induce lysis of autologous platelets. Evidence for suppressed platelet production in ITP includes the following: (1)morphologic studies show megakaryocyte damage in most ITP patients; (2) there is normal or decreased platelet turnover in the majority of patients; (3) in vitro studies show antibody-induced inhibition of megakaryocyte production and maturation; and (4) an increase in the platelet count occurs in many ITP patients receiving treatment with thrombopoietin mimetics¹²

There is laboratory evidence that platelet alloantibodies decrease platelet reactivity to selected agonists. Deficient platelet function underlying immune thrombocytopenia may contribute to bleeding tendency seen at similar platelet levels¹³. The principle of downregulation of platelet function by antibodies has been used in producing monoclonal antibodies for clinical use¹⁴. ITP can be classified as primary (known also as idiopathic thrombocytopenic purpura) or as secondary to an underlying condition such as a malignant or nonmalignant disorder.

Primary ITP is caused by an inappropriate response of the immune system usually following a viral infection or immunization. Although ITP is primarily mediated by IgG autoantibodies, the production of these autoantibodies is regulated by the influence of T lymphocytes and antigenpresenting cells (APC). There is evidence that enhanced T-helper cell/APC interactions in patients with ITP may play an integral role in IgG antiplatelet autoantibody production¹⁵. Some patients have evidence of oligoclonality whereas others have polyclonal autoantibodies¹⁶.

ITP patients develop autoantibodies that bind to platelet antigens (such a glycoprotein IIb/IIIa (GPIIb/IIa) or GPIb/IX)¹⁷. Many patients produce multiple antibodies; this has been attributed to the phenomenon of epitope spreading (figure 2). Once produced, autoantibody may either bind to platelets, causing their destruction by either phagocytosis or possibly complement activation and lysis, or bind to megakaryocytes, resulting in decreased thrombopoiesis¹². Immune-mediated clearance of particles via the reticuloendothelial system (RES) is a function of immunoglobulin class, complement activation, and specific effector cells within the RES^{18,19}

Three discrete pathways may result in the destruction of antibody-coated platelets. In one path-way, the direct activation of the complement cascade results in the formation of a membrane attack complex that produces pores in the platelet membrane and subsequent platelet lysis. Platelet destruction may also occur via engagement of complement receptors (CR1), Fcy receptors (FcyR), or both²⁰⁻²¹. Fc γ chain deficient mice cannot develop ITP²², and ITP is palliated by therapy with anti-FcyR antibodies²³ and Fcy fragments of intravenous immunoglobulin²⁴. Several studies have shown that ITP patients demonstrate elevated levels of platelet-associated C3, C4, and C9, suggesting in vivo complement activation²⁵, and some of the effects of IVIG may occur by reducing C3 and C4 deposition on platelets²⁶. Additionally, it has been suggested that FcyR-mediated platelet elimination most likely occurs in the spleen and that complement-mediated platelet elimination most likely occurs in the liver; as such, complementmediated platelet elimination may be of particular importance in splenectomized ITP patients. The competitive blockade of Fc γ R reduces Fc γ Rmediated elimination of platelets, thereby increasing platelet counts in ITP²⁷. This is the basis of present anti-D and possible future treatments like antibody-coated liposomes²⁸.

Secondary ITP: Commonly occurring conditions associated with secondary include ITP lymphoproliferative disorders (Hodgkin's disease and non-Hodgkin's lymphomas), autoimmune collagen vascular diseases (systemic lupus erythematosus [SLE], thyroid disease, antiphospholipid syndrome [APS]), and chronic infections (human immunodeficiency virus [HIV], helicobacter pylori and hepatitis C virus [HCV])⁵.

The mechanism of platelet destruction in thrombocytopenias associated with lymphoproliferative disorders and collagen vascular diseases is identical to the autoimmune mechanism seen in primary ITP. Platelet destruction in infection-associated ITP occurs via various mechanisms including accelerated platelet clearance due to immune complex disease as seen in HIV or cross-reactivity of anti-platelet infection glycoprotein antibodies and viral antigens in HIV, HCV, and H pylori infections (antigenic mimicry). In patients with HCV-related cirrhotic liver disease, splenic sequestration secondary to portal hypertension and decreased production of thrombopoietin further may contribute to development of thrombocytopenia²⁹

Neonatal allo immune thrombocytopenia (NAT) is a life-threatening bleeding disorder caused by maternal platelet antibodies produced in response to fetal platelet antigens (platelet-specific alloantigens) inherited from the father³⁰. Antiplatelet antibodies cross the placenta and cause destruction of fetal platelets, leading to severe thrombocytopenia, and potentially bleeding, including fatal intracerebral hemorrhage. Among platelet-specific alloantigens, Human Platelet Antigen (HPA) 1a is by far the most commonly involved in NAT in Caucasians³¹ followed, at a much lower frequency, by HPA $5b^{32}$. In Asians, NAT is essentially linked with HPA-4 system. Other cases have been reported due to rare or private alloantigens³³⁻³⁶. Diagnostic testing for NAT involves genotyping of maternal, paternal, and sometimes fetal DNA; platelet antigen phenotyping; and maternal platelet antibody specialized investigations using platelet glycoprotein specific assays³⁷

Meningococcal sepsis in children develops when the initial host response to the infection becomes inappropriately amplified and dysregulated. After the development of the first petechiae, the patient rapidly deteriorates and may subsequently develop shock, disseminated intravascular coagulation (DIC), and ultimately organ failure^{38,39}. Interferonalpha (INF- α) levels are raised in all patients with meningococcal disease and there is a positive correlation between their levels and severity scores, coagulopathies (including DIC), and outcome⁴⁰.

Drug-induced thrombocytopenia; Many drugs are antibody-mediated capable of causing thrombocytopenia. Some drugs become bound covalently to platelet membrane glycoproteins in vivo and stimulate the production of haptendependent antibodies that recognize drugmembrane protein targets. Others, such as quinidine, quinine, and sulfonamide antibiotics, induce the formation of an unusual class of antibodies that bind to membrane glycoproteins only when the drug (or one of its metabolites) is present in solution. Certain drugs trigger the production of true autoantibodies capable of binding to cell membrane glycoproteins in the absence of drug⁴¹. Heparin-induced immune thrombocytopenia (HIT) is associated with antibodies specific for complexes formed between heparin and platelet factor 4 (PF4), a basic protein of the chemokine family found normally in platelet alpha granules. Immune complexes consisting of heparin, PF4, and antibodies are important in the pathogenesis of HIT⁴². For many drug-induced thrombocytopenias, the targeted membrane glycoproteins are readily accessible for laboratory investigation and methods for detecting the responsible antibodies are well developed. Studies of drug-induced ITP may provide clues to the general mechanisms whereby drugs and other xenobiotics induce immune diseases. Clinicians should consider the possibility of an exogenous trigger in patients who present with apparent autoimmune thrombocytopenia⁴³.

Vascular purpura

Multiple mechanisms contribute to the pathogenesis of systemic vasculitides: 1. vasculitides resulting from the deposition of circulating immune complexes, comprising polyarteritis nodosa associated with hepatitis B virus infection, cryoglobulinemia associated systemic vasculitides, mainly the consequence of hepatitis C virus infection, and Schonlein Henoch purpura, which results from the deposition in the mesangium and vessels of IgA forming complexes; 2. vasculitides associated with anti-neutrophil cytoplasm

antibodies (ANCA), comprising Wegener's granulomatosis associated with anti-proteinase 3 ANCA, and microscopic polyangiitis and Churgsyndrome, associated with Strauss antimyeloperoxidase ANCA. The pathogenic role of ANCA has been demonstrated in vitro and in vivo in the case of anti-myeloperoxidase antibodies, whereas it has only been demonstrated in vitro in the case of anti-proteinase 3 antibodies; 3. polyarteritis nodosa unrelated to viral infection results from rheologic phenomenon that explains the localisation of vasculitis lesions at the bifurcation of arteries and the presence of microaneurysm⁴⁴.

Schönlein-Henoch purpura (HSP) is a common vasculitis in children, characterized by the presence of immunoglobulin A (IgA) dominant immune deposits in the small vessels in skin, the gastrointestinal (GI) tract, the joints and sometimes the kidney⁴⁵. Serum eosinophil cationic protein (ECP) levels have been shown to be significantly higher in children with HSP than those with IgA nephropathy or healthy controls. Serum levels of ECP were found to be even higher in HSP patients with nephritis compared to those without nephritis. Another recent study from Japan also found higher serum concentrations of ECP and interleukin (IL)-5 in patients with HSP nephritis⁴⁶. Another possible player are the IgA anti-neutrophilic cytoplasmic antibodies (ANCA), which have been detected in anywhere from 10% to 82% of patients with HSP^{47,48}. Whether they have a role in the pathogenesis in HSP and HSP nephritis needs further investigation. Lastly, complement C4B deficiency has also been reported to be associated with severe HSP nephritis and could possibly have a pathogenic role⁴⁹.

Immune therapy of purpura

Immune thrombocytopenic purpura: Acute and chronic ITP are benign conditions with a high probability of spontaneous recovery with or without therapy. Rates of 80-90% complete remission can be achieved irrespective of the treatment given. In only 10-20% of children, thrombocytopenia persists for more than six months, showing a chronic course, which also has a high probability of remitting over time (up to 80% or more). The variability of the clinical course, and the lack of consistent clinical features, make the decision on whether and how to treat difficult. Most physicians are driven to treat all children with symptoms by concern over life-threatening hemorrhage, although the risk of intracranial hemorrhage (ICH) is only

 $0.1-0.9\%^{50}$. It has been generally agreed that bleeding - not platelet count - should be the rationale for treatment. Despite the absence of prospective, controlled studies, there is consensus that bleeding risks are significantly greater in patients with platelet counts $<20 \times 10^9$ - 30×10^9 /L, and therefore treatment is indicated for these patients. For those with platelet counts that are higher, but still $<50 \times 10^9$ /L, treatment is also indicated if accompanied by substantial mucous membrane bleeding ⁵¹.

Based on understanding antibody production and immune dysregulation (Figure 3) in ITP, the commonly used treatment regimens for acute ITP are corticosteroids, intravenous immunoglobulins (IVIG) (table 4), or intravenous anti-D immunoglobulin (anti-D). So far, there is no evidence that initial therapy can prevent ICH or a chronic course of the disease^{5,50}.

Table 4. Treatment of ITP with IVIG.

Initial treatment

Day 1: 0.8 g IVIG/kg body weight

- Day 3:
- If platelet count is > 30 x 10^9 /1, no further treatment
- If platelet count is < 30 x 10⁹/1, repeat IVIG as on day 1
- If platelet count is < 10 x 10⁹/1, bone marrow analysis for exclusion of production disorders of platelets, leukemia, etc.

Emergency treatment (severe bleeding, presurgery) 1-2 x 1.0 g IVIG/kg body weight until platelet counts are at least > 30×10^{9} /l or there is no more bleeding. Eventually, combination with high-dose methyl prednisolone (8-12 mg/kg body weight, intravenously or orally) and/or with platelet transfusion

Preventive treatment and treatment in chronic ITP (platelet count < $10-30 \times 10^9/1$) 0.4-0.8 g IVIG/kg body weight, once

 $(Imbach \ et \ al., \ 1995)^5$.

The standard initial treatment for ITP is oral corticosteroids to increase platelet counts. Excellent early responses to oral prednisone (4 mg per kilogram per day for four consecutive days) have also been reported in an uncontrolled prospective study⁵². Behavioral changes, weight gain, osteopenia, and glycosuria can occur during even brief courses of high-dose corticosteroids¹⁹. immunoglobulin Intravenous or anti-D immunoglobulin can also increase platelet counts and are particularly useful for stimulating rapid

platelet increases before planned procedures⁵². A single dose of intravenous immune globulin (0.8 g per kilogram) is generally effective⁵³. Adverse reactions are generally transient and related to the rate of infusion; these include headache, fever, nausea, and rarely, aseptic meningitis that may arouse concern about the possibility of intracranial hemorrhage⁵⁴. Renal failure and pulmonary insufficiency may occur, and anaphylaxis may occur in recipients who have a congenital deficiency of IgA¹⁹. A larger dose of anti-D immune globulin (75 µg per kilogram) evokes a response similar to intravenous immune globulin⁵⁵. The average decrease in the hemoglobin level is 1.3 g per deciliter⁵⁶ and intravascular hemolysis is rare⁵⁷ . In presence of neurologic symptoms. internal emergency surgery, immediate bleeding. or intervention is demanded; Methylprednisolone (30 mg per kilogram per day; maximum, 1.0 g per day for two to three days) should be administered intravenously over a period of 20 to 30 minutes^{58,59} together with intravenous immune globulin (1 g per kilogram per day for two to three days) and an infusion of platelets that is two to three times the usual amount infused⁶⁰. In relapse, if Rh-positive, anti-D immune globulin, if clinically effective, is preferred to intravenous immune globulin because of its ease of administration, similar efficacy, and lower cost¹⁹.

In chronic ITP the same drugs are generally used and it seems that pulses with steroids may be just as effective as IVIG. Anti-D may also be considered a reliable and cheap alternative for chronic disease. A major problem in the management of chronic ITP is the question of whether repeated infusions of Ig (IVIG or anti-D) and/or corticosteroids, high-dose dexamethasone, intermittent anti-D immuno-globulin infusions, and rituximab can postpone or ultimately preclude splenectomy, which must be considered only for a small proportion of patients resistant to therapy. In these cases, a laparoscopic approach should be preferred. Children who fail to respond to splenectomy (<20% of cases) warrant second line treatment with an immunosuppressant that inhibits T- and B-cell function and cooperation, including azathioprine, cyclophosphamide, cyclosporine, mycophenolate mofetil, or anti-CD20, and deserve a revisit of diagnosis for exclusion of secondary ITP. Patients may be more responsive to these same modalities after splenectomy $^{50-51}$. Therapy of chronic or refractory ITP with thrombopoietin, antiCD40 ligand antibody, and Helicobacter pylori eradication have been reported⁶¹.

The standard initial treatment for ITP is oral corticosteroids to increase platelet counts. Excellent early responses to oral prednisone (4 mg per kilogram per day for four consecutive days) have also been reported in an uncontrolled prospective study⁵². Behavioral changes, weight gain, osteopenia, and glycosuria can occur during even brief courses of high-dose corticosteroids¹⁹. immunoglobulin anti-D Intravenous or immunoglobulin can also increase platelet counts and are particularly useful for stimulating rapid platelet increases before planned procedures⁵². A single dose of intravenous immune globulin (0.8 g per kilogram) is generally effective⁵³. Adverse reactions are generally transient and related to the rate of infusion; these include headache, fever, nausea, and rarely, aseptic meningitis that may arouse concern about the possibility of intracranial hemorrhage⁵⁴. Renal failure and pulmonary insufficiency may occur, and anaphylaxis may occur in recipients who have a congenital deficiency of IgA¹⁹. A larger dose of anti-D immune globulin (75 µg per kilogram) evokes a response similar to intravenous immune globulin⁵⁵. The average decrease in the hemoglobin level is 1.3 g per deciliter⁵⁶ and intravascular hemolysis is rare⁵⁷. In presence of neurologic symptoms, internal bleeding, or emergency surgery, immediate intervention is demanded; Methylprednisolone (30 mg per kilogram per day; maximum, 1.0 g per day for two to three days) should be administered intravenously over a period of 20 to 30 minutes^{58,59} together with intravenous immune globulin (1 g per kilogram per day for two to three days) and an infusion of platelets that is two to three times the usual amount infused⁶⁰. In relapse, if Rh-positive, anti-D immune globulin, if clinically effective, is preferred to intravenous immune globulin because of its ease of administration, similar efficacy, and lower cost¹⁹.

In chronic ITP the same drugs are generally used and it seems that pulses with steroids may be just as effective as IVIG. Anti-D may also be considered a reliable and cheap alternative for chronic disease. A major problem in the management of chronic ITP is the question of whether repeated infusions of Ig (IVIG or anti-D) and/or corticosteroids, high-dose dexamethasone, intermittent anti-D immunoglobulin infusions, and rituximab can postpone or ultimately preclude splenectomy, which must be considered only for a small proportion of patients resistant to therapy. In these cases, a laparoscopic approach should be preferred. Children who fail to respond to splenectomy (<20% of cases) warrant second line treatment with an immunosuppressant that inhibits T- and B-cell function and cooperation, including azathioprine, cyclophosphamide, cyclosporine, mycophenolate mofetil, or anti-CD20, and deserve a revisit of diagnosis for exclusion of secondary ITP. Patients may be more responsive to these same modalities after splenectomy⁵⁰⁻⁵¹. Therapy of chronic or refractory ITP with thrombopoietin, antiCD40 ligand antibody, and Helicobacter pylori eradication have been reported⁶¹.

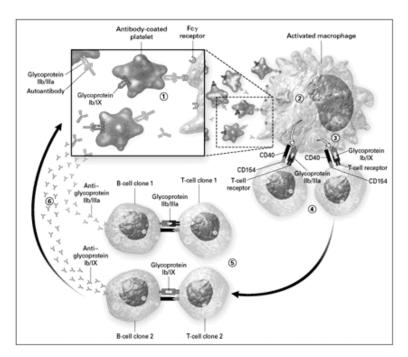

Figure 2. Pathogenesis of epitope spread in immune thrombocytopenic purpura *(From Cines and Blanchette, 2002)*¹⁹.

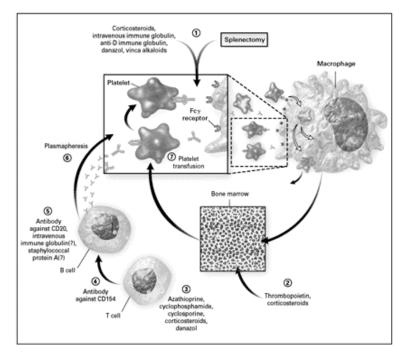

Figure 3. Mechanisms of action of therapies for immune thrombocytopenic purpura (From Cines and Blanchette, 2002)19.

REFERENCES

- KUMAR V, ABBAS AK. Purpura. In: Fausto N, Mitchell RN, editors. Robbins Basic Pathology. 8th ed. Saunders Elsevier. 2007. p. 10-11. en.wikipedia.org/wiki/Purpura
- 2. **BASELGA E, DROLET BA, ESTERLY NB.** Purpura in infants and children. J Am Acad Dermatol 1997;37(5 pt 1):673-705.
- 3. **LEUNG AKC, CHAN KW.** Evaluating the Child with Purpura. Am Fam Physician 2001;64:419-28.
- COHEN AR. Rash--purpura. In: Fleisher GA, Ludwig S, editors. Textbook of pediatric emergency medicine. 3rd ed. Baltimore: Williams & Wilkins, 1993.p. 430-8.
- IMBACH P, AKATSUKA J, BLANCHETTE V, BUREK-KOZLOWSKA A, BUBSEL J, GAEDICKE G, ET AL. Immunthrombocytopenic purpura as a model for pathogenesis and treatment of autoimmunity. Eur J Pediatr 1995; 154(9 Suppl 4): S60-4.
- RHODES G, RUMPOLD H, KURKI P, PATRICK KM, CARSON DA, VAUGHAN JH. Autoantibodies in infectious mononucleosis have specificity for the glycine-alanine repeating region of the Epstein-Barr virus nuclear antigen. J Exp Med 1987; 165:1026-40.
- 7. SUMIMOTO S, KASAJIMA Y, HAMAMOTO T, MIYANOMAE T, IWAI Y, MAYUMI M, ET AL. Agranulocytosis following infectious mononucleosis. Eur J Pediatr.1990; 149(10):691-4.
- FUJINAMI RS, NELSON JA, WALKER L, DLOSTONE MB. Sequence homology and immunologic crossreactivity of human cytomegalovirus with HLA-DR β chain: a means for graft rejection and immunosuppression. J Virol 1988; 62:100-5.
- 9. YOUNG N, MORTIMER P. Viruses and bone marrow failure. Blood 1984; 63:729-37.
- 10. **SING GK, RUSCETTI FW.** Preferential suppression of myelopoiesis in normal human bone marrow cells after in vitro challenge with human cytomegalovirus. Blood 1990; 75:1965-73.
- 11. YOUNG N. Hematologic and hematopoietic consequences of B19 parvovirus infection. Semin Hematol 1988; 25:159-72.
- MCMILLAN R. The pathogenesis of chronic immune thrombocytopenic purpura. Semin Hematol. 2007 Oct;44(Suppl 5):S3-S11
- KUNICKI TJ. Biochemistry of platelet-associated isoantigens and alloantigens.. In: Kunicki TJ, George JN, editors. Platelet immunobiology. Molecular and clinical aspects. Philadelphia: Lippincott, 1989. p.99–120.

- 14. COLLER BS, PEERSCHKE EI, SCUDDER LE, SULLIVAN CA. A murine monoclonal antibody that completely blocks the binding of fibrinogen to platelets produces a thrombasthenic-like state in normal platelets and binds to glycoproteins IIb and/or IIIa. J Clin Invest. 1983;72: 325–38.
- BUSSEL JB. Novel approaches to refractory immune thrombocytopenic purpura. Blood Rev 2002;16:31-6.
- 16. CHAN H, MODRE JC, FINCH CN, WARKENTIN TE, KELTON JG. The IgG subclasses of plateletassociated autoantibodies directed against platelet glycoproteins IIb/IIIa in patients with idiopathic thrombocytopenic purpura. Br J Haematol 2003;122:818-24.
- 17. MCMILLAN R. Autoantibodies and autoantigens in chronic immune thrombocytopenic purpura. Semin Hematol 2000;37:239-48.
- COETZEE LM, PIETERS H, VAN WYK V, COOPER S, ROODT J, DE REYS S, ET AL. The effect of monoclonal anti-human-platelet antibodies on platelet kinetics in a baboon model: IgG subclass dependency. Thromb Haemost 2000;83:148-56.
- 19. CINES DB, BLANCHETTE VS. Immune thrombocytopenic purpura. N Engl J Med 2002; 346 (13): 995-1008.
- PRODINGER WN, WURZNER R, ERDEI A, DIERICH MP. Complement. In: Paul WE, editor. Fundamental Immunology. New York: Lippincott 1999.
- 21. **BUBSEL JB.** Fc receptor blockade and immune thrombocytopenic purpura. Semin Hematol 2000;37:261-6.
- CLYNES R, RAVETCH JV. Cytotoxic antibodies trigger inflammation through Fc receptors. Immunity 1995;3:21-6.
- 23. CLARKSON SB, BUSSEL JB, KIMBERLY RP, VALINSKY JE, NACHMAN RL, UNKELESS JC. Treatment of refractory immune thrombocytopenic purpura with an anti-Fc gammareceptor antibody. N Engl J Med 1986;314:1236-9.
- 24. DEBRE M, BONNET MC, FRIDMAN WH, CAROBELLA E, PHILIPPE N, REINERT P, ET AL. Infusion of Fc gamma fragments for treatment of children with acute immune thrombocytopenic purpura. Lancet 1993;342:945-9.
- 25. KURATA Y, CURD JG, TAMERIUS JD, MCMILLAN R. Platelet associated complement in chronic ITP. Br J Haematol 1985;60:723-33.
- 26. NOMURA S, MIYAZAKI Y, MIYAKE T, YAMAQUCHI K, KIDO H, KAWAKATSU T, ET AL. IgG inhibits the increase of platelet-associated C3 stimulated by antiplatelet antibodies. Clin Exp Immunol 1993;93 (3):452-5.

- 27. WARE RE, ZIMMERMAN SA. Anti-D: mechanisms of action. Semin Hematol 1998;35:14-22.
- 28. **DENG R, BALTHASAR JP.** Investigation of antibodycoated liposomes as a new treatment for immune thrombocytopenia. Int J Pharm 2005;304:51-62.
- 29. LIEBMAN H. Other immune thrombocytopenias. Semin Hematol. 2007 Oct;44(4 Suppl 5):S24-34.
- SHULMAN NR, MARDER VJ, HILLER MC, COLLIER EM. Platelet and leukocyte isoantigens and their antibodies. Serologic, physiologic, and clinical studies. In: Moore CV, Brown EB, editors. Progress in Hematology. New York: Grune and Stratton; 1964;4: 222-304.
- MUELLER-ECKHARDT C, KIEFEL V, GRUBERKROLL H, WEISHEIT M, SCHMIDT S, MUELLER-ECKHARDT G, ET AL. 348 cases of suspected neonatal alloimmune thrombocytopenia. Lancet 1989;1(8634):363-6.
- 32. KAPLAN C, MOREL-KOPP MC, KROLL H, KIEFEL V, SCHLEGEL N, CHESNEL N, ET AL. HPA-5b (Bra) neonatal alloimmune thrombocytopenia- clinical and immunological analysis of 39 cases. Br J Haematol. 1991; 78(3) :425-9.
- 33. **KROLL H, KIEFEL V, SANTOBO S, MUELLER-ECKHARDT C.** Sra, a private platelet antigen on glycoprotein-IIIa associated with neonatal alloimmune thrombocytopenia. Blood 1990; 76: 2296-302.
- 34. SANTOSO S, KIEFEL V, RICHTER IG, SACHS UJ, RAHMAN A, CARL B, ET AL. A functional platelet fibrinogen receptor with a deletion in cysteine-rich repeat region of beta (3) INTEGRIN: THE Oe(a) alloantigen in neonatal alloimmune thrombocytopenia. Blood 2002;99(4): 1205-14.
- 35. JALLU V, MEUNIER M, BREMENT M, KAPLAN C. A new platelet polymorphism Duva+, localized within the RGD binding of glycoprotein IIa, is associated with neonatal thrombocytopenia. Blood 2002; 99(12): 4449-56.
- 36. TAKETANI T, ITO K, MISHIMA S, KANAI R, UCHIYAMA A, HIRATA Y, ET AL. Neonatal isoimmune thrombocytopenia caused by type I CD36 deficiency having novel splicing isoforms of the CD36 gene. Eur J Haematol 2008 ;81(1):70-4.
- 37. KAPLAN C. fetal and neonatal alloimmune thrombocytopenia. Oraphanet Encyclopedia. November 2003. Cited in: www.orpha.net/data/patho/GB/uk-NAIT.pdf. Accessed December 2008.
- 38. **VERMONT CL, DE GROOT R, HAZELZET JA**: Benchto-bedside review: genetic influences on meningococcal disease. Crit Care 2002; 6:60-5.

- 39. GUARNER J, GREER PW, WHITNEY A, SHIEH WJ, FISCHER M, WHITE EH, ET AL. Pathogenesis and diagnosis of human meningococcal disease using immunohistochemical and PCR assays. Am J Clin Pathol 2004; 122 (5):754-64.
- 40. MUSTAFA MM, RAMILO D, SAEZ-LLORENS X, MERTSOLA J, MAGNESS RR, MCCRACKEN GH JR. Prostaglandins E2 and I2, interleukin 1-beta, tumor necrosis factor in cerebrospinal fluid in infants and children with bacterial meningitis. Pediatr Infect Dis J 1989;8: 921-2.
- 41. **Aster RH.** Drug-induced immune thrombocytopenia: an overview of pathogenesis. Semin Hematol 1999;36(1 Suppl 1):2-6.
- 42. WARKENTIN TE. Heparin-induced thrombocytopenia: a ten-year retrospective. Annu Rev Med. 1999;50:129-47.
- 43. **ABTER RH.** Can drugs cause autoimmune thrombocytopenic purpura? Semin Hematol 2000;37(3):229-38.
- 44. MOUTHON L. Causes and mechanisms of systemic vasculitides. Rev Prat 2008; 58(5):487-91.
- 45. **SAULSBURY FT.** Clinical update: Henoch-Schonlein purpura. Lancet 2007; 369(9566): 976-8.
- 46. **KAWABAKI Y, HDBDYA M, SUZUKI H.** Possible pathologenic role of interleukin-5 and eosinophil cationic protein in Henoch-Schonlein purpura nephritis. Pediatr Int 2005; 47: 512-7
- 47. ROVEL-GUITERA P, DIEMERT MC, CHARUEL J, LAPORTE JL, MUSSET L, CHOSIDOW D, ET AL. IgA antineutrophil cytoplasmic antibodies in cutaneous vasculitis. Br J Dermatol 2000; 143(1): 99-103.
- 48. DZALTIN F, BAKKALDGLU A, DZEN S, TOPALDGLU R, KAVAK KU, KALYONCU M, ET AL. The significance of IgA class of antineutrophil cytoplasmic antibodies (ANCA) in childhood Henoch-Schonlein purpura. Clin Rheumatol 2004; 23(5): 426-9.
- 49. AULT BH, STAPLETON FB, RIVAS ML, WALDO FB, ROY S 3RD, MCLEAN RH, ET AL. Association of Henoch-Schönlein purpura glomerulonephritis with C4B deficiency. J Pediatr 1990; 117(5): 753-5.
- 50. **GADNER H.** Management of immune thrombocytopenic purpura in children. Rev Clin Exp Hematol. 2001;5(3):201-21; discussion 311-2.
- 51. **RODEGHIERO F.** First-line therapies for immune thrombocytopenic purpura: re-evaluating the need to treat. Eur J Haematol Suppl 2008; 69:19-26.

- 52. CARCAD MD, ZIPURSKY A, BUTCHART S, LEAKER M, BLANCHETTE VS. Short-course oral prednisone therapy in children presenting with acute immune thrombocytopenic purpura (ITP). Acta Paediatr Suppl 1998; 424:71-74.
- 53. BLANCHETTE V, IMBACH P, ANDREW M, ADAMS M, MCMILLAN J, WANG E, ET AL. Randomised trial of intravenous immunoglobulin G, intravenous anti-D, and oral prednisone in childhood acute immune thrombocytopenic purpura. Lancet 1994; 344(8924): 703-7.
- 54. **KATTAMIS AC, SHANKAR S, COHEN AR.** Neurologic complications of treatment of childhood immune thrombocytopenic purpura with intravenously administered immunoglobulin G. J Pediatr 1997;130 (2):281-3.
- 55. NEWMAN GC, NOVDA MV, FDDERD EM, LESSER ML, WOLDSKI BMR, BUSSEL JB. A dose of 75 microg/kg/d of i.v. anti-D increases the platelet count more rapidly and for a longer period of time than 50 μg/kg/d in adults with immune thrombocytopenic purpura. Br J Haematol 2001;112(4) :1076-8.
- 56. SCARADAVOU A, WOO B, WOLOSKI BM, CUNNINGHAM-RUNDLES S, ETTINGER LJ, ALEDORT LM, ET AL. Intravenous anti-D treatment of immune thrombocytopenic purpura: experience in 272 patients. Blood 1997;89(8):2689-700.
- 57. GAINES AR. Acute onset hemoglobinemia and/or hemoglobinuria and sequelae following Rh(o)(D) immune globulin intravenous administration in immune thrombocytopenic purpura patients. Blood 2000; 95(8):2523-29.

- 58. VAN HOFF J, RITCHEY AK. Pulse methylprednisolone therapy for acute childhood idiopathic thrombocytopenic purpura. J Pediatr 1988; 113(3):563-6.
- 59. VON DEM BORNE AEGK, VOS JJE, PEGELS JG, THOMAS LLM, VAN DER LELIE H. High dose intravenous methylprednisolone or high dose intravenous gammaglobulin for autoimmune thrombocytopenia. Br Med J (Clin Res Ed) 1988;296:249-50.
- 60. MCMILLAN R. Therapy for adults with refractory chronic immune thrombocytopenic purpura. Ann Intern Med 1997;126(4):307-14.
- 61. NOMURA **S.** Idiopathic thrombocytopenic purpura. Nippon Rinsho. 2003;61(4):552-7.
- WEISS PF, FEINSTEIN JA, LUAN X, BURNHAM JM, FEUDTNER C. Effects of corticosteroid on Henoch-Schönlein Purpura: a Systematic Review. Pediatrics. 2007; 120 (5):1079-87.
- 63. CHARTAPISAK W, OPASTIRAKUL S, WILLIS N, CRAIG JC, HODSON EM. Prevention and treatment of renal disease in Henoch-Schonlein Purpura: a systematic review. Arch Dis Child. 2008 Aug 13. [Epub ahead of print]
- 64. **SHAD AT, GONZALEZ CE, SANDLER SG.** Treatment of immune thrombocytopenic purpura in children: current concepts. Paediatr Drugs. 2005;7(5):325-36.