

ASN-PH-020919 ISSN: 2315-5388

### **RESEARCH PAPER**

# COMPARATIVE STUDY ON THE EFFECTS OF METHANOLIC EXTRACT OF NEWBOULDIA LEAVIS STEM BARK AND HONEY ON ULCERATED SOFT TISSUE INJURY OF WISTAR RAT.

IJBAIR, 2012, 1(4): 145 - 150

www.antrescentpub.com

**International Journal of Basic, Applied and Innovative Research** 

\*10mokpo K, I., 10riaghan E.A., 1Esekie O.T. and 1Isalar E.L.

<sup>1</sup>Institute of Health Technology, University of Benin Teaching Hospital, Benin City, Nigeria. \*Corresponding Author:komokpo@yahoo.com

Received: 26<sup>th</sup> October, 2012 Accepted: 17<sup>th</sup> December, 2012 Published: 31<sup>st</sup> December, 2012

## ABSTRACT

This study investigates the effect of methanolic extract of *newbouldia laevis* stem bark on ulcerated soft tissue injuries of Wistar rats. Sixteen Wistar rats (weighing between 250g-300g) were involved. They were divided into 4 groups (A-D) and received feed mash and water *ad libitum*. Group A served as control, while B, C and D served as test whereby lesions were induced. For 2-weeks, group B had lesions on subcutaneous tissue without treatment, group C had lesions and was treated with *newbouldia laevis* extract, while group D had lesion treated with honey. The results showed no significant difference (p>0.05) between the weights of the test animals and control. Excised tissues obtained from the wound site after histological processing revealed *newbouldia laevis* stem bark's methanolic extract to be most efficacious in treatment of soft tissue injuries compared to honey with the latter reconfirming potentiality for wound healing when compared to that of the untreated wound. Our findings suggest therefore that, *newbouldia laevis* extract can be recommended for the treatment of soft tissue injuries. However, further work needs to be done to ascertain the active components of *newbouldia laevis* and the mechanism of action that can explain its wound healing potentials.

Keywords: Tissue injury, Honey, Newbouldia laevis, Herbal extract.

#### INTRODUCTION

The use of plants, herbs and spices as medicine is an ancient medical practice is common to all societies especially in Africa and other developing national societies. For example, honey for thousands of years, has been known for its medicinal values (Krishna, 2004) such as its healing properties sequel to its antimicrobial properties in treating wounds, infection and diseases (Dynodude, 2009; Moore et al, 2001; Khan et al, 2007; Cooper et al 2008 and Idu et al., 2009).

In fact, long before the discovery of bacteria, honey was considered to be the oldest in wound dressing (Olaitan et al., 2007) as it dates back to ancient medical writings of Egypt, Greece and parts of India (Lusby et al., 2002; Robson et al., 2009). Its use on skin wounds has been documented, including its use on skin grafts, trauma wounds, necrotizing fasciitis, pilonidal sinuses, pressure ulcers, lacerations, burns, surgical wounds, herpetic lesions, atopic dermatitis, animal bites, and rheumatoid ulcers (Pieper, 2009).

Despite these facts on honey however, burn management in developing countries is still riddled with difficulties as these patients face a higher morbidity than mortality because of a large uncovered surface getting infected, necessitating long periods of dressings, leading to deformities and contractures (Subrahmanyam, 1996).

Unfortunately, the management of burns still remains a matter of debate and an ideal dressing for wounds has not been discovered.

Considering therefore, the growing interest in herbal medicine for its economic values, ethnomedicine has become an increasing part of academic research in Nigeria and elsewhere. In this regard, literatures and researchers have documented the application of plant products in medicine and for general physiological purposes (Usman and Osuyi, 2007).

Of interest however, is *Newbouldia laevis* - one of the plants with magical effects, which, according to Idu et al. (2009), is commonly, called 'Tree of Life'. *Newbouldia laevis* is a medium sized angiosperm which belongs to the Bignoniaceae family and grows to a height of about 7-8 (up to 15) meters (Usman and Osuyi, 2007). The plant is often grown as an ornamental, has shiny dark green leaves, bears large showy terminal purple flowers and easily propagated by cutting (Burkill, 1985). It is more or less a sacred or symbolic tree, well planted as a fence and often permitted to grow into a stockade.

Scientifically, *Newbouldia laevis* has been reported to have medicinal value ranging from anti inflammatory, antioxidant, anti-microbial, anti-fungi, analgestic and wound healing properties (Aladesanmi et al., 1998; Stefan et al., 1998; Chukwujeku et al., 2005; Kuete et al., 2007; Usman and Osuyi, 2007; Akerele et al., 2011). Specifically, the stem bark mixed with clay and red pepper has been reported to be effective against pneumonia, fever, cold, cough and for treating different illness like bone lesions (Idu et al, 2009).

Therefore, based on the comparable properties of honey and *Newbouldia Laevis*, this study was designed to investigate the influence of methanolic extract of *Newbouldia laevis* stem bark on ulcerated soft tissue injuries of Wistar rat in comparism with the wound healing potentials of honey.

#### MATERIALS AND METHODS

**Experimental animal:** A total of sixteen Wistar rats of both sexes (weighing ranging from 225g-300g) were used for this study. The animals were kept in cages in the animal house of the Department of Anatomy, University of Benin, Benin City, Nigeria. The animals were categorized into four experimental groups (A-D) of four rats each. They were allowed to acclimatize for three weeks, during which they were fed with live stock growers mash and water.

**Plant collection and identification:** *Newbouldia laevis* stem bark was obtained from Mr. Igbinosun's compound at 19, Oba Ewuare's street, off Federal Government Girls College Road, Ugbowo, Benin City, Edo State, Nigeria. It was taken to the Department of Botany, University of Benin, Benin City for identification and authentication by Prof. M. Idu.

**Extract preparation:** The collected *Newbouldia laevis* stem bark was air dried at atmospheric temperature for 14 days and grinded with a grinding machine to obtain the powdered form. Five kilogram (5kg) was weighed into 250ml of methanol and subjected to maceration for 48 hours. The macerated extract was decanted to separate it from the residue. Four kilogram (4kg) of concentrated extract was yielded.

Study Duration: The duration of the experiment was two weeks (14 days).

**Wound creation.** Before the wound creation was performed, the animals were anesthetized with chloroform via inhalation. It was then positioned in sternal recumbency and the hair on the back of the rats shaved. The skin was sterilized with methylated spirit and allowed to dry. The skin and the underlying cutaneous trunci muscle were excised with a dissecting scalpel and scissors to create a 1.0 cm x 1.0 cm full-thickness wounds. Hemorrhage was controlled by sterile surgical sponge compresses and they were then allowed to recover from the anesthetic.

**Experimental design:** Group A constituted the control while in group B to D animals wound were created. For two weeks, wound from the animals in group B serving as the untreated control while those for group C and D were assigned to receive 20% methanolic extract of *Newbouldia laevis* stem bark and 20% honey respectively.

After application of the topical treatments, the wound areas were then bandaged with sterile non adherent pads and porous adhesive tape. The wounds were cleansed with sterile saline solution and the topical applications were done every other day until the completion of the study duration.

146

Anthonio Research Center © 2012

**Data / sample collection and analysis:** Weight was measured in each group after acclimatization and at the end of the study for comparism. At the end of the study, biopsy was taken from the wound of animals in each group and assessed histologically for features of wound healing.

The weight data were analysis using SPSS (version 10) and the initial and final weight compared using the student t test at a confidential interval of 95% and P valve of 0.05 considered statistically significant. Tissue micrographs from animals in each group were also presented and compared.

### RESULTS

Table 1 shows the mean weight before the experiment compared with that after the experiment. Although animals in group A and C presented mean body weight gain while those of group B and D presented mean body weight lost, the difference before and after experiment was not statistically different in all the groups. Specifically, group A and C have percentage body weight gain of +8.89g and + 2.28g at the end of the experiment while group B and D have percentage weight loss of -1.39g and -11.59g.

Figure 1 micrograph is a representation showing the normal histological features of the skin. Figure 2 is a micrograph presenting skin features in 14 days an untreated wound in rats. The tissue micrograph of the wound on the rat treatment with methanolic extract of *Newbouldia laevis* stem bark in group C shows detailed wound healing with granulation tissue in the dermis (A) and complete epithlialization of the epidermis (B) (Figure 3). The micrograph of the wound on the rat treated with honey in (group D) shows tissue granulation in the dermis (A) and an incomplete epithelialization of the epidermis (B) (Figure 4).

 Table 1: Mean weight of untreated rats and rats treated with methanolic extract of Newbouldia laevis and honey before and after the experiment.

Group	Weight (grams) After acclimatization	Weight (grams) After experiment	Weight changes	% weight change
А	270±15.94	294±6.25	24	8.89
В	287±16.4	283±5,95	- 4	- 1.39
С 🔨 🕤	263±12.5	269±23.1	6	2.28
D	276±10.28	244±25.77	- 32	- 11.59

Values are mean ± standard deviation. % weight gain = weight gain/weight after acclimatization x 100.

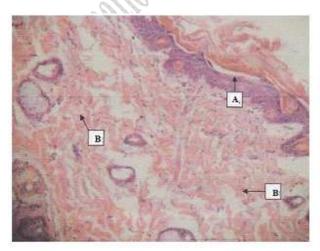

Figure 1: Normal Skin (H&E x100) showing epidermis (A) and dermis with appendages (B)

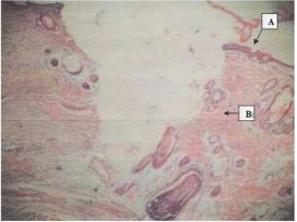

Figure 2: Skin (H&E x40) showing a V-shaped wound involving the epidermis (A)

Anthonio Research Center © 2012

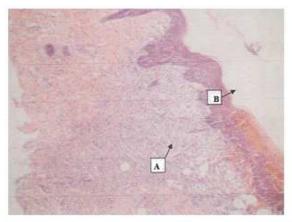

Figure 3: Skin section (H&E x100) treated with Newbouldia laevis stem bark showing wound healing with granulation tissue in the dermis (A) and complete epithelization of the epidermis (B).

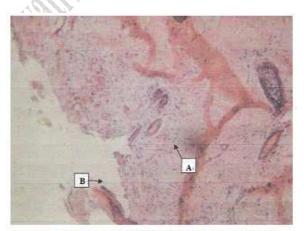

Figure 4: Skin section (H&E x100) treated with honey showing granulation tissue in the dermis (A) and in complete epithelization of the epidermis

## DISCUSSION

This study shows that there was no significant difference (P>0.05) in the weights of the experiment animals compared with control implying that the administered regimen was compatible with the feeding pattern of the animals as reported by Ronald et al., (2006). Statistically, the results show that wound has a weight reducing influence that was more evident amongst the honey treated group that in the *Newbouldia laevis* treated group. This finding is supported by the report of Demling and DeSanti (1999), that endocrine response to trauma results in a net catabolic state and an exaggerated hepatic gluconeogenesis, with losses in lean body mass (weight) similar to the observation made in this study.

Also, the healing potentials of honey observed in this study is in line with that reported by Olaitan et al. (2007) who showed that honey has wound healing properties including hygroscopicity, hyperosmolarity, acidity, peroxide content, and antibiotic activities.

Comparatively however, the result of this study reveals that the wound healing potentials of honey is not as efficacious as *Newbouldia laevis*. Though honey-treated lesions exhibited signs of granulation in the dermis, it was only partial and re-epithelization was incomplete within the experimental period. Nevertheless, the wound healing potentials of honey has earlier been highlighted by Vardi et al. (1998).

On the other hand, treatment with *Newbouldia laevis* showed complete re-epithelization and full granulation of dermis. This attribute appears consistent with that reported by Omokhelin et al., (2001) that herbal plants containing alkaloids, carbohydrates, tannin, flavonoids, saponin, and glycosides, are potential remedies for pain, ulcer, arthritis, rheumatism and other inflammatory condition.

Most importantly, the findings of this study reveal that surface injuries without treatment are associated with delayed healing, possibly due to infection, as observed in the non-treated group unlike those of the honey and newbouldia laevis extract treated groups. The antimicrobial potentials of honey and possibly that *Newbouldia laevis* may account for this observation. Furthermore, the assertion by Demling and Desanti, (1999) that one of the outcomes of trauma following an endocrine response is weight loss implies also, that wound healing can as well be compromised by weight loss. This is in line with the report by Thomas (1997), Williams and Baibbl (2003), Hurd (2004) and Langemo et al., (2006), that there is a relationship between weight and wound healing emphasizing that weight loss is discouraged during wound healing.

Our findings suggest therefore that, *newbouldia laevis* extract can be recommended for the treatment of soft tissue injuries. However, further work needs to be done to ascertain the active components of *newbouldia laevis* and the mechanism of action as regards this reported property.

#### ACKNOWLEDGEMENT

The effort and sacrifice of Omokpo I.K. and Oriaghan E.A. toward the success of this manuscript are greatly acknowledged.

#### REFERENCES

Aladesanmi, A. J., Nia, R. and Nahrstedt, A. (1998). New pyrazole alkaloids from the root bark of *Newbouldia laevis*, *Planta Med.* 64: 90-91.

Akerele, JO, Ayinde BA and Ngiagah J. (2011). Phytochemical and Antibacterial Evaluations of the Stem Bark of *Newbouldia laevis* against Isolates from Infected Wounds and Eyes (2011). *Tropical Journal of Pharmaceutical Research*, 10,(2): 211-218.

Burkill, H. M. (1985). The useful plants of West tropical Africa *newbouldia laevis* sterm. Family Bignoniaceae Vol (1), pp 1-5.

Chukwujeku JC, Staden JV, Smith P. (2005). Antibacterial, anti-inflammatory and antimalarial activities of some Nigerian medicinal plants. *SA J Bot*; 71 (3&4): 316–325.

Cooper, R. (2008). Using honey to inhibit wound pathogens. Nursing times. Vol 104 (3), pp. 46-49.

Demling R.H. and DeSanti L. (1999). Involuntary weight loss and non healing wound: the role of anabolic agents. *Adv Wound Care*; 12 (1): 1 - 14; 15 - 6.

Dynodude (2009). Healing properties of honey. Home of all things honey (access: www. Honey.com/honey healing.8html, 8/42009).

Hurd, T.A. (2004). Nutrition and wound care/management. Wound Care (Canada); 2(2): 21 - 24.

Idu M., Obaruyi G.O. and Erhabor, J. O. (2009). Ethnobotanical Uses of Plants Among the Binis in the Treatment of Ophthalmic and ENT (Ear, Nose and Throat) Ailments Ethnobotanical Leaflets 13: 480-96.

Khan, F. R. (2007). Evidence that honey speeds wound healing. *The International Journal Of Clinical Practice.*; 96 (9), pp. 831-835.

Krishna RS. (2004). Therapeutic uses of Honey in Ayurveda. http://www.pioneerthinking.com/dk\_ayurvedahoney.html. November 07, 2004. Accessed July 7, 2010.

Kuete, V.E., Eyong, K.O., Beng VP., Folefoc GN., Hussain H., Krohn K., Nkengfack AE., Saeftel, M., Sarite SR. and Hoerauf A. (2007). Antimicrobial activity of the methonolic extract and compounds isolated from the stem bark of Newbouldia laevis seem. *Pharmazie*; 62: 552 – 556.

Langemo D, Anderson J., Hanson D., Hunter S., Thompson P. and Posthauer ME. (2006). Nutritional consideration in wound care. *Adv Skin Wound Care*; 19(6): 297 – 303.

Lusby PE, Coombes A, Wilkinson JM. (2002). Honey: a potent agent for wound healing? J Wound Ostomy Continence Nurs.;29:295-300.

Moore AO, Smith AL, Campbell F, Seers K, McQuay JH. and Moore AR. (2001). Systematic review of the use of honey as a wound dressing. BMC Complement Altern Med.; 1: 2.

Olaitan PB, Adeleke OE, Ola LO. (2007). Honey: a reservoir for microorganisms and an inhibitory agent for microbs. *Afr Health Sci*.;7(3):159-164.

Omokhelin, J., Owolabi and Eric Omobai K. L. (2001). Analgestic and anti-inflammatory activities of the ethanolic stem bark extract. *African Journal of Biotechnology*. Vol. 6 (5), pp. 165-585.

149

Anthonio Research Center © 2012

Omokpo et al., IJBAIR; 1(4): 145-150

Pieper B. (2009). Honey-based dressings and wound care. *Journal of Wound Ostomy Continence Nursing*, 36(1):60-68.

Robson V, Dodd S, Thomas S. (2009). Standard antibacterial honey (Medihoney TM) with standard therapy in wound care: randomized clinical trial. *J Adv Nurs.*;565-575.

Stefan, Gafner, Jean-Iuc, Wolfender Malo, (1998). Antifungal and antibacterial nephthoquinones from newbouldia laevis roots. Ecological biochemistry. Access.sciencedirect.com/science.

Subrahmanyam M. (1996). Honey dressing versus boiled potato peel in the treatment of burns: A prospective randomized study. *Burns*; 22:491-3.

Thomas D. (1997). Specific nutrition factors in wound healing. Adv Wound Care; 10: 40 - 50.

Usman, H. O., Suyi, J. C. (2007). Phytochemical and intro antimicrobial assay of the leaf extract of newbouldia laevis. *Afri. J. Tradi. Complem. Alternat. Med.;* 4 (4): 476-480.

Vardi A., Barzilay Z., Linder N., Cohen HA., Paret G. and Barzilai A. (1998). Local application of honey for treatment of neonatal post-operative wound infection. *Acta paediatr;* 87 (4), pp 429-432.

Williams JZ. And Baibul A. (2003). Nutrition and wound healing. Surg Clin North Am.; 83: 571 – 596.

## AUTHOR(S) CONTRIBUTION

Omokpo K.I., performed this study with assistance from Oriaghan E.A., Esekie O.T. and Isalar E.L. The materials search, statistical analysis and interpretation and the first draft of this manuscript were prepared by Omokpo K.I. and Oriaghan E.A. However, all authors were involved in the final presentation of this manuscript.