Original Article



Indications for surgical extraction of third molars: a hospital-base study in Accra, Ghana

Abdulai A.E¹*, Nuamah I.K¹, Sackeyfio J², Hewlett S³

¹Department of Oral and Maxillofacial Surgery, ²Department of Community Dentistry, ³Department of Restorative Dentistry, University of Ghana Dental School, Korle Bu Teaching Hospital, Ghana.

*Corresponding author: aemilabdulai@yahoo.com

Received: 18.03.14; Accepted: 25.07.14; Published: 09.08.14

ABSTRACT

Background: Third molar extraction is one of the most frequent procedures in oral surgery practice. Aim: To investigate the indications for this procedure in patients referred to a private and the oral surgery clinic of the Korle Bu Teaching Hospital, (KBTH), both in Accra, Ghana. **Methods:** This is a retrospective study of 402 patients treated between January 2007 and June 2009. Age and sex, indication for extraction; tooth extracted, type of impaction were analyzed. Results: 192 (47.8%) were male and 210 (52.2%) female; with male: female ratio of 1:1.1. Their age ranged between 15 and 70 years with a mean of 24.8 years. 243 (60.5%) were between 21-30 years, 87 (21.6%) between 31-40 years and 48 (11.9%) were over 40 years old. The commonest indication for surgery was pericoronitis (49.25%) followed by dental caries (26.1%). 94.8% involved the mandible and 5.2% the maxilla. 47.8% were in mesioangular, 26.1% in vertical, 22.4% horizontal and 3.7% in distoangular positions. Alveolitis sicca dolorosa and prolonged numbness of the lower lip were two main associated complications seen in six patients. Conclusion: The main reason for surgical extraction of impacted third molars was recurrent pericoronitis, occurring mostly in a relatively younger age group; followed by dental caries then prophylactic surgical extraction.

Key words: Third molar, indication, surgical extraction, pericoronitis, dental caries, Ghana

INTRODUCTION

Third molar removal may be as old as removal of any permanent tooth. However in the first half of the 20th century and before, it was a formidable procedure.^[1] Their special anatomical relations, the

pathologies including infections, cysts and tumours that may develop from them may have placed them in a special group. Due to the adverse side effects associated with their removal, surgery was delayed until patients had symptoms.^[1] From the second half of the twentieth century technology



(http://creativecommons.org/licenses/by-nc-sa/3.0/) which permits unrestricted, non-commercial, share-alike use, distribution, and reproduction in any medium, provided the original work is properly cited.

improved with the introduction of high speed rotary cutting instruments, improved surgical techniques, imaging, especially panoramic radiography and local/general anaesthesia, intravenous sedation all combined to significantly improve and simplify the removal of impacted third molars.^[1] What was a dreaded surgical procedure requiring hospitalization became a routine safe office one with predictable outcome and relatively low cost.^[1]

Controversy still rages as to what the real indications for removal of third molars are: and removal of symptomless third molars seems to provoke the most controversy. Some have been listed clearly and include the enlargement of a follicle, pericoronitis, caries, pressure and resorption of adjacent teeth.^[1,2,3] These may have pathologies potentially associated with them and may merit removal. Possible serious complications such as fractures of the jaw, permanent paraesthesia and those due to anaesthesia are some of the reasons why some surgeons are extremely cautious in deciding which option is best for their patients.^[4]

In some countries protocols have been developed to guide surgeons in their management of third molars;^[1,5] whilst in others controversy, still remains as to why and when to remove third molars; preferring to leave the decision to the clinician.^[2,3] The aim of this study was to find out the reasons why the third molars were surgically removed in referred patients in an urban Ghanaian population.

METHODOLOGY

A retrospective study of the clinical charts and radiographs of referred patients who had their third molars surgically removed at two geographic locations in Ghana, namely Korle Bu Teaching Hospital and a private dental clinic in Accra- between January June 2009. All Surgical 2007 and procedures were carried out under local anaesthesia using rotary burs and water coolants. The study was approved by Ethical Committee of the institutions. Excluded from the study were patients who were younger than 15years old, those with complicated medical history like haemophilia (American Society of Anaesthesiology ASA III or more) and sickle cell disease, and those with incomplete records. The parameters

recorded included the age, gender, medical history, the reason for referral, the angular impaction using Winter's classification, the site of the impacted tooth, tooth extracted, reason for the extraction and complication, if any, associated with treatment.

Statistical analysis

The data obtained were analyzed using Microsoft Excel software.

RESULTS

The study sample consisted of charts of 402 patients. 192 were male (47.8%) and 210 female (52.2%), giving a male to female ratio of 1:1.1. The youngest patient was 15 years and the oldest 70 years. The mean age for males was 26.9 years, for female 22.9 years and for the entire patient population 24.8 years, (table 1).

Table1: Mean age of patients in the study sample

Sex	Mean Age	Number	Standard Deviation
Male	26.9	192	0.99
Female	22.9	210	0.97
Total	24.8	402	0.99

The peak age range was 21-30 years, (N= 243), representing 60.5% of study sample, followed by the age range of 31-40 years (N=87), constituting 21.6% of study sample and only 48(11.9%) were over 40 years. Before the age of 30 years most cases (60.67%) were seen in females, while after 30 years most cases, 64.44% were seen in males (table 2).

Table 2: Sex and age distribution of the study sample

Age	Male (%)	Female (%)	Total (%)
10 - 20	3 (1.6)	21(10%)	24(6.0)
21- 30	102(53.1)	141(67.1)	243(60.4)
31 -40	57(29.7)	30(14.3)	87(21.6)
41- 50	15(7.8)	9(4.3)	24(6.0)
51- 60	12(6.3)	3(1.4)	15(3.7)
61- 70	3(1.6)	6(2.9)	9 (2.2)
Total	192(100)	210(100)	402(100)

Diagnosis	Male	Female	Total (%)
Pericoronitis	78	120	198 (49.25)
Caries in 3rd molar	60	45	105 (26.12)
Prophylaxis	12	15	27 (6.72)
Caries in adjacent tooth	18	9	27 (6.72)
Retained cyst or tumour	6	9	15 (3.72)
Periapical pathology	9	3	12 (2.99)
Periodontal disease	3	6	9 (2.24)
Undiagnosed pain	6	3	9 (2.24)
Total	192	210	402 (100)

Table 3: Diagnoses leading to surgical extraction of third molar

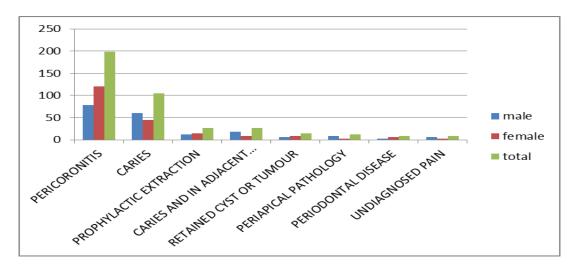

Figure 1: Diagnosis leading to surgical removal of third molar. Yates chi-square: 15.339; *P*-value: 0.03189)

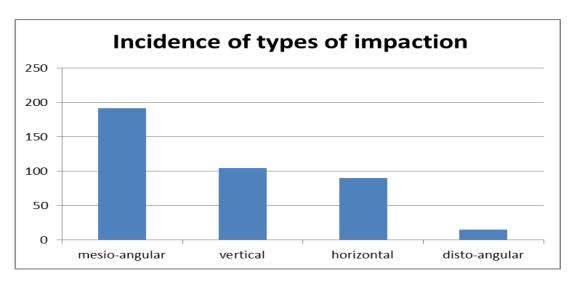

Figure 2: Type of third molar impaction encountered (Winter's Classification)

Int J Med Biomed Res 2014;3(3):155-160

The commonest reason for extraction of third molars was recurrent pericoronitis, 49.25%, and then caries, 26.1% (Figure1 and Table 3). The third molar of the first quadrant accounted for only 0.7% (N=1), that of the second quadrant, 4.5% (N=6), while those of the third and fourth quadrants accounted for 53.7% (N=72) and 41.0% (N=55) respectively, of all third molars extracted. 47.8% (N=192) were in mesioangular, 105 (26.1%) in vertical, 90 (22.4%) in horizontal and 15 (3.7%) in distoangular impaction, (Figure 2). Apart from mild pains and trismus over a few days, prolonged numbness of the lower lip, beyond six weeks, on the treated side was seen in 3 cases, all female and in the 21-30 years age group; and excessive pain and delayed healing from alveolitis sicca dolorosa in 3 patients, 2 male and 1 female, all in the 61-70 years age bracket.

DISCUSSION

The third molar tooth removal can be beneficial to patients but like most surgical procedures there may be associated morbidities some of which are long term and are best avoided. Modern technology and technique have drastically reduced the extremes of these morbidities.^[1] In deciding whether to remove a third molar or not the benefits need to be weighed against the adverse side effects of the procedure.¹ The American Association of Oral and Maxillofacial Surgeons, (AAOMS) gives risk factors that should be employed to help decide which way to go.^[3] It suggests pathology, infection and damage to other structures as the indications.^[3] In some systems clear guidelines health or protocols have been developed to assist surgeons who carry out removal of third molars.^[1] We aimed in this study to identify the demographic characteristics and the reasons for removal of third molars of referred patients in Accra, Ghana.

The ages of patients ranged between 15 and 70 years, which is the mean age for males was 22.9 years, females 26.9 years and for both sexes, 24.8 years. 243(60.5%) patients were 7between 21-30 years, 87(21.6%) between 31-40 years and only 48(11.9%) were over 40 years.

The male to female ratio was 1:1.1(47.8%:52.2%); giving no significant

gender difference. Chi-square test calculation^[6] also suggests that there is no significant gender variation as far as the indications for surgical extraction of third molars are concerned. In a study among Singaporean Chinese, Quek *et al.*^[7] reported a ratio of 44% male and 56% female, (ratio of 1:1.3).

Before 30 years, there were more females than males, and the reverse was true after 30. The gender variation is difficult to explain and could be due to the general tendency for men to present late in most acute conditions compared to women.^[8] The incidence was 84.5% in the age group 10-30 which is relatively young. Similar findings were reported in studies from Nigeria where 88.8% of patients were in the age group of 16-30.^[9]

main indication of third molar The extraction in this study was for the treatment rather than the prevention of pathology. Pericoronitis (49.25%) was the leading cause of extraction of the third molar; it was followed by caries (26.12%), prophylactic reason and caries of the adjacent teeth, (both 6.72% each), and others respectively. These figures are closely similar to results obtained in studies by Bataineh et al., 2002, who in their initial study of Jordanian patients referred to a University Service of Oral and Maxillofacial, attributed 47% of third molar extractions to the presence of pericoronitis, and 7.7% to caries.^[10] Also, Bruce *et al.* in a prospective study reported pericoronitis to be the most frequent reason in 40% of patients for third molar removal in different age groups.^[11] According to them, in patients up to 30 years old, pericoronitis increased to 56.12% and was followed by caries which accounted for 20.22%.^[11] However, in patients over 30 years, caries was the main reason, accounting for 37.8% and pericoronitis 33.33% of all third molar extracted.^[11] surgically Recurrent pericoronitis occurring in relatively younger age was also the major reason for surgical extraction of impacted third molars in a study from Nigeria.[12] In a similar study done in Spain however, Fuster-Torres et al.^[13] reported that in patients between the age 14-30, prophylactic removal was the most frequent reason while in patients above 30 years the most frequent reason was the presence of pathology.

Int J Med Biomed Res 2014;3(3):155-160

Most (94.78%) of all the surgically extracted third molars were located in the mandible and most of them were in mesioangular position. Overall, 47.8% of impacted third molars occurred in mesioangular, 26.1% in vertical, 22.4% in horizontal and 3.7% in distoangular position. Studies in Nigeria showed that mesioangular type of impaction was the well.^[9,14] frequently seen as most Obeichina et al. reported 48.2% for mesioangular impaction and 30.23% for vertical impaction of third molar teeth presenting with symptoms.^[9] Mesioangular impaction was also reported as the most common finding in Singapore Chinese population, (80%) and Korean populations (46.5%)studied.^[7] One Spanish study by Chaparro-Avendaño *et al.*,^[15] reported similar result of predorminant mesioangular impaction (71.5%). Another study in Barcelona however reported vertical type angulation of impaction as predominant (47.9%) and meisoangular , 20.5%.^[16]

Radiolucency in excess of 4mm was regarded as cystic lesions while smaller ones were considered as dilated follicles. They constituted about 3% of all associated pathological conditions, and were all located in the mandible. Bataineh *et al.*^[10] found it as the third commonest cause for third molar surgery in their study, accounting for 1.8% of third molar surgeries done.

CONCLUSION

The main reason for surgical extraction of impacted third molars was pericoronitis, occurring mostly in a relatively younger age group and affecting more females than males. This was followed respectively by dental caries and prophylactic surgical extraction. Mesioangular impactions occurring mainly in the mandible had the highest incidence.

REFERENCE

- 1. National Institute of Dental Research. Removal of Third Molars. NIH Consensus Development Program Statement 1979; November 28-30;2:65-68.
- Stanley H.R, Alattar M, Collett W.K, Stringfellow H.R Jr, Spiegel E.H. Pathological sequelae of "neglected" impacted third molars. J Oral Pathol 1988;17:113.

- 3. American Association of Oral Maxillofacial Surgeons: Report of a workshop on the management of patients with third molar teeth. J Oral Maxillofac Surg 2013;52:1102.
- 4. Jay W. Friedman. The prophylactic extraction of third molars: a public health hazard. American Journal of Public Health 2007;97:1554-1559.
- 5. Flick WG. The Third Molar Controversy: Framing the Controversy as a Public Health Policy Issue. J Oral Maxillafac Surg 1999;57:438-444.
- Preacher K.J. Calculation for the chisquare test: An interactive calculation tool for chi-square tests of goodness of fit and independence. April, 2001 [Computer software]. Available from http://quantpsy.org.
- Quek SL, Tay CK, Tay KH, Toh SL and Lim KC. Pattern of third molar impaction in a Singapore Chinese population: a retrospective radiographic survey. Int J Oral Maxillofac Surg 2003;32:548-552.
- 8. Vlassoff C. Gender differences in determinants and consequences of health and illness. J Health Popul Nutr 2007;25:47-61.
- Obiechina AE, Arotiba JT and Fasola AO. Third molar impaction: evaluation of the symptoms and pattern of impaction of mandibular third molar teeth in Nigerians. Odontostomatol Trop 2001;24:22-25.
- Bataineh AB, Albashaireh ZS, Hazza'a AM. The surgical removal of mandibular third molars: a study in decision making. Quintessence Int 2002;33:613–617.
- Bruce RA, Frederickson GC, Small GS. Age of patients and morbidity associated with mandibular third molar surgery. J Am Dent Assoc 1980:101:240-5.
- Adeyemo WL, James O, Ogunlewe MO, Ladeinde AL, Taiwo OA, Olojede AC. Indications for extraction of third molars: a review of 1763 cases. Niger Postgrad Med J 2008;15:42-6.
- Fuster-Torres MA, Gargallo-Albiol J, Berini-Aytes L, Gay-Escoda C. Evaluation of the indication for surgical extraction of third molars according to the oral surgeon and the primary care dentist. Experience in the Master of Oral Surgery and Implantology at Barcelona University Dental School. Med Oral Patol Oral Cir Bucal 2008;1:E499-504.
- 14. Gbotolorun OM, Olojede AC, Arotiba GT, Ladeinde AL, Akinwande JA, Bamgbose BO. Impacted mandibular third molars: presentation and postoperative complications at the Lagos University Teaching Hospital. Nig Q J Hosp Med 2007;17:26-29.

Int J Med Biomed Res 2014;3(3):155-160

- Chaparro-Avendaño AV, Pérez-García S, Valmaseda-Castellón E, Berini-Aytés L and Gay-Escoda C. Morbidity of third molar extraction in patients between 12 and 18 years of age. Med Oral Patol Oral Cir Bucal 2005;10:422-431.
- Almendros-Marqués N, Berini-Aytés L, Gay-Escoda C. Influence of lower third molar position on the incidence of preoperative complications. Oral Surg Oral Med Oral Pathol Oral Radiol Endod 2006;102:725-32.

doi: http://dx.doi.org/10.14194/ijmbr.3.3.2 **How to cite this article:** Abdulai A.E, Nuamah I.K, Sackeyfio J, Hewlett S. Indications for surgical extraction of third molars: a hospital-base study in Ghana. Int J Med Biomed Res 2014;3(3):155-160

Conflict of Interest: None declared

Submit your valuable manuscripts to Michael Joanna Publications for:

- User-friendly online submission
- · Rigorous, constructive and unbiased peer-review
- No space constraints or colour figure charges
- Immediate publication on acceptance
- Unlimited readership
- Inclusion in AJOL, CAS, DOAJ, and Google Scholar

Submit your manuscript at

www.michaeljoanna.com/journals.php

Int J Med Biomed Res 2014;3(3):155-160