Ife Journal of Science vol. 20, no. 1 (2018)

Ugwah-Oguejiofor, C. J.¹* and Ugwah, O. M.²

 ¹Department of Pharmacology and Toxicology, Faculty of Pharmaceutical Sciences, Usmanu Danfodiyo University, Sokoto, Nigeria
²Department of Pharmacy, Usmanu Danfodiyo University Teaching Hospital, Sokoto *Corresponding Author e-mail: nenye789@yahoo.com. Tel:+2348036098241 (Received: 27th October, 2017; Accepted: 16th February, 2018)

ABSTRACT

Caralluma dalzielii is a plant whose aerial parts have been used by traditional healers in the North-west Nigeria for the treatment of several ailments including stomach disorders. This research aimed at evaluating the protective effects of the aqueous extract of the aerial parts of *Caralluma dalzielii* against carbon tetrachloride (CCl₄)-induced acute liver injury in Wistar rats. Phytochemical studies were conducted on the extract using standard methods. The extract was administered to the rats in doses of 250, 500 and 750 mg/kg via oral gavage with silymarin as the positive control and distilled water as the negative control for 7 days. After the last pre-treatment dose, oral dose of CCl₄ (1.5 ml/kg) was administered to the study rats. 24 h later, rats were sacrificed and blood samples collected. Aspartate aminotransferase (AST), serum alanine aminotransferase (ALT), alkaline phosphatase (ALP), total and conjugated bilirubin, total protein, albumin, urea, creatinine and serum electrolytes levels were determined. Histopathological assessment of the liver and kidney tissues were carried out. Phytochemical analysis showed the presence of saponins, flavonoids, alkaloids, sterols, terpenes, glycosides and tannins. The result showed a significant (p<0.05) decrease in the AST, ALT, ALP and creatinine serum levels compared with CCl₄- negative control group. Histopathological assessment confirmed that the extract markedly reduced the toxicity of CCl₄ and preserved the architecture of the liver tissues to near normal structure. These results suggest that aqueous extract of aerial parts of *Caralluma dalzielii* may possess hepatoprotective ability.

Keywords: Caralluma dalzielii, hepatoprotective, carbon tetrachloride, Silymarin

INTRODUCTION

The liver is one of the vital organs in the body. It plays an important role in the detoxification of various drugs and xenobiotics in the body (Garcea *et al.*, 2009; Li *et al.*, 2013). Liver injury may arise from intake of certain drugs, excessive alcohol intake, exposure to various toxins and environmental pollutants (Wang *et al.*, 2014; Su *et al.*, 2017). Any damage to liver can result in irregularities in the general metabolic process causing many disorders ranging from transient elevation in liver or serum enzymes to lifethreatening liver cirrhosis and hepatic failure (Bera *et al.*, 2012).

Diseases of the liver have become one of the major causes of morbidity and mortality in man and animals all over the globe and hepatotoxicity due to drugs appears to be the most common contributing factor (Bhawna and Kumar, 2009). Two different studies in the Western part of Nigeria have reported prevalence of 4% and 6.5% of patients with chronic liver disease

(Nwokediuko and Ijeoma, 2009). At the moment, only few drugs are utilised clinically for the management of liver diseases. In Nigeria for example, only few drugs have been licensed by the Nigerian drug regulatory authority for the treatment of viral hepatitis (Ladep and Taylor-Robinson, 2007). The cost of these drugs is however outside the reach of the minimum wage earner in Nigeria. Therefore, the development of cheaper liver protective agents is of paramount importance in the protection of liver from damage (Shittu *et al.*, 2015).

Herbal plants or botanical medicines have been used traditionally by herbalist worldwide for the prevention and treatment of liver disease (Sharma and Kumar, 2010). Liver protective plants have been found to contain a variety of chemical constituents like phenols, coumarins, lignans, essential oil, monoterpenes, carotenoids, glycosides, flavanoids, organic acids, lipids, alkaloids and xanthenes (Bairwa *et al.*, 2010). Plant drugs are relatively non-toxic, safe and even free

from serious side effects (Bhawna and Kumar, 2009). Caralluma dalzielii is one of such plants that have been utilized traditionally for the treatment of stomach related issues including liver diseases. Caralluma dalzielii N.E. Brown belongs to the family Asclepiadaceae and is found in abundance in the North-western Nigeria. It is a cactus-like shaped plant with 5-merous flowers which serve to easily identify this species of genus Caralluma (Ugwah-Oguejiofor, et al., 2013). In Africa, this species is distributed across the Sahel (Plowes, 2008). The plant is perennial with small, leafless succulents and rarely, with a few fleshy leaves. It can grow up to 1 meter high. Amongst the Hausa tribe of Nigeria, it is known as 'Karan Massallachi'. It is commonly called mosque stalk. It is used traditionally to treat infertility, diabetes, leprosy, rheumatoid arthritis and severe pain on epigastrium (Ugwah-Oguejiofor et al., 2013). The natives chew or sometimes make a decoction of the plant and use it to prevent stomach pain. Other reported ethnomedicinal uses for this plant is for faintness due to fasting, convulsion, emesis, paralysis (Burkill, 1985) and otitis (Inngjerdingen et al., 2004). Previous scientific studies have been carried out on this plant (De Leo et al., 2005; Ugwah-Oguejiofor, et al., 2013). Cytotoxic activities of fractions from this plant have been documented (Oyama et al., 2007). Although the aqueous extract of the aerial parts of Caralluma dalzielii is popular in traditional medicine practice in North-west Nigeria as a remedy for various types of pain in the stomach, there has not been any scientific report on its protective effect from liver diseases. The purpose of the study therefore is to evaluate the hepatoprotective activity of the aerial parts of Caralluma dalzielii N. E. Brown against carbon tetrachloride-induced hepatotoxicity in Wistar rats.

MATERIALS AND METHODS Plant collection and identification

The aerial parts of the plant were collected from Sokoto North local government area of Sokoto State in June 2016. It was identified and authenticated by Dr. Halilu Mshelia of the Department of Pharmacognosy and Ethnopharmacy, Usmanu Danfodiyo University, Sokoto. It was stored at the herbarium unit with a voucher number Pcg/UDUS/Asdy/001 issued.

Extraction of plant material

The aerial parts of *C. dalzielii* were air dried under shade for a period of one month and afterwards pulverised with pestle and mortar. Three hundred grams (300 g) of the dried plant powder was macerated in 5 L of distilled water at room temperature for 48 h. It was then filtered and the filtrate evaporated to dryness in a water bath at 70 °C.

Experimental Animals

Male Wistar rats weighing 200 - 250 g obtained from the animal facility centre of Faculty of Pharmaceutical Sciences, Ahmadu Bello University, Zaria, Nigeria were used for the experiment. The animals were acclimatised in our experimental room for 2 weeks before the commencement of the study. Standard commercial feed and water were provided ad libitum for the animals. Housing conditions were maintained at 25 °C at 12 h day/ night light cycles. The study was approved by the Animal Research Ethical Committee, Usmanu Danfodiyo University, Sokoto. The care and handling of the animals were according to the established public health guidelines in guide for care and use of laboratory animals (NIH, 1985).

Preliminary phytochemical tests

Phytochemical analysis was carried out using standard procedures (Trease and Evans, 1987; Harborne, 1993).

Hepatoprotective effect against CCl₄-induced hepatotoxicity in rats

Rats were divided into seven groups containing five rats each. Group 1 served as the normal control (distilled water only), group 2 was treated with standard silymarin at an oral dose of 100 mg/kg body weight only, group 3 served as CCl₄ group (negative control, distilled water daily), and group 4 received standard silymarin at an oral dose of 100 mg/kg body weight groups. Groups 5-7 were administered aqueous extract of the aerial parts of C. dalzielii at the doses of 250, 500 and 750 mg/kg body weight respectively. All the rat groups were administered oral daily doses for 7 days. On the seventh day, the rats of the groups 3-7 were given a single oral dose of CCl_4 (1:1) in olive oil at 1.5 ml/kg of body weight 30 min after the last dose of extract/distilled water (Mohideen et al., 2003; Mohan et al., 2007). After 24 h of CCl₄ administration, rats were anesthetized with chloroform and blood was collected through cardiac puncture into a clean, dry centrifuge tubes. The serum was separated out and used for the determination of aspartate aminotransferase (AST), serum alanine aminotransferase (ALT) (Reitman and Frankel, 1957), alkaline phosphatase (ALP) (McComb and Bowers, 1972), total and conjugated bilirubin, total protein (Gornall et al., 1949), albumin (Lowry et al., 1957), urea (Marsh 1965), creatinine (Biod and Sirota, 1948) and serum electrolyte levels estimated using an automated ion selective electrode machine (Audicom electrolyte analyser). The livers and kidneys were immediately removed and fixed in Bouin's solution for histological studies.

Histopathological studies

The fixed tissues were dehydrated in an ascending series of alcohol, cleared in xylene, and embedded in paraffin wax melting at 60 °C. Serial sections (5µm thick) obtained by cutting the embedded tissue with microtome (Baravalle et al., 2006). They were afterwards stained with Mayer's haematoxylin and eosin dyes (H&E) and mounted on a light microscope (x 100) for histopathological examination. Livers were scored for hepatic injury via light microscopy with score 0 = no visible cell damage; score 1 =focal hepatocyte damage on less than 25% of the tissue; score 2 = focalhepatocyte damage on 25-50% of the tissue; score 3 = extensive but focal with hepatocyte lesion; score 4 = global hepatocyte necrosis (Dammag, 2015).

Statistical analysis

The results of the experiment were presented as mean \pm standard error of mean (S.E.M). Comparison in all the groups was made using oneway analysis of variance (ANOVA). Student's ttest was employed for comparing the means between groups. Differences were considered significant at p < 0.05.

RESULTS

Plant extract yield and preliminary phytochemical analysis

The percentage yield was 18.7% w/w. The phytochemical screening gave positive test result for saponins, flavonoids, alkaloids, sterols,

terpenes, glycosides and tannins. Phenolic constituents were not found in the tested extract.

Biochemical tests

The rats treated with CCl₄ produced marked elevation in the values of AST, ALT and ALP (Table 1) indicating hepatocellular damage. Serum enzyme pretreated with varying doses of the aqueous extract of the aerial parts of Caralluma *dalzielii*, produced a significant (p < 0.05) reduction of the serum enzyme levels at all dose levels when compared to the negative control CCl₄ group. However, at the highest dose (750 mg/kg), ALT was not significantly affected when compared to the negative control CCl_4 group (Table 1). Histopathological examination of liver sections of normal and silvmarin only control groups showed normal portal triad, liver parenchyma with central vein and radiating column of hepatocytes (Plates 1 and 2). Visible distortion in the liver architecture, hepatocyte necrosis, inflammatory cell infiltration and fatty degeneration with prominent congestion in the central vein (Plate 3) were evident in the photomicrograph of the liver tissues treated with CCl₄ only. The liver sections of the rats of groups 4-7 showed signs of protection as it was evident by mild (Plate 4) or absence of necrosis (Plates 5, 6 and 7) respectively. All groups show varying levels of protection or liver damage. The severity of liver injuries in all the treated groups were scored as presented in table 2.

In the serum electrolyte levels determination, the extract at 250 and 500 mg/kg significantly (p < 0.05) increased the levels of Na⁺ and Cl⁺ compared to the CCl₄ group. They were however similar to that of the normal control and the silymarin only control groups (Figure 1). Administration of CCl₄ to rats produced an increase in creatinine and reduction in total protein levels (Figure 2). Administration of the extract at 500 and 750 mg/kg to the rats produced creatinine levels that were comparable with the normal and silymarin control groups. They were however significantly (p < 0.05) lower than the CCl₄ control group. Total protein was significantly increased only at 250 mg/kg of the extract comparable with the normal control group. Urea levels in 250 and 500 mg/kg was significantly (p < 0.05) higher than that of the CCl₄ control

172 Ugwah-Oguejiofor et al.: Hepatoprotective Activity of the Aerial Parts of Caralluma dalzielii

group (Figure 2). Histology of the kidneys showed regular glomeruli with normal proximal and

ved convoluted tubules in all the treated groups and controls.

Treatment	AST (U/L)	ALT (U/L)	ALP (U/L)	T. B (mg/dl)	D. B (mg/dl)
Normal	$207.3 \pm 5.2*$	$117.0 \pm 5.6*$	$729.0 \pm 4.7*$	0.61 ± 0.06	0.29 ± 0.04
Silymarin	199.8 ±12.1*	$89.8 \pm 4.8^{*}$	$662.3 \pm 5.7*$	0.41 ± 0.01	0.19 ± 0.01
CCl_4	319.8 ± 6.6	471.3 ± 4.2	864.8 ± 0.1	0.62 ± 0.05	0.28 ± 0.05
Silymarin + CCl ₄	$234.0 \pm 10.3^*$	$196.8 \pm 21.5^{*}$	$695.5\pm0.1*$	0.42 ± 0.08	0.18 ± 0.03
$250 \text{ mg/kg} + \text{CCl}_4$	134.3 ± 4.6*	$147.8 \pm 19.7*$	$718.3\pm0.1*$	0.42 ± 0.02	0.23 ± 0.02
$500 \text{ mg/kg} + \text{CCl}_4$	276.8 ± 12.2*	$362.0 \pm 11.7*$	$788.8\pm0.1*$	0.62 ± 0.03	0.27 ± 0.03
$750 \text{ mg/kg} + \text{CCl}_4$	$231.2 \pm 14.0*$	429.3 ± 40.1	$712.0 \pm 0.1*$	0.71 ± 0.04	0.34 ± 0.04

Table 1. Effect of pre-treatment with aqueous extract of Caralluma dalzielii on CCl4-induced rat

Data presented as Mean \pm S.E.M. n=5; *p <0.05, significantly different from the CCl₄ group, T.B = total bilirubin, D.B = direct bilirubin.

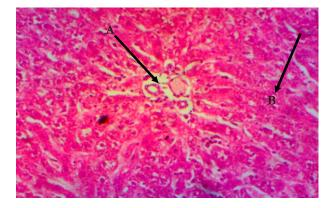

Plate 1: Photomicrograph of liver section of control rats showing normal portal triad, liver parenchyma with central vein (A) and radiating column of hepatocytes (B) (Haematoxylin and eosin x100)

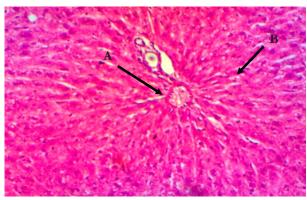

Plate 2: Photomicrograph of liver section of rats treated with silymarin positive control, showing normal portal triad, liver parenchyma with central vein (A) and radiating column of hepatocytes (B) (Haematoxylin and eosin x100)

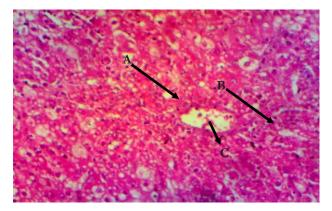

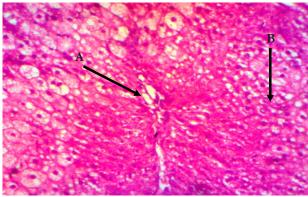

Plate 3: Photomicrograph of liver section of rats treated with carbon tetrachloride negative control, showing visible distortion in the liver architecture (A), hepatocyte necrosis, inflammatory cell infiltration and fatty degeneration (B) with prominent congestion in the central vein (C) (Haematoxylin and eosin x100)

Plate 4: Photomicrograph of liver section of rats treated with carbon tetrachloride (1.25 ml/kg) and silymarin 100 mg/kg, showing mild distortion in the liver architecture and congestion of the central vein (A), mild hepatocyte necrosis, inflammatory cell infiltration and fatty degeneration (B) (Haematoxylin and eosin x100)

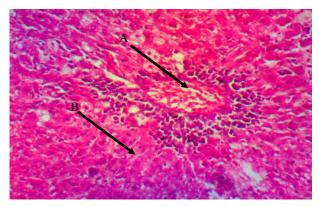

Plate 5: Photomicrograph of liver section of rats treated with carbon tetrachloride (1.25 ml/kg) and *Caralluma dalzielii* extract (250 mg/kg), showing normal portal triad with mild congestion around the central vein (A), fatty degeneration and absence of necrotic tissues (B) (Haematoxylin and eosin x100)

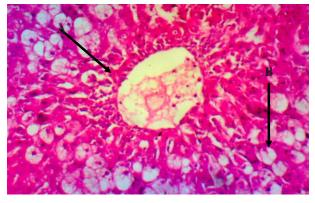

173

Plate 6: Photomicrograph of liver section of rats treated with carbon tetrachloride (1.25 ml/kg) and *Caralluma dalzielii* extract (500 mg/kg), showing normal portal triad with mild congestion around the central vein (A), prominent fatty degeneration and absence of necrotic tissues (B) (Haematoxylin and eosin x100)

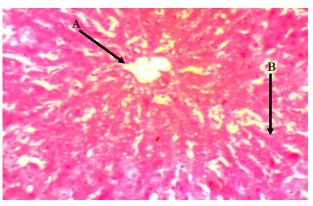

Plate 6: Photomicrograph of liver section of rats treated with carbon tetrachloride (1.25 ml/kg) and *Caralluma dalzielii* extract (750 mg/kg), showing normal portal triad with mild congestion around the central vein (A), absence of fatty degeneration and necrotic tissues (B) (Haematoxylin and eosin x100)

Table 2: Histological injury scores of liver tissues under different doses of AECD in CCl ₄ -treated rats
--

Group	Fatty degeneration	Architecture distortion	Congestion	Necrosis	Inflammation
Normal	0	0	0	0	0
Silymarin	0	0	0	0	0
CCl ₄	4	4	3	4	3
Silymarin + CCl ₄	2	1	2	1	1
$250 \text{ mg/kg} + \text{CCl}_4$	1	0	1	0	1
$500 \text{ mg/kg} + \text{CCl}_4$	2	0	1	0	1
$750 \text{ mg/kg} + \text{CCl}_4$	0	0	1	0	0

Livers were scored for hepatic injury via light microscopy with score 0 = no visible cell damage; score 1 = focal hepatocyte damage on less than 25 % of the tissue; score 2 = focal hepatocyte damage on 25-50 % of the tissue; score 3 = extensive but focal with hepatocyte lesion; score 4 = global hepatocyte necrosis, AECD = aqueous extract of the aerial parts of *Caralluma dalzielii*

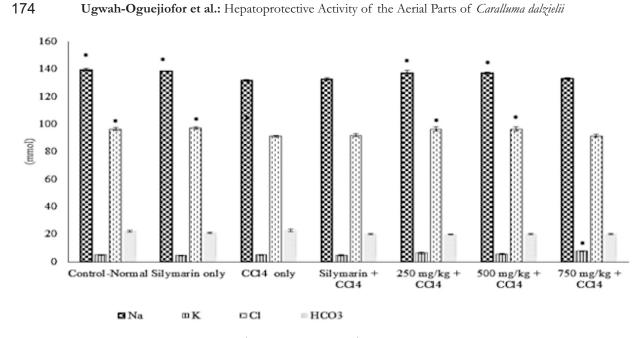

Data presented as Mean \pm S.E.M. Na⁺= Sodium ion, K⁺= Potassium ion, Cl⁼ Chloride ion, HCO₃⁺ = Bicarbonate ion; n= 5 *p <0.05, significantly different from the CCl₄ group

Figure 1: Effect of Caralluma dalzielii on serum electrolyte

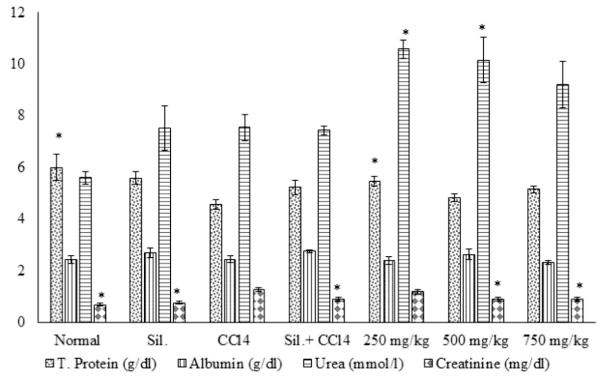

Data presented as Mean \pm S.E.M. Sil. =Silymarin, CCl₄= Carbon tetrachloride, T. protein= Total protein; n=5; *p <0.05, significantly different from the CCl₄ group

Figure 2: Effect of Caralluma dalzielii on kidney function parameters

DISCUSSION

The aqueous extract of the aerial parts of C. dalzielii administered prophylactically exhibited significant protection against CCl₄-induced liver toxicity as shown in the result by the reduction in the CCl₄-mediated rise in serum transaminases and ALP. Liver injury induced by CCl₄ is usually employed as a model for testing hepatoprotective drugs (Slater and Greenbaum, 1965). CCl₄induced hepatotoxicity is believed to involve two phases. In the initial phase, the metabolism of CCl₄ by cytochrome P450 to the trichloromethyl radicals occurs (Kaplowitz, 2000; Bissell et al., 2001). These free radicals bind to lipoprotein and leads to peroxidation of lipids of the endoplasmic reticulum which causes changes in the physical and chemical properties of cellular membranes (Pradeep et al., 2009), thus effecting their fluidity and permeability for ion exchange, resulting in leakage of enzymes in blood and eventually resulting in swelling, cytolysis, and cell death (Basu 2003; Manibusan et al., 2007). The second phase involves the activation of Kupffer cells, which is followed by the production of proinflammatory mediators (Dammag, 2015). CCl₄ effect is generally detected after 24 h of its administration. Hence the withdrawal of the blood for biochemical parameters should be carried out only after 24 h of CCl₄-induction (Sureshkumar and Mishra, 2006).

AST, ALT and ALP are liver enzyme markers that are commonly used to assess liver injury (Kozer et al., 2003). The rise in serum levels of these enzymes has been attributed to the damaged structural integrity of the liver, because they are in the cytoplasmic area and released into circulation after cellular damages (Sallie et al., 1991; Jadeja et al., 2011). The elevated activities of these enzymes are indicative of cellular leakage and loss of the functional integrity of the cell membranes in liver which is always associated with necrosis of the liver cells (Naik and Panda, 2008). In our study, the rise in AST, ALT and ALP levels in the serum observed after oral administration of CCl4 was significantly reduced by pre-treatment with our extract at all dose levels. This result complied with previous reports that serum levels of transaminases return to normal due to stabilization of plasma membrane as well as repair

of hepatic tissue damages caused by CCl₄ (Aniya et al., 2005). Again, reduced total protein content is a useful index of severity of hepatocellular damage (Sureshkumar and Mishra, 2007). Administration of CCl₄ results in the reduction of serum total protein (Bishayee et al., 1995). In our study, our extract at the lowest dose significantly increased the total protein levels caused by the administration of CCl₄. Histopathological study showed extensive fatty degeneration, architecture distortion, congestion, necrosis and inflammation which was induced by oral administration of single dose of CCl₄ (Karakus et al., 2011). However, our extract and silvmarin protected the livers. Their histological appearances were similar to that of the control groups. Tissue damage and necrosis were of less extent in these groups than the CCl₄ group.

The kidney plays an important role in maintaining homeostasis of the body by reabsorbing important material and evacuating waste yields. Serum creatinine is commonly used as a measure of kidney function (Rincón et al., 1999). Increase in the level of creatinine in the blood is an indicator of kidney damage (Rahmat et al., 2014). In this study, administration of CCl₄ produced a significant increase in creatinine levels. The increase is indicative of cellular leakage and loss of functional integrity of cell membrane in renal tissue (Al-Duais et al., 2012). Pre-treatment with our extract significantly decreased the serum creatinine level to near normal compared to CCl₄-induced rats. This also suggests that the extract may contain constituents that are responsible for enhancing renal function. Histopathological examination of the kidneys did not produce obvious change in the architecture of both the control and the extract-treated kidneys. This is because the assault was within 24 h period.

Silymarin is used in the treatment of liver diseases (Wong *et al.*, 2012). It acts by enhancing hepatic glutathione and may contribute to the antioxidant defence of the liver (Vargas-Mendoza *et al.*, 2014). It has also been shown that silymarin increases protein synthesis in hepatocytes by stimulating RNA polymerase I activity (Vargas-Mendoza *et al.*, 2014). In the present study, silymarin caused a significant decrease in serum liver enzymes

176 Ugwah-Oguejiofor et al.: Hepatoprotective Activity of the Aerial Parts of Caralluma dalzielii

activity induced by CCl_4 in rats. These results are consistent with previous reports (Mohan *et al.*, 2007). The overall histopathological findings correlate well with the biochemical estimations and suggested that *C. dalzielii* may be effective against CCl_4 -induced toxicity in liver.

The preliminary phytochemical studies indicated the presence of saponins, flavonoids, alkaloids, sterols, terpenes, glycosides and tannins in the aqueous extract of the aerial parts of *C. dalzielii*. Since flavonoids have hepatoprotective activity (Svobodová *et al.*, 2007; Vargas-Mendoza *et al.*, 2014), it may be speculated that these constituents of *C. dalzielii* may be responsible for the observed protective effects. However, the role of other constituents cannot be ruled out.

CONCLUSION

In conclusion, the aqueous extract of *C. dalzielii* contains saponins, flavonoids, alkaloids, sterols, terpenes, glycosides and tannins as phytochemical constituents and possess hepatoprotective activity against carbon tetrachloride (CCl_4) -induced liver damage. This activity of the extract may be due to the presence of flavonoids and other phytochemical constituents present in the plant.

ACKNOWLEDGEMENT

The authors wish to thank Mr. Ayo and Dr. Umar Mohammed for their assistance with the histopathological examinations. All the laboratory staff of Department of Pharmacology and Toxicology, UDUS are highly appreciated for their kind assistance.

REFERENCES

- Al-Duais, M.A., Al-Awthan, Y.S., Al-Mashad, A. and Shamsan, M.A. 2012. Prevention of carbon tetrachloride (CCl4)-induced liver damage in guinea pigs by *Cyphostemma digitatum. J. Life Sci.* 6(2):137-143
- Aniya, Y., Koyama, T., Miyagi, C., Miyahira, M., Inomata, C., Kinoshita, S. and Ichiba, T. 2005. Free radical scavenging and hepatoprotective actions of the medicinal herb, *Crassocephalum crepidioides* from the Okinawa Islands. *Biol. Pharm. Bull.* 28(1):19-23.
- Bairwa, N. K., Sethiya, N. K. and Mishra, S. H.

2010. Protective effect of stem bark of *Ceiba pentandra* Linn. against paracetamolinduced hepatotoxicity in rats. *Pharmacog. Res.* 2(1): 26.

- Baravalle, C., Salvetti, N. R., Mira, G. A., Pezzone, N. and Orteaga, H. H. 2006. Microscopic characterization of follicular structures in Leotrozole-induced Polycystic ovarian syndrome in the rat. *Arch. Med. Res.* 37: 830-839.
- Basu, S. 2003. Carbon tetrachloride-induced lipid peroxidation: eicosanoid formation and their regulation by antioxidant nutrients. *Toxicol.* 189(1):113-127.
- Bera, T., Chatterjee, K., Jana, K., Ali, K., De, D., Maiti, S. and Ghosh, D. 2012. Antihepatotoxic effect of" Livshis," a polyherbal formulation against carbon tetrachloride-induced hepatotoxicity in male albino rat. J. Nat. Pharm. 3(1):17-17.
- Bhawna, S. and Kumar, S. U. (2009). Hepatoprotective activity of some indigenous plants. *Int. J. Pharm. Tech. Res.* 4:1330-1334.
- Biod, T. and Sirota, B. 1948. In: Watson A. *et al.*, (Eds), Practical Biochemistry, 4th ed. Prentice-Hall of India Private Ltd., New Delhi, India 142-145pp
- Bishayee, A., Sarkar, A. and Chatterjee, M. 1995. Hepatoprotective activity of carrot (*Daucus carota* L.) against carbon tetrachloride intoxication in mouse liver. J. *Ethnopharmacol.* 47(2):69-74
- Bissell, D. M., Gores, G. J., Laskin, D. L. and Hoofnagle, J. H. 2001. Drug-induced liver injury: Mechanisms and test systems. *Hepatol.* 33(4):1009-1013.
- Burkill, H. M. 1985. The useful plants of west tropical Africa, ed 2. Vol. 1: families AD. Kew, Royal Botanic Gardens
- Dammag, M. A. 2015. Assessment of hepatoprotective activity of *Caralluma cicatricose* against CCl₄-induced liver damage in rabbits. *J. drug disc. Ther.* 3(34).
- De Leo, M., De Tommasi, N., Sanogo, R., Autore, G., Marzocco, S., Pizza, C., Morelli, I. and Braca, A. 2005. New pregnane glycosides from *Caralluma dalzielii*. *Steroids* 70(9):573-585.
- Garcea, G., Ong, S. L. and Maddern, G. J.(2009. Predicting liver failure following major

hepatectomy. *Digest. Liver Dis.* 41: 798–806.

- Gornall, A. G., Bardawill, C. J. and David, M. M. 1949. Determination of serum proteins by means of the biuret reaction. *J. boil. Chem.* 177(2):751-766.
- Harbone, J. B. 1993. Phytochemical methods. Chapman and Hall, London. 68p.
- Inngjerdingen, K., Nergård, C. S., Diallo, D., Mounkoro, P. P. and Paulsen, B. S. 2004. An ethnopharmacological survey of plants used for wound healing in Dogonland, Mali, West Africa. J. Ethnopharmacol. 92(2):233-244
- Jadeja, R. N., Thounaojam, M. C., Ansarullah, Jadav, S. V., Patel, M. D., Patel, D. K., Salunke, S. P., Padate, G. S., Devkar, R. V. and Ramachandran, A. V. 2011. Toxicological evaluation and hepatoprotective potential of *Clerodendron* glandulosum Coleb leaf extract. Human exp. Toxicol. 30(1): 63-70.
- Kaplowitz, N. 2000. Mechanisms of liver cell injury. J. hepatol. 32: 39-47.
- Karakus, E., Karadeniz, A., Simsek, N., Can, I., Kara, A., Yildirim, S., Kalkan, Y. and Kisa, F. 2011. Protective effect of *Panax ginseng* against serum biochemical changes and apoptosis in liver of rats treated with carbon tetrachloride (CCl₄). *J. hazardous mat.*195:208-213.
- Kozer, E., Evans, S., Barr, J., Greenberg, R., Soriano, I., Bulkowstein, M., Petrov, I., Chen-Levi, Z., Barzilay, B. and Berkovitch, M. 2003. Glutathione, glutathione-dependent enzymes and antioxidant status in erythrocytes from children treated with high-dose paracetamol. Br. J. Clin. Pharmacol. 55(3): 234-240.
- Ladep, N. G. and Taylor-Robinson, S. D. 2007. Management of liver disease in Nigeria. *Clin. Med.* 7(5): 439-441.
- Li, J., Yan, H. T., Che, J. X., Bai, S. R., Qiu, Q. M., Ren, L., Pan, F., Sun, X. Q., Tian, F. Z., Li, D. X. and Tang, L. J. 2013. Effects of neurolytic celiac plexus block on liver regeneration in rats with partial hepatectomy. PLoS One 8: e73101.
- Lowry, O. H., Rosebrough, N. J., Farr, L. and Randall, R. J. 1957. Protein measurement

with Folin phenol reagent. J. Biol. Chem. 193: 265.

- Manibusan, M. K., Odin, M. and Eastmond, D. A. 2007. Postulated carbon tetrachloride mode of action: a review. *J. Environmental Sci. Health Part C.* 25(3):185-209.
- Marsh, W. H. 1965. Automated and manual direct methods for the determination of blood urea. *Clin. Chem.* 2: 624-625
- McComb, R. B. and Bowers, G. N. 1972. Study of optimum buffer conditions for measuring alkaline phosphatase activity in human serum. *Clin. Chem.* 18(2):97-104.
- Mohan, G. K., Pallavi, E., Kumar, R., Ramesh, M., Venkatesh, S. 2007. Hepatoprotective activity of *Ficus carica* Linn leaf extract against carbon tetrachloride-induced hepatotoxicity in rats. *DARU J. Pharm. Sci.* 15(3):162-166.
- Mohideen, S., Ilavarasan, R., Sasikala, E. and ThirumalaiKumaran, R. 2003. Hepatoprotective activity of *Nigella sativa* Linn. *Indian J. Pharm. Sci.* 65(5):550-551.
- Naik, S. R. and Panda, V. S. 2008. Hepatoprotective effect of Ginkgoselect Phytosome® in rifampicin induced liver injury in rats: Evidence of antioxidant activity. *Fitoterapia* 79(6): 439-445.
- National Institutes of Health 1985. Guide for the care and use of laboratory animals.
- Nwokediuko, S. C. andIjeoma, U. 2009. Seroprevalence of antibody to HDV in Nigerians with hepatitis B virus-related liver diseases. *Nig. J. Clin. Pract.* 12(4).
- Oyama, M., Iliya, I., Tanaka, T. and Iinuma, M. 2007. Five new steroidal glycosides from *Caralluma dalzielii*. *Helv. Chim. Acta* 90(1):63-71.
- Plowes, D. C. H. 2008. The Stapeliads of Senegal. Catcus world. 26:151-158
- Pradeep, H. A., Khan, S., Ravikumar, K., Ahmed, M. F., Rao, M. S., Kiranmai, M., Reddy, D. S., Ahamed, S. R. and Ibrahim, M. 2009. Hepatoprotective evaluation of *Anogeissus latifolia*: In vitro and in vivo studies. *World J. Gastroenterol.* 15(38):4816.
- Rahmat, A. A., Dar, F. A. and Choudhary, I. M. (2014). Protection of CCl₄-induced liver and kidney damage by phenolic compounds in leaf extracts of *Cnestis ferruginea* (de Candolle). Pharmacog. Res.

6(1):19.

- Reitman, S. and Frankel, S. 1957. A colorimetric method for the determination of serum glutamic oxalacetic and glutamic pyruvic transaminases. *Amer. J. Clin. Pathol.* 28(1): 56-63.
- Rincón, A. R., Covarrubias, A., Pedraza-Chaverrí, J., Poo, J. L., Armendáriz-Borunda, J. and Panduro, A. 1999. Differential effect of CCl₄ on renal function in cirrhotic and non-cirrhotic rats. *Exp. Toxicol. Pathol.* 51(3):199-205.
- Sallie, R., Michael Tredger, J. and Williams, R. 1991. Drugs and the liver Part 1: Testing liver function. *Biopharma drug disposition*. 12(4): 251-259.
- Sharma, B. and Kumar, S. U. 2010. Hepatoprotective activity of some indigenous plants. Int. J. Pharm. Tech. Res. 2(1): 568-572.
- Shittu, O. K., Lawal, B., Haruna, G. M., Berinyuy, E. B., Yusuf, A. A. and Ibrahim, A. M. 2015. Hepato-curative effects of methanol extract from Nigeria bee propolis in carbon tetrachloride (CCL₄) Intoxicated rat. *Eur. J. Biotechnol. Biosci.* 3:12-16.
- Slater, T. F. and Greenbaum, A. L. 1965. Changes in lysosomal enzymes in acute experimental liver injury. *Biochem. J.* 96(2): 484.
- Su, F., Ma, Z. Z., Li, W. J., Zhang, D. K., Li, D. D., Zhang, Z., Liu, F., Xie, G. Q. 2017. Hepatoprotective effect of Fufang-Huanglu oral liquid on αnaphthylisothiocyanate-induced hepatitis jaundice in mice. *Trop. J. Pharm.Res.*16 (2):343-348.
- Sureshkumar, S. V. and Mishra, S. H. 2006. Hepatoprotective effect of extracts from

Pergularia daemia Forsk. J. Ethnopharmacol. 107(2):164-168.

- Sureshkumar, S. V. and Mishra, S. H. 2007. PHCOG MAG. Research Article Hepatoprotective activity of extracts from *Pergularia daemia* Forsk against carbon tetrachloride-induced toxicity in rats. *Phcog. Mag.* 3(11):187.
- Svobodová, A., Zdařilová, A., Walterová, D. and Vostálová, J. 2007. Flavonolignans from *Silybum marianum* moderate UVA-induced oxidative damage to HaCaT keratinocytes. *J. dermatol. Sci.* 48(3):213-224.
- Trease, G. E. and Evans, W. C. 1987. A Text Book of Pharmacognosy. ELSB Baillere Tindal, Oxford, UK.
- Ugwah-Oguejiofor, C. J., Abubakar, K., Ugwah, M. O., Njan, A. A. 2013. Evaluation of the antinociceptive and anti-inflammatory effect of *Caralluma dalzielii*. J. *Ethnopharmacol*. 150(3): 967-972.
- Vargas-Mendoza, N., Madrigal-Santillán, E., Morales-González,Á., Esquivel-Soto, J., Esquivel-Chirino, C., González-Rubio, M. G. L., Gayosso-de-Lucio, J. A. and Morales-González, J. A. 2014. Hepatoprotective effect of silymarin. *World J. hepatol.* 6(3):144.
- Wang, F. S., Fan, J. G., Zhang, Z., Gao, B. and Wang, H. Y. 2014. The global burden of liver disease: the major impact of China. *Hepatol.* 60(6): 2099-2108.
- Wong, W. L., Abdulla, M. A., Chua, K. H., Kuppusamy, U. R., Tan, Y. S. and Sabaratnam, V. 2012. Hepatoprotective effects of *Panus giganteus* (Berk.) corner against thioacetamide- (TAA) induced liver injury in rats. Evidence-Based Complement Alternat. Med. 2012.