

PRINT ISSN 1119-8362

Full-text Available Online at Electronic ISSN 1119-8362 <u>https://www.ajol.info/index.php/jasem</u> http://www.bioline.org.br/ja

Effects of *Phoenix dactylifera* Tree Fruit Extract on Cadmium Induced Renal Damage in Adult Wistar Rats

***EHIMIGBAI, ROA; NWOSU, F**

Department of Anatomy, University of Benin, Benin City, Edo State, Nigeria *Corresponding Author Email:agbonluai.ehimigbai@uniben.edu Other Authors Email: chinonsonwosu621@yahoo.com

ABSTRACT: The objective of the study is to investigate the ameliorative potential of date palm tree (*Phoenix* dactylifera) fruit on cadmium induced kidneydamage in adult Wistar Rat using standard technique. Thirty (30) adult Wistar rats were divided into six groups of five rats per group. Group A (control); Group B (0.1ml/kg body weight of cadmium); Group C (200mg/kg body weight of Phoenix dactylifera); Group D (600mg/kg body weight of Phaoenix dactylifera); Group E (0.1ml/kg body weight of cadmium and 200mg/kg body weight of Phoenix dactylifera); Group F (0.1ml/kg body weight of cadmium and 600mg/kg body weight of Phoenix dactylifera). Treatments were administered once daily for 30 days. After day 30, biochemical and histopathological studies were conducted to appraise oxidative stress and renal toxicity. Serum levels of creatinine, urea, catalase (CAT) and superoxide dismutase (SOD) were quantified. Animals treated alone with cadmium (Group B), showed significant (P<0.05) increase in serum urea, serum creatinine and CAT, SOD levels statistically. Treatment of rats with Phoenix dactyliferaalongside cadmium (Group E and F) showed significant (P < 0.05) improvement in renal function and restoration of biochemical parameters mentioned earlier. Histopathological findings confirm these conservations. Therefore, the administration of aqueous extract of Phoenix dactylifera has protective effect on cadmium-induced renal toxicity and oxidative stress in wistar rats which can be attributed to Phoenix dactylifera antioxidant activity.

DOI: https://dx.doi.org/10.4314/jasem.v26i5.12

Open Access Article: (https://pkp.sfu.ca/ojs/) This an open access article distributed under the Creative Commons Attribution License (CCL), which permits unrestricted use, distribution, and reproduction in any medium, provided the original work is properly cited.

Impact factor: http://sjifactor.com/passport.php?id=21082

Google Analytics: https://www.ajol.info/stats/bdf07303d34706088ffffbc8a92c9c1491b12470

Copyright: © 2022 Ehimigbai and Nwosu

Dates: Received: 22 February 2022; Revised: 13 April 2022; Accepted: 11 May 2022

Keywords: Phoenix dactylifera, Wister rat, Urea, Kidney; Catalase

The liver is the target organ for cadmium during acute intoxication, while kidney becomes the target organ when chronic cadmium intoxication arises (Brzoska et al., 2003; Casalino et al., 2002).Cadmium is very toxic and is an essential pollutant in soil, water and food (Jarup et al., 1998). It is mainly used in the industry for coating steel, glass and plastics (Tsalev and Zaparianov, 1993).

The chronic cadmium exposure in human appears to result in nephrotoxicity, pulmonary emphysema, liver dysfunction (Berglund et al., 2000; Goyer and Cheria, 1995; Rikans and Yamano, 2000; Shaikh et al., 1999).Date palm tree (Phoenix dactylifera L.) is an important crop, which is cultivated in many countries extending from North Africa to the Middle East (Allaith, 2008). Dates palm are chemically composed of sugars (81-88%, mostly fructose, glucose, and sucrose), dietary fiber ($\sim 5-8.5\%$) and a small amount of protein, ash, and high quantities of phenols (Elleuch et al., 2008). It is also scientifically proved to possess immunomodulatory, vascular protective, and sex hormone modulator effects. (Chaira et al; 2009, Rahmani et al; 2014, Wittenborg et al; 1998). In vitro antioxidant activity of the date fruit is demonstrated in many studies based on its phenolic compounds with potent free radical scavenging activity. (Vayalil, 2002, Pagliano et al., 2004). The date palm fruit has been used in remedies for the treatment of infectious diseases and cancer (Puri et al., 2007).

The objective of the study is to investigate the ameliorative potential of date palm tree (Phoenix dactylifera) fruit on cadmium induced kidney damage in adult Wistar rat using standard technique.

MATERIALS AND METHODS

The fruits date palm (*phoenix dactylifera*) was procured from the village market in Ikhin town in Owan East local Government Area of Edo state. The fruit, date palm (*phoenix dactylifera*) was placed in an open place but away from direct sunshine for two (2) weeks, so that it will air dry. It was matched by mortar, pestle and macerated into a chromatographic jar separately for 24hrs with distil water. Whitman paper was used to separate the filtrate from the residue. The filtrate was concentrated to a paste level using water bath at 100° C and was preserved in a sample bottle inside a refrigerator (-4°C) until needed.

Thirty (30) adult wistar rats weighing between 200-260g were used for this study. The rats were purchased and bred in the animal house of the Department of Anatomy, University of Benin, Benin City, Edo State. The rats were allowed to acclimatize for two weeks, they were fed with growers mash Topfeeds feed manufactured by Bendel Feed Flours Mill Ltd. Plc. The animals were exposed to natural room temperature and lighting conditions and were handled according to standard protocols for the use of laboratory animals (National Institute of Health Guide for care and Use of Laboratory Animals).

Experimental design: The rats were randomly selected and distributed evenly into six groups A,B,C,D,E,and F with five rats per group. Each group was kept in a separate cage.

Table 1: Showing the various groups of experimental animals and their dosage of date palm (*phoenix dactylifera*) extract and cadmium.

GROUPS	DOSAGE					
CONTROL	Normal diet and distilled water					
В	0.1ml/kg of Cadmium only					
С	200mg/kg of Date palm only (Imo et al					
	2018)(low dose)					
D	600mg/kg of Date palm only (high dose)					
E	0.1ml/kg of Cadmium + low dose of date pair					
	200mg/kg					
F	0.1ml/kg of Cadmium + high dose of date palm					
	600mg/kg					

Daily administration of date palm and cadmium were given through an orogastric tube for 30days. At the end of the experimental period (at day 30) the animals were grossly observed for general characteristics. The rats in each group were re-weighed to determine their final weight using a top loader weighing balance, and it was observed that the food consumption of the control group increased significantly throughout the study period. Similarly, an increase in body weight was also observed in the control group. The food consumption of the experimental rats (group B) decreased during the treatment with cadmium. This reduction was accompanied by a significant decrease in body weight. A midline incision was made through the anterior abdominal wall of the rats under mild anesthesia using chloroform. The kidney were excised, fixed in formalin in readiness for routine histological procedure and weighed using the high precision weighing balance. The tissues were dehydrated in ascending grades of alcohol (ethanol), cleared in xylene and embedded in paraffin wax. The deparaffinized sections were stained routinely with hematoxylin and eosin. The slides were then examined under light microscope for pathological lesions. Photomicrographs were taken at x100 and x400 magnifications using a photomicroscope (LEICA microscope DM, 350; with DIGITAL CAMERA).

Superoxide dismutase (SOD) activity was determined by the method of Nishikimi *et al.*, 1972

The activity of catalase (CAT) was assayed by the method of Aebi (1984), creatinine was determined according to Henry *et al.* (1974).Urea was determined according to Tietz (1995).

Data was reported as means \pm SEM. The statistical analysiswas performed using the Graph-pad prism statistical software version 5.0. Unpaired Student t-test was used to compare the dependent variable against the independent variable. The level of significance was set at P <0.05.

RESULTS AND DISCUSSION

The mean values of serum urea, creatinine, SOD and CAT concentration following the administration of cadmium and date palm extract on Wistar rats is presented in Table 1. Cadmium is one of the pollutants on the earth. Casalino *et al.* (2002) demonstrated that SOD activity is strongly inhibited by cadmium, probably by interacting with metal moieties of SOD (Cu, Zn, or Mn) and thus reducing its activity. It is indicated that cadmium -induced elevation in lipid peroxidation is not only due to the inhibition of the activity of the superoxide dismutase (SOD) but also due to the direct action of Cd2+ on the peroxidation reaction (Hussain *et al.*, 1987).

Their results is in accordance with our study where we discovered that cadmium causes significant decrease in the level of SOD and CAT as depicted in group B biochemical results when compared with control group A.

In another study, Al -Qarawi *et al* 2008 discovered that antioxidant components in the date (e.g. melatonin, vitamin E and ascorbic acid) were suggested to be the basis of the nephro protection.

date paim extract on wistar rats.							
Group A	Group	Group	Group	Group	Group		
(Control)	В	С	D	E	F		
27.60 ±	$74.40~\pm$	$32.80 \pm$	$33.20 \pm$	$33.20 \pm$	$38.40 \pm$		
1.60	0.54*	0.36	0.32	0.36	0.75*		
$0.40 \pm$	2.48 \pm	$0.56 \pm$	$0.60 \pm$	$0.63 \pm$	$1.04 \pm$		
0.09	0.16*	0.08	0.09	0.06	0.08*		
$10.12 \pm$	$88.65~\pm$	$14.01~\pm$	$11.89~\pm$	15.	$18.21\pm$		
1.43	0.30	0.79	0.65	51±0.04	0.10		
$24.42 \pm$	61.11±	$17.52\pm$	14.20	$17.22 \pm$	19.41±		
1.40	0.61*	0.75	±0.42	0.05	0.93		
	$\begin{array}{c} \mbox{Group A} \\ \mbox{(Control)} \\ \mbox{27.60} \ \pm \\ \mbox{1.60} \\ \mbox{0.40} \ \pm \\ \mbox{0.09} \\ \mbox{10.12} \ \pm \\ \mbox{1.43} \\ \mbox{24.42\pm} \end{array}$	$\begin{array}{c cccc} Group A & Group \\ (Control) & B \\ \hline 27.60 \pm 74.40 \pm \\ 1.60 & 0.54* \\ 0.40 \pm 2.48 \pm \\ 0.09 & 0.16* \\ 10.12 \pm 88.65 \pm \\ 1.43 & 0.30 \\ 24.42\pm & 61.11\pm \\ 1.40 & 0.61* \\ \end{array}$	$\begin{array}{c ccccccccccccccccccccccccccccccccccc$	$\begin{array}{c ccccccccccccccccccccccccccccccccccc$	$\begin{array}{c ccccccccccccccccccccccccccccccccccc$		

Table 2: Showing the mean values of serum urea, creatinine, SOD and CAT concentration following the administration of cadmium and

*P < 0.05 indicates significant difference when other groups are compared with group A (control).

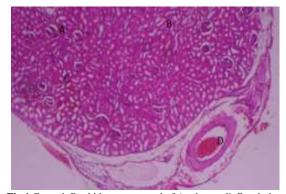

Fig.1 Control: Rat kidney composed of A, glomeruli, B, tubules, C, interstitial space and D, artery (H&E x 40)

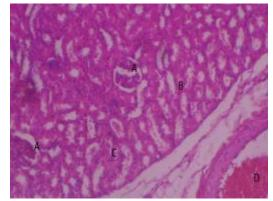

Fig. 2 Control: Rat kidney composed of A, glomeruli, B, tubules, C, interstitial space and D, artery (H&E x 100)

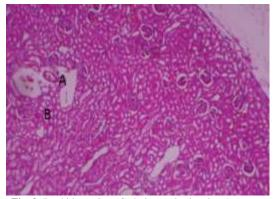

Fig. 3: Rat kidney given Cadmium only showing A, severe vascular stenosis and obstruction and B, focal tubular necrosis (H&E x 40)

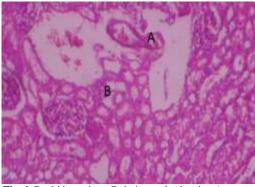

Fig. 4: Rat kidney given Cadmium only showing A, severe vascular stenosis and obstruction and B, focal tubular necrosis (H&E x 100)

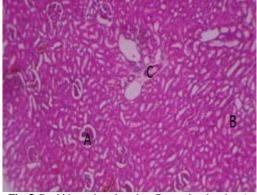

Fig. 5: Rat kidney given low dose Date palm showing A, glomeruli, B,tubules and C, normal vessel (H&E x 40)

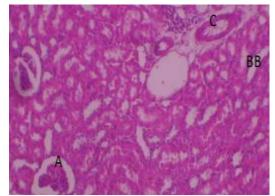

Fig.6: Rat kidney given low dose Date palm showing A, glomeruli B, tubulesC, normal vessel (H&E x 100)

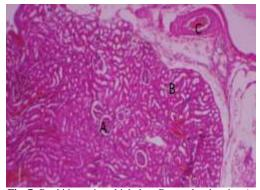

Fig. 7: Rat kidney given high dose Date palm showing A, glomeruli B, tubules and C, normal vessel (H&E x 40)

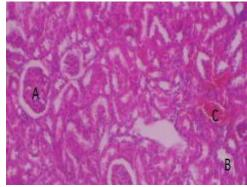

Fig. 8: Rat kidney given high dose Date palm showing A, glomeruli B, tubules and C, normal vessel (H&E x 100)

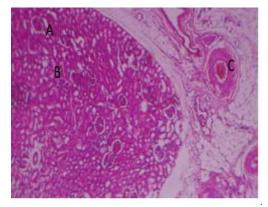

Fig. 9: Rat kidney given Cadmium plus low dose Date palm showing A, normal glomeruli, B, tubules and C, vascular architecture (H&E x 40)

Furthermore, Pujari *et al.*, 2011 evaluated the neuroprotective effect of *P. dactylifera* against bilateral common carotid artery occlusion, they discovered that rats pretreated with methanolic extract of *P. dactylifera* fruits at a dose of 30, 100 and 300 mg/kg for 15 consecutive days showed high level of recovery from all depletion induced by ischemia in GSH levels and SOD and CAT activities at a dose of 100 and 300 mg/kg, while no significant changes were recorded at the low dose 30 mg/kg (Pujari *et al.*, 2011). This observations support our biochemical

results in groups A, C, D, E and F where we discovered that there were significant elevation in serum value of SOD and CAT. Our result therefore revealed the antioxidant potential of *phoenix dactylifera* in ameliorating cadmium damaged effect in the renal tissue biochemically.

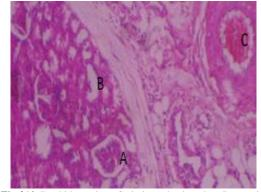

Fig. `10: Rat kidney given Cadmium plus low dose Date palm showing A, normal glomeruli, B, tubules and C, vascular architecture (H&E x 100)

Cadmium also affects the renal function when exposed to the environment (Templeton and Liu, 2010).The serum levels of creatinine and urea were significantly increased after cadmium administration (group B) when compared to control group, indicating the impairment in the kidney function. Similar observation was obtained by Ashraf *et al.*, 2007. They stated that impaired glomerular filtration in their cadmium study may occurs due to increases in serum urea and creatinine, thereby leading to renal toxicity.

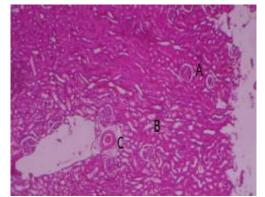

Fig.11: Rat kidney given Cadmium plus high dose Date Palm showing A, normal glomeruli, B, tubules and C, blood vessel (H&E x 40)

Also, serum level of creatinine and urea were significantly in the normal range in the groups that were given high dose of date palm only (group D), low dose of date palm only (group C), high dose of date palm plus cadmium (group E), low dose of date palm plus cadmium (group F) when compared to control group (group A).

Effects of Phoenix dactylifera Tree Fruit Extract on Cadmium.....

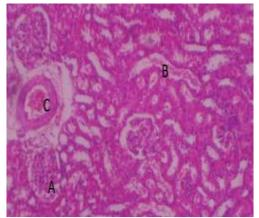

Fig.12: Rat kidney given Cadmium plus high dose Date Palm showing A, normal glomeruli, B, tubules and C, blood vessel (H&E x 100)

These results are in accordance with previous studies done by Marah, 2015 and El Arem et al., 2014. Marah 2015 examined the effect of lead acetate exposure on serum concentration of creatinine and urea in rats. They concluded that date palm has the potential to counteract the toxic effect of lead acetate associated with improvement of renal histology and serum concentration of creatinine and urea. El Arem et al., 2014 stated that date palm play key role to maintain level of blood normal urea and creatinine.Histologically, the photomicrograph of the experimental group (B) given cadmium only showed altered kidney architecture i.e. the renal corpuscles were highly affected (there was dilatation and swelling of the glomerular capillaries) accompanied with narrowing of the urinary spaces (focal tubular necrosis) and severe vascular stenosis when compared to the control group. The result is supported by previous work done by Jonah et al. They concluded that chronic accumulation of cadmium in blood may affect the kidney and causes renal injury. (Jonah and Bhattacharyya, 1998; Oner et al 1996).

Furthermore, histological results in group A,C,D,E and F (figure 1,2,5,6,7,8,9,10,11, and 12)in our study, are in accordance with previous studies done by Saafi-Ben et al., 2012. They investigated the antioxidant activity of date palm on dimethoate induced renal damage and they revealed that date palm extract and vitamin C significantly reduced lipid peroxidation, restored the antioxidant defense enzymes in the renal tissue, and improved the histopathology changes. They therefore concluded that date palm fruit may be helpful for the prevention of oxidative stress-induced renal toxicity. Also, Al -Qarawi et al., 2008 investigated the effect of extract of the flesh of Phoenix dactylifera genticin induced on nephrotoxicity in rats. They noticed that the Phoenix dactylifera flesh were effective in reducing the

increases in plasma creatinine and urea concentrations that was induced by gentamicin and also ameliorating the proximal tubular damage of the kidney.

Conclusion: It can be concluded that *Phoenix dactylifera* fruitextract was able *to* ameliorate the structural damage caused by cadmium on the renal tissue of an adult Wistar rat.

REFERENCES

- Aebi, H (1984). Catalase in vitro. Meth. Enzymolog. 105: 121-126.
- Al-Qarawi A; Abdel-Rahman H; Mousa H; Ali B; El-Mougy S(2008). Nephroprotective action of Phoenix dactylifera in gentamicin-induced nephrotoxicity. *Pharm. Biol.* 46: 227-230.
- Allaith AA (2008). Antioxidant activity of Bahraini date palm (Phoenix dactylifera L.) fruit of various cultivars. *Int J Food Sci Technol.* 43:1033–1040.
- Ashraf M. Abdel-Moneim and Kamar M. Said (2007). Acute Effect of Cadmium Treatment on the Kidney of Rats: Biochemical and Ultrastructural Studies. *Pak. J. Biol Sci. 10: 3497-3506.*
- Berglund, M; Akesson, A; Bjellerup, P; Vahter, A (2000). Metal-bone interaction. *Toxicol Lett*. 113:219–225.
- Brzóska, MM; Kamiński, M; Supernak-Bobko; D, Zwierz, K; Moniuszko-Jakoniuk, J (2003). Changes in the structure and function of the kidney of rats chronically exposed to cadmium. I. Biochemical and histopathological studies. *Arch Toxicol*. 77:344–352
- Casalino, E; Calzaretti, G; Sblano, C; Landriscina, C (2002). Molecular inhibitory mechanisms of antioxidant enzymes in rat liver and kidney by cadmium. *Toxicology*. 179:37–50
- Chaira, N; Smaali, MI; Martinez-Tomé; M, Mrabet, A; Murcia, MA; Ferchichi, A(2009) Simple phenolic composition, flavonoid contents and antioxidant capacities in water-methanol extracts of Tunisian common date cultivars (*Phoenix dactylifera* L.) Int J Food Sci. Nutr. 60 (Suppl 7):316–29.
- Imo, C; Nwokwu, CDU; Mamma, E; Mayel, MH; Kukoyi, AJ; Apaji, AD (2018). Effects of Ethanolic Extracts of *Phoenix dactylifera* Fruit, *Cyperus esculentus* Nut and *Cocos nucifera* Nut on Selected Indices of Kidney Function in Male Albino Rats. J. *Appl. Sci.*18: 116-121.
- El -Arem, A; Thouri, A; Zekri, M; Saafi, EB; Ghrai-ri, F; Zakhama, A; et al (2014). Nephroprotective effect of

date fruit extract against dichloroacetic acid exposure in adult rats. *Food Chem. Toxicol.*65: 177-184.

- Elleuch, M; Besbes, S; Roiseux, O; Blecker, C; Deroanne, C; Drira, N; Attia, H(2008). Date flesh: Chemical composition and characteristics of the dietary fiber. *Food Chem*.111:676–682
- Goyer, RA; Cherian, MG (1995). Renal effects of metals.In: Goyer RA, Klaassen CD, Waalkes MP, editors.Metal Toxicology. San Diego. USA: Academic Press. 389–412
- Henry, R.J; D.C. Cannon and W. Winkelman, 1974. Clinical Chemistry Principles and Techniques. 11th Edn., Harper and Row Publishers, New York, Pages: 1629
- Hussain, T; Shukla, GS; Chandra, SV (1987). Effects of cadmium on superoxide dismutase and lipid peroxidation in liver and kidney of growing rats: *In* vivo and *in vitro* studies. *Pharmacol. Toxicol.* 60: 355-358.
- Järup, L; Berglund, M; Elinder, CG; Nordberg, G; Vahter, M (1998). Health effects of cadmium exposure-a review of the literature and a risk estimate. *Scand J Work Environ Health*. 24:1–51.
- Jonah, MM; Bhattacharyya, MH (1989). Early changes in the tissue distribution of cadmium after oral but not intravenous cadmium exposure. *Toxicology* 58: 325–338, 1989
- Marah Salim Hammed (2015) Evaluation of Performance of Date Palm Pollen on Urea and Creatinine Levels in Adult Female Rats Exposed to Lead Acetate Intoxication. *Int.j.biomed adv.res.* 6(01): 20-24.
- Nishikimi, M; NA, Rao; K, Yagi (1972). The occurrence of superoxide anion in the reaction of reduced phenazine methosulfate and molecular oxygen. *Biochem. Biophys. Res. Commun.*, 46: 849-854.
- Oner, G; Sentürk, UK; Uysal, N (1996). Role of Cd induced lipid peroxidation in kidney response to atrial natriuretic hormone. *Nephron* 72: 257–262.
- Pagliano, P; Attanasio, V; Fusco, U; Mohamed DA; Rossi, M; Faella, FS(2004). Does etanercept monotherapy enhance the risk of *Listeria monocytogenes* meningitis? *Ann Rheum Dis*. 63:462–3
- Puri, A; Sahai, R; Singh, KL; Saxena, RP; Tandon, JS; Saxena, KC (2007). Immunostimulant activity of dry fruits and plant materials used in Indian

traditional medical system for mothers after child birth and invalids. *J Ethnopharmacol*.71:89–92.

- Pujari, RR; Vyawahare, NS; Kagathara, VG (2011). Evaluation of antioxidant and neuroprotective effect of date palm (*Phoenix dactylifera* L.) against bilateral common carotid artery occlusion in rats. *Indian J. Exp. Biol.*49, 627–633.
- Rikans, LE; Yamano, T (2000). Mechanisms of cadmium mediated acute hepatotoxicity. J Biochem Mol Toxicol. 14:110–117.
- Rahmani, AH; Aly, SM; Ali, H; Babiker, AY; Srikar, S; Khan, AA (2014). Therapeutic effects of date fruits (*Phoenix dactylifera*) in the prevention of diseases via modulation of anti-inflammatory, anti-oxidant and anti-tumour activity. *Int J Clin Exp Med*. 7:483– 91.
- Saafi-Ben Salah, EB;El Arem, A;Louedi, M;Saoudi, M;Elfeki, A;Zakhama, A;Najjar, MF;Hammami, M;Achour L (2012). Antioxidant-rich date palm fruit extract inhibits oxidative stress and nephrotoxicity induced by dimethoate in rat. J Physiol Biochem.68(1):47-58.
- Shaikh, ZA; Vu, TT; Zaman, K (1999). Oxidative stress as a mechanism of chronic cadmium-induced hepatotoxicity and renal toxicity and protection by antioxidants. *Toxicol. Appl. Pharmacol.* 154(8): 256–263.
- Templeton, DM and Liu, Y(2010). Multiple roles of cadmium in cell death and survival. *Chemico-Biological Interactions*.188(2) 267-275.
- Tsalev, DL; Zaprianov, ZK (1993). Atomic Absorption Spectrometry in Occupational and Environmental Health Practice. Boca Raton, FL. USA: CRC Press; 105–112.
- Tietz, NW (1995). Clinical Guide to Laboratory Tests. 3rd Edn., WB Saunders Co., Philadelphia, USA., ISBN-10: 072165035X: 622-626.
- Vayalil, PK (2002). Antioxidant and antimutagenic properties of aqueous extract of date fruit (*Phoenix dactylifera* L. Arecaceae) J Agric Food Chem.50:610–617.
- Wittenborg, A; Petersen, G; Lorkowski, G; Brabant, T (1998). Effectiveness of Vitamin E in comparison with diclofenac sodium in treatment of patients with chronic polyarthritis. Z. *Rheumatol*.57:215–21.