Effect of aqueous extract of the aerial parts of Caralluma dalzielii N. E. Brown on the testosterone levels of male Wistar rats

Chinenye J. Ugwah-Oguejiofor^{1*}, Chiedozie S. Ogbulie¹, Michael O. Ugwah², Millicent L. Umaru¹, Iyabo M. Adebisi¹, Kabiru Abubakar¹ and Yusuf Alkali¹

¹Department of Pharmacology & Toxicology, Faculty of Pharmaceutical Sciences, Usmanu Danfodiyo University, P.M.B. 2346 Sokoto. Nigeria.

²Department of Pharmacy, Usmanu Danfodiyo University Teaching Hospital, P.M.B. 2346 Sokoto. Nigeria.

Received 27th June 2018; Accepted 30th July 2018

Abstract

The aqueous extract of the aerial parts of *Caralluma dalzielii* (family Asclepiadaceae) has been used traditionally for the treatment of many ailments including infertility, convulsion, stomach problems and as aphrodisiac. The aim of the study was to evaluate the effect of the extract on testosterone level in male Wistar rats. Male Wistar rats were allotted into four groups of five rats each. Three doses of the extract (150, 300 and 600 mg/kg) and one distilled water control group were used for the assessment. The administration was done orally in all groups for 28 days. On the 29th day, blood samples were withdrawn via cardiac puncture for testosterone level assay. The testes were excised and fixed in Bouin's solution for histopathological study. There was a significant (p<0.001 at 300 mg/g and p<0.05 at 150 and 600 mg/kg) rise in testosterone level among the test groups compared to the control. Histopathological examination showed no distortion in the testicular tissues. In conclusion, the extract of *Caralluma dalzielii* caused an increase in testosterone level which may be responsible for its use as an aphrodisiac in the traditional setting.

Keywords: Caralluma dalzielii, testosterone, testis, Wistar rats, aphrodisiac

INTRODUCTION

The use of traditional medicine for the treatment of various ailment is as old as 4000-5000 B.C [1]. This may be because it has remained the most affordable and easily accessible source of treatment in the primary health care system of resource poor communities. Though contemporary medicine may exist side-by-side with traditional medicine, the later has often maintained its popularity for historical and cultural reasons [2]. Such traditional medicines among others is

the use of the decoction of *Caralluma dalzielli* for the treatment of infertility and as aphrodisiac.

Caralluma dalzielii N.E. Brown (Asclepiadaceae) is a cactus-like shaped plant distributed across the Sahel [3]. It can grow up to 1 meter high. It is commonly known as mosque stalk and 'Karan massallaci' amongst the Hausa tribe of Nigeria. It is used traditionally to treat infertility, diabetes, leprosy, rheumatoid arthritis, severe pain on epigastrium [4] and as aphrodisiac [5,6].

^{*} Corresponding author. *E-mail*: nenye789@yahoo.com *Tel*: +234 (0)8036098241

ISSN 0189-8442 © 2018 Faculty of Pharmaceutical Sciences, University of Jos, Jos. Nigeria.

Previous researches have validated its use as anti-inflammatory [4] and antiulcer [7], but none as an aphrodisiac.

The incidence of male sexual dysfunction is growing, and as such, the need for more and rapid search of plants with aphrodisiac abilities is important [8]. In Northern Nigeria, the use of herbal products as aphrodisiac is common. Aphrodisiacs are substances which are used to treat sexual dysfunction or that can enhance sexual activity altering [9]. They act by specific neurotransmitters or sex hormone levels in the body. Such hormones include the testosterone concentration in the serum [10]. Caralluma dalzielii has been regarded as a stimulant for sexual activity however, this has not been scientifically proven. The aim of the study was to evaluate the effect of aqueous extract of the aerial parts of Caralluma dalzielii on serum testosterone level in male Wistar rats.

EXPERIMENTAL

Plant collection. identification and preparation. The fresh plants of C. dalzielii were obtained from a traditional medicine practitioner in Bodinga, Sokoto state Nigeria in April 2017. It was identified and authenticated by Dr. H. E. Mshelia in the Department of Pharmacognosy and Ethnopharmacy, Faculty of Pharmaceutical Sciences. Usmanu Danfodiyo University Sokoto, Nigeria. A voucher specimen was stored in the herbarium of the same department (Pcg/UDUS/Asdy/001). The aerial parts of C. dalzielii was air dried under shade for a period of one month and pulverised. Five hundred grams (500 g) of the dried plant powder was macerated in 2 L of distilled water at room temperature for 48 h. It was then filtered using Whatman filter paper No.42 (125mm) and the filtrate evaporated to dryness over a water bath at 60°C.

Experimental animals. Twenty-eight adult male Wistar rats weighing 150-200 g obtained from the animal facility centre of Faculty of Pharmaceutical Sciences, Ahmadu Bello

University, Zaria, Nigeria were used for the test. The animals were acclimatised under standard laboratory conditions for 2 weeks before the commencement of the study. Standard commercial chow and water were given ad libitium to the animals. Housing conditions were maintained at 23±2°C at 12 h day/ night light cycles. The study was approved by the animal research ethical committee of the Department of Pharmacology Toxicology, Danfodiyo and Usmanu University, Sokoto (PTAC/Cd/OT/003-18). The care and handling of the animals were according to the established public health guidelines for care and use of laboratory animals.

Experimental design. The rats were allotted into four groups of seven animals each. Group I served as control receiving 5 ml/kg of distilled water, Group II received 150 mg of C. dalzielii extract, Group III received 300 mg of C. dalzielii extract while Group IV received 600 mg/kg of C. dalzielii extract. The oral administration of the extract and distilled water was daily by gavage using metal oropharyngeal canula for a period of 28 days. On the 29th day, the rats were anaesthetised with chloroform. Blood samples were collected via cardiac puncture for testosterone level assay. The testes were immersed in Bouin's fixative for histological analysis.

Testosterone assay. Testosterone radioimmunoassay test kit was purchased from DRG Diagnostics GmbH, Germany. Serum samples were assayed by using the procedure described by the producers. This assay was based on the principle of radioimmunoassay of competitive binding between the sample serum and the standards for a constant amount of the antisera [11].

Testicular histology. Testes tissues were washed through graded concentrations of ethanol saturated with lithium carbonate. The tissues were passed through 90% and absolute alcohol and xylene for different durations before they were transferred into two changes of molten paraffin wax for 1 h each in an oven 65°C for infiltration. They were at subsequently embedded and serial sections cut using rotary microtome at 5 microns. The tissues were fixed into albumenised slides and allowed to dry on hot plate for 2 min. The slides were dewaxed with xylene and passed through absolute alcohol; 70% alcohol, 50% alcohol and then to water for 5 min. The slides were then stained with haematoxylin and eosin (H&E). The slides were mounted in Canada balsam. The sections were examined using light microscope to investigate the spermatogenesis process and other changes [12,13]. Photomicrographs were taken using X40 objectives.

Statistical analysis. The results of the study are expressed as the mean \pm S.E.M. The results were analysed using Graph Pad Prism version 6 software. Comparison in all the groups was made using one-way analysis of variance (ANOVA) followed by Dunnett's post-hoc test. Differences were considered significant at $p \le 0.05$.

RESULT AND DISCUSSION

Figure 1 showed that the aqueous extract of *Caralluma dalzielii* significantly

increased testosterone level at all doses. The highest level was noted at 300 mg/kg. In men, testosterone is the principal secreted androgen and a hormonal marker for androgenism [14,15]. It is also the major male gonadal hormone produced from the testis by the interstitial cells Leydig. Adequate of level is essential for the testosterone normal maintenance of sexual desire. nocturnal penile tumescence and non-erotic penile erections [16]. It is also required for the initiation and maintenance of spermatogenesis and general wellbeing of the male reproductive system [17]. This implies that any alteration in the level of this hormone would directly affect spermatogenesis and possibly desire for sexual activity. The significant increase in serum testosterone observed in our study suggests that the extract may possess ability to enhance libido and spermatogenic activity of the male rats. Furthermore, histopathological evaluation of the testes is regarded as the most sensitive assessment of the harmful effects of substances on spermatogenesis and a good pointer to reproductive toxicity [18]. Tissue sections taken from the testes of C. dalzielii treated rats showed no gross abnormalities at all dose levels (Figure 2).

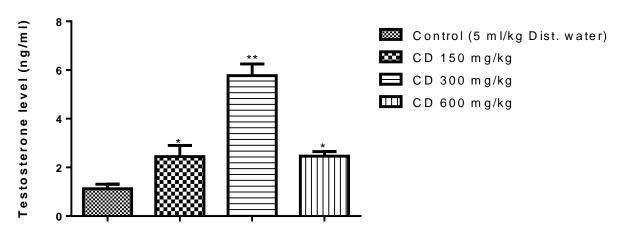

Figure 1. Effect of *Caralluma dalzielii* on serum testosterone level in rats. CD= *Caralluma dalzielii*. Values are presented as mean ± S.E.M. **p< 0.001; *p<0.05

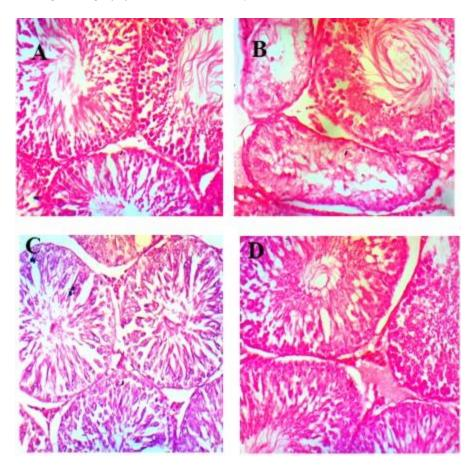

Figure 2. Effect of *Caralluma dalzielii* on histology of testes of rats treated with different doses of *Caralluma dalzielii* aqueous extract.

Photomicrograph of control (A), 150 mg (B), 300 mg (C) and 600 mg/kg of *Caralluma dalzielii* aqueous extract showing regular seminiferous tubule and Leydig's interstitial cells

The photomicrograph showed regular seminiferous tubule, interstitial cells of Leydig and spermatogenic cells. This implies that the extract may not be toxic to the testes on constant administration. However, further studies are needed to evaluate the effect of the extract on sperm motility, sperm count and other sexual function parameter, first in rats and subsequently in humans.

In conclusion, the aqueous extract of the aerial parts of *Caralluma dalzielii* caused an increase in serum testosterone level in the treated rats and hence could be promoted as a sexual booster. In addition, histological results of the testes did not produce any deleterious effect in the organ. This in part, validates the claim by the traditional healers that aqueous extract of *C. dalzielli* is an aphrodisiac. **Conflict of interest**. The authors declare that there is no conflict of interest.

Acknowledgement. The authors are grateful to Dr. Mohammed Umar for reading the histopathology slides.

REFERENCES

- 1. Hosseinzadeh S, Jafarikukhdan A, Hosseini A, Armand R. The application of medicinal plants in traditional and modern medicine: a review of Thymus vulgaris. *International Journal of Clinical Medicine*. 2015 Sep 1; 6(09):635-642.
- Vishwakarma AP, Vishwe A, Sahu P, Chaurasiya A. Magical Remedies of *Terminalia arjuna* (ROXB.). *International Journal of Pharmaceutical Archive*. 2013 Sep 6;2(8).

- 3. Plowes DCH. The stapeliads of Senegal. *Cactus World*. 2008; 26: 151-158.
- Ugwah-Oguejiofor CJ, Abubakar K, Ugwah MO, Njan AA. Evaluation of the antinociceptive and antiinflammatory effect of *Caralluma dalzielii*. *Journal* of ethnopharmacology. 2013 Dec 12;150(3):967-972.
- 5. Oyama M, Iliya I, Tanaka T, Iinuma M. Five new steroidal glycosides from *Caralluma dalzielii*. *Helvetica chimica acta*. 2007 Jan; 90(1):63-71.
- Ibrahim JA, Muazzam I, Jegede IA, Kunle OF. Medicinal plants and animals sold by the Yan-Shimfidas of Sabo Wuse in Niger State, Nigeria. *African Journal of Pharmacy and Pharmacology*. 2010 Jun 30; 4(6):386-394.
- Ugwah-Oguejiofor CJ, Ugwah OM. Hepatoprotective activity of the aerial parts of *Caralluma dalzielii* NE Brown against carbon tetrachloride-induced hepatotoxicity in rats. *Ife Journal of Science*. 2018; 20(1):169-178.
- Patel DK, Kumar R, Prasad SK, Hemalatha S. Pharmacologically screened aphrodisiac plant-A review of current scientific literature. *Asian pacific journal of tropical biomedicine*. 2011 Sep 1;1(1):S131-138.
- Thakur M, Chauhan NS, Bhargava S, Dixit VK. A comparative study on aphrodisiac activity of some ayurvedic herbs in male albino rats. *Archives of sexual behavior*. 2009 Dec 1; 38(6):1009-1015.
- Zamblé A, Sahpaz S, Brunet C, Bailleul F. Effects of Microdesmis keayana roots on sexual behavior of male rats. *Phytomedicine*. 2008 Aug 1; 15(8):625-629.
- Sharma V, Boonen J, Chauhan NS, Thakur M, De Spiegeleer B, Dixit VK. Spilanthes acmella ethanolic flower extract: LC–MS alkylamide

profiling and its effects on sexual behavior in male rats. *Phytomedicine*. 2011 Oct 15; 18(13):1161-1169.

- 12. Akpantah AO, Oremosu AA, Ajala MO, Noronha CC, Okanlawon AO. The effect of crude extract of Garcinia Kola seed on the histology and hormonal milieu of male sprague-dawley rats' reproductive organs. *Nigerian Journal of Health and Biomedical Sciences*. 2003; 2(1):40-46.
- Mirilas P, Panayiotides I, Mentessidou A, Mavrogenis G, Kontis E, Lainas P, De Almeida M. Effect of testis nondescent or orchidopexy on antisperm antibodies and testis histology in rats. *Fertility and sterility*. 2010 Sep 1; 94(4):1504-1509.
- Snyder PJ. Androgens: In Goodman and Gilman's the pharmacological basis of therapeutics 12th edition Laurence LB ed. McGraw Hill Medical New York. 2011; 41: 1195.
- Bhargava C, Thakur M, Yadav SK. Effect of Bombax ceiba L. on spermatogenesis, sexual behaviour and erectile function in male rats. *Andrologia*. 2012 May; 44:474-478.
- 16. Wan MH, Ahmad N, Sul'ain MD. Evaluations of cytotoxicity of Smilax myosotiflora and its effects on sexual hormone levels and testicular histology in male rats. *Asian Pacific Journal of Tropical Biomedicine*. 2016 Mar 1; 6(3):246-250.
- Ganong WF. *Review of Medical Physiology*. Lange Twenty first edition. McGraw-Hill Companies, USA.2003; 23: 429-430.
- 18. Mukhopadhyay PK, Dey A, Mukherjee S, Pradhan NK. The effect of coadministration of α-tocopherol and ascorbic acid on arsenic trioxide-induced testicular toxicity in adult rats. *Journal of basic and clinical physiology and pharmacology*. 2013 Nov 1; 24(4):245-253.