CASE REPORT

# Malignant Transformation of Vagal Nerve Schwannoma in to Angiosarcoma: A Rare Event

Sangeet Kumar Agarwal, Manish Munjal, Devinder Rai, Seema Rao<sup>1</sup>

Department of Otolaryngology and Head, Neck Surgery, Ganga Ram Institute of Post Graduate and Medical Research, Sir Ganga Ram Hospital, <sup>1</sup>Department of Pathology, Division of Histopathology, Ganga Ram Institute of Post Graduate and Medical Research, Sir Ganga Ram Hospital, New Delhi, India

# **INTRODUCTION**

agal schwannomas are benign, rare peripheral nerve sheath tumors in the head and neck region. Some physicians opt to closely observe cases of schwannoma of the neck on an outpatient basis rather than to perform radical surgery. However, there is a possibility, albeit rare, of malignant transformation of a benign schwannoma.<sup>[1,2]</sup> Here, we are reporting the first case from the Indian subcontinent, which was transformed into the angiosarcoma from benign vagal schwannoma over a long period.

# **CASE REPORT**

A 47-year-old male patient presented with a left sided neck swelling since last 12 years, insidious in onset, and slowly progressive. In last 2 months, the swelling has suddenly increased in size.

On examination, there was a firm, nodular, well-defined, nontender swelling of approximately 6 cm  $\times$  6 cm size, in the left lateral part of the neck. Fine-needle aspiration (FNA) cytology revealed paraganglioma

Access this article online	
Quick Response Code:	
	Website: www.jstcr.org
	DOI: 10.4103/2006-8808.184941

Address for correspondence: Dr. Sangeet Kumar Agarwal, Department of Otolaryngology and Head, Neck Surgery, Ganga Ram Institute of Post Graduate and Medical Research, Sir Ganga Ram Hospital, New Delhi, India. E-mail: drsangeetagarwal@gmail.com

# ABSTRACT

Schwannomas are benign, rare peripheral nerve sheath tumors that occur in the head and neck region. Some physicians opt to closely observe cases of schwannoma of the neck on an outpatient basis rather than to perform radical surgery. However, there is a possibility, albeit rare, of malignant transformation of a benign schwannoma. Here, we are reporting the first case from the Indian subcontinent which was transformed into the angiosarcoma from benign vagal schwannoma over a long period. A 47-year-old male patient complaining of left sided neck swelling since last 12 years, swelling was insidious in onset, gradually progressive very slowly. In last 2 months, the size of the swelling was suddenly increased. On examination, there was an approximately 6 cm × 6 cm of size, firm, nodular, well-defined, nontender swelling in the left lateral part of the neck. Fine-needle aspiration cytology (FNAC) revealed paraganglioma and magnetic resonance imaging demonstrated very clearly a tumor, its morphology, and its relation to the surrounding structures, the tumor was thought to be a vagal schwannoma. Surgery was done, and the whole of the tumor was removed in toto. On final histopathological diagnosis, the tumor was proved to be angiosarcoma developed from vagal schwannoma. Postoperative chemotherapy was given but due to distant metastasis, the patient died. Long standing neck masses can convert into malignancy as in our case, therefore, work up of the patient should be done properly. Multiple FNAC should be done because single FNAC can give the false negative result as in our case. This was our diagnostic drawback not to do multiple computed tomography guided FNAC.

Key words: Angiosarcoma, malignant transformation, vagal schwannoma

and magnetic resonance imaging (MRI) demonstrated a tumor thought to be a vagal schwannoma with its morphology, and its relation to the surrounding structures [Figure 1].

This is an open access article distributed under the terms of the Creative Commons Attribution-NonCommercial-ShareAlike 3.0 License, which allows others to remix, tweak, and build upon the work non-commercially, as long as the author is credited and the new creations are licensed under the identical terms.

For reprints contact: reprints@medknow.com

How to cite this article: Agarwal SK, Munjal M, Rai D, Rao S. Malignant transformation of vagal nerve schwannoma in to angiosarcoma: A rare event. J Surg Tech Case Report 2015;7:17-9.

#### Agarwal, et al.: Transformation of vagal schwannoma in to Angiosarcoma

During surgery, the tumor was found to be arising from the vagus nerve and adherent to the common carotid artery through the artery was unaffected by the tumor. The tumor was dissected from all its attachments up to pterygoid plates. Complete tumor resection was achieved by removing the involved segment of the vagus nerve. The postoperative course was uneventful.

Pathologic findings showed a solid gray-white tumor with large areas of hemorrhage, necrosis, and cystic changes. The tumor measured 11 cm  $\times$  6.5 cm  $\times$  3.5 cm.

Microscopic examination showed verocay bodies (Antoni A region), focal admixed hypocellular areas with edematous vascular stroma and haphazardly arranged tumor cells (Antoni B region). Multiple areas revealed a vasoformative tumor composed of numerous, irregular, anastomosing vascular spaces with dissecting pattern and with high mitotic activity, and the presence of atypical mitosis. The vascular channels were lined by pleomorphic, endothelial cells showing large ovoid nuclei, heterogenous chromatin, and prominent nucleoli [Figure 2].

On immunohistochemistry-spindle cell tumor (nerve sheath tumor) component was positive with S-100 and negative for CD31. Vasoformative tumor areas were positive for CD31 and negative for CD34 and S-100. Ki-67 showed the high proliferation index in vasoformative tumor areas (40–50%) and was only about 1% in nerve sheath tumor areas. The final histopathological diagnosis was angiosarcoma arising in a benign schwannoma [Figure 3].

In view of high-grade malignancy, whole body positron emission tomography-computed tomography was done, which revealed liver metastasis for which liver biopsy was done, which revealed angiosarcoma. The patient was given postoperative chemotherapy, but the patient died after 6 months of treatment due to distant metastasis.

# DISCUSSION

Though rare but benign tumors have the potential for malignant transformation.<sup>[1,2]</sup> Angiosarcoma transformation in peripheral nerve sheath tumors is rare. Usually such tumors transform into neurofibromas or malignant peripheral nerve sheath tumors, especially in von reckinghausen disease.<sup>[3,4]</sup> The process of malignant transformation from schwannoma to angiosarcoma was

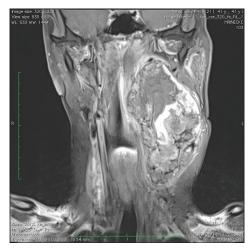

**Figure 1:** Contrast-enhanced magnetic resonance imaging, T1-weighted fat saturated coronal image shows a large isointense signal intensity mass admixed with hyperintense signal intensity

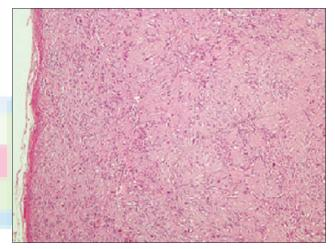

Figure 2: Section showing a well-encapsulated benign spindle cell tumor with characteristic Verocay bodies, consistent with schwannoma (H and E,  $\times$ 5)

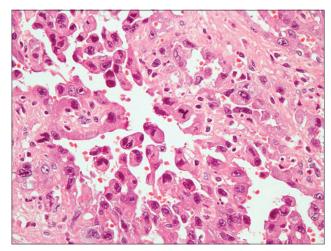

Figure 3: Immunohistochemistry - CD 31 - positive staining of atypical endothelial cells

#### Agarwal, et al.: Transformation of vagal schwannoma in to Angiosarcoma

postulated by Rückert *et al.*<sup>[1]</sup> Although FNA is clearly a good diagnostic tool that can be performed easily in the outpatient clinic once the mass had completely changed to malignant cells, FNA for diagnosis of schwannoma is difficult and the accuracy reported was only 20%.<sup>[5,6]</sup> Sometimes it is difficult to detect the earlier malignant transformation even by FNA. Thus, our physicians should be cognizant of the need for careful follow-up including MRI and FNA of benign neurogenic tumors of the neck because of this potential for transformation. Recently, a new case of malignant transformation to angiosarcoma is very interestingly discussed.<sup>[7]</sup> The accumulation of more cases in the literature will help physicians decide on future diagnostic and treatment strategies.

## **CONCLUSION**

Because neurogenic tumors sometimes undergo malignant transformation, we recommend that for neck masses suspected to be benign, surgery should be performed if possible. However, if follow-up observation is chosen, MRI and FNA should be regular, and patients should sign a statement acknowledging awareness of the potential for malignant transformation.

#### Financial support and sponsorship

Nil.

### Conflicts of interest

There are no conflicts of interest.

## REFERENCES

- Rückert RI, Fleige B, Rogalla P, Woodruff JM. Schwannoma with angiosarcoma. Report of a case and comparison with other types of nerve tumors with angiosarcoma. Cancer 2000;89:1577-85.
- Li C, Chen Y, Zhang H, Zheng X, Wang J. Epithelioid angiosarcoma arising in schwannoma: Report of three Chinese cases with review of the literature. Pathol Int 2012;62:500-5.
- Elli M, Can B, Ceyhan M, Pinarli FG, Dagdemir A, Ayyildiz HS, et al. Intrathoracic malignant peripheral nerve sheath tumor with angiosarcoma in a child with NF1. Tumori 2007;93:641-4.
- Mentzel T, Katenkamp D. Intraneural angiosarcoma and angiosarcoma arising in benign and malignant peripheral nerve sheath tumours: Clinicopathological and immunohistochemical analysis of four cases. Histopathology 1999;35:114-20.
- Yu GH, Sack MJ, Baloch Z, Gupta PK. Difficulties in the fine needle aspiration (FNA) diagnosis of schwannoma. Cytopathology 1999;10:186-94.
- Liu HL, Yu SY, Li GK, Wei WI. Extracranial head and neck schwannomas: A study of the nerve of origin. Eur Arch Otorhinolaryngol 2011;268:1343-7.
- Ogawa T, Kato T, Ikeda A, Nishimura K, Tsuchiya Y, Okamoto H, et al. Case of malignant transformation of vagus nerve schwannoma to angiosarcoma. Head Neck 2014;36:E17-20.

## Staying in touch with the journal

- Table of Contents (TOC) email alert Receive an email alert containing the TOC when a new complete issue of the journal is made available online. To register for TOC alerts go to www.jstcr.org/signup.asp.
- 2) RSS feeds

Really Simple Syndication (RSS) helps you to get alerts on new publication right on your desktop without going to the journal's website. You need a software (e.g. RSSReader, Feed Demon, FeedReader, My Yahoo!, NewsGator and NewzCrawler) to get advantage of this tool. RSS feeds can also be read through FireFox or Microsoft Outlook 2007. Once any of these small (and mostly free) software is installed, add www.jstcr.org/rssfeed.asp as one of the feeds.

