

# **Tuberculosis Verrucosa Cutis Developing Over A Keloid: A Rare Presentation**

Sanjay Kala, Chayanika Pantola<sup>1</sup>, Asha Agarwal<sup>1</sup>

Department of General, Surgery, G.S.V.M. Medical College, Kanpur, UP, <sup>1</sup>Department of Pathology, G.S.V.M. Medical College, Kanpur, UP, India

## INTRODUCTION

uberculosis was until recently considered to be a diminishing clinical problem in industrialized nations, while remaining a dominant public health problem in resource-poor countries. However, there is a global resurgence of tuberculosis because of a combination of factors including immigration from endemic countries, increased movement of refugees, the HIV pandemic, and poverty. As a result, cutaneous tuberculosis remains a clinical and diagnostic problem.[1] It has various clinical and morphological forms depending on the mode of entry and whether it is a primary or secondary infection.[2] Tuberculosis verrucoa cutis represents an inoculated exogenous infection of the skin in persons with a degree of immunity, i.e., previous exposure to tuberculosis. It is usually observed as a single verrucous plaque with inflammatory borders. Here, we are presenting a case of tuberculosis verrucosa cutis developing over a keloid; such a case has not been reported in the literature.

#### **CASE REPORT**

A 70-year-old otherwise healthy lady presented with multiple keloid over the back, shoulder, and anterior abdominal wall for the last 40-50 years



Address for correspondence: Dr. Sanjay Kala, L-21 G S V M Medical College Campus, Kanpur - 208 002, UP, India E-mail: dr\_sanjay\_kala@yahoo.com

### **ABSTRACT**

Cutaneous tuberculosis can present as either primary or secondary infection, or it can be associated with systemic tuberculosis. It can present with unusual clinical and histological features causing delay in diagnosis and treatment. Tuberculosis verrucosa cutis occurs as a single verrucous lesion over exposed areas of the body along with inflammatory borders and discharging sinus. Here, we are presenting a rare case of tuberculosis verrucosa cutis developing over a keloid. There is no report of such case in literature so far.

**Key words:** Cutaneous tuberculosis, keloid, tuberculosis verrucosa cutis

[Figures 1 and 2]. Five years prior to presentation the anterior abdominal wall keloid had sloughed off with a discharging sinus developing over it. Fine Needle A spiration cytology was done, which showed granuloma formation and the smears were also positive for Acid Fast B acilli with ZN staining. Histological examination revealed a well defined granuloma just beneath the epidermis [Figure 3]. Her chest X-ray was normal and no other significant findings were found on clinical examination and investigations. A diagnosis of tuberculosis verrucosa cutis developing over a keloid was made.

#### DISCUSSION

Cutaneous tuberculosis can present with an unusual clinical and histological features causing delay in diagnosis. [3] Sometime they may be associated with systemic tuberculosis, thus a thorough clinical examination in all cutaneous tuberculosis is necessary to exclude systemic tuberculosis. [4]

Tuberculosis verrucosa cutis represents an inoculated exogenous infection of the skin presented as single verrucous lesion. The verrucous surface exhibits fissures from which pus often can be expressed. Overall the most common sites are hands and in children, the knees, buttocks, and thighs. Multiplicity of the skin lesion and systemic involvement may be due to poor health and haematogenous dissemination.

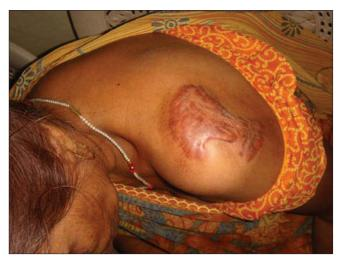

Figure 1: Patient having keloid over back

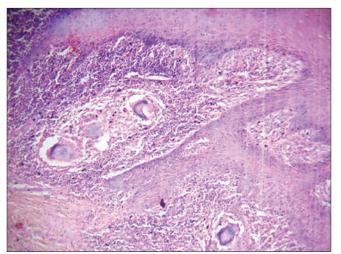

Figure 3: Tubercular granuloma showing giant cells just beneath the epidermis (H and E,  $\times 400$ )

Microscopically, histological pictures represent hyperkeratosis and acanthosis. Beneath the epidermis there is usually an acute inflammatory infiltrate. Abscess formation may be observed in the upper dermis. In mid-dermis tubercular granulomas, moderate amount of necrosis is usually present. Tuberculous bacilli are more numerous in the disease and can be demonstrated by ZN staining. Other forms of cutaneous tuberculosis are lupus vulgaris, scrofuloderma, tuberculosis cutis

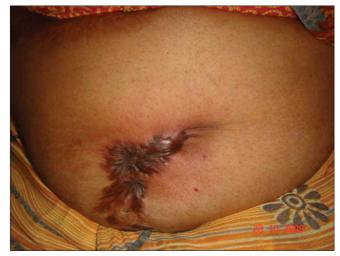

Figure 2: Keloid over anterior abdominal wall having tuberculosis verrucosa cutis

orificialis, etc. Disseminated form of cutaneous tuberculosis are not uncommon specially lupus vulgaris. [5] Review of literature have shown report of lupus [6] as well as giant sized lupus [7] developing on keloid, but tuberculosis verrucosa cutis developing over a keloid is a rare presentation, as in our case. Thus, knowledge of this possibility and good clinical acumen is necessary to make a diagnosis.

### REFERENCES

- Sehgal VN, Jain MK, Srivastava G. Changing pattern of cutaneous tuberculosis: A prospective study. Int J Dermatol 1989;28:231-6.
- Barbagallo J, Tager P, Ingleton R, Hirsch RJ, Weinberg JM. Cutaneous tuberculosis: Diagnosis and treatment. Am J Clin Dermatol 2002;3:319-28.
- Warin AP, Jones EW. Cutaneous tuberculosis of nose with unusual clinical and histological features leading to a delay in diagnosis. Clinical Exp Demerol 1977;2:235-42.
- 4. Ramchandra S, Chawla RK, Moorthy RS, PahwaRS, Bh. Multicentric lupus vulgaris. Indian J Dermatol Venerol Leprol 1995;61:168-9.
- Prasad PV, Rao LL. Lupus Vulgaris with tuberculosis verrucosa cutis. Indian J Dermatol Venerol Leprol 1994;60:347-8.
- Jena S, Mishra SS. Lupus vulgaris on keloid. Indian J Dermatol Venerol Leprol 2002;68:147-8.
- Aliagaoglu C, Atasoy M, Karahuzu A, Cayir K, Melikoglu M. Rapidly developing giant sized lupus vulgaris on the Chest associated with bilateral scrofuloderma on the neck. J Dermatol 2006;33:481-5.

Source of Support: Nil, Conflict of Interest: None declared.