### **Original Article**

# **Comparism of Various Staining Techniques in the Diagnosis of Coccidian Parasitosis in HIV Infection**

Joseph A.A,\*<sup>1</sup> Popoola G.O<sup>2</sup>

<sup>1</sup> Department of Medical Microbiology and Parasitology, College of health sciences, Bowen University Iwo. adejokejoseph2012@gmail.com <sup>2</sup> Department of Epidemiology and Community Health, University of Ilorin, Ilorin. g.popoola45@gmail.com

### ABSTRACT

**Background**: Diarrhoea due to opportunistic coccidian parasites is a common clinical presentation in HIV infection. Its management differs from that of diarrhoea due to other protozoa, improvement of immune status being the mainstay while specific drug treatment is available for other aetiologies, hence, the need for its accurate identification when present. This can be achieved via various diagnostic techniques, commonly microscopy in this environment, hence the need to compare the efficacy of the commonly used stains in our locality.

**Objective**: To identify the most effective of the commonly used stains in identifying these parasites.

**Methods**: Diarrhoea stool samples from 250 adult HIV positives and an equal number of age and sex matched HIV negative controls were screened, staining with trichrome, auramine and modified Ziehl–Neelsen stain.

**Results**: A positivity rate of 55% was reported. modified Ziehl–Neelsen , when compared with trichrome staining had 81% sensitivity, 77.3% specificity, positive predictive value of 70.4%, negative predictive value of 85.9% and when compared to auramine staining, had 80% sensitivity, 76.7% specificity, positive predictive value of 69.9%, negative predictive value of 85.2% in test

\*Corresponding author:

Dr Joseph A.A.

subjects. There was a significant moderate level of agreement between the staining methods though Trichrome showed a stronger agreement than Auramine when compared with Modified ZN in test ( $\kappa$  value 0.569 and 0.553 respectively), and a significant, fair level of agreement between the methods with Auramine showing a stronger agreement than Trichrome when both were compared with Modified ZN ( $\kappa$  value 0.399 and 0.332 respectively) in controls.

**Conclusion**: Auramine and trichrome techniques are preferred for screening and diagnosis based on findings. Of these two techniques, auramine is preferred.

### INTRODUCTION

HIV infection is endemic in sub-Sahara Africa with as much as 25.8 million of the people living with HIV residing in sub-Saharan Africa, accounting for 70% of the global total.<sup>1</sup> Of all people living with HIV globally, 9% of them live in Nigeria with about 3.5 million people living with HIV infection and an average of 250,000 new infections in the year 2015.<sup>2</sup> In Nigeria, HIV scourge is a menace affecting more of the reproductive age group with a reported prevalence rate of 3.2% among adults aged 15-49.<sup>2</sup> This, in addition to the effect of diseases like malaria, malnutrition has had its toll on the economy of the country by reducing the workforce. One of the common clinical presentations and the commonest cause of mortality in the HIV infected is diarrhoea disease.<sup>3</sup> Diarrhoea disease is due to many aetiology, ranging from

Key Words: comparism, trichrome, auramine, modified Ziehl-Neelsen, HIV

Department of Medical Microbiology and Parasitology, College of Health Sciences, Bowen University Teaching hospital, Ogbomoso, Oyo State. adejokejoseph2012@gmail.com

bacterial cause to parasitic causes. Commonly associated with diarrhoea in the HIV infected is the opportunistic coccidian parasites.<sup>4</sup>

The *coccidian* are a group of obligate tissue parasites within the subphylum sporozoa. Of importance in gastrointestinal infection is the cryptosporidium, isospora and the cyclospora species.<sup>5</sup> Their life cycle requires an external intermediate host, usually an animal, in which sporogenesis and oocyst formation take place. They cause enterocolitis in a variety of domestic animals and humans become infected either through direct contact with infected animals or from ingestion of faecal contaminated food or water. With the advent of HIV/AIDS epidemic, infection by this group of parasite has evolved as a new emerging infectious disease.<sup>5,6</sup> The parasite sheds millions of oocysts in the stool and hence, the diagnosis of cryptosporidiosis is generally made by assessment of stool samples.<sup>7</sup>

Management options for diarrhoea in HIV vary depending on the aetiology. Even amongst parasitic diarrhoea causes, management options vary. For other intestinal parasitic infection, antiparasitic agents like metronidazole, tinidazole, paromomycin are useful.<sup>8</sup> For coccidian parasitic infection however, the management differs, improvement of immune status being the mainstay of management as there is no specific drug treatment but rather, recovery and clearance of the infection depends on improved immune status.<sup>8,9</sup>

It is on this premise that the presence of coccidian parasite need to be accurately identified with certainty in any HIV infected individual for a missed diagnosis affects the management and hence the prognosis in such an individual.

Various techniques can be used in the identification and diagnosis of this infection. This include staining techniques like giemsa, modified acid fast Ziehl–Neelsen , trichrome, auramine phenol, modified cold Kinyoun , etc. The most commonly used staining method is the acid fast modified Ziehl–Neelsen stain.<sup>10</sup> Other diagnostic method includes molecular diagnostic techniques using the Polymerase Chain Reaction to amplify 18S rRNA gene in the organism, the immunological techniques such

as enzyme immunoassays and serologic diagnosis.<sup>11</sup> Studies have shown the molecular diagnostic method to be more sensitive and specific than other methods<sup>11</sup> but it is also the most expensive and widely not available in this part of the world. The immunoassay like ELISA are more sensitive than microscopy methods.<sup>12</sup> The microscopy techniques are however more widely used in this environment, hence the need to compare the commonly used staining techniques in our locality

# **OBJECTIVES**

To identify coccidian parasites in stool of HIV infected presenting with diarrhea using various staining techniques and to identify the most effective of the techniques in identifying these parasites.

# METHODOLOGY

A total of 250 patients presenting to the adult ARV clinic of the University of Ilorin Teaching Hospital with diarrhea were included in the study while the HIV positive without diarrhea were excluded from the study. Sex and age matched HIV negative patients presenting with diarrhea were recruited from the ARV clinic and the General Outpatient Clinic of the hospital as controls. Spot stool sample were collected from them at presentation, and the stool concentrated using the sedimentation method. The sediment is smeared on three glass slides and each slide stained with one of the staining procedure to be compared: the modified Ziehl Neelson method, the auramine and the trichrome staining method. The auramine stained slides were examined using florescent microscope, the trichrome and modified Ziehl-Neelsen using the light microscope. Ova of pparasites appear as acid fast oocyst on the trichrome and modified Ziehl-Neelsen (Figure 3, 4) and appear as green fluorescing oval structures of auramine stain (Figure 5). Chi square test (with Fisher's exact p value) was used to compare findings from the three techniques. Cohen's kappa coefficient was used to test agreement between each of the methods.

# RESULT

All the three staining technique were found to identify coccidian parasites in the stool sample of patients. Sample is said to be truly positive for coccidian parasite if the parasites is identified by at least two of the three staining techniques. An overall positivity rate of 55% was hence recorded.

Using the modified Ziehl–Neelsen staining technique, the parasite was detected in 111 of the samples stained, 100(90.0%) of which were samples from test subjects. With the auramine flourochrome stain, the parasite was detected in 123 samples, 115(93.5%) of which were from HIV positive test subjects. The trichrome staining technique detected parasite in 121 samples, 115(95.0%) of which were from the test subjects.

Table 1: Frequency of Parasite Identification per Stain

	COCCIDIAN PARASITE					
		SUBJECT	CONTROL	TOTAL	1	
STAINING		N(%)	N(%)	N(%)		
TECHNIQUE					$X^2$	pValue
MZN	PRESENT	100(90)	11(10)	111(100)		
	ABSENT	150(38.6)	239(61.4)	389(100)	92.76	0.001
AURAMINE	PRESENT	115(93.5)	8(6.5)	123(100)		
	ABSENT	135(35.8)	242(64.2)	377(100)	124.64	0.001
TRICHROME	PRESENT	115(95.0)	6(5.0)	121(100)		
	ABSENT	135(35.6)	244(64.4)	379(100)	133.49	0.001

Of the 100 test samples that were positive for the acid fast oocysts of coccidian parasite using the modified Ziehl–Neelsen technique, 80(80.0%) of them were also positive with the auramine fluorochrome stain and 81(81.0%) were also positive with the trichrome stain. Of the 150 test samples that were negative with the modified Ziehl–Neelsen staining technique, 115(76.7%) were also negative with auramine stain but 35(23.3%) of them were positive with the auramine stain. Likewise, of this 150 that were negative with modified Ziehl–Neelsen stain, 116(77.3%) were also negative with the trichrome stain and 34(22.7%) of them were positive with the trichrome stain.

# Table 2a: Test of agreement between ModifiedZN and Auramine (Test group)

	Auramine Test		Total n (%)	×	p value
	Positive	Negative			
Modified ZN	n (%)	n (%)			
Positive	80 (80.0)	20 (20.0)	100 (100.0)	0.553	<0.001*
Negative	35 (23.3)	115 (76.7)	150 (100.0)		

<sup>κ: Kappa; \*: p value <0.05 (i.e. statistically significant); Sensitivity:</li>
80.0%; Specificity: 76.7%; Positive predictive value: 69.6%; Negative predictive value: 85.2%</sup> 

Table 2b: Test of agreement between Modified ZN andTrichrome (Test group)

	Trichrome Test		Total	κ	p value
			n (%)		
	Positive	Negative			
Modified ZN	n (%)	n (%)			
Positive	81 (81.0)	19 (19.0)	100 (100.0)	0.569	< 0.001*
Negative	34 (22.7)	116 (77.3)	150 (100.0)		

**κ**: Kappa; \*: p value <0.05 (i.e. statistically significant); Sensitivity: 81.0%; Specificity: 77.3%; Positive predictive value: 70.4%; Negative predictive value: 85.9%

Likewise, of the 11 control sample that was positive for the acid fast oocyst of coccidian parasites using the modified Ziehl–Neelsen stain, 4 was also positive using auramine flourochrome stain and 3 using trichrome stain but 7 were negative for the parasite with auramine and 8 were negative with trichrome stain. Of the 239 control samples that were negative for the parasite with the modified Ziehl–Neelsen stain, 235 were also negative with auramine, 236 with trichrome. (Table 2c, 2d) Table 2c: Test of agreement between Modified ZN andAuramine (Control group)

	Auramine Test		Total n (%)		p value
Modified ZN	Positive n (%)	Negative n (%)			
Positive	4 (36.4)	7 (63.6)	11 (100.0)	0.399	<0.001*
Negative	4 (1.7)	235 (98.3)	239 (100.0)		

κ: Kappa; \*: p value <0.05 (i.e. statistically significant);</li>
Sensitivity: 36.4%; Specificity: 98.3%; Positive predictive value: 50.0%; Negative predictive value: 97.1%

Table 2d: Test of agreement between Modified ZN andTrichrome (Control group)

	Trichrome Test		Total n(%)	к	<i>p</i> value
Modified ZN	Positive	Negative			
Positive	3 (27.3)	8 (72.7)	11 (100.0)	0.332	<0.001*
Negative	3 (1.3)	236 (98.7)	239 (100.0)		

κ: Kappa; \*: p value <0.05 (i.e. statistically significant);</li>
Sensitivity: 27.3%; Specificity: 98.7%; Positive predictive value: 50.0%; Negative predictive value: 96.7%

When the conventional modified Ziehl-Neelsen staining method was compared with trichrome staining in identifying parasite in test subjects, it was found to be 81% sensitivity but 77.3% specificity with a positive predictive value of 70.4% and negative predictive value of 85.9%. When compared to auramine staining in identifying parasite in test subjects, it was found to be 80% sensitivity and 76.7% specificity with a positive predictive value of 69.9% and negative predictive value of 85.2%. (Table 2a, 2b, 2c, 2d) There is a significant moderate level of agreement between the various test methods. Trichrome however showed a stronger agreement than Auramine when both were compared with Modified ZN in detecting acid fast oocysts in test subjects (k value 0.569 and 0.553 respectively). In control subjects without disease, there is a significant fair level of agreement between the various test methods. Auramine however showed a stronger agreement than Trichrome

when both were compared with Modified ZN ( $\kappa$  value 0.399 and 0.332 respectively).

The presence of intestinal parasitosis diagnosed by each of the staining methods was correlated with the viral load (figure2) and the CD4 count (figure 1) of test subjects using the spearman's correlation. The presence of coccidian parasitosis diagnosed by each of the staining methods revealed a statistically significant, direct relationship with the viral load (Table 3). A weak positive monotonic correlation was noted with modified Ziehl-Neelsen staining technique(R=0.31, n=250, p<0.05) while moderate positive monotonic correlation was noted with both trichrome (R=0.48, n=250, p<0.05) and auramine staining techniques(R=0.44, n=250, p < 0.05). The presence of coccidian parasitosis diagnosed by each of the staining methods correlated with the CD4 count revealed a statistically significant, indirect relationship (Table 4). A weak negative monotonic correlation was seen with each of the method, the strength of which is more with trichrome(R=-0.35, n=250, p<0.05) followed by auramine(R=-0.33, n=250, p<0.05) then modified Ziehl–Neelsen (R=-0.27, n=250, p<0.05).

 Table 3: Relationship between parasitosis per stain and viral load

Tests	R	P value	interpretation
Modified ZN	0.306	0.001*	Weak, positive, monotonic correlation
Auramine	0.440	0.001*	Moderate positive monotonic correlation
Trichrome	0.481	0.001*	Moderate positive monotonic correlation

R: Spearman coefficient of correlation; \*: P value < 0.05 (i.e. statistically significant); 0.00-0.19 : very weak; 0.2-0.39: weak; 0.4-0.59: moderate; 0.6-0.79: strong;0.8-1.0: very strong

Table 4: relationship between parasitosis per stain andCd4+

Tests	R	P value	Interpretation
Modified ZN	- 0.269	0.001*	Weal negative
			monotonic correlation
Auramine	- 0.326	0.001*	Weak negative
			monotonic correlation
Trichrome	- 0.351	0.001*	Weak negative
			monotonic correlation

R: Spearman coefficient of correlation; \*: Pvalue < 0.05 (i.e. statistically significant); 0.00-0.19 : very weak; 0.2-0.39: weak; 0.4-0.59: moderate; 0.6-0.79: strong;0.8-1.0: very strong

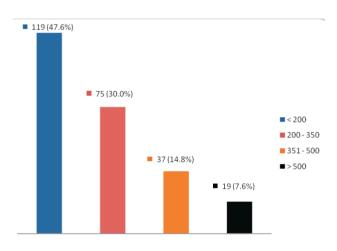

FIGURE 1: CD4+ COUNT RANGE IN TEST SUBJECTS

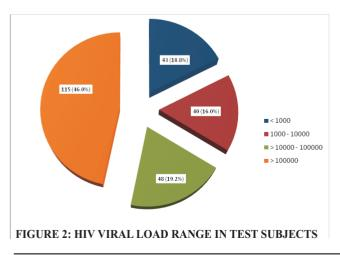

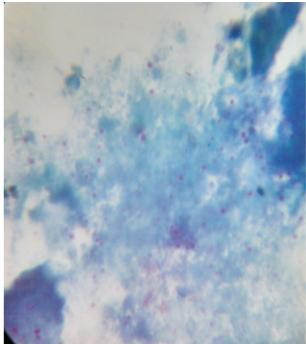

FIGURE 3: MICROGRAPH OF Acid Fast Oocysts on Modified Zeihl Neelsen Stain

#### DISCUSSION

The staining techniques compared in this study were modified Ziehl-Neelsen, auramine and trichrome stains. All the three identified satisfactorily acid fast oocysts in stool of both HIV positive test and HIV negative control. The technique that required shorter time to stain and screen stained slide was the auramine fluorochrome stain. The widely used technique in this environment is the modified Ziehl-Neelsen stain hence the need to compare the other two methods with it. This is because most centres do not have the needed fluorescent microscope required to view auramine stained slide and the trichrome stain is not. readily available and expensive in the study environment. The process of trichrome staining technique is also cumbersome hence not routinely used in most clinical laboratories. The reagents used in the Modified Ziehl-Neelsen staining is however readily available, affordable and cheaper compared to the reagents used in the other staining techniques being reviewed.

This finding is similar to the report of Pakavadee, *et al* in Thailand who compared four methods for staining

*Cryptosporidium* and *Isospora* in stool specimens.<sup>13</sup> the auramine-phenol and modified Ziehl–Neelsen were among the stains compared and they reported that all four methods were found to give satisfactory results. In this study however, MZN was used as a standard against the other two and according to the statistics, the auramine and trichrome staining were found to be more sensitive and specific than the modified Ziehl–Neelsen. We can however say that Trichrome was more sensitive than Auramine. This could be due to the false positive rates associated with MZN because where yeast and other spherical objects staining red can be difficult to discriminate from acid fast oocysts in stool.<sup>14</sup>

The submission of Annam et al was in support of this finding for they found flouorescent microscopy to be more advantageous than the Ziehl-Neelsen for detection of acid-fast bacilli in a study done to correlate the fluorescent microscopy method to the conventional Ziehl-Neelsen method for the detection of acid-fast bacilli.<sup>15</sup> They concluded that the fluorescent microscopy has the advantage of speed and ease of screening and reduces observer fatigue. Rigor and Franco though observed a superiority of the MZN stain above the trichrome stain, hence concluded in their study comparing the modified Ziehl-Neelsen and trichrome in faecal screening for cryptosporidium and isospora, that the modified Ziehl–Neelsen technique is still the most indicated for routine use in clinical analysis laboratories.<sup>16</sup> Despite their submission, they concurred with the fact that the trichrome, if modified, could be a simple and inexpensive technique appropriate for use routinely in the diagnosis of intestinal coccidian. In another study carried out by Rosileia et al to detect *cryptosporidium* oocysts by auramine and Ziehl–Neelsen staining methods, found that auramine has a greater affinity for the cryptosporidium oocyst wall than fuschin used in Ziehl-Neelsen. they concluded that auramine had more advantages over the Ziehl-Neelsen method by being quicker, to perform, and read and ideal for population-based studies.<sup>17,18</sup> The stained slides , if protected from light can last for months and can be later stained by the Ziehl-Neelsen technique.<sup>17,18</sup>

The auramine-rhodamine and indirect immunofluorescence techniques required investment in a fluorescence microscope. The Ziehl-Neelsen technique specimens were however easy to handle and to batch. The technique was relatively inexpensive, though was not as sensitive as the other techniques used in a study carried out in San Franscisco.<sup>19</sup>

Sensitivity of a test, a parameter that assess the presence of disease in diseased population hence its relevance in diagnosis, was noted to be high in trichrome and auramine stains. Specificity on the other hand assesses the absence of disease in those without the disease and is ideal for screening. An ideal test to detect the presence of disease (if truly present) should be highly sensitive and highly specific to rule out the presence of disease if it is not there. For the test group with the disease, a test that has high specificity and sensitivity is required and trichrome and auramine tests have comparable sensitivity and specificity with modified Ziehl-Neelsen. The control group without the disease need a test that is highly specific and the trichrome and auramine tests are also noted to have this characteristic. The higher the predictive value, the more likely a positive test result means disease is present and a negative test result means disease is absent. Hence, for an ideal test to screen out presence of oocyst in non-diseased controls, the test must have a high negative predictive value and to detect the presence of disease in diseased test subjects, a high positive predictive value is required. From the analysis in this study, the auramine and trichrome staining technique has high negative predictive value compared to modified Ziehl-Neelsen when used on population without the disease, and a higher positive predictive value when used on a population with the disease.

Relationship between HIV load and coccidian parasites was similar to the finding from a study carried out in Zaria, Nigeria where a correlation between the presence of coccidian parasites and HIV infection was reported.<sup>20</sup> Likewise, Hafix *et al* in a study carried out in India found out that high parasite load is associated with high plasma viral load and a reduction of the parasite load by instituting antiparasitic therapy significantly lowered the plasma viral load.<sup>21</sup>

# CONCLUSION

Irrespective of the staining method used, coccidian parasites were significantly present in HIV infection. Of all these staining methods however, auramine and trichrome techniques are preferred for screening and diagnosis based on the specificity and sensitivity obtained in this study. Of these two techniques, auramine is preferred due to the ease of staining, faster , less observer fatigue when reporting, less skill required when screening and reporting for the fluorescing oocysts are easily identified and the slide can be stained with modified Ziehl–Neelsen staining technique at a later date.

### RECOMMENDATION

Stool samples from all HIV infected patients presenting with diarrhoea are to be screened for coccidian parasites using the fluorochrome auramine.

### **CONFLICT OF INTEREST**

The authors have declared that there is no conflict of interest.

### REFERENCES

- 1. USAIDS (2015) fact sheet: 2014 statistics. Available at <u>http://www.avert.org/global-hiv-and-aids-</u> statistics. Assessed on 15/09/16
- UNAIDS Gap Report 2016. Available at http://www.avert.org/professionals/hiv-aroundworld/sub-saharan-africa/nigeria. Assessed on 15/09/16
- Michael C. 2012. Diarrhoea remains a common problem in people with HIV. Available at <u>http://www.aidsmap.com/Diarrhoea-remains-acommon-problem-in-people-with-HIV/page/2418148/</u>. Assessed on 15/09/16
- 4. Basak S, Bose S, Mallick S K, Ghosh AK. Intestinal Parasitic Infections in HIV Seropositive Patients –A Study. Journal of Clinical and Diagnostic Research [serial online] 2010 June [cited: 2016 Sep 15]; 4 : 2 4 3 3 - 2 4 3 7 . A v a i l a b l e f r o m <u>http://jcdr.in/back\_issues.asp?issn=0973-709x&year=2010&month=June&volume=4&issue =3&page=2433-2437&id=753</u>

- Washington CW, Stephen DA, William MJ, Elmer WK, Paul CS and Gail LW. Koneman's color Atlas and Textbook of Diagnostic Microbiology, 6th ed. Baltimore:Lippincott Williams & Wilkins; 2006. Parasitology: p1267.
- Current WL, Owen RL. Cryptosporidiosis and microsporidiosis. In: Farthing MJG, Keusch FT, eds: Enteric Infection: Mechanisms, Manifestations and Management. London: Chapman &Hall Medical,1989:223-249.
- Rachel MC, David PC. The pathogenic Enteric protozoa: Giardia, Entamoeba, Cryptosporidium and cyclospora. Volume 8. Boston: Kluwer Academics;2004.Epidemiology and Strain Variation of cryptosporidium:27p
- Enrique Chacon-Cruz. Intestinal Protozoal Diseases M e d i c a t i o n . 2 0 1 4 . a v a i l a b l e a t <u>http://emedicine.medscape.com/article/999282-</u> <u>medication</u>. Accessed on 15/09/16
- 9. <u>Cryptosporidium infection</u>. 2014. Available at <u>http://www.mayoclinic.org/diseases-conditions/cryptosporidium/basics/treatment/con-20030375</u>. Accessed on 15/09/16
- Chalmers RM, Campbell BM, Crouch N, Charlett A, Davies AP. Comparison of diagnostic sensitivity and specificity of seven *Cryptosporidium* assays used in the UK. *J Med Microbiol*, 60 (2011), pp. 1598–1604.
- Ghaffaria S, Kalantari N. Recognition of Cryptosporidium oocysts in fresh and old stool samples: comparison of four techniques. Asian Pacific Journal of Tropical Biomedicine, 2014.4(2):S570-S574
- Elgun G, Koltas IS. Investigation of *Cryptosporidium spp.* antigen by ELISA method in stool specimens obtained from patients with diarrhoea. *Parasitol Res*, 108 (2011), pp. 395–397.
- Pakavadee S, Somsak P. Comparism of four methods for staining Cryptosporidium and Isospora oocyst in stool specimens.1995.*Chiang Mai Medical Bull*;34(3):99-104.
- Khurana S, Sharma P., Sharma A., Malla N. Evaluation of Ziehl–Neelsen staining, Auramine Phenol staining, Antigen detection enzyme linked immunosorbent assay and polymerase chain reaction,

for the diagnosis of intestinal cryptosporidiosis. *Trop Parasitol.* 2012; **2**:20-3.

- Annam V, Kulkarni MH, Puranik RB. Comparism of the modified fluorescent method and conventional Ziehl–Neelsen method in the detection of acid-fast bacilli in lymphnode aspirates. *Cytojournal*. 2009.18(6):13
- 16. Rigo CR, Franco RM. Comparism between the modified Ziehl-Neelsen and acid-fast-trichrome methods for faecal screening of *Cryptosporidium parvum and Isospora belli. Rev Soc Bras Med Trop.*2002;35(3):209-14
- Rosieleila MD, Sandra MT, Camila RA, Larissa AD, Paula RA, Carla CC. Detection of cryptosporidium oocyst by auramine and Ziehl-Neelsen staining methods. *Parasitol Latinoam*. 2006,61:117-120.
- Taboada JL, Crego AM, Casal JF, Cruz AL. Cryptosporidium. Un Protozoo associado Al Sida. Santiago de Compostela.1993;126.

- Petersen C. Cryptosporidiosis, Cyclosporiasis, and Isosporiasis in the Setting of HIV Infection. HIV InSite Knowledge Base Chapter.1998. available at http://hivinsite.ucsf.edu/InSite?page=kb-05-04-01#S2.5X. assessed on 16/09/16
- Aminuand M., Yakubu Y.E. Prevalence of asymptomatic intestinal coccidian parasite infections among non-diarrhoeic HIV-positive children in Zaria, Nigeria. S. Afr. J. Sci. [Internet]. 2008 Oct [cited 2016 Sep 15]; 104(9-10): 348-350. Available from:
- 21. Hafiz Ahmad, Samantaray J.C., Dar L, Vajpayee M and Sinha S. Scientific Tracks Abstracts: treatment of parasitic infection in HIV1 co-infected patients decrease HIV plasma load. *J Clin Exp Pathol*. DOI: 10.4172/2161-0681.S1.008. available at <u>http://www.omicsonline.org/proceedings/treatmentof-parasitic-infection-in-hiv1-coinfected-patientsdecrease-hiv-plasma-load-9218.html</u>