Original Article

Assessment of Muscular Stiffness in Children with Duchenne Muscular Dystrophy using Real-Time Elastography

G Güngör, O Güngör¹, MS Menzilcioğlu²

Department of Radiology, School of Medicine, ¹Department of Pediatric Neurology, School of Medicine, Pamukkale University, Denizli, ²Department of Radiology, School of Medicine, Gaziantep University, Gaziantep, Turkey

Received:

21-Oct-2024; **Revision:** 22-Dec-2024; **Accepted:** 27-Dec-2024; **Published:** 27-Mar-2025 **Background:** Imaging modalities, such as ultrasonography (USG), can be used to evaluate and monitor the musculoskeletal system during the clinical progression of Duchenne muscular dystrophy (DMD). **Aim:** This study aimed to measure passive muscle stiffness in children with Duchenne muscular dystrophy and to compare these measurements with those of healthy children. **Methods:** Patients with DMD were evaluated clinically (age, clinical functional score, timed Gover score), serum creatine kinase level, B-mode ultrasonography, and real-time tissue elastography imaging. **Results:** A total of 64 boys were included in this study. The medial and lateral gastrocnemius muscle strain ratio in patients with DMD was significantly bigger than that in the control group (medial; 1.66 ± 1.23 vs 0.81 ± 0.16 , P < 0.001, lateral; 1.49 ± 0.52 vs 0.85 ± 0.16 , P < 0.001). **Conclusion:** The strain ratios of the medial and lateral gastrocnemius muscular dystrophy than in the controls, indicating that ultrasound elastography may be beneficial for diagnosis and follow-up.

Keywords: Children, Duchenne muscular dystrophy, strain ratio, ultrasound elastography

INTRODUCTION

Duchenne muscular dystrophy (DMD) is an X-linked precessive and fatal neuromuscular condition that is among the most prevalent neuromuscular disorders encountered in childhood. DMD is characterized by the absence or mutation of dystrophin, a glycoprotein complex integral that preserves the integrity of the muscle membrane.^[1,2] The early stages of the disease include muscle damage, repair, and inflammatory responses, followed by irreversible fat infiltration.^[3]

Although the clinical functional score (CFS) system has been devised for evaluating muscle strength in individuals with DMD, it faces certain constraints, particularly when dealing with noncooperative children. Elevated serum creatine kinase (CK) levels are often detected in these patients but are unreliable markers of disease activity.^[1] Because the sampling area is limited in muscle biopsy, information about the whole muscle cannot be obtained, and repeated muscle biopsies are impractical, particularly for children. For this reason, it is essential to have a noninvasive technique to

| Access this article online | | | |
|----------------------------|-------------------------------|--|--|
| Quick Response Code: | Website: www.njcponline.com | | |
| | DOI: 10.4103/njcp.njcp_713_24 | | |
| | | | |

follow the treatment response and quantify the disease status. $^{\left[4,5\right] }$

Imaging modalities, such as ultrasonography (USG), are used to evaluate and monitor the musculoskeletal system during the clinical progression of DMD.^[6,7] Muscle USG can be used in many patients with DMD and suspected DMD and can be a useful biological marker for intermittent assessment of disease progression.^[1] Computed tomography (CT) scans only show abnormalities, such as fat infiltration, edema, and atrophy, but they cannot differentiate fibrosis from healthy muscle tissue. In cases of neuromuscular disorders, particularly when edema is present, magnetic resonance imaging (MRI) is more sensitive than CT in detecting changes.^[8] Another reliable technique used to measure the amount of fat in muscle tissue, also called

Address for correspondence: Dr. G Güngör, Department of Radiology, School of Medicine, Pamukkale University, 20070, Denizli, Turkey. E-mail: drgulaygungor@gmail.com

This is an open access journal, and articles are distributed under the terms of the Creative Commons Attribution-NonCommercial-ShareAlike 4.0 License, which allows others to remix, tweak, and build upon the work non-commercially, as long as appropriate credit is given and the new creations are licensed under the identical terms.

For reprints contact: WKHLRPMedknow_reprints@wolterskluwer.com

How to cite this article: Güngör G, Güngör O, Menzilcioğlu MS. Assessment of muscular stiffness in children with Duchenne muscular dystrophy using real-time elastography. Niger J Clin Pract 2025;28:232-6.



the three-point Dixon MRI technique, has been used as a follow-up tool for DMD.^[9] Elastography is a quantitative USG technique, and there are two main techniques of sonoelastography: strain elastography (also known as real-time tissue elastography [RTE]) and shear wave elastography (SWE). RTE uses mild tissue compression using an ultrasound transducer. Compression is applied to form a stretch in live tissues, followed by RTE, which shows the real-time map of the strain distribution within tissues.^[10]

RTE was chosen over SWE in this study due to its practicality, accessibility, and suitability for the study population. Unlike SWE, which requires more advanced equipment and may involve higher costs, RTE offers real-time visualization of strain distribution, making it particularly effective for dynamic assessments in pediatric patients. Additionally, RTE is less sensitive to motion artifacts, an important consideration when working with children who may have difficulty remaining still during imaging procedures. Its ability to provide immediate, qualitative insights into muscle stiffness aligns well with the study's objective to investigate muscle elasticity changes in DMD. These advantages make RTE a cost-effective and efficient option for the evaluation of muscle stiffness in clinical and research settings.

The objective of this study was to compare muscle stiffness using RTE between children with DMD and healthy children, and to investigate the hypothesis that gastrocnemius muscle (GCM) stiffness may be higher in children with DMD.

Methods

Written informed consent and verbal consent were obtained from all the participants and/or their parents before participation in the study. This study was approved by the university ethics committee (approval number: 25.07.18/132). This study was conducted in accordance with the principles of the Declaration of Helsinki.

Study design

Thirty-four children with DMD were recruited from the Department of Paediatric Neurology. Thirty-four sex- and age-matched healthy controls volunteered to participate in the study after the clinical evaluation. All participants with a history of orthopedic surgery or trauma to the lower extremities and children who could not tolerate the prone position required for USG were excluded from the study. Patients diagnosed with DMD underwent lower extremity performance tests. Each child underwent clinical evaluation conducted by a pediatric neurologist (O.G., a specialist in pediatric neurology with a decade of experience). Patient age, GCM CFS score, and timed Gover score (TGS) were evaluated. CFS was determined using the Medical Research Council scale, ranging from grade 1 (normal function) to 8 (severe dysfunction).^[11] CFS of the GCM was evaluated in children older than four years (28 patients). TGS, which is the time required for the patient to stand up from a sitting position, was evaluated in seconds. TGS was measured in only 15 patients who were cooperative for clinical assessment and had mild dysfunction (CFS grade 1–3). Serum CK levels were obtained from all patients with DMD.

Imaging assessments

All participants underwent USG and RTE (Aplio 400, Toshiba Medical Systems Corporation, Otawara, Japan) with a 12 MHz linear array transducer to quantitatively measure the strain of the bilateral medial and lateral GCM with longitudinal scans. The ultrasound probe was placed in the thickest muscle belly to scan the central regions of medial and lateral GCM.

All measurements were conducted separately for various participants according to a standardized protocol by one of the two radiologists (G.G. and M.S.M.), each with 14 and 15 years of experience, respectively. The inter-rater reliability, determined by intra-class correlations between the two evaluators, was 0.915 for the five participants. In the elastogram, regions of low strain are represented in red, whereas those of high strain appear in blue. At each measurement time point, three RTE images were chosen for analysis. Measurements were performed during the decompression phase. A circular region of interest (ROI) with a diameter of 4 mm was used to measure the strain ratio (SR) within the muscle belly of interest. In every patient, the ROI within the medial or lateral GCM (A) was compared with the ROI of the nearby subcutaneous fatty tissue (B), and SR (B/A) was automatically computed. Mean values were derived from each of the three images. Subcutaneous fat is predominantly depicted as a mosaic of green and red colors, whereas areas of the affected muscle (M) appear stiffer and are denoted by blue [Figure 1].

Statistical analysis

The data underwent Statistical analysis was performed using the SPSS software (version 25.0; SPSS Inc., Chicago, IL, USA). Statistical significance was set at P < 0.05. Descriptive statistics are presented as numbers (n), percentages (%), and means \pm standard deviation (SD). If the assumptions for parametric tests were met, an independent samples *t*-test was used to assess the differences between the independent groups. In cases where parametric test assumptions were not met, the Mann–Whitney U test was used to compare independent group variances. Differences between categorical variables were analyzed using the Chisquare test. Correlation analysis was conducted using Spearman's rank correlation to assess relationships between continuous variables.

RESULTS

This study included 68 male participants comprising 34 children diagnosed with DMD and 34 healthy children. In comparison with healthy children, no significant differences were observed in age or BMI between the two groups. Among the 34 DMD participants, 21 (61.7%) were ambulatory at the time of the study. Steroid treatment was administered to 23 participants (67.6%), with the maximum duration of therapy not exceeding one year. The steroid dosage was standardized at 0.5 mg/kg/day. Only 15 participants (44%) were receiving physical therapy, which was lower than expected due to issues such as problems with health insurance coverage, difficulties in accessing physical therapy centers, and the recent diagnosis of some patients. None of the participants were involved in

Table 1: Demographic characteristics, the thickness, and strain ratio of medial and lateral gastrocnemius muscle (GCM) of children with DMD compared to healthy

| children | | | | |
|--------------------------|------------------|------------------|--------|--|
| | Patient (n=34) | Control (n=34) | р | |
| | mean±std. dev | mean±std. dev | | |
| Year | 82.12±45.75 | 81.82±46.73 | p>0.05 | |
| BMI | 21.03 ± 1.65 | 21.05 ± 1.5 | p>0.05 | |
| Lateral GCM thickness | 16.11 ± 6.48 | 9.73±2.15 | p<0.05 | |
| Medial GCM thickness | 20.25±6.34 | 13.88 ± 3.33 | p<0.05 | |
| Lateral GCM strain ratio | $1.49{\pm}0.52$ | 0.85 ± 0.16 | p<0.05 | |
| Medial GCM strain | 1.66 ± 1.23 | 0.81 ± 0.16 | p<0.05 | |
| ratio | | | | |

Statistical significance was (p<0.05). BMI: body mass index p for normally distributed variables (year, BMI, and GCM thickness) were calculated using independent samples t-test. p for non-normally distributed variables (GCM strain ratios) were calculated using the Mann–Whitney U test

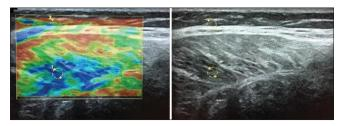

Figure 1: Real-time elastogram of gastrocnemius muscle from a sevenyear-old boy with Duchenne muscular dystrophy. A real-time elastogram of the gastrocnemius muscle shows that unaffected areas (green/red) at the periphery of the muscle (m) are softer than the dystrophic muscle (blue). The subcutaneous fat (f) appears green/red

234

clinical trials for the rapeutic interventions (all P > 0.05). The mean CK level was 7250.31 ± 3200 IU/L.

In patients with DMD, there was an increase in the thickness of both the medial and lateral GCM compared to that in the control group. A significant difference was observed in SR between children with DMD and healthy children. Patients with DMD exhibited higher SRs in medial and lateral GCM than those in the healthy group. Table 1 presents a comparison of the demographic characteristics, thickness, and SR of the medial and lateral GCM between children with DMD and healthy children [Table 1]. There was also no association between the SR of the medial and lateral GCM and CFS [Figure 2].

DISCUSSION

Here, we present RTE imaging findings of the GCM in patients with DMD and compare muscle elasticity with that in healthy children. The objective of this study was to examine whether RTE, used to measure lower limb muscle (GCM) stiffness, could serve as a promising noninvasive biomarker for exploring the long-term pathophysiology of lower limb muscles and monitoring lower limb function in children with DMD. We hypothesized that employing RTE to assess lower limb muscle stiffness would distinguish between individuals with DMD and healthy individuals. Our results established that the strain rates of the medial and lateral GCM were greater in DMD patients than in controls and that muscle stiffness increased among patients with DMD. These findings indicate that ultrasound elastography may be beneficial for diagnosis and followup even in very young children. In addition, we detected a strong correlation between the age of DMD patients

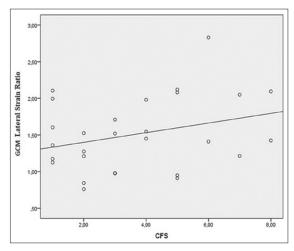

Figure 2: The graph shows the correlation between the strain ratio of the lateral gastrocnemius muscle (GCM) and the clinical functional score (CFS) in 28 patients. There was no significant correlation observed (r = 0.12, p = 0.52)

and GCM thickness. However, it is impossible to determine whether this result occurred as a result of the natural course and stage of the disease, or an increase in muscle thickness during growth.

We hypothesized that the increased stiffness identified in the GCM of children with DMD is likely a consequence of increased fibrosis within the muscle. Previous muscle biopsy studies have demonstrated that increased fibrosis has been detected in the muscles of children with DMD.^[12] Lacourpaille et al.^[13] utilized SWE and identified that patients with DMD showed increased stiffness in the upper limb muscles compared to healthy controls of a similar age. On the flip side, Lin et al.^[5] observed a reduction in biceps muscle stiffness among adolescent DMD patients in comparison with their healthy counterparts. This may be explained by increased intramuscular fat infiltration in the later stages of DMD.^[14,15] This idea is supported by previous quantitative MRI and MR spectroscopy investigations showing increased fat fraction in the upper limb muscles of DMD patients compared to healthy children of a similar age.^[14,16,17] Pichiecchio et al.^[18] explored SWE and MRI abnormalities in untreated preschoolers with DMD. Their research, utilizing SWE on specific lower limb muscles, uncovered increased muscle stiffness in DMD patients compared to healthy controls. However, because of the exceedingly limited sample size (consisting of only five patients), they refrained from establishing correlations between elastography and MRI findings.

Muscle USG imaging for the diagnosis of neuromuscular disorders in children can also characterize the pattern of involvement of the affected muscles, which may suggest or confirm the diagnosis. The usefulness of these patterns in distinguishing specific neuromuscular disorders remains controversial. However, it should be noted that these patterns depend on the observer's visual evaluation.^[19] Assessing passive muscle stiffness using ultrasound elastography may be the most straightforward technique; however, it is essential to conduct this procedure in a standardized fashion. In this technique, the reliability of the measurements may be influenced by the movement of the transducer probe.^[20]

Our findings must also be interpreted in the context of potential confounding factors. For instance, while steroid therapy was standardized at 0.5 mg/kg/day with a maximum duration of one year, its impact on muscle stiffness and elasticity could not be fully disentangled from the observed results. Similarly, fewer participants receiving physical therapy than anticipated—due to logistical and insurance issues—may have influenced the overall muscle elasticity findings. Age and the timing of disease onset are additional variables that were known but were not included in the analysis due to the limited sample size, which made subgrouping challenging. However, these factors could play a role in the progression of muscle stiffness and warrant further investigation in studies with larger cohorts. Future studies should incorporate these factors into their design and analyses to better understand their contributions.

Muscle weakness is a common trait observed in DMD patients. However, the sensitivity of identifying the degenerative effects of DMD varies among the different muscle groups. This could be partially attributed to the progression from proximal to distal regions, which is characteristic of the natural evolution of the disease.^[17] Concordantly, various biomechanical factors affect muscle strength in a different manner than DMD, including the muscle size, structure, type, and efficiency of force transmission.

Further studies are needed to investigate RTE's specificity and clinical value of RTE for the diagnosis and follow-up of neuromuscular diseases. Future long-term studies on children with DMD should focus on imaging various muscle groups and on age-dependent assessments of strength and function. In addition, these studies should include larger sample sizes and assess interobserver reliability according to USG and SE experience. This assessment may help clinicians to detect changes in muscle stiffness earlier, thus preventing joint deformities and extending autonomy.

This study has certain limitations. First, the number of patients with DMD and healthy subjects included in the study was relatively small, and our small sample size may have limited the statistical power. Second, only one muscle group was included in the study. Third, although we assessed the muscle stiffness and injury to the GCM core, the degree of change in these parameters may vary by region within a single muscle. Fourth, elastography is influenced by user proficiency, entails a learning curve to some extent, and is susceptible to technical issues arising from variations in the pressure applied during the freehand technique that can affect image reproduction. In order to reduce the impact of this difficulty, one physician carried out all USG and strain elastography scans. Furthermore, standardizing the USG protocol and preserving all system settings fixed may negate the effect of system settings. We standardized the window depth and width for medial and lateral GCM. These efforts may provide a better inter-class correlation coefficient in repeat elastography and strain ratio measurements. Another limitation is the lack of comparison of our findings with the parameters of the reference standards, such as histological and electromyographic findings.

In conclusion, ultrasound elastography may soon evolve as a tool that complements conventional imaging techniques rather than replacing anything that is currently a standard procedure. In general, our results indicate that strain elastography is a sensitive and noninvasive technique for the quantification of muscle stiffness increase in patients with DMD. Ultrasound elastography may alert physicians to the imminent functional decline in progressive muscle disorders. Therefore, it appears to be a valuable approach for assessing DMD.

Ethical compliance

All procedures performed in this study involving human participants were in accordance with the ethical standards of the institution. Ethical approval (25.07.18/132) was obtained from the Clinical Research Ethics Committee. The 1964 Declaration of Helsinki and its later amendments or comparable ethical standards were observed.

Data access statement

Research data supporting this publication are available from the drgulaygungor@gmail.com

Financial support and sponsorship

Nil.

Conflicts of interest

There are no conflicts of interest.

References

236

- Vill K, Sehri M, Müller C, Hannibal I, Huf V, Idriess M, et al. Qualitative and quantitative muscle ultrasound in patients with Duchenne muscular dystrophy: Where do sonographic changes begin? Eur J Paediatr Neurol 2020;28:142-150.
- Elasbali AM, Al-Soud WA, Anwar S, Alhassan HH, Adnan M, Hassan MI. A review on mechanistic insights into structure and function of dystrophin protein in pathophysiology and therapeutic targeting of Duchenne muscular dystrophy. Int J Biol Macromol 2024;264:130544.
- Lin CW, Tsui PH, Lu CH, Hung YH, Tsai MR, Shieh JY, et al. Quantifying lower limb muscle stiffness as ambulation function declines in Duchenne muscular dystrophy with acoustic radiation force impulse shear wave elastography. Ultrasound Med Biol 2021;47:2880-9.
- Polavarapu K, Manjunath M, Preethish-Kumar V, Sekar D, Vengalil S, Thomas P, *et al.* Muscle MRI in Duchenne muscular dystrophy: Evidence of a distinctive pattern. Neuromuscul Disord 2016;26:768-74.
- Lin CW, Shieh JY, Tsui PH, Chen CL, Lu CH, Hung YH, et al. Acoustic radiation force impulse shear wave elastography quantifies upper limb muscle in patients with Duchenne muscular dystrophy. Ultrason Sonochem 2023;101:106661.

- Cornelson SM, Ruff AN, Perillat M, Kettner NW. Sonoelastography of the trunk and lower extremity muscles in a case of Duchenne muscular dystrophy. J Ultrasound 2021;24:343-7.
- Pigula-Tresansky AJ, Wu JS, Kapur K, Darras BT, Rutkove SB, Anthony BW. Muscle compression improves reliability of ultrasound echo intensity. Muscle Nerve 2018;57:423-9.
- Aivazoglou LU, Guimarães JB, Link TM, Costa MAF, Cardoso FN, de Mattos Lombardi Badia B, *et al.* MR imaging of inherited myopathies: A review and proposal of imaging algorithms. Eur Radiol 2021;31:8498-512.
- 9. Wren TA, Bluml S, Tseng-Ong L, Gilsanz V. Three-point technique of fat quantification of muscle tissue as a marker of disease progression in Duchenne muscular dystrophy: Preliminary study. AJR Am J Roentgenol 2008;190:W8-12.
- Klauser AS, Miyamoto H, Bellmann-Weiler R, Feuchtner GM, Wick MC, Jaschke WR. Sonoelastography: Musculoskeletal applications. Radiology 2014;272:622-33.
- Wijekoon N, Gonawala L, Ratnayake P, Amaratunga D, Hathout Y, Mohan C, *et al.* Duchenne muscular dystrophy from brain to muscle: The role of brain Dystrophin isoforms in motor functions. J Clin Med 2023;12:5637.
- Cardone N, Taglietti V, Baratto S, Kefi K, Periou B, Gitiaux C, et al. Myopathologic trajectory in Duchenne muscular dystrophy (DMD) reveals lack of regeneration due to senescence in satellite cells. Acta Neuropathol Commun 2023;11:167.
- Lacourpaille L, Hug F, Guével A, Péréon Y, Magot A, Hogrel JY, *et al.* Non-invasive assessment of muscle stiffness in patients with Duchenne muscular dystrophy. Muscle Nerve 2015;51:284-6.
- Forbes SC, Arora H, Willcocks RJ, Triplett WT, Rooney WD, Barnard AM, *et al.* Upper and lower extremities in Duchenne muscular dystrophy evaluated with quantitative MRI and proton MR spectroscopy in a multicenter cohort. Radiology 2020;295:616-25.
- Sherlock SP, Zhang Y, Binks M, Marraffino S. Quantitative muscle MRI biomarkers in Duchenne muscular dystrophy: Cross-sectional correlations with age and functional tests. Biomark Med 2021;15:761-73.
- Willcocks RJ, Triplett WT, Forbes SC, Arora H, Senesac CR, Lott DJ, *et al.* Magnetic resonance imaging of the proximal upper extremity musculature in boys with Duchenne muscular dystrophy. J Neurol 2017;264:64-71.
- Ricotti V, Evans MR, Sinclair CD, Butler JW, Ridout DA, Hogrel JY, *et al.* Upper limb evaluation in Duchenne muscular dystrophy: Fat-water quantification by MRI, muscle force and function define endpoints for clinical trials. PLoS One 2016;11:e0162542.
- Pichiecchio A, Alessandrino F, Bortolotto C, Cerica A, Rosti C, Raciti MV, *et al.* Muscle ultrasound elastography and MRI in preschool children with Duchenne muscular dystrophy. Neuromuscul Disord 2018;28:476-83.
- Gonzalez NL, Hobson-Webb LD. Neuromuscular ultrasound in clinical practice: A review. Clin Neurophysiol Pract 2019;4:148-63.
- Billy J, Bensamoun SF, Mercier J, Durand S. Applications of ultrasound elastography to hand and upper limb disorders. Hand Surg Rehabil 2024;43:101636.