CASE REPORT

Case report of giant sialolith (megalith) of the Wharton's duct

MM Omezli, F Ayranci, E Sadik¹, ME Polat²

Departments of Oral and Maxillofacial Surgery and ¹Oral and Maxillofacial Radiology, Faculty of Dentistry, Ordu University, 52100 Ordu, ²Department of Oral and Maxillofacial Surgery, Faculty of Dentistry, Ataturk University, 25240 Erzurum, Turkey

Abstract

Sialolithiasis is the most common disease of salivary glands. Its estimated frequency is 1.2% in the adult population. Sialoliths most commonly occur in the submandibular glands. The sublingual gland and minor salivary glands are rarely affected. The sialolith usually measures from 1 to <10 mm. Giant sialoliths are classified as those exceeding 15 mm in any one dimension. In literature, large sialoliths or megalith (>15 mm) of Wharton's duct have rarely been reported. This case report describes a patient presenting with an unusually large sialolith (megalith) of Wharton's duct, which was 37 mm × 16 mm in the size, the subsequent patient management, the etiology, diagnosis, and its treatment.

Key words: Calculi, megalith, sialolith, submandibular, Wharton's duct

Date of Acceptance: 15-Nov-2015

Introduction

Sialolithiasis is the most common disease of the salivary glands characterized by the development of salivary stones, known as calculi or sialoliths, in the salivary ducts or in the affected salivary gland. [1-3] Its estimated frequency is 1.2% in the adult population. Males are affected twice as much as female patients. [2,4] Sialolithiasis occur most commonly between the third and sixth decades of life, and only 3.0% of all sialolithiasis cases occur in the pediatric population. [5] More than 80.0% of salivary sialoliths occur in the submandibular gland or in its duct, whereas 5.0–20.0% are found in the parotid gland. The sublingual gland and minor salivary glands are rarely (1.0–2.0%) affected. [1,2] The submandibular gland is most frequently involved because of its longer course and

the angulation of Wharton's duct. Sialolithiasis is clinically characterized by local pain and swelling, reduced salivary flow, restricted mouth opening, and purulent discharge. The swelling is usually correlated to meals when salivary secretion is enhanced. [6-8] Small sialoliths can be spontaneously expelled through the stimulation of the salivary flow by performing local massage or the administration of sialogogues. However, multiple or massive sialoliths often require major surgical procedures, such as lithotripsy, sialadenectomy, and sialotomy. [6,9] The size of sialoliths may vary from less than 1 mm to a few cm in largest diameter, with most sialoliths being <10 mm in size. [3,5,10] In literature, giant sialoliths are classified as those exceeding 35 mm in any one dimension. [3] A giant sialoliths (megalith) (>35 mm) in the submandibular duct have rarely been reported.

In this case report, the clinical, radiological findings, and surgical treatment of an unusually large sialolith (megalith)

Address for correspondence:

Dr. F Ayranci,

Department of Oral and Maxillofacial Surgery, Faculty of Dentistry, Ordu University, 52100 Ordu, Turkey.

E-mail: dtfayranci@hotmail.com

Access this article online

Quick Response Code:

Website: www.njcponline.com

DOI: 10.4103/1119-3077.179273

This is an open access article distributed under the terms of the Creative Commons Attribution-NonCommercial-ShareAlike 3.0 License, which allows others to remix, tweak, and build upon the work non-commercially, as long as the author is credited and the new creations are licensed under the identical terms.

For reprints contact: reprints@medknow.com

How to cite this article: Omezli MM, Ayranci F, Sadik E, Polat ME. Case report of giant sialolith (megalith) of the Wharton's duct. Niger J Clin Pract 2016;19:414-7.

of submandibular gland duct (37 mm \times 16 mm in the size) is presented.

Case Report

A 35-year-old man presented to Ordu University, Faculty of Dentistry, Department of Oral and Maxillofacial Surgery for painful and persistent purulent discharge from unilateral submandibular ducts despite medical therapy. The patient

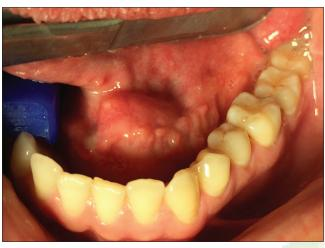

Figure 1: Preoperative intraoral photograph showing a swelling at the region of the left Wharton's duct

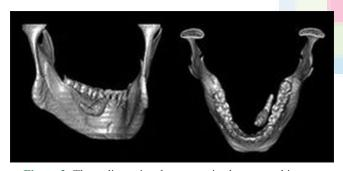

Figure 3: Three-dimensional computerized tomographic-scan shows large sialolith localized within the left Wharton's duct

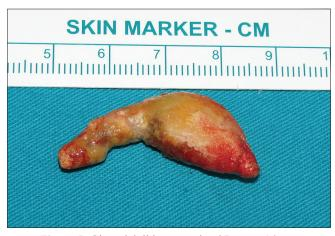

Figure 5: Giant sialolith, measuring 37 mm × 16 mm

had no other significant medical history. In addition, in patient, there are no medical conditions associated with the formation of sialolith. On examination, there was a tense and sensitive submandibular salivary gland and visible swelling in the anterior part of the left side of the mouth floor [Figure 1]. Computerized tomographic (CT) scan and radiographs were obtained. The radiograph showed an elongated radiopaque structure superimposed on the left

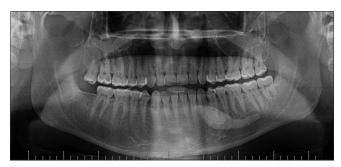

Figure 2: Panoramic radiograph shows large radiopaque mass at the left mandibular area

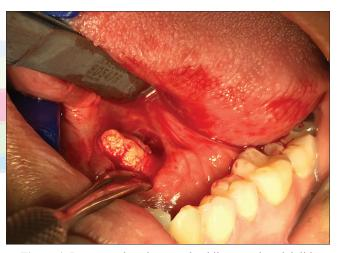

Figure 4: Intraoperative photograph while removing sialolith

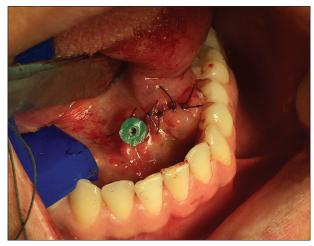

Figure 6: The duct cannulated with a catheter for purulent discharge

premolar areas [Figure 2]. A three-dimensional CT scan of the mandibular region showed the presence of a cylindrical and elongated sialolith located within the left Wharton's duct [Figure 3].

Following an informed consent, the sialolith was removed via intraoral approach under general anesthesia [Figure 4]. The incision was performed directly over the sialolith to expose it. In order to move the sialolith close to the incision, upward, and medial pressure was applied to the submandibular gland. The sialolith was carefully dissected from the floor of the mouth. Examination showed a hard, vellow, elongated stone-dimensions 37 mm long and 16 mm wide [Figure 5]. Following removal of stone, a drainage catheter was inserted into the duct for purulent discharge from submandibular gland [Figure 6]. An antibiotics (amoxicillin + clavulanate, 2000 mg/day), and an analgesic (naproxen sodium, 1100 mg/day) were prescribed postoperatively for 5 days. The drainage catheter was removed after 24 h. Reassessment of the patient took place on the 7th postoperative day. The left submandibular gland was found to be normal, and a clear salivary flow from the healed duct was observed.

Discussion

Sialolithiasis is the most common disease of the salivary glands and a major cause of salivary gland dysfunction. It is estimated that it affects 12 in 1000 of the adult population. The sialoliths can occur at any age, but it appears more frequently in patients in the third to sixth decades of life; sialolithiasis in children is considered rare. According to Bodner and Sheva, as the patient grows older and consumes more medication, in many cases, reduced secretory activity, alterations of electrolyte concentrations, impairment of glycoprotein synthesis, and structural deterioration of cell membranes of the salivary glands are seen. Thus, all of these may contribute to the underlying mechanisms for the higher incidence of calculi among the elderly.

The exact etiology and pathogenesis of salivary calculi are largely unknown. However, it is believed that salivary calculi develop as a result of deposition of calcium salts around a nidus of bacteria, mucus, or desquamated cells. [2,4] Salivary stagnation, increased alkalinity and calcium content of the saliva, inflammation or infection of the salivary duct or gland, and physical trauma to the salivary duct or gland may predispose to calculus formation. [4] The deposition of salivary calculi is not associated with systemic diseases involving calcium metabolism. [5] Submandibular gland sialolithiasis is the most common (80.0–90.0%), followed by parotid gland sialolithiasis (5.0–20.0%). [8] It is explained by the fact that the saliva of the submandibular gland is more alkaline, has an increased concentration of calcium

and phosphate, and has a higher mucous content than saliva of the parotid and sublingual glands. In addition, the submandibular excretory duct is wider in diameter and longer than the Stensen's duct, and the salivary flow in the submandibular gland is against gravity.^[3,5]

The submandibular sialolith typically causes increasing obstruction of salivary secretion, which leads to swelling, pain and infection of the gland, and finally requires surgical intervention.^[1,10] The swelling is usually worsened by meals. This is explained by an elevated intraglandular pressure resulting from an increased salivary secretion in the obstructed gland by the sight and smell of food. [8] However, if the duct adjacent to the sialolith is able to dilate, allowing normal secretion of saliva around the stone, it might be asymptomatic and thus allowing the growth of a giant calculus eventually.[1,10] In other words, the ability of a sialolith to grow and become a giant sialolith depends mainly on the ability of the duct to dilate to accomodate the stone. Sialoliths are generally small and measure from 1 to <10 mm. They rarely measure more than 15 mm. Giant sialoliths are rare and are defined as having the size of 35 mm or larger. [3] Lustmann et al. [8] reported that sialoliths in 78.8% of the cases in their study measured <10 mm account while those measuring 10-15 mm and >15 mm, respectively accounted for 13.6% and 7.65% of their cases. Giant sialoliths of the submandibular duct (>35 mm) have been very rarely reported in the literature. [2,10]

The treatment objective of giant sialoliths, as for the standard-sized calculi, is the restoration of normal salivary secretion. Different treatment options may be selected according to the size and location of the sialolith.[2] The sialolith should be removed with a minimally invasive procedure, usually through a transoral sialolithectomy, to avoid morbidity associated with sialadenectomy. [1,4,5,10] As in our patient, whenever the sialolith can be palpated intraorally, the best option is to remove it through an intraoral approach. [2,5,10] The ability to palpate the calculus, regardless of its location or size, is considered to be the most important factor in the successful transoral removal of the stone. [10] However, submandibular gland excision is recommended in cases of intra-glandular sialoliths, which are inaccessible via a transoral approach. [8] Conservative methods of treatment such as extraction with sialographic control using the sialoendoscope, laser intraductal lithotripsy, extracorporeal shock wave lithotripsy, and piezoelectric surgery techniques should be considered as an alternative to surgical excision, in particular for little sialoliths.^[9]

Financial support and sponsorship Nil.

Conflicts of interest

There are no conflicts of interest.

Omezli, et al.: Unusually large sialolith

References

- Bodner L. Giant salivary gland calculi: Diagnostic imaging and surgical management. Oral Surg Oral Med Oral Pathol Oral Radiol Endod 2002;94:320-3.
- Iqbal A, Gupta AK, Natu SS. Unusually large sialolith of Wharton's duct. Ann Maxillofac Surg 2012;2:70-3.
- Ledesma-Montes C, Garcés-Ortíz M, Salcido-García JF, Hernández-Flores F, Hernández-Guerrero JC. Giant sialolith: Case report and review of the literature. J Oral Maxillofac Surg 2007;65:128-30.
- Sunder VS, Chakravarthy C, Mikkilinine R, Mahoorkar S. Multiple bilateral submandibular gland sialolithiasis. Niger J Clin Pract 2014;17:115-8.
- Oteri G, Procopio RM, Cicciù M. Giant salivary gland calculi (GSGC): Report of two cases. Open Dent J 2011;5:90-5.

- Franco A, de Carvalho Mattos MJ, Ferrari F, Dos Reis Neto JM, Carta Gambus LC, Couto Souza PH, et al. Massive submandibular sialolith: Complete radiographic registration and biochemical analysis through X-ray diffraction. Case Rep Surg 2014;2014:659270.
- Krishnappa BD. Multiple submandibular duct (Wharton's duct) calculi of unusual size and shape. Indian J Otolaryngol Head Neck Surg 2010;62:88-9.
- 8. Lustmann J, Regev E, Melamed Y. Sialolithiasis. A survey on 245 patients and a review of the literature. Int J Oral Maxillofac Surg 1990;19:135-8.
- Pastor-Ramos V, Cuervo-Díaz A, Aracil-Kessler L. Sialolithiasis. Proposal for a new minimally invasive procedure: Piezoelectric surgery. J Clin Exp Dent 2014:6:e295-8
- Krishnan B, Gehani RE, Shehumi MI. Submandibular giant sialoliths-2 case reports and review of the literature. Indian J Otolaryngol Head Neck Surg 2009;61 Suppl 1:55-8.

