COMPLICATIONS FOLLOWING NASOTRACHEAL INTUBATION USING CUFFED POLYVINYL CHLORIDE TUBE: A PROSPECTIVE CROSS SECTIONAL STUDY.

¹Fidelis A. Onyekwulu, ²Jones N. Nwosu, ³Chibuzo C. Uguru

¹Department of Anaesthesia, Faculty of Medical sciences, College of Medicine, University of Nigeria Enugu campus. Nigeria

²Department of Otorhinolaryngology, Faculty of Medical sciences, College of Medicine. University of Nigeria Enugu campus. Nigeria

³Department of Oral and Maxillofacial surgery, Faculty of Dentistry, College of Medicine. University of Nigeria Enugu campus. Nigeria

ABSTRACT

BACKGROUND

To examine the complications following nasotracheal intubation by documenting the nasal traumas observed with the use of untreated cuffed polyvinyl chloride tube in unprepared nostrils.

METHODS

Patients who had maxillofacial surgeries under general anesthesia, muscle relaxation and nasotracheal intubation were included in the study. Nasotracheal intubation was carried out after induction of anesthesia was effected with intravenous propofol and suxamethonium by an Anesthetist using well lubricated cuffed polyvinyl chloride tube. Sizes 6.0, 6.5 and 7.0mm were inserted in females while sizes 7.0 and 7.5mm were inserted in males. Occasionally, the natural curve of the tube guides it through the cords without the aid of Magill forceps. Anterior rhinoscopy was performed by otolaryngologist 24 hours after surgery.Results were subjected to statistical analysis.

RESULTS

Sixty four patients were included in the study. They were between the ages of 21 and 63 years (mean 33.2 \pm 14.1 years); they were 39 males and 25 females. The most frequently used nasotracheal tube (NT) was size 7.0mm internal diameter. Epistaxis was noticed in 52 (81.2%) patients. There were no statistically significant differences in the incidence of epistaxis observed in males and females, and also between right and left nostrils. A total of 46.8% of nasal trauma were inferior turbinate trauma involving the inferior medial aspect.

CONCLUSION

The use of untreated cuffed polyvinyl chloride tube for nasotracheal intubation in unprepared nostrils is associated with a high incidence of epistaxis and nasal trauma.

Key words: nasotracheal intubation, epistaxis, nasal trauma

NigerJMed2016: 142-146 Copyright © 2016. Nigerian Journal of Medicine

INTRODUCTION

Asotracheal intubation is a commonly used technique for maxillofacial surgery and its commonest complication is epistaxis.^(1,2) Bleeding into the airway from epistaxis may be serious enough to cause aspiration and airway obstruction. Many methods have been suggested to decrease trauma associated with nasotracheal intubation.⁽¹⁻⁶⁾

We therefore examined the complications following nasotracheal intubation and documented the nasal

Correspondence: Dr. F.A. ONYEKWULU Department of Anaesthesia University of Nigeria Teaching Hospital, Ituku Ozalla, Enugu, Nigeria fidelis.onyekwulu@unn.edu.ng +2348065647285 trauma observed with the use of untreated cuffed polyvinyl chloride tube in unprepared nostrils as it is commonly used in our centre. Many centres in Nigeria use this method and there is no data to show to which extent this practice affect the patients.

Materials and Methods

This is a prospective cross sectional study. Patients who had maxillofacial surgeries under general anesthesia, muscle relaxation and nasotracheal intubation were included in the study. The ethics committee of our institute approved the study and written informed consent was obtained from all the patients. Demographic data were obtained from patients' case file. Data concerning type of operation done, American society of Anesthesiologists (ASA) physical status classification, size of nasotracheal tube (NT) and intraoperative complications were recorded.

Patients with history of bleeding diathesis or on anticoagulants, and nasal symptoms including breathing difficulties, sinusitis and allergic rhinitis were excluded from the study.

Standard monitoring was carried out with pulse oximetry, electrocardiogram, capnography and noninvasive arterial blood pressure. Patients were preoxygenated for 3minutes and premedication was done with fentanyl 2ug/kg and glyccopyrolate. Induction of anesthesia was effected with thiopentone 5mg/kg and suxamethonium 2mg/kg. Nasotracheal intubation was carried out by a consultant Anesthetist (first author) after the NT (cuffed polyvinyl chloride-MallinckrodtTM) was well lubricated with 2% lidocaine gel. Sizes 6.0, 6.5 and 7.0mm were inserted in females while sizes 7.0 and 7.5mm were inserted in males.

The patient was placed in the "sniffing" position with the neck slightly flexed and the head extended on the neck. After induction of anesthesia, a well-lubricated NT was inserted into the nare and directed (toward the occiput) along the floor of the nasal cavity. The bevel of the tube was oriented toward the septum to avoid injury to the inferior turbinate, and twisting the tube as it advances to help bypass soft tissue obstruction in the nasal cavity. If resistance was encountered that persists despite continued gentle pressure and twisting of the tube, the other nostril was tried. The tube was advanced into the oropharynx.

Direct laryngoscopy was used to visualize the vocal cords and the tip of the NT. With the Magill forceps in the right hand, the NT was grasped proximal to the cuff (to avoid damage to the balloon) and directed toward the larynx. An assistant advances the tube gently while the Anesthetist directs the tip into the larynx and trachea. Occasionally, the natural curve of the NT guides it through the cords without the aid of forceps. The cuff was inflated, and both lungs were auscultated to ensure ventilation. When placement was satisfactory, the tube was secured. Anesthesia was maintained with 1% isoflurane in air-oxygen mixture and pancuronium.

The Anesthetist who performed the intubations estimated the extent of epistaxis and degree of navigability through the nasal passageways. Epistaxis was estimated on a scale of "No epistaxis" indicated no bleeding, "mild epistaxis" represented blood on the nasotracheal tube only, "moderate epistaxis" indicated blood pooling in the pharynx, and "severe epistaxis" represented blood in the pharynx sufficient to impede intubation.⁽⁷⁾

Anterior rhinoscopy was performed by a consultant Otolaryngologist (second author) in the ward 24 hours after surgery. Nasal trauma was defined as mild (pale/engorged), moderate (bruce/crust), and severe (laceration/avulsion).

Statistical analysis was done using the chi square test and p value < 0.05 was considered statistically significant.

Results

Sixty four patients were included in the study. They were between the ages of 21 and 63 years (mean 33.2 ± 14.1 years); they were 39 males and 25 females. Forty three patients were ASA I, 17 ASA II, and 4 ASA III. The mean hemoglobin concentration was 12.8 ± 1.5 g/dl.

Nasotracheal intubation was successful in 50 patients at first attempt, 11 at second attempts and 3 at third attempts. Table 1 shows the distribution of NT used according to gender. The right nostril was selected in 37 patients while the left nostril was selected in 27 patients. The most frequently used NT was size 7mm internal diameter (38 patients), 7.5mm was used in 12 patients, 6.5mm in 11 and 6mm in 3 patients. Navigability of NT through the nasal passage way was smooth in 37 patients and impinged in 27 patients. At laryngoscopy, Cormack-Lehane class 1 was observed in 27 patients, class 2 in 31, and class 3 in 6 patients.

Epistaxis was noticed in 52 (81.2%) patients: mild 23 (44.2%), moderate 24 (46.2%), severe 5 (9.6%), and no epistaxis in 12 patients. For patients with moderate to severe epistaxis the airway was suctioned and bleeding stopped. There were no statistically significant differences in the incidence of epistaxis observed in males and females (Table 2), and also between right and left nostrils. But the difference in the incidence of epistaxis observed between NT 6.5mm and 7.0mm used in females was significant (p<0.05). Routinely, Magill forceps was used to assist in nasotracheal intubation (93.8%). At the end of operation 14 patients were extubated in the operating room, 21 in the recovery room and 29 in the ward. A prepatency test was not done. On anterior rhinoscopy post operation, 3 cases of septal deviation, 2 turbinate hypertrophy, and one case of right nasal polyp in a retroviral disease patient were discovered. A total of 46.8% of nasal trauma were inferior turbinate trauma involving the inferior medial aspect (Table 3).

Figure 1 shows the types of mandibular surgeries carried out during the period of study. Other surgeries included 8 cases of Benign tumor excisions, 4 Multiple

facial fracture fixation, and 5 Maxillary surgeries.

Discussions

Elimination of epistaxis and nasal damage as a complication of nasotracheal intubation requires multiple methods. Kim et al⁽¹⁾ reported that simple thermosoftening treatment of the NT with warm saline helps to reduce epistaxis and nasal damage when compared to untreated tube. Epistaxis was noticed in 81.2% of our patients and 9.6% was severe. This finding is comparable to that of Lu et al who reported a higher incidence of epistaxis in patients intubated with unsoftened endotracheal tube (76.7%) as compared with softened tube (43.8%).⁽⁸⁾ There were no statistically significant differences in the incidence of epistaxis observed in males and females and also between right and left nostrils. This is similar to reports by other investigators.^(1,9,10)

Anterior rhinoscopy done post operatively revealed abnormal anatomy in some patients. Performing a preliminary bilateral nasendoscopy pre-anesthesia to assess intranasal anatomy and select a more patent nostril can definitely reduce nasal injury compared to random placement of the tube in the nostril. This in addition to simple thermosoftening treatment of NT could reduce significantly the incidence of epistaxis.

The inferior turbinate was the most traumatized (46.8%) in this series, involving the inferior-medial part. This probably buttresses the fact that untreated cuffed polyvinyl chloride tube would usually traverse the lower nasal passageway.⁽⁹⁾ The lower pathway may be considered the safer route, in the sense that it is located away from the middle turbinate and cribiform plate of the ethmoid complex.⁽⁹⁾ The mucous membrane covering the middle turbinate is thick and vascular, and this may be associated with massive epistaxis, particularly as vessels become entrapped and fail to retract.⁽¹¹⁾

Epistaxis was more likely to be reduced if there was smooth navigability of the tube through nasal passageways, and if intubation was performed with the aid of the Magill forceps.⁽¹⁾ In our centre Magill forceps is used routinely to assist in nasotracheal intubation, and in this series navigability was smooth in majority of cases but was not statistically significant. It has been shown that improvement of navigability may be the most effective method of reducing the incidence of epistaxis after nasotracheal intubation.⁽¹²⁾ This is because most other methods have their drawbacks. Navigability can be greatly enhanced with fibreoptic scope assisted intubation. This offers inspection of the nostril, allowing the operator to choose the more patent nostril and also serves to guide the tube through the preferred pathway.⁽⁹⁾

It has also been shown that the technique of a redrubber catheter guided nasotracheal intubation significantly reduces the trauma and severity of bleeding associated with nasotracheal intubation.^(5,13,14) The red-rubber catheter is fitted over the end of the nasotracheal tube before its advancement, by placing the end of the endotracheal tube into the flared end of the catheter. This presents a smooth noncutting surface to the nasal mucosa as the tube-catheter combination is advanced. This method is simple and the catheter is readily available and affordable.

It has been previously shown that nasotracheal intubation performed using larger tracheal tubes may be associated with a higher incidence of trauma and bleeding.⁽¹⁵⁾ This was observed in this series when nasotracheal tube 7.0mm internal diameter was used in females.

Of the polyvinyl chloride tubes available, the Portex 'Ivory' cuffed nasotracheal tube is the most malleable for the nasal passage and yet retains the overall curve that is required for ease of larvngeal intubation. This type of material is recommended because it is less traumatic and may decrease the overall incidents of epistaxis.⁽¹⁰⁾ The MallinckrodtTM nasotracheal tube used in this study has a stiff texture therefore lubrication alone will not soften it unless thermo-softening treatment is applied. Following thermo-softening, if the tube is not used immediately; it may cool back to the ambient temperature of the room and become even stiffer thus can cause epistaxis. In contrast, the Endoflex tube has been shown to offer a smoother nasal intubation without requiring assistance or adjuvant equipment thus superior to conventional endotracheal tubes.⁽¹⁶⁾

When deliberate attempt is not made to reduce epistaxis and nasal damage; the incidence of epistaxis becomes very high. Simple and efficient methods are available and we advocate their use.

Conclusion

The use of lubricated endotracheal tube and Magill forceps assisted guidance for nasotracheal intubation does not prevent epistaxis. The use of untreated cuffed polyvinyl chloride tube for nasotracheal intubation in unprepared nostrils is associated with a high incidence of epistaxis and nasal trauma. The commonest nasal trauma is inferior turbinate trauma.

Table1. I	Distribution	of Nasotra	cheal tube	sizes
-----------	--------------	------------	------------	-------

Tube size (ID mm)	Male	Female	
6	0	3	
6.5	0	12	
6.5 7.0	28	10	
7.5	11	0	
7.5 Total	39	25	

Roman numeric= number of patients

Variables	Incidence of epistaxis	X^2	p value	
Sex				
Male	33	0.742	0.889	
Female	19			
Nostril selected				
Right	28	1.789	0.181	
Left	24			
Trial of intubation				
One attempt	41	0.084	0.771	
>One attempt	11			
Navigability				
Smooth	28	1.789	0.181	
Impinged	24			
Tube sizes used				
in females (ID)				
6.5mm	8	4.074	0.044	
7.0mm	10			

Roman numeric= number of patients that had epistaxis

Table 3. Nasal trauma in studied population

	1	1		
Nasal trauma	Mild	Moderate	Severe	Total (%)
Inferior turbinate	11	12	6	29 (46.8)
middle turbinate	2	4	0	6 (9.7)
superior turbinate	1	0	0	1 (1.6)
Nasal septum	5	4	0	9 (4.5)
Nasal floor mucosa	5	9	3	17 (27.4)
Total	24	29	9	62 (100)

Roman numeric= number of patients

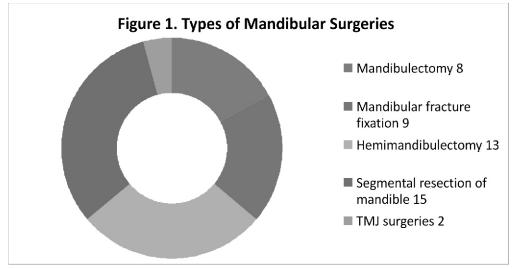

Roman numeric= number of patients

REFERENCE

- 1. Kim YC, Lee SH, Noh GJ, Cho SY, Yeom JH, Shin WJ, Lee DH, Ryu JS, Park YS, Cha KJ, Lee SC. Thermosoftening treatment of the nasotracheal tube before intubation can reduce epistaxis and nasal damage. Anesth Analg 2000;91:698–701
- 2. Watanabe S, Yaguchi Y, Suga A, Asakura N. A "bubble-tip" (Airguide) tracheal tube system: its effects on incidence of epistaxis and ease of tube advancement in the subglottic region during nasotracheal intubation. Anesth Analg 1994;78:1140–3
- Lee JH, Kim CH, Bahk JH, Park KS. The influence of endotracheal tube tip design on nasal trauma during nasotracheal intubation: Magill-tip versus Murphy-tip. Anesth Analg 2005;101:1226–9
- 4. Enk D, Palmes AM, Van Aken H, Westphal M. Nasotracheal intubation: a simple and effective technique to reduce nasopharyngeal trauma and tube contamination. Anesth Analg 2002;95:1432–6
- 5. Elwood T, Stillions DM, Woo DW, Bradford HM, Ramamoorthy C. Nasotracheal intubation - a randomized trial of two methods. Anesthesiology 2002;96:51–3
- Seo KS, Kim JH, Yang SM, Kim HJ, Bahk JH, Yum KW. A new technique to reduce epistaxis and enhance navigability during nasotracheal intubation. Anesth Analg 2007; 105:1420-24
- 7. Katz RI, Hovagim AR, Finkelstein HS, Grinberg Y, Boccio RV, Poppers PJ. A comparison of cocaine, lidocaine with epinephrine, and oxymetazoline for prevention of epistaxis on nasotracheal intubation. J Clin Anesth 1990;2:16–20

- 8. Lu PP, Liu HP, Shyr MH, et al. Softened endothracheal tube reduces the incidence and severity of epistaxis following nasotracheal intubation. Acta Anaesthesiol Sin 1998;36(4):193-7
- 9. Ahmed-Nusrath A, Tong JL, Smith JE. Pathways through the nose for nasal intubation: a comparison of three endotracheal tubes. Br J Anaesth 2008;100:269–74
- 10. Coe TR, Human M. The peri-operative complications of nasal intubation: a comparison of nostril side. Anaesthesia 2001;56:447-50
- 11. Williams AR, Burt N, Warren T. Accidental middle turbinectomy: a complication of nasal intubation. Anesthesiology 1999;90:1782-4
- 12. Sim WS, Chung IS, Chin JV, et al. Risk factors for epistaxis during Nasotracheal intubation. Anaesth Intensive Care 2002;30:449-52
- Morimoto Y, Sugimura M, Hirose Y, Taki K, Niwa H. Nasotracheal intubation under curve-tipped suction catheter guidance reduces epistaxis. Can J Anaesth 2006; 53(3):295-8
- 14. Watt S, Pickhardt D, Lerman J, Armstrong J, Creighton PR, Feldman L. Telescoping tracheal tubes into catheters minimizes epistaxis during nasotracheal intubation in children. Anesthesiology 2007;106(2):238-42.
- 15. Tong JL. Smaller is better through the nose. Anesth Analg 2008;106:1925
- Yamakage M, Takahashi M, Tachibana N, Takahashi K, Namiki A. Usefulness of Endoflex endotracheal tube for oral and nasal tracheal intubations. Eur J Anaesth 2009;26(8):661-665