# BENIGN UROLOGICAL MANIFESTATIONS OF VESICAL SCHISTOSOMIASIS INFESTATION IN ABUJA: CASE SERIES

'Atim Terkaa, 'Obiatuegwu Kenenna.

<sup>1</sup>Division of Urology, University of Abuja Teaching Hospital Gwagwalada. <sup>2</sup>Department of Surgery, College of Health Sciences, University of Abuja. <sup>3</sup>Division of Urology, Federal Medical Center Abuja.

## **CASE PRESENTATION**

Urinary schistosomiasis is the most frequently encountered bilhaziasis infestation in Africa with wide range of clinical manifestation. We present three cases of urinary schistosomiasis with different manifestations. The aim is to emphasize the importance of high index of suspicion in the absence of the classical features of urinary schistosomiasis

**CASE ONE:** He presented with left sided lower abdominal pain, recurrent hematuria and storage lower urinary tract symptoms. Urologic scan showed a hyperechoic mass measuring 10.2mm at the left ureterovesical junction and casting an acoustic shadow posteriorly. Intraoperative findings were that of a stenosed left distal ureter about 5mm from the ureteric orifice. We performed a left stented refluxing ureteroneocystostomy with excision of the stenosed ureter. Histologic section was suggestive of ureteric schistosomiasis.

**CASE TWO:** She presented with predominantly storage lower urinary tract symptoms and lower abdominal pain. Urologic scan showed thick walled urinary bladder with a central mass. Cystoscopy revealed a small capacity bladder with a polypoid mass arising from the dome of the bladder which was excised endoscoically and sent for histological analysis. The histology report was suggestive of schistosomiasis.

**CASE THREE**: She presented with storage lower urinary tract symptoms and painful terminal hematuria. Abdominal sonography and CT showed gross bilateral hydroureteronephrosis down to the vesicoureteric junction. Cystoscopy showed small capacity bladder (<60ml) with sandy patches at the trigone. She had augmentation cystoplasty and ureteric re-implantation.

**CONCLUSION:** A strategy for public enlightment, screening and early detection of schistosoma infestation of the urinary tract will provide a better assessment of this endemic parasitic infection with rising global public health concern.

**KEYWORDS**: Bladder, Cystoscopy, Histology, Schistosoma haematobium, Schistosomiasis, Terminal Hematuria.

NigerJmed2019: 341- 346 © 2019. Nigerian Journal of Medicine

### INTRODUCTION

rinary schistosomiasis is the most frequently encountered bilhaziasis infestation in Africa with wide range of clinical manifestation peculiar to host immune response. This disease is endemic in Africa and the Middle East with the highest prevalence seen in Egypt.<sup>1</sup>

Schistosoma haematobium is a trematode worm implicated in this pathology and symptoms may be due to the granuloma formed typically in the lower urinary tract which heals by fibrosis with consequent calcifications, stone formation, strictures and eventual progression to bladder

Correspondence to: Obiatuegwu Kenenna MD Division of Urology, Department of Surgery, Federal Medical Center Jabi, Abuja. Tel: +2348037806560

Email: kennyobi20@yahoo.com.

carcinoma.<sup>2</sup> The Urological manifestation of the disease can be classified into cellular and humoral immune response to infection with oncogenic potential.<sup>3</sup> The impact of the infestation differs with inflammation occurring early when granuloma are intracellular secreting inflammatory mediators and cytokines. Mesenchymal changes dominate the later stage with progressive fibrosis and/or calcifications and consequent malignant transformation.

Exiting prospects and progress made in the study of schistosoma infestation of the urinary tract has shown a wide and categorized pathobiologic syndrome. The manifestations are complex and manifold requiring a good knowledge of the underlying pathology.<sup>4</sup>

We present three cases of urinary schistosomiasis in Abuja with different manifestations. The focus is to emphasize the importance of high index of suspicion and knowledge of tropical medicine especially in the absence of the classical features of schistosoma hematobium infestation of the empirical antibiotics. We prepared him for a urinary tract.

He was placed on analgesics, antispasmotic and empirical antibiotics. We prepared him for a possible ureterolithotomy and

#### **CASE ONE**

A 31 year old male who presented with left sided lower abdominal pain of three years duration and recurrent hematuria of one week duration. The pain was colicky, severe and he also had storage lower urinary tract symptoms. There was a history of childhood hematuria and wading in streams. Examination of the abdomen revealed mild tenderness over the left lumbar region. Urologic scan showed a hyperechoic mass measuring 10.2mm at the left ureterovesical junction and casting an acoustic shadow posteriorly. Intravenous urogram revealed bilateral hydroureter with the left calyces and ureter dilated down to the ureterovesical junction (figure 1 and 2). Serum electrolytes, urea and creatinine were within normal limits. Based on the above evaluation the patient was diagnosed as probably having a left impacted distal ureteric calculus.

Figure 1: Intravenous urogram showing left hydroureter with the left calyces and ureter dilated down to the ureterovesical junction.

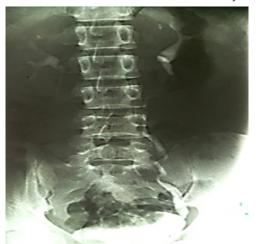

Figure 2: Excretory phase of intravenous urogram showing dilatation of the pelvicalyceal system which is marked on the left side.

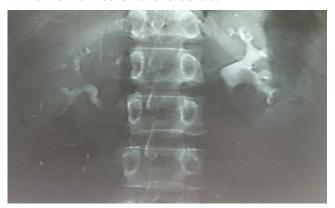

possible ureterolithotomy and ureteronoecystostomy but the main intraoperative finding was a stenosed left distal ureter about 5mm from the ureteric orifice. The ureter proximal to the stenosed part was dilated measuring 15mm in widest diameter. No bladder or distal ureteric calculi was seen. We performed a left stented refluxing ureteroneocystostomy with excision of the stenosed ureter. He was discharged after 7 days to continue follow up in urology clinic. Histologic section showed numerous calcified oval bodies within the muscular wall with terminal spine consistent with schistosoma suggestive of ureteric schistosomiasis as shown in figure 3. He was subsequently placed on praziquantel and the symptoms subsided.

Figure 3: Photomicrograph showing ureter lined by attenuated urothelium surrounded by connective tissue containing calcified ova of schistosoma and few giant cells.

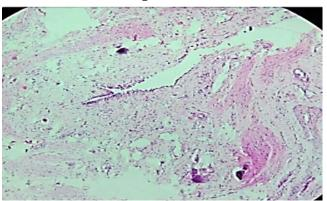

#### Case two

A 12 year old girl who resides in north central Nigeria presented with predominantly storage lower urinary tract symptoms and insidious onset severe lower abdominal pain of 3 years duration. She was using diapers due to associated severe urgency and urge incontinence. There was history of wading in streams with an episode of terminal painless hematuria. She had no exposure to chemicals, drenching night sweat, perineal trauma or passage of stones in urine. There was no renal angle tenderness but suprapubic tenderness was elicited on abdominal examination.

Urologic scan report showed thick walled urinary bladder with a central mass. Both kidneys showed poor corticomedullary differentiation with dilated pelvicalyceal system. Intravenous urogram and CT urography were normal. Urine microscopy yielded growth of Escherichia coli. No ova of She was treated with parenteral antibiotics based schistosomiasis were seen. Her Hemoglobin genotype was AA, serum electrolytes; urea and creatinine were within normal limits. She was treated for urnary tract infection based on antimicrobial sensitivity. Cystoscopy revealed a small capacity bladder with a polypoid mass arising from the dome of the bladder. This bladder mass was excised endoscopically using a snare loop. She was discharged the next day on praziquantel to be reviewed in clinic. The histology report showed benign chronic granulomatous inflammatory lesion infiltrating the submucosa and the muscularis layer of the bladder. The inflammatory cells composed of lymphocyte, histiocytes and plasma cells with focal areas of calcified schistosomal ova with no evidence of malignancy.

#### Case three

A 61 year old female who resides within schistosomiasis belt of north central Nigeria and engaged in farming for most of her life. She presented to the urology clinic with storage lower urinary tract symptoms of 20 years duration. She complained of painful terminal hematuria in the last three months. She became bothered by the progressively worsening storage lower urinary tract symptoms. There is progressive leg swelling, easy fatigability and postprandial vomiting. She gave a history of childhood hematuria and waddling in streams. She was diagnosed of diabetes mellitus and hypertension 10 and 15 years respectively. She does not smoke cigarette or take alcohol. She has never worked in a dye industry.

Examination revealed a lethargic woman, afebrile, pale with pedal edema. Her blood pressure was 150/90mmhg and the pulse rate was 96bpm. There is mild suprapubic tenderness but no mass was felt per abdomen. Vaginal and rectal examination did not reveal any abnormality.

Urinalysis revealed blood (3+), leucocyte and pus cells. Escherichia coli were cultured from the sample. Her hemoglobin was 8.6g/dl. Serum urea was and creatinine 4.7mg/dl. Liver function test and fasting blood sugar were normal. Abdominal sonography and CT showed gross bilateral hydronephrosis and dilated pelvicalyceal system well as hydroureters down to the vesicoureteric junction. The ureters were tortuous and kinked at the midportion on the right. The urinary bladder wall was markedly thickened but no definite mass was seen.

on the sensitivity pattern and transfused 2 units of blood. Cystoscopy was performed and a small capacity bladder (<60ml) was noted. The trigone had sandy patches and the ureteric orifice could not be visualized. She had augmentation cystoplasty using the monti technique and reimplantation of the ureters over a stent (see figure 4 and 5). Her post-operative recovery was initially characterized by vomiting and fever but by the 5<sup>th</sup> day she improved significantly. The renal function also improved gradually and serum creatinine dropped to 2,4mg/dl and urea of 10mmol/l on the 9<sup>th</sup> post-operative day. She was discharged home 14 days after surgery when the catheter and skin staples were removed. Two months after surgery, she observed improvement in the ability to hold urine and was happier with her urinary function. Her serum creatinine further dropped to 1.9mg/dl and urea 8mmol/l.

Figure 4: Isolated segment of ileum being detubularized for augmentation cystoplasty.

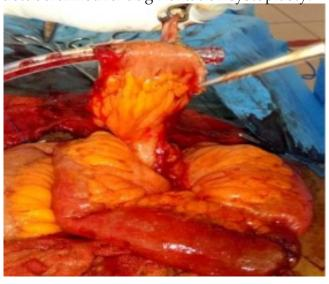

Figure 5: Augmentation cystoplasty for contracted bladder due to schistosomiasis.

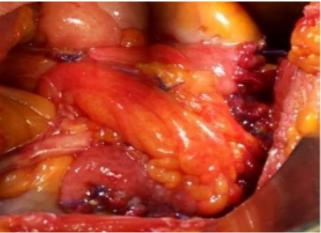

#### DISCUSSION

obstruction, fibrosis, metaplstic changes and radiograph. symptoms of secondary bacterial infection in the respectively with diagnostics dilemma.

patients presented with peculiar symptoms.

involves the bladder and lower ureters which was manisfestions of vesical schistosomiasis. the case in our patients. Human infection requires cystoscopy in one of our patients.

The ureterovesical junction and the ureters may be urethra can be affected by intense fibrosis because involved and this has been reported in 65% of of its proximity to the bladder trigone which is the cases.6 In Eygpt, the prevalence of schistosomal typical site of schistomiasis infestation in the

obstructive uropathy due to stenosis, fibrosis and Urinary schistosomiasis is caused by schistosoma induration was 62.5% with such lesion having haematobium and remains a common cause of higher egg burden. Similarly one of our patients long term morbidity in Africa, South America, the had upper urinary tract obstruction which was Caribbean, Asia and the Middle East. 1,8 Swimming thought to be due to an impacted stone around the is a potent medium for the spread of the parasite ureterovesical junction with ultrasound showing a which has an extraordinary capacity to evade the hyperechoic mass measuring 10.2mm at the left immune system.9 The bladder, lower ureters, ureterovesical junction and casting posterior urethra, seminal vesicles, uterus, cervix, and acoustic shadow. This wrong diagnosis could have vagina are the sites usually affected.<sup>2,6</sup> Clinical been due to the pathological effect of fibrosis and features range from painful terminal hematuria in calcification which characterizes vesical the early stages to features of urinary tract schistosomiasis and can mimick a stone on

long term. Our patients presented with Urologic scan was useful in the evaluation of this complicated cases of long standing vesical pathology in all three patients in our facility as it schistosoiasis viz lower ureteric obstruction, detected dilatation of the pelvicalyceal system due bladder mass and a contracted bladder to stenosed right lower ureter, thick wall bladder with a bladder mass and small capacity bladder respectively. However the sensitivity of The wide clinic-pathological spectrum of urinary ultrasound in detecting calcifications was poor in schistosomiasis depends on the host's immune our cases in keeping with findings of other response, worm load and egg burden, duration of researchers. Characteristic isolation of ova in the infestation, microbial co-infections and other co- urine is most beneficial at the early stage of morbid conditions<sup>1</sup>. This can explain why our infestation.<sup>1</sup> No ova of schistosoma hematobium was found in the urine of our patients. This was not Schistosoma hematobium infestation typically a surprising finding since our series focuses on late

direct contact with freshwater snail. The larvae Cystoscopic findings of sandy patches which from this snail penetrate the human skin and signify a healed lesion are pale mucosa patches in migrate to the vesical and pelvic plexus where they the vesical endothelium. This may progress to mature and lay eggs which penetrate the bladder cystitis cystica which are normal mucosa encysted and become encapsulated. The first lesion is by surrounding fibrosis. The third patient had mucosal granuloma which coalesces to form sandy patches with small capacity urinary bladder. tubercles and nodules. This may progress to The underlying cystitis and fibrosis can account for involve other areas with hyperemia, mucosal the small capacity urinary bladder seen in our breakdown and ulceration with terminal patient. Involvement of the submucosa and hematuria. The involvement of detrusor muscle detrusor muscle may also lead to bladder may lead to loss of accommodation function of the contraction. Bladder augmentation is an excellent urinary bladder which results to a small capacity procedure done in patients with marked reduction urinary bladder. This pathology would explain the in bladder capacity to improve urinary storage and third case who had a small capacity urinary overall renal function. It provides safe and bladder manifesting with severe storage lower functional reservoir that improves bladder urinary tract symptoms. Benign bladder masses compliance and prevents upper tract could result from the coalition of pseudotubercles deterioration. 10 The renal function of our patient giving rise to a polypoid mass as seen on normalized after augmentation cystoplasty was performed.

The bladder neck and by extension the posterior

compensatory changes in the bladder wall and our patients had bladder outlet obstruction and no compensatory changes due to outlet obstruction were seen at cystoscopy.

The ureterovesical junction is not spared either and this is attributable to its proximity to the bladder trigone. Progressively the ureterovesical junction may become congested, edematous and stenosed.<sup>2</sup> Patients can also develop reflux with back pressure effect on the upper urinary tract and renal impairment.. This infestation affects the lower third of the ureter due to the communication between the inferior mesenteric and the periureteric and perivesical veins.<sup>2</sup> The lesions in the ureter are similar to those seen in the bladder whereby there are sequential changes from inflammatory to calcification, nodules and tubercles. Stenosis and stricture formation are due to mural fibrosis. Many cases of ureteric involvement also have bladder pathology. 11

The incidence of bladder malignancy from urinary schistosomiasis is reported as 4.5% in Nigeria.<sup>12</sup> Squamous cell carcinoma is typically the histological type in about 60% of cases. In a critical evaluation of 1026 cases in Egypt who had cystectomy, squamous cell carcinoma accounted for 59% of cases, transitional cell carcinoma 22% and adenocarcinoma 11%.13 Cystoscopy and biopsy remains the gold standard is determining the histological type as the clinical presentation of cystitis, necroturia and lower urinary tract symptoms which are early signs are not peculiar to any type. Histology did not reveal any malignancy in our patients.

Medical therapy using praziquantal is effective following surgical intervention such as ureteric reimplantation, bladder mass extirpation and augmentation cystoplasty.14 These surgical maneuvers were done for our patients with impressive outcome.

#### CONCLUSION

The burden of this disease correlates with the worm load and the immune system of the individual. Diagnosis of surgical manifestations of urinary schistosomiasis should be based on clinical features, high index of suspicion with

urinary tract. Bladder neck involvement can lead relevant laboratory and histologic examination of to outlet obstruction with consequent biopsy specimen. In endemic climes such as ours, it is imperative to have this as a differential diagnosis upper urinary tract. Extension beyond the bladder in problems of the urinary tract. A strategy for neck may result in stricture formation.2 None of public enlightenment, screening and early detection of schistosoma infestation of the urinary tract will provide a better assessment of this endemic parasitic infection with rising global public health concern. Increasing awareness of the unusual manifestation of this disease and treatment options especially in patients who resides in endemic areas will curtail the structural damage caused by this infestation.

#### **REFERENCES**

- 1. Johnson WD, Johnson CW, Lowe FC. Tuberculosis and parasitic diseases of the genitourinary system. In: Walsh PC, Retik AB, Vaughan ED, Wein AJ. Editors. 8<sup>th</sup> ed. Campbell's Urology. Philadelphia: WB Saunders; 1998. p. 196-214.
- 2. Rashad S.B. Urinary schisosomiasis: review. J Adv Res. 2013; 4(5): 453-459.
- 3. De Brito P.A, Kazura J.W, Mahmoud A.A. Host granulomatous response in Schistosomiasis mansoni Antibody and cell-mediated damage of parasite eggs in vitro. J Clin Invest. 1984; 74(5):1715–1723.
- 4. Smith J.H, Christie J.D. The pathobiology of schistisoma haematobium infection in humans. Human pathol. 1986; 17(4): 333-345.
- Kogulan P, Lucey D. Schistosomiasis. eMedicine. 2004. Available at: http://www.emedicine.com/ med/topic2071.htm.Konstantina T HYPERLINK "javascript:; "jav, George HYPERLINK "javascript:;"A "javascript:;",
- Eleni A, CharalambosHYPERLINK "javascript:;" HYPERLINK "javascript:;"Z "javascript:;", Konstantinos HYPERLINK "javascript:; "N "javascript:;", Konstantinos HYPERLINK "javascript:;" A "javascript:;", HYPERLINK "javascript:;" "javascript:;" GeorgeHYPERLINK "javascript:;" HYPERLINK "javascript:;"K "javascript:;", Eleni M, Panagiotis HYPERLINK "javascript:;" "javascript:;"G. Urinary tract schistosoma hematobium infection: a case report. Journal of Travel Medicine, 2007, 14(5): 334–337.
- 7. Christie J.D, Crouse D, Smith J.H, Pineda J, Ishak E, Kamel I.A. Pattern of schistosoma haematobium egg distribution in human lower urinary tract II. Obstructive uropathy. Am J Trop Med Hyg. 1986(1): 752-758.
- 8. World Health Organization. Schistosomiasis. Avaliable at: http://www.who.int/ mediacenter /factsheets/fs115/en/. Accessed: Oct 5, 2010.
- 9. Bamgbola O, F. Urinary schistosomiasis. Paediatr.

- Nephro 2014; 29(11): 2113-20.
- 10. Cespedes R.D, McGuire E.J. Bladder augmentation. Glenn J.F, Graham S.D, Keane T.E. In Glenn's urology. 6 Lippincott Williams and Wilkins; 2004: 23.
- 11. Neal P.M. Schistosomiasis- An unusual cause of ureteral obstruction. Acase history and perspective. Clin Med Res 2004, 2(4): 216-227.
- 12. Chugh K.S, Harries A.D, Dahniya M.H, Nwosu A.C., Gashau A. Thomas J. Urinary schistosomiasis
- in Maiduguri, Northeast Nigeria. Am Trop Med Parasitol. 1986; 80(6):593–599.
- 13. Ghoneim M.A, El-Mekresh M.M, El-Baz M.A, el-Attar I.A, Ashamallah A. Radical cystectomy for carcinoma of the bladder: critical evaluation of the results in 1026 cases. J Urol. 1997; 158(2):393–399.
- 14. B.K, Ademola A.P, Mikhail O.B, Adekunle Y.A. Ureteric schistosomiasis with obstructive uropathy. Journal of the college of physicians and surgeons Pakistan. 2009; 19(7): 456-458.