# A Case of Isolated Axillary Tuberculous Lymphadenitis

#### Pandiaraja Jayabal<sup>1</sup>, Shalini Arumugam<sup>2</sup>

<sup>1</sup>Department of General Surgery, Dr. Mehta Hospital Global Campus, <sup>2</sup>Department of Community Medicine, ACS Medical College, Chennai, Tamil Nadu, India

### Abstract

Tuberculosis (TB) is one of the communicable diseases with high morbidity to the patient. TB is divided into pulmonary and extrapulmonary TB. In extrapulmonary TB, isolated axillary TB is rare and sometimes creates diagnostic difficulty, particularly in female patients. The axillary lymph nodes are affected in around 3% of tuberculous lymphadenitis. Our case presented with isolated axillary tuberculous lymphadenitis which is rare without evidence of TB elsewhere in the body. It is more common in females compared to males, and it commonly involves the left side. Most of the cases do not show systemic manifestations. Chest X-ray and ultrasound are useful primary investigations for the diagnosis. Histopathological examination of the lymph node is the confirmatory test for axillary tuberculous adenitis. Hence, tuberculous lymphadenopathy should be considered one of the differential diagnoses in a female patient with isolated axillary lymphadenopathy even without clinical manifestations of TB.

Keywords: Axillary calcification, axillary tuberculous, lymphadenitis, macrocalcification

### **INTRODUCTION**

Tuberculosis (TB) is one of the contagious diseases with variable presentation depending on the organ of involvement. Most of the pulmonary TB cases are diagnosed with widely available investigations such as chest X-ray, computed tomography (CT), sputum examination, and biological markers. Sometimes, the diagnosis of extrapulmonary TB is difficult due to its uncommon presentation and without classical manifestations. Axillary tuberculous is one of the extrapulmonary tuberculous diseases which may present without the classical manifestations of TB.

## **CASE REPORT**

A 21-year-old female patient presented with the complaint of swelling in the left axillary region for 6-month duration. The swelling was gradual in onset and progressive. It was not associated with pain. The patient had no history of chronic cough with expectoration. There was no history of loss of appetite or loss of weight. The patient had no previous history of TB or a history of exposure to TB. There was also no history of breast mass, nipple discharge, and heaviness in the breast. On examination, the patient was well built and nourished. Systemic examination was normal. There was no evidence of pallor, icterus, cyanosis, clubbing, and pedal edema. Local

| Access this article online |                                    |
|----------------------------|------------------------------------|
| Quick Response Code:       | Website:<br>www.njmonline.org      |
|                            | <b>DOI:</b> 10.4103/NJM.NJM_162_20 |

examination of the left axilla showed multiple, left axillary swelling, with the largest measuring 4 cm  $\times$  5 cm. The lymph node was firm to hard in consistency, was of smooth surface, and was mobile. The contralateral axillary lymph nodes were not palpable.

Routine blood investigations such as complete blood count, renal function test, and liver function test were normal. Serological investigations of HIV 1 and 2, as well as hepatitis B and C, were negative. Chest X-ray showed multiple, calcified, axillary lymph nodes [Figure 1]. Ultrasound of the breast and axilla showed bilateral normal breast with multiple left axillary lymphadenopathies. Fine-needle aspiration of the lesions was inconclusive. Mantoux test revealed no induration after 72 h. CT of the chest and abdomen showed no significant abnormality. She was, therefore, planned for excision biopsy of the lesion.

In female patients with axillary lymphadenopathy, occult breast cancer should be considered one of the differential

> Address for correspondence: Dr. Pandiaraja Jayabal, 26/1, Kaveri Street, Rajaji Nagar, Villivakkam, Chennai - 600 049, Tamil Nadu, India. E-mail: dr.pandiaraja@gmail.com

This is an open access journal, and articles are distributed under the terms of the Creative Commons Attribution-NonCommercial-ShareAlike 4.0 License, which allows others to remix, tweak, and build upon the work non-commercially, as long as appropriate credit is given and the new creations are licensed under the identical terms.

For reprints contact: WKHLRPMedknow\_reprints@wolterskluwer.com

| How to cite this article: Jayabal                     | P, Arumugam S. A case of isolated axillary |  |
|---|--|--|
| tuberculous lymphadenitis. Niger J Med 2020;29:723-5. |  |  |
| Submitted: 30-Aug-2020                                | Revised: 12-Sep-2020                       |  |
| Accepted: 19-Nov-2020                                 | Published: 24-Dec-2020                     |  |

diagnoses of axillary lymphadenopathy because the clinical features and imaging findings of both diseases can overlap. Moreover, there are reports of co-existing tuberculous adenitis and carcinoma breast in young- to middle-aged females.

The patient underwent a left axillary lymph node biopsy. The intraoperative picture showed multiple axillary lymph nodes which are firm to hard in consistency [Figures 2 and 3]. Cut surface showed calcification with areas of necrosis. Histopathological examination of a lymph node showed Langham's giant cells with granuloma [Figure 4]. There were areas of caseation with necrosis. Histopathology confirmed axillary tuberculous lymphadenitis. All other investigations failed to locate primary TB. She was started on anti-TB treatment and responded well to the same.

## DISCUSSION

TB is one of the most common communicable diseases in developing countries. It can affect any organ in the body.

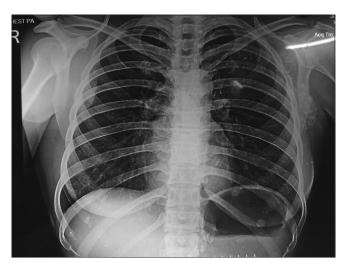

Figure 1: Chest X-ray showing multiple calcified lymph nodes in the left axilla

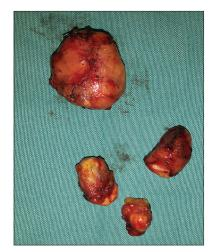

Figure 3: Postoperative picture of the excised axillary lymph nodes

In extrapulmonary TB, tuberculous lymphadenitis is more common.<sup>[1]</sup> Within tuberculous lymphadenitis, the cervical lymph node is more commonly affected than other regional lymph nodes.<sup>[2]</sup> The axillary lymph nodes are more affected by 3% of tuberculous lymphadenitis. Isolated axillary tuberculous lymphadenitis is rare without evidence of TB elsewhere in the body.<sup>[3]</sup>

The order of tuberculous lymph node involvement is cervical, supraclavicular, axillary, mesenteric, porta hepatis, perihepatic, and inguinal lymph nodes. Axillary tuberculous lymphadenitis is more common in young- to middle-aged females. Hence, it makes occult carcinoma breast one of the differential diagnoses for axillary tuberculous adenitis.<sup>[4]</sup> The second important feature is that it is more common on the left side. It may be due to direct communication from the thoracic duct or lymphatic supply of the left upper limb.

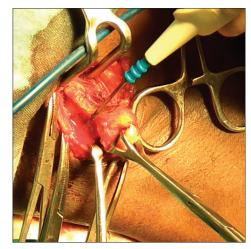

**Figure 2:** Intraoperative image showing multiple axillary lymph nodes in the left axillary regions

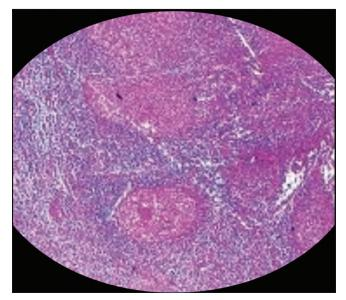

Figure 4: Postoperative histology showing Langham's giant cells with granuloma

#### Table 1: Features of axillary tuberculous lymphadenitis

| Parameters                  | Features   |
|-----------------------------|--|
| Symptoms                    | No classical symptoms in most of the cases                                     |
| Blood investigations        | Blood investigations mostly normal except raised ESR                           |
| Fine-needle aspiration      | Fails to identify TB in most of the cases                                      |
| Ultrasound                  | Used for diagnosis, but features may overlap with other differential diagnoses |
| Chest X-ray                 | Macrocalcification in the axilla helps in the diagnosis                        |
| Confirmatory investigations | Histopathology of the excised lymph node                                       |

TB: Tuberculosis, ESR: Erythrocyte sedimentation rate

Axillary tuberculous lymphadenitis is a subset of extrapulmonary TB. The major problems with isolated axillary TB are that it does not associate with the classical systemic manifestations of TB. In most of the cases, fine-needle aspiration cytology fails to identify TB. However, X-ray chest is one of the useful investigations in axillary tuberculous lymphadenitis. The presence of axillary calcification in chest X-ray is one of the findings in axillary tuberculous adenitis.<sup>[5]</sup> We should suspect axillary tuberculous adenitis in those cases, even though they do not manifest systemic signs of TB [Table 1].

Ultrasound of the local region is one of the useful investigations for axillary tuberculous adenitis. The following features are considered for the diagnosis of axillary tuberculous adenitis:<sup>[6]</sup> (1) hypoechogenic lymph node, (2) central part of the node is hyperechogenic due to caseation necrosis, (3) matted lymph node, (4) blurred outside, (5) multiple lymph nodes, (6) ovoid in shape, and (7) multiple coarse calcification and lack of hilum. CT is also a useful investigation for axillary tuberculous adenitis. Unilateral multiple circumscribed dense nodes around the vessels with macrocalcification are suggestive of tuberculous adenitis in the CT chest. Excision biopsy along with anti-tuberculous treatment is the standard of care for axillary tuberculous lymphadenitis.<sup>[7]</sup>

A similar case reported by Nwagbara et al.[8] showed axillary tuberculous lymphadenopathy in a female patient without the classical manifestations of TB and the diagnosis was confirmed by excision biopsy. Ścieszka et al.<sup>[9]</sup> reported the utility of ultrasound in the initial screening investigation of axillary tuberculous lymphadenopathy. However, still, they suggested histopathological examination of the excised lymph node for confirmation of the diagnosis due to the overlapping of imaging findings with other differential diagnoses of tuberculous adenitis such as sarcoidosis, lymphoma, histoplasmosis, and fungal infections. Goyal et al.[10] highlighted the importance of biopsy examination of the lymph node in their case report. In their case report, there was the possibility of concurrent occurrence of carcinoma breast with axillary tuberculous adenitis due to immunosuppression. Concurrent management of both diseases will improve the outcome. Hwang et al.[11] showed the importance of biopsy examination of an axillary lymph node inpatient with immunosuppression for autoimmune disease.

## CONCLUSION

The presentation of isolated axillary tuberculous lymphadenitis is rare without evidence of TB elsewhere in the body. Histopathological examination of the lymph node is the confirmatory test for axillary tuberculous adenitis. Hence, tuberculous lymphadenopathy should be considered one of the differential diagnoses in female patients with isolated axillary lymphadenopathy even without the clinical manifestations of TB.

#### **Declaration of patient consent**

The authors certify that they have obtained all appropriate patient consent forms. In the form the patient(s) has/have given his/her/their consent for his/her/their images and other clinical information to be reported in the journal. The patients understand that their names and initials will not be published and due efforts will be made to conceal their identity, but anonymity cannot be guaranteed.

# Financial support and sponsorship Nil.

#### **Conflicts of interest**

There are no conflicts of interest.

#### REFERENCES

- Ganchua SK, Cadena AM, Maiello P, Gideon HP, Myers AJ, Junecko BF, *et al.* Lymph nodes are sites of prolonged bacterial persistence during Mycobacterium tuberculosis infection in macaques. PLoS Pathog 2018;14:e1007337.
- Nkodo JM, Ateba R, Pambe CJ, Okono AC, Oyono JL. Pathology of lymph node tuberculosis in Yaounde: Diagnostic agreement based on the Kappa coefficient. Pan Afr Med J 2018;30:158.
- Jerbi M, Hidar S, El Moueddeb S, Jemaa A, Korbi S, Cheib A, *et al.* Tuberculous axillary lymphadenitis: An unusual presentation. Rev Med Liege 2007;62:188-9.
- Bromberg SE, Amaral PG. Tuberculosis axillary lymph node coexistent breast cancer in adjuvant treatment: Case report. Einstein (Sao Paulo) 2015;13:423-5.
- Hwang E, Szabo J, Federman A, Margolies LR. Reactivation tuberculosis presenting with unilateral axillary lymphadenopathy. Radiol Case Rep 201815;13:1188-91.
- Li H, Liu Q. Tuberculous lymphadenitis in the left axillary misdiagnosed as metastasis: A case report and review of literature. Radiol Infect Dis 20171;4:38-44.
- Shojaku H, Noguchi K, Kamei T, Tanada Y, Yoshida K, Adachi Y, et al. CT findings of axillary tuberculosis lymphadenitis: A case detected by breast cancer screening examination. Case Rep Radiol 2016;2016:9016517.
- Nwagbara VI, Asuquo ME, Akpan S, Nwachukwu IE, Nnoli M. Tuberculous axillary lymphadenopathy: A case report. J Trop Dis 2013;1:113.
- Ścieszka J, Urbańska-Krawiec D, Kajor M, Stefański L. Isolated axillary lymph node tuberculosis in ultrasonography. A case report. J Ultrason 2012;12:354-7.
- Goyal S, Singh P, Goyal S. Primary tuberculous granuloma in axillary lymph node draining breast cancer: A rare coincidence and review of recent literature. Clin Cancer Investig J 2013;2:266-8.
- Hwang E, Szabo J, Federman A, Margolies LR. Reactivation tuberculosis presenting with unilateral axillary lymphadenopathy. Radiol Case Rep 2018;13:1188-91.