

NIGERIAN VETERINARY JOURNAL

ISSN 0331-3026

Nig. Vet. J., December 2019 https://dx.doi.org/10.4314/nvj.v40i4.5 Vol 40 (4): 296-305 ORIGINAL ARTICLE

# Prevalence and Pattern of Non-Trauma Induced Bone Disorders Among Young Dogs Presented At The Veterinary Teaching Hospital, University Of Ibadan, Nigeria

# Eyarefe, O.D.\*; Oyetayo, S.N.; Adetunji, A.

Department of Veterinary Surgery and Radiology, University of Ibadan, Nigeria. \*Corresponding author: Email: odeyarefe@gmail.com, Mobile: +2347064468932

### SUMMARY

The study evaluated the prevalence and pattern of orthopaedic conditions in young dogs below one year presented at the Veterinary Teaching Hospital, University of Ibadan Nigeria from January 2015 to April 2019. Out of two hundred and thirty-eight (238) patients presented for surgical management, fifty-one cases (21%) were orthopaedic in nature, and thirty-two cases (62.7%) involved young dogs below 1-year-old. Seventy-five percent (75 %) were males while 25 % were female. Fifty percent of young dogs presenting with fracture had no apparent bone disorders. Some (15.6%) had Legg-Calve Perthes disease (LCPD) with or without fracture. While 12.5% had Osteopenia with or without fracture. Other observed bone disorders included: hypertrophic osteodystrophy with or without fracture (6.3%), osteochondrosis (6.3%), and hyperostosis (3.1%). Fifty percent of fractures occurred on the tibia and fibula, 31% occurred on the femur, 13% were on the radius and ulna, and 6% were on the humerus. The bones of most of the patients were low in radiographic opacity, presenting with thin cortical margins and enlarged medullary cavity, with resultant low cortical bone index. The mean cortical bone index for the femur was 0.107 + 0.04, and tibia was  $0.09 \pm 0.04$ . Those of humerus and radio-ulna were not included for low case numbers. We therefore conclude that bones disorders, with or without fracture, are common in young dogs presenting lameness in Ibadan, Nigeria, and should be noted during patient routine examination, and pet-owners counselling on pets' care for proper bone health.

Key words: Non-traumatic, Bone disease, Fracture, Young dogs

#### INTRODUCTION

Orthopaedic conditions in pet animals (dogs and cats) constitute a high percentage of surgery

patients' caseload in veterinary clinics and hospitals in different parts of the world (Peirmattei *et al.*, 2006; Scott and McLaughlin, 2008; Simon, et al., 2010; Ali, 2013; Singh, et al., 2015), including Nigeria (Adeyanju et al., 1988; Adevanju et al., 2004; Akinrinmade, 2014; Eyarefe and Oyetayo, 2016). Among arrays of orthopaedic conditions, fracture ranked highest in dogs than cats (Bennour et al., 2014; Singh et al., 2015), with femoral fractures presenting the most in dogs than bitches, and in puppies (<1 year) than adult dogs (Simon, et al., 2010; Adeyanju et al., 2004; Ali, 2013; Eyarefe and Oyetayo, 2016). Most fracture conditions are associated with trauma (Libardoni et al., 2016; Akinrinmade, 2014), with automobile accident and falling from height ranking highest among aetiological factors (Newton, 1985: Ali, 2013). In recent times, there has been an upsurge of non-trauma associated orthopaedic disorders among young dogs presented at the Veterinary Teaching Hospital at the University of Ibadan with affected bones presenting with decreased radiopacity, thin cortexes and enlarged medullary cavities. Others had developmental and congenital disorders that included: hypertrophic osteodystrophy, Legg-Calve Perthes disease (Calve, 1910) with concomitant patient lameness of varying degrees. Although, literature is replete with classification of bone disorders, especially fractures in dogs generally, there is a dearth of information on the prevalence and pattern of non-traumatic orthopaedic disorders secondary to nutrition (Aithal et al., 1999), bone pathology and hormonal derangement (Alexander, 1985; Capen, 1985) especially in young dogs in Nigeria. This is important and noteworthy as we witness an increase in large dogs' breeds acquisition and breeding activities associated with security concerns in Nigeria (Eyarefe and Oyetayo, 2016; Evarefe and Adetunji, 2018). This study, therefore, investigated the prevalence and pattern

of bone disorders in puppies (dogs less than 1 year) with the objective of reporting the burden of non-traumatic orthopaedic disease pattern among this age group in Nigeria. The result of the study could provide fundamental data on the prevalence of bone pathology among young dogs that could serve for paediatric patient management, and pet owners counselling criteria on bone health.

# MATERIALS AND METHODS

*Study Population:* Case records of surgery patients managed between 2015 and 2019 were studied. All cases of young animal (less than 1-year - old) presented with lameness due to fracture and other non-trauma bone pathology were included.

*Demographic capture:* Their demographic information (breed, age, sex, and body weight), fracture causation, bone pathology and anatomic location were captured.

*Radiographic evaluation:* Each patient's case records were reconciled with obtained radiographs and studied.

Radiographic bone morphometry: Appendicular bones cortices (Femur, Tibia, Radio-ulna or Humerus) and medullary cavity dimensions were determined using a medical and statistical software for image analysis (Digimizer<sup>R</sup>, Med.Calc. software, Belgium). Each measurement was taken at mid-diaphysis of the bone as previously described (Jennings et al., 2016; Kumar et al., 2009) in pixel and converted to millimetres (1 Pixel =0.2645833333 mm) (Unit Converters. net, 2019). The Cortical thickness and Cortical index were calculated using the formula Cortical Thickness (CT) =

 $\frac{BD-MCD}{2}$ , and Cortical Thickness Index (*CTI*) =  $\frac{BD-MCD}{BD}$  respectively, where BD is Bone Diameter, and MCD is the Medullary Cavity Dimension (Jennings *et al.*, 2016).

*Data Analysis:* The data were organized and the mean and standard deviation determined using the Statistical Package for Social Science (SPSS) for Windows Version 22 and presented with descriptive statistics.

#### RESULT

*Number of surgical Patients*: Two hundred and thirty-eight (238) patients were presented for surgery within the study period (January 2015 and April 2019), out of which fifty-one cases (21%) were orthopaedic in nature. Thirty-two cases (62.7%) involved young animals below 1 year.

Sex distribution of young dog with bone disorders: Seventy-five percent were dogs while 25 % were bitches. (Figure 1).

*Categories of bone disorders:* Fifty percent of young dogs presenting with fracture had no apparent bone disorders. Some puppies (15.6%) had Legg-Calve Perthes disease (LCPD) with or without fracture; while 12.5% of the puppies had osteopenia with or without fracture. Osteodystrophy with or without fracture was 6.3%. Other observed bone disorders include: Osteochondrosis (6.3%), and hyperostosis (3.1%). (Table 1; Figure 3 - 7).

Distribution of anatomical location of fracture among the young dogs studied: Fifty percent of fractures occurred on the tibia and fibula bones, 31% occurred on the femur, 13 %

were on the radius and ulna and 6% were on the humerus (Figure 2).

# **TABLE I:** Showing records of young dogs with bone disease conditions

S/N	CATEGORY	NUMBER OF CASES	Percentage (%)
1	Osteodystrophy with or without fracture	4	12.5
2	Legg-Calve Perthes disease (LCPD) with or without fracture	5	15.6
3	Osteopenia with or without fracture	4	12.5
4	Osteochondrosis	2	6.3
5	Hyperostosis	1	3.1
6	Fractures alone (without apparent disease conditions)	16	50
	TOTAL	32	100

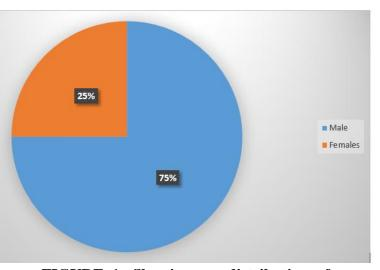

FIGURE 1: Showing sex distribution of young dogs with varying orthopaedic conditions

*Radiographic* and bone morphometric evaluations: Bones of most of the patients had low radiopacity and presented with thin cortical margins, enlarged medullary cavity dimensions, and low cortical bone index. The Mean cortical bone index for the femur was  $0.107\pm0.04$ , and tibia was  $0.09 \pm 0.04$ . The cortical bone indexes for the humerus and radio-ulna were not included for low case numbers (humerus (1) and radioulna (2). (Table 2, 3, figure 4 and 6).

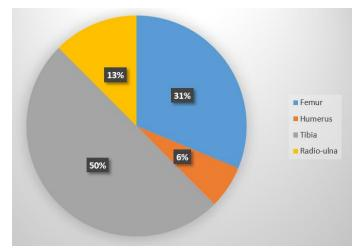

FIGURE II: Showing distribution of anatomic location of fractures among dogs presented with varying bone disease conditions

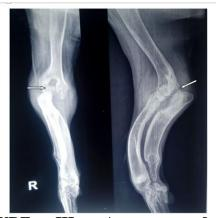

FIGURE III: A case of hypertrophic osteodystrophy with degenerative elbow joint in a 7-month-old Boerboel dog. Note the detached ulna, the curved radio-ulna bones and distal epiphysis of

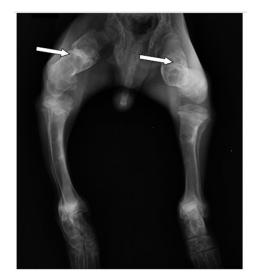

FIGURE IV: Showing a case of bilateral femoral fracture induced by nutritional osteopenia in a 3-month-old male Boerboel. Note the thin cortices and the relatively large medullary cavities of the femur and tibia bones.

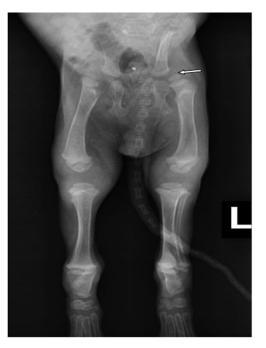

FIGURE V: Showing a case of bilateral femoral fracture induced by nutritional osteopenia in a 3-month-old male Boerboel. Note the thin cortices and the relatively large medullary cavities of the femur and tibia bones.

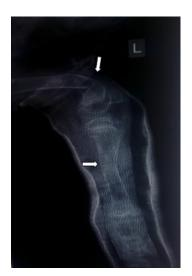

FIGURE VI: Showing a case of nutritional osteopenia in a 4-month-old male Rottweiler breed. Note the secondary fracture at the distal metaphysis of the femur (Arrow) due to apparent weakness and fragility of the bone.

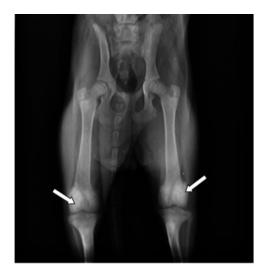

FIGURE VII: Showing a case of nutritional osteopenia in a 4-month-old male Rottweiler breed. Note the secondary fracture at the distal metaphysis of the femur (Arrow) due to apparent weakness and fragility of the bone. TABLE II:Showing cortex and medullary cavitydimensions of femoral bones in the dogs studiedwith varying degrees of osteopoenia

S/N	Medullary Cavity	Bone Diameter	Cortical Thickness	Cortical Thickness
	Dimension	(BD)	(CT)	Index
	(MCD)	( <b>mm</b> )	( <b>mm</b> )	(CTI)
	( <b>mm</b> )			( <b>mm</b> )
1	5.599	8.754	1.577	0.095
2	6.236	10.512	2.138	0.108
3	18.682	23.343	2.330	0.053
4	13.985	18.853	2.434	0.068
5	8.399	17.538	4.569	0.138
6	6.624	16.048	4.712	0.155
7	11.543	22.991	5.724	0.132
Mean	10.153	16.863	3.355	0.107
Std Dev	±4.85	±5.63	±1.60	±0.04

**C**ortical Thickness (CT) =  $\frac{BD - MCD}{2}$ 

Cortical Thickness Index (CTI)

# DISCUSSION

The result of this study shows a prevalence of non-traumatic bone disorders among young dogs presented with lameness at the Veterinary Teaching Hospital (VTH) at the University of Ibadan. In recent times, there has been an increase in acquisition and breeding activities of dogs, especially the larger breeds due to security and companionship (Eyarefe and Adetunji, 2018). In most cases dogs' owners and breeders do not source for the nutritional requirement for bone health, neither are they prepared for the financial demand for the animal's care. In a particular case, the patient had multiple fractures without history of trauma (Personal experience). The observation

S/N	Medullary Cavity Dimension (MCD) (mm)	Bone Diameter (BD) (mm)	Cortical Thickness (CT) (mm)	Cortical Thickness Index (CTI) (mm)
1	5.599	8.754	1.577	0.095
2	6.526	10.516	1.995	0.162
3	11.278	24.279	6.501	0.142
4	12.069	17.969	2.949	0.0868
5	13.122	19.215	3.046	0.084
6	14.815	22.332	3.758	0.089
7	15.432	22.899	3.734	0.087
8	15.587	21.565	2.989	0.073
9	20.668	27.059	3.196	0.062
10	22.694	27.528	2.417	0.047
Mean	13.779	20.212	3.216	0.093
Std Dev	±5.407	±6.341	±1.347	±0.035

TABLE III: Showing cortex and medullary cavity dimensions of Tibia bones in the					
dogs studied with varying degrees of osteopenia					

TABLE IV: Showing cortex and medullary cavity dimensions of Radio-ulna	S/N	Medullary Cavity Dimension (MCD) (mm)	Bone Diameter (BD) (mm)	Cortical Thickness (CT) (mm)	Cortical Thickness Index (CTI) (mm)
bones in dogs	1	15.437	0.265	5.119	0.106
studied with varying degrees of	2	24.368	27.249	1.441	0.028
osteopoenia.	Mean	19.903	13.757	3.280	0.067
	Std Dev	±6.315	±19.081	±2.601	±0.055

development and total wellbeing of the dog

(Dammrich, 1991). Malnutrition especially in

puppies has been associated with defective bone

development, especially those of large dog breeds

in this study may represent the situation in veterinary clinics and hospitals across the country. The VTH, University of Ibadan, is a leading veterinary health centre in south-west Nigeria, and attracts referral, including orthopaedic cases from other veterinary clinics and hospitals in the region (Eyarefe and Oyetayo, 2016; Eyarefe and Adetunji, 2018; Van Niekerk, 2002)

In this study, the primary cause of 50% of fracture cases was trauma with a higher prepondance cases among young dogs (Simon, *et al.*, 2010; Ali, 2013, Singh, *et al.*, 2015. Young dogs have higher incidence of fractures due to their naivety to avoiding danger, and their relatively poor psychosocial adjustment to their environment compared with adult dogs (Ali, 2013; Singh, *et al.*, 2015). In Nigeria, road traffic accident, falling from height and hit with a hard object are the major causes of fracture among younger dogs (Adeyanju *et al.*, 1988; Adeyanju *et al.*, 2004; Akinrinmade, 2014).

Fifty percent of the orthopaedic disorders observed in this study were associated with nontraumatic bone disorders (osteopenia, osteodystrophy, Legg-Calve-Parthes disease, and hyperostosis), with higher prevalence in males than in females, which could be as a result of less oestrogen in males than females, making their bones more brittle as previously reported (Aithal et al., 1999). These conditions, which have been previously reported to be primarily nutritional and secondarily metabolic in nature, were associated with low dietary protein, calorie, vitamin D, calcium, dietary calcium-phosphorus imbalances, and trace minerals deficiencies (Bennet, 1976; Woodard and Wayne 1993; Abeles, et al., 1999; Pye., et al., 2013). Balanced nutrition is extremely important for bone

(Dammrich, 1991; Dodd, et al., 2019). There is dearth of literature regarding the exact normal and abnormal values of cortex and medullary cavity dimensions to establish osteopenia. Osteopenia therefore was established by decreased radiopacity, thin bone cortex, and expanded medullary cavity. These were prevalent among the young dogs studied. In a similar report, bones of puppies were characterized by decrease in cortical density, thin cortices and widened metaphyses/epiphyses (Aithal, et al., 1999; Kumar et al., 2009). These bone radiographic characteristics were also observed in juvenile Koalas (Phascolarctos *cinereus*) diagnosed with metabolic bone diseases (Pye, et al., 2013). In a report by Dodd et al., 2019, severe osteopenia and marked dietary deficiency (calcium, phosphorus, and vitamin D deficiency) were observed in a 4-month-old English sheepdog fed with a raw meat home-made diet and presenting with lameness. In this study, thinner bone cortices with low cortical index were more pronounced in dogs' femur and tibia bones. These porotic bones with thin and weak cortices, often reduce the surgeons' choices of fixatives for fracture management, due to the bone's low potentials at holding fixatives and concomitant healing complications (Fossum et al., 2002). Hypertrophic osteodystrophy (canine scurvy) was observed in some of the young dogs. This condition occurs in young dogs between 3 – 4 months, with preponderance in male dogs than bitches (Lenehan, et al., 1985, Abeles et al., 1999). This condition has also been diagnosed in cats (Yurdakul and Bakir, 2017). The aetiology

and pathogenesis of Hypertrophic osteodystrophy (HOD) still controversial, is however. hypovitaminosis C has been suggested as a potential cause, or a contributing factor to the disease (Bellah, 1993). In most of these cases, administration of quality commercial puppy diet aided correction of observed the bone abnormality and a return of patient limbs' functions, which has corroborated previous reports for the need to feed puppies with balanced quality commercial diet rather than home-made diet fraught with faulty nutritional compositions (Dammrich, 1991; Dodd et al., 2019).

Legg-Calve Parthes disease was less-common in this report (5 cases). This condition results from metabolic and hormonal imbalances, heredity, infection and vascular abnormalities (Ljunggren, *et al.*, 1967, Paatsame, *et al.*, 1968). Most cases do progress to severe osteoarthrosis with a possibility of 25% recovery from lameness following conservative management (rest, limited exercise, analgesia and good nutrition). Excision arthroplasty has been recommended with 84% – 100% success rate (Warren and Dingwall, 1972). In conclusion, bone disorders with or without fracture, are common in young dogs presenting lameness in Nigeria, and this should be evaluated for management, and pet-owners counselling on

Acknowledgement: The authors appreciate Drs Oni ZO and Aremu, AA for their assistance during the manuscript preparation.

pets' nutritional care for proper bone health.

### REFERENCES

ABELES, V., HARRUS, J.M., ANGELES, G., SHALEV, L., AZENBERG, Y. and PERES, I.A. (1999). Hypertrophic Osteodystrophy in six Weimaraner puppies associated with systemic signs. *Veterinary Records* **145**: 130-134.

- ADEYANJU, J.B., MOHAMMED, G. and AMBER, E. (1988). Diaphyseal fracture in small animals. Management and complications at small animals unit, Veterinary Teaching Hospital, Ahmadu Bello University, Zaria. *Tropical Veterinarian*. 6(1): 95-103.
- ADEYANJU, J.B., YAKUBU, S., GARBA, H. and ZOAKA, H. (2004). Orthopaedic problems in small animals in Nigeria: Management and complications. *Vom Journal of Veterinary Science* **1**(1): 28-48.
- AITHAL, H.P., SINGH, G.R. and BISHT, G.S. (1999). Fractures in dogs: A survey of 402 cases. *Indian Journal of Veterinary Surgery*, **20** (1): 15.21.
- AKINRINMADE, J.F. (2014). Evaluation of pattern of pet animal trauma at the Veterinary Teaching Hospital, Ibadan, Nigeria. *Nigerian Veterinary Journal*. 35(3): 1007-1014.
- ALEXANDER, J.W. (1985). Orthopaedic diseases. In: D.H SLATTER (ed), Textbook of Small Animal Surgery. W.B. Saunders, Philadelphia: 2312–2330.
- ALI, L.M.B (2013). Incidence, occurrence, classification and outcome of small animal fractures: A retrospective study (2005-2010). International Journal of Scholarly and Scientific Research 7(3): 191-196.
- BELLAH, J.R. (1993). Hypertrophic osteodystrophy. In: M.J BOJAB (ed), Disease Mechanism in Small Animal Surgery. (2<sup>nd</sup> Edn.). Lea and Febiger Philadelphia, London: 858-864

- BENNET, D. (1976). Nutrition and bone disease in the dog and cat. Veterinary Records, 98:313,
- BENNOUR, E.M., ABUSHHIWA, M.A., BEN ALI, L., SAWESE, O.K., MARZOK, M.A., ABUARGOB, O.M., TMUMEN, S.K., ABDELHADI, J.A., ABUSHIMA, M.M., BENOTHMAN, E.M and EL-KHODERY, S.A. (2014). A retrospective study on appendicular fractures in dogs and cats in tripoli-libya. Journal Veterinary Advances 4(3), 425-431
- CALVE, J. (1910). Sur une forme particuliere de pseudocoxolgie greffee surdes deformations caracteristiques de l'extremite superieure du femur. *Rev. Chir*, **42** :54.
- CAPEN, C.C. (1985) Calcium-regulatory hormones and metabolic bone disease. In:
  C.D. Newton and D. M. NUNAMAKER (eds), Text Book of Small Animal Orthopaedics, J.B. Lippincott, Philadelphia: 673–722.
- DAMMRICH, K. (1991). Relationship between nutrition and bone growth in large and giant dogs. *The Journal of Nutrition*, **121**:5114 -5121.
- DODD, S., BARRY, M., GRANT, C and VERBRUGGHE, A. (2019). Abnormal bone mineralization in a puppy fed an imbalanced meat homemade diet diagnosed and monitored using energy Xray absorptiometry. Journal of Animal physiology and Nutrition, 00: 1-8
- EYAREFE, O.D. and DEI, D. (2014). Retrospective study of prevalence and pattern of surgical conditions. *Global Veterinaria*. **13** (3): 408-413.

- EYAREFE, O.D. and OYETAYO, S.N. (2016).
  Prevalence and pattern of small animal orthopaedic conditions at the Veterinary Teaching Hospital, University of Ibadan. *Sokoto Journal of Veterinary Sciences*, 14 (2): 8-15.
- EYAREFE, O.D. and ADETUNJI, A.G. (2018). Dog breeds acquisition and owners' awareness of associated surgical conditions in Nigeria. *Journal of Veterinary Medicine and Animal Health*, **10** (7):173-179.
- FOSSUM, T.W., CHERYL, S.H., HULSE, D.A., JOHNSON, A.L., SEIM, H.B., WILLARD, M.D. and CARROLL, G.L. (2002). Diseases of the Joint. In: T.W FOSSUM. (ed), Textbook of Small Animal Surgery. (2<sup>nd</sup> Edn.). St Louis Missouri Elsevier Science, Morsby Inc: 1023-1157.
- KUMAR, K., MOGHA, I.V., AITHAL, H.P., AMARPAL, O., KINJAVDEVDEKAR, P., SINGH, G.R., PAWDE, A.M., SETIA, H.C. (2009). Determinants of bone mass, density and growth in growing dogs with normal and osteopenic bones. *Veterinary Research Communications*, 33(1): 57-66
- JENNINGS, J.M., THIELE, R.A., KRYNESKLY, E., WELLMAN, S.S., ATTARIAN, D.E. and BOLOGNESI, M.P. (2016). Independent Analysis of the Dorr Classification of Proximal Femoral Morphology: A Reliability Study. *The Duke Orthopaedic Journal*, **6** (1):12-16.
- LENEHAN, T.M. and FETTER, A.W. (1985). Hypertrophic Osteodystrophy. In: C.D NEWTON and D.M NUNAMAKER (eds), Textbook of Small Animal

Orthopaedics. J.B. Lippincott. Philadelphia: 597-601.

- LIBARDONI, R.D.N., SERAFINI, G.M.C., OLIVEIRA, C.D., SCHIMITES, P.I., CHAVES, R.O., FERANTI, J.P.S., COSTA, C.A.S., AMARAL, A.S.D., RAISER, A.G. and SOARES, A.V. (2016). Appendicular fractures of traumatic aetiology in dogs: 955 cases 2004-2013. Cienc. Rural. 46, 542-546
- LJUNGGREN, G.L. (1967). Legg-Perthes disease in the dog. *Acta Orthopaedica*. *Scandinavica*. 38 Suppl **95**; 1-79.
- NEWTON, C.D. (1985). Etiology, classification and diagnosis of fractures. In: C.D NEWTON and D.M NUNAMAKER (eds). Textbook of Small Animal Orthopaedics, J.B. Lippincott, Philadelphia: 185–193.
- PAATSAME, S., RISSANEM, P. and ROKKANEN, P. (1968). Changes in the hip joint induced with certain hormones. An experimental study on young dogs. *Journal of Small Animal. Practice.* 9: 433.
- PERTHES, G. (1910). Uber Arthritis deformans juvenilis. *Dtsch. Z. Chir.* **107**:111,
- PIERMATTEI, D.L., FLO, G.L. and DE CAMP, C.E. (2006). Handbook of Small Animal Orthopaedics and Fracture Repair. (4<sup>th</sup> Edn.). Saunders –Elsevier, St. Louis: 4-156.
- PYE, G.W., GAIT, S.C., MULOT, B., DE ASUA, M.D.R., MATINEZ-NEVADO, E., BONAR, C.J., STEPHEN, J.B and BINES, E.A. (2013). Metabolic bone disease in juvenile Koalas (Phascolarctos Cinereus). Journal of Zoo and Wildlife Medicine 44 (2): 273-279.

- SCOTT, H. and McLAUGHLIN, R. (2008). Feline Orthopaedics. *The Canadian Veterinary Journal*. 49(3): 267-268
- SINGH, R., CHANDRAPURIA, V.P., APRA, S., BHARGAVA, M.K., MADHU, S. and SHUKLA, P.C. (2015): Fracture Occurrence Pattern in Animals. *Journal of Animal Research*, 5 (3): 611-616.
- SIMON, S.M., GANESH, R.S., AYYAPPAN, G.D., RAO, R., KUMAR, S., KUNDAVE, V.R. and DAS, C. (2010). Incidences of pelvic limb fractures in dogs: A survey of 478 cases *Veterinary World*, 3 (3):120-121
- UnitConverters.net (2019). <u>https://unitconverters.net</u> Accessed on 26/04/2019
- VAN NIEKERK., L.J., VERSTRAETE, F. and ODENDAAL, J. (2002). A comparison of the surgical caseloads of selected companion animal hospitals and veterinary academic hospital in South Africa. Journal of South Africa Veterinary Association; **73** (3):115-118.
- WARREN, D.V. and DINGWALL, J.S. (1972). Legg-Perthes disease in the dog: a review. *Canadian Veterinary Journal*, **13**:135,
- WOODARD, J.C. and WAYNE, H.R. (1993).
  Hyperostosis and Osteopenia In: M.J
  BOJRAB (ed), Disease mechanism in small animal surgery. (2<sup>nd</sup> Edn.).
  Philadelphia, London: 880-891.
- YURDAKUL, A. and BAKIR, B. (2017). Radiological and Biochemical Diagnosis of Skeletal Developmental disorders due to growth in Van Cats. *Van Veterinary Journal*, 28 (3): 131-136.