

# NIGERIAN VETERINARY JOURNAL

ISSN 0331-3026

Nig. Vet. J., September 2020 https://dx.doi.org/10.4314/nvj.v41i3.1 Vol 41 (3): 192 - 213. ORIGINAL ARTICLE

Oocysts Output of Broilers Experimentally Infected with *Eimeria tenella* And Treated with N- Butanol Leaf Extract of *Khaya senegalensis* 

#### Otu, M.O.<sup>1\*</sup>, <sup>2</sup>Lawal I.A, <sup>2</sup>George, D., <sup>3</sup>Abubakar, M.,<sup>1</sup>Sekoni, A.A., Abeke F., Adejoh-Ubani, E., <sup>1</sup>Adeyinka, I. and <sup>1</sup>Ibrahim, M.

<sup>1</sup>National Animal Production Research Institute, Ahmadu Bello University, Zaria, Nigeria.<sup>2</sup>Department of Veterinary Parasitology and Entomology, Faculty of Veterinary Medicine, A.B.U., Zaria, Nigeria.<sup>3</sup>Department of Pharmacognosy and Drug Formulation, Faculty of Pharmaceutical Sciences, A.B.U., Zaria, Nigeria. \*Correspondence author's email address: marthaotu@gmail.com Mobile:: +2348028565087

#### SUMMARY

A study to determine the anticoccidial efficacy of Khaya senegalensis in relation to oocyst shedding by broilers experimentally infected with *Eimeria tenella* was conducted. The development of drug- resistant field strains of *Eimeria* species has prompted the exploitation of alternative methods for controlling coccidiosis and there is an increasing use of medicinal plants as alternatives to orthodox medicine. Fresh leaves of Khaya senegalensis (KS) were collected dried under shade and the extract prepared using the maceration method in 70% methanol. The dried crude extract was partitioned into petroleum ether, chloroform, n-butanol and aqueous portions, dried with phytochemical analysis conducted on them. One hundred and twenty birds reared under standard management practice were divided into six groups (A, B, C, D, E and F). All the groups except group F (uninfected untreated group) were infected at four weeks old with sporulated *Eimeria tenella* oocysts (1.0 x  $10^5$  sporulated oocysts / ml / bird) obtained locally from the intestinal scrapings of experimentally infected broilers. Groups A, B and C were given calculated three dose levels of 11mg/kg, 33mg/kg, 99mg/kg respectively of the prepared nbutanol methanol extract twice daily for 5 days, group D was given Amprolium while E and F were each given 0.2ml water. Faecal samples were collected daily for 4 weeks into clean well labelled polythene bags and analysed in the laboratory for oocyst count using the McMaster counting chamber and were expressed as oocysts count per gramme of faeces. The birds were observed for pathological lesions grossly and histopathologically and the survival rates were determined. Data collected were analysed using analysis of variance and chi square. Results from the Phytochemical studies showed the presence of phenolic compounds in *Khaya senegalensis*. Post-infection faecal examination revealed oocyst load of +++ in all the infected pens (A-E) on the 6<sup>th</sup> day. Comparison of the groups with time showed statistical significance (P<0.05). High

mean oocyst production (A; 156060  $\pm$  67020, B; 261590  $\pm$  144310, C; 211620  $\pm$  114280, D;  $276930 \pm 233650$  and E;  $159230 \pm 100970$ ) among the infected groups one week post infection as well as irregular oocyst production were observed in the course of this study. The higher mean oocysts count obtained in the infected untreated group (1748849  $\pm$  40869) than the extract treated groups in the first week post treatment indicated that the extract had some inhibitory effects on oocyst production. This however, was dose dependent. Among the extract treated group, the 99mg/kg had lower mean oocyst production 2 weeks post treatment (9720  $\pm$  3180) and this was comparable to the group treated with normal dose of the conventional drug Amprolium (8600  $\pm$  40). This was therefore seen as the effective dose. Grossly, the extract had a beneficial effect in alleviating the damages to the caecal epithelium of the infected treated groups compared to the shrunken caeca of the infected untreated groups. The survival percentage was higher in the treated groups compared to the infected un treated group (55%) though Amprolium was more efficacious in the in vivo study with the highest survival rate of 90%. The histopathological lesions observed in the infected birds in this study were consistent with those associated with E tenella infection in which the parasite induced very severe lesions including severe villous atrophy and fusion. The anticoccidial efficacy of *Khaya senegalensis* promises greater areas for research as it relates to drug development and it is recommended that Khaya senegalensis should be exploited further for its anticoccidial properties using other parts of the plant.

Key words: Broiler chickens, Eimeria tenella, oocyst production, Khaya senegalensis, in vivo

#### **INTRODUCTION**

Avian coccidiosis is one of the most common and important diseases in poultry production caused by protozoan parasites of the Eimeria genus (Perez - Carbajal et al., 2010). Seven species of Eimeria have been recognized to specifically parasitize the domestic chicken Gallus gallus with differing levels of pathogenicity and specific areas of localization within the digestive tract (Fornace et al., 2013). The disease is characterized by enteritis and diarrhoea which can become bloody with certain Eimeria species (Dakpogan and Salifou, 2013). The most common and pathogenic species are Eimeria tenella which causes caecal coccidiosis and Eimeria necatrix (Gyorke et al., 2013), while Eimeria acervulina and Eimeria maxima cause chronic intestinal coccidiosis (Chandrakesan et al., 2009). Eimeria tenella is one of the most ubiquitous parasites (Patra et al., 2010) and most pathogenic (Abbas et al., 2008). It is an intracellular obligate protozoan (Abbas et al., 2008) having a complex life cycle of seven day (Cacho et al., 2014) during which it under goes intracellular development and proliferates through characteristic intracellular stages confined to the caecal epithelium (Cacho et al., 2014). The disease is associated with haemorrhagic diarrhoea, emaciation, growth retardation and sometimes death (Takagi et al., 2006). Birds of any age may be affected but problems are not common in chickens under two weeks of 2005). age (Wright. Coccidiosis has remained the most important poultry disease

in Nigeria (Obasi et al., 2006). Lawal et al. (2008) showed that the infection can occur in both local chickens and exotic birds with the former serving mainly as reservoir hosts. The disease causes considerable economic losses in both the layer and broiler industries (Al-Quraishy et al., 2009). Anticoccidial drugs have been in use for more than 50 years and presently almost all commercial broilers are reared with the agents in their feeds (Chandrakesan et al., 2009). The development of drug- resistant field strains and the necessity for withdrawal period for these drugs prior to slaughter prompted the exploitation of alternative methods for controlling coccidiosis (Zulpo et al., 2007). There is an increasing use of medicinal plants and plant products as alternatives to orthodox medicine especially in developing nations (Mikail et al., 2007). Plants native to Nigeria have been experimented and shown to have some anti coccidial activities (Anosa and Okoro, 2011) with the bark of Khaya senegalensis a well known medicinal plant (Sale et al., 2008; Ndjonka, et al., 2011; Kolawole, et al., 2012; Ibrahim et al., 2013) being used to treat coccidiosis, helminthosis and diarrhoea in poultry (Gefu et al., 2000). Yaun et al. (2013) and Nakatani et al. (2002) have described the active compounds of Khaya senegalensis and the identification of phenolic compounds Khaya in senegalensis which are also antioxidants has been indicated to have anticoccidial activities (Naidoo et al., 2008; Meskerem Boonkaewwan, 2013). and Phenolic compounds could be a major determinant of antioxidant potentials of many medicinal plants (Emami, 2007) and are therefore a natural source of antioxidants ((Taheri et al.,

2005; Aberoumand and Deokule, 2008). This study was carried out to ascertain the effectiveness of leaves extract of *Khaya senegalensis* in reducing the oocyst output of experimentally infected broilers.

#### MATERIALS AND METHODS

**Collection and Preparation of Plant materials for Extraction:** Fresh leaves of *Khaya senegalensis* (KS) was collected from the environs of Ahmadu Bello University between the months of March and April due to their high bioactive content at these months (Ademola and Eloff, 2010) and dried under shade away from sunlight.

# Crude Plant Extraction by Maceration Method

Ten kilogramme (10kg) of the dried leaves of *Khaya senegalensis KS* with voucher numbers 900181 (Otu *et al.*, 2009) was ground to powder using mortar and pestle and sieved. Two kilogramme (2kg) of the powder for KS was defatted with 5 litres of Petroleum ether in a Soxhlet apparatus (Quick fit corning Ltd; Stafford, England) at 70°C (Youn and Noh 2001). The leaves were air dried at room temperature and then extracted by maceration method for 72 hours using 70% absolute methanol (WHO, 1998). The crude extract was evaporated to dryness on a water bath at a temperature of 90°C for 6 hours.

**Fractionation of Crude Methanol Extract:** The method of Brain and Turner (1975) was adopted for the partial purification of the dried crude methanol extracts. Thirty grammes (30g) of the dried crude methanol extract for KS was suspended in 300ml of water and partitioned with three portions of 300ml petroleum ether respectively using separate funnels. The petroleum ether portions were each carefully separated into 3 labelled clean 1000ml beakers. Subsequently, the aqueous methanol portions were partitioned with three portions (each 300ml) of chloroform; followed by three equal volume of Nbutanol. The portions were then referred to as petroleum ether, chloroform and Nbutanol and aqueous portions respectively. The solvents were evaporated in a hot water bath 90°C for 6 hours. The dried fractions were stored in a dessicator in well labelled containers until when needed.

Experimental Birds: One hundred and twenty (120) four weeks old birds were obtained from NAPRI, Shika, Zaria, The birds raised were under standard management practice at the Faculty of Veterinary Medicine A.B.U. Zaria for a period of 4 weeks and were on Broiler finisher ration. The birds were randomly divided into six groups namely A, B, C, D, E and F of 20 birds each. Each group were further subdivided into two replicates each having 10 birds. The birds were provided standard anticoccidial- free feed. The feed and water were provided ad libitum during the study period. All the birds were number tagged to maintain their identity.

**Inoculum:** Infective sporulated *Eimeria tenella* oocysts were obtained locally from infected broiler birds. The oocysts from the intestinal scrapings were sporulated using 2.5% potassium dichromate. The sporulated oocysts were filtered using a sieve, centrifuged (750g) for 10 minutes to remove the potassium dichromate and diluted with distilled water (Reck and McQuistion, 1994). The sporulated oocysts were kept in the refrigerator (4°C) until when they were needed.

Infection of birds with the sporulated oocysts: The birds were infected orally at 4 weeks of age with  $1.0 \times 10^5$  sporulated oocysts / ml / bird using insulin syringe (Reck and McQuistion, 1994). Group F was only given 0.2ml of distilled water.

Administration / Treatment of the experimentally infected birds: Three dose levels namely 11mg/kg, 33mg/kg and 99mg/kg were selected from the pilot toxicity experiment (Otu *et al.*, 2016) that did not produce toxic symptoms. These were given to groups A, B and C respectively. Group D was given Amprolium (1.2gm/L) while Group E was infected but not treated. Group F served as the negative control and was not infected or treated but was given 0.2ml of distilled water twice daily for 5 days.

**Dosages of n- butanol Plant Extracts:** Groups A, B and C were given calculated dosages of the n-butanol methanol plant leaves extracts 6 days post infection twice daily for 5 days, while Group D was given Amprolium. However, Groups E (positive control) and F (negative control) were given 0.2mls of distilled water twice daily respectively.

Anticoccidial: Amprolium (Amprolium-20S VMD nvlsa Hoge Mauw 900-2370, Arendonk, Belgium) was used for the treatment of coccidiosis and to compare the anticoccidial efficacy of the plant extract. **Collection and Examination of Faecal Samples:** Faecal samples were collected from the birds in each group daily using clean polythene bags from 4 to 8 weeks of age and examined for the presence of *Coccidia* oocysts. *Eimeria tenella* oocyst output was determined and expressed as per gram of faeces using McMaster counting chamber (Sloss *et al.*, 1994).

**Clinical Signs:** The birds will be observed daily for signs of bloody faeces, depression, decreased feed intake and mortalities.

## **Post Mortem Examinations**

i Gross Pathology: Two birds from each of the 6 groups were selected at random 7 days post treatment and the end of the experiment and sacrificed humanely using cardiac air pumped. Birds were also sacrificed humanely from the positive and negative control groups for post mortem examination. The examined carcasses were for pathological lesions and samples such as the intestines and caeca were taken for histopathology. They were stored in 10% formalin. Appropriate photographs of the gross lesions were also taken.

**ii: Histopathology**: Slides for histopathologic examination were prepared at the Histotechnique laboratory of the Department of Veterinary Anatomy, Faculty of Veterinary Medicine, Ahmadu Bello University, Zaria. Tissues were processed routinely and embedded in paraffin wax. Paraffin sections of about 5µm-6µm were prepared. Deparaffinization in xylene and dehydration in graded series of ethanol was followed by staining with Haematoxylin and Eosin stain. Appropriate photographs of the histopathologic lesions were also taken.

**Pre and Post Microscopic Examination of Intestinal Scrapping**: The birds that were humanely sacrificed for the gross pathology examination also had samples taken from them for microscopic examination of the intestinal scrapping.

Assessment of Response to the Experiment Included: (i) Oocysts count, (ii) clinical signs, (iii) mortality and survival rate, (iv) gross pathology, pre and post treatment microscopic examination of intestinal scrapping and histopathology.

**Statistical Analysis:** Data obtained from the experiment were analyzed with Analysis of Variance (ANOVA) using SAS statistical package of General linear model and Chi square. P values of < 0.05 were considered to be statistically significant.

## RESULTS

Extraction of Plant Material and **Partitioning of Crude Extract:** The extraction of 2kg of the leaves of Khaya senegalensis (KS) with 70% methanol as solvent gave a yield of 436.42g (21%) with the colour of the extract being dark brown (Table 1). The extractive yield output of the partitioned portions of the crude methanol extract of *Khava* senegalensis when petroleum ether, chloroform and n-butanol were used as partitioning solvents for the partitioning of 30g of crude methanolic gave the following; 0.01g (0.03%), 0.25g (0.83%), 6.73g (22.43%) respectively while the aqueous yield was 13.47g (44.9%). The petroleum ether portion was greenish in colour while the chloroform, n-butanol and aqueous methanol portions were brown, reddish brown and brown in colour respectively (Table 2).

**Phytochemical Analysis:** The thin layer chromatography (TLC) plate took 90 minutes to run in the TLC tank eluted in the solvent system of n-butanol, acetic acid and water at the ratio of 6:1:2. The retention factor was determined. The petroleum ether spot had a retention factor ( $R_f$ ) of 0.47cm,

chloroform  $R_{f;}$  0.61, n-butanol;  $R_{f;}$  0.70 and the crude extract of *K* senegalensis  $R_{f;}$  0.84 (Table 3). The TLC plate was sprayed with ferric chloride as the detecting agent and this gave greenish coloured spots which signified the presence of phenols and flavonoids. The greenish colourations were mainly seen in the n-butanol and crude extract fractions of the plant (Plate 1). All the other detecting agents used did not yield any positive colouration.

Table I: Crude Extractive yield of the leaves of Khaya senegalensis used in the study

Plant	Khaya	
	senegalensis	
Plant part collected	Leaves	
Quantity of Plant material collected	10kg	
Quantity of Plant sample extracted	2kg	
Output of crude extract/Percentage Percentage yield after	436.42g	
Extraction	(21%)	
Colour of Extract	Dark brown	

 Table II: Fractional Yield Output of Partitioned Portions of Crude Methanolic Extract of K. senegalensis

<b>Fractionated Portions</b>	Fractional yield Output (grammes/ %)	Colour
Petroleum ether	0.01g (0.03%)	Greenish
Chloroform	0.25g (0.83%)	Brown
N-butanol	6.73g (22.43%)	Reddish brown
Aqueous Fraction	13.47 (44.9%)	Brown

Fractions	Distance travelled by	Distance travelled by Solvent Front $(S_0f)$ in cm	Retention factor $(R_f)$ in cm		
	Spot (S) in cm				
Petroleum ether	3.5	7.6	0.46		
Chloroform	4.6	7.6	0.61		
N-butanol	5.4	7.6	0.70		
Aqueous	6.4	7.6	0.84		
Crude extract	6.9	7.6	0.91		

Table III: Retention factors for the compounds present in the n- butanol fractions of *Khaya* senegalensis extracts.

Keys: cm- centimetre



Plate 1: TLC plate after spraying the various fractions eluted in the solvent system (6:1:2) with Ferric chloride. Note the greenish spots indicating the presence of phenols and flavonoids.

**Clinical Signs:** Pre-treatment clinical signs such as bloody diarrhoea, bloody perineum, feet and feathers, depression and anorexia were observed. No signs were seen prior to the shedding of the oocysts. However, faecal examination revealed oocyst load of +++ in all the infected pens (A-E). Mortalities were recorded in all the infected birds 6 days post infection.

**Gross Lesions:** The gross lesions seen 7 days post- infection lesions were enlarged bloody caeca, friable liver and pale carcass (Plates 2 and 3). Two days post-treatment, dead birds showed moderate caecal lesions and the flesh was moderately pale. There were no gross lesions seen in all the sacrificed birds (12 birds comprising of 2 from each group A-F) 13 days postinfection. However, the caeca of the infected untreated group was shrunken in size when compared to those of the treated groups (Plates 4, 5,6,7,8 and 9).

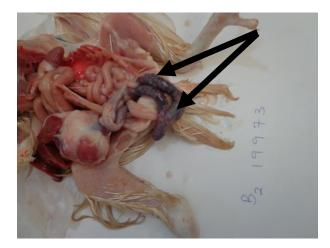

Plate 2: *In situ* appearance of *Eimeria tenella* infected broiler caeca distended with blood six days post infection (arrows)

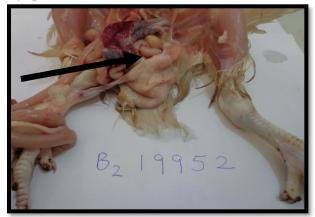

Plate 3: Bloody caecal contents of infected boiler chicken with *Eimeria tenella* six days post infection (arrow)

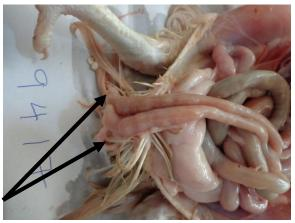

Plate 4: Caeca of an *Eimeria tenella* infected bird one week post treatment with n-butanol fraction of the extract of *Khaya senegalensis* (11 mg/kg) filled with faecal contents (arrows)

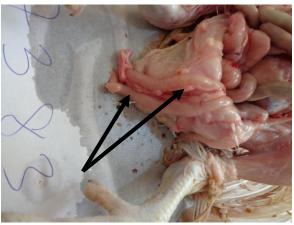

Plate 5: Caeca of an *Eimeria tenella* infected bird one week post treatment with n-butanol fraction of the extract of *Khaya senegalensis* (33 mg/kg) (arrows)

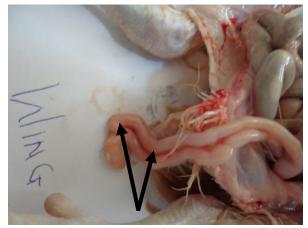

Plate 6: Caeca of an *Eimeria tenella* infected bird one week post treatment with n-butanol fraction of the extract of *Khaya senegalensis* (99 mg/kg) (arrows)

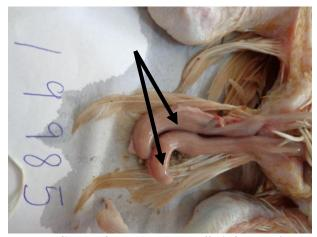

Plate 7: Caeca of an *Eimeria tenella* infected bird one week post treatment with Amprolium (1.2g/l) (arrows)

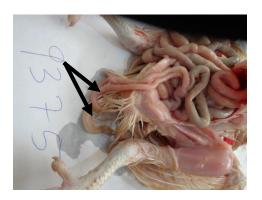

Plate 8: Shrunken caeca of *Eimeria tenella* infected non treated bird (positive control) one week post treatment with water (0.2 ml/ bird) (arrows)

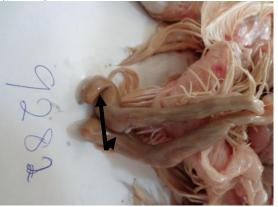

Plate 9: Caeca of a non infected broiler chicken (negative control) one week post treatment with water (0.2 ml/ bird) filled with faecal contents (arrows)

**Pre and Post Infection Microscopic Examination of the Intestinal Scrappings:** Pre-infection microscopic examination of intestinal scrappings revealed no parasitic stages. However, at 7 days post treatment, the untreated infected group (group E) had massive schizonts seen (Plates 10 and 11). The group infected and treated with Amprolium (Group D) had few merozoites and schizonts seen and this was similar to what was obtained in the groups treated with 11mg/kg (group A) and the 99mg/kg (group C) (Plates 12). The un infected and untreated (group F) had no parasites seen in them.

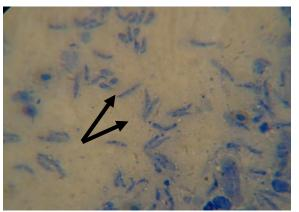

Plate 10: Photomicrograph of merozoites from caecal scrappings of infected un treated birds (arrows). Giemsa stain  $\times$  100 magnification

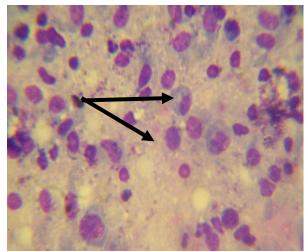

Plate 11: Photomicrograph showing schizonts from caecal scrappings of infected untreated bird (arrows). Giemsa stain  $\times$  100 magnification

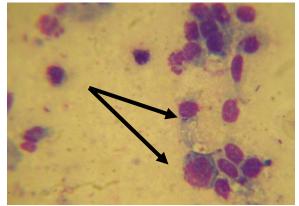

Plate 12: Photomicrograph showing scanty schizonts from caecal scrappings of infected and Amprolium treated bird (arrows). Giemsa stain  $\times$  100 magnification

#### Observation of Oocyst Load and Shedding by *Eimeria tenella* Infected and Extract Treated Birds

Post infection faecal examination revealed oocyst load of +++ in all the infected pens (A-E) on the 6<sup>th</sup> day. Comparison between the groups with One Way Analysis of Variance (ANOVA) showed no statistical significance (P>0.05). However, when groups were compared based on weeks they were statistically significant (P < 0.05). Numerically there were variations in the mean oocyst count with the highest oocyst production observed among the Amprolium treated group first week post infection  $(276930 \pm 233650)$ . Among the extract treated birds infected with Eimeria tenella one week post infection, the highest mean oocyst output was recorded in the 33mg/kg group (261590  $\pm$  144310) while the least was in the 11 mg/kg treated group (156060 ± 67020). One week post treatment, the mean oocyts count of the excreted oocysts was higher in the infected untreated group  $(1748849 \pm 40869)$  than the treated groups which indicated that the extract had some

anticoccidial effect on oocyst production. Group A given extracts at 11mg/kg showed the lowest mean oocysts counts of 1389510± 479250 while the 99mg/kg extract treated group had the highest (1680820  $\pm$  52880). A varied decrease of the mean oocysts count was observed with the Amprolium treated birds one week post treatment with the lowest mean oocysts output of  $340600 \pm$ 184780. However, the situation changed two weeks post treatment among the extract treated groups with the 99mg/kg giving the lowest oocvsts counts of  $9720 \pm 3180$  which was comparable to the Amprolium treated group (8600  $\pm$  40). By the third week post treatment, the 99mg/kg treated group had an outstanding reduction in the mean oocysts counts of  $1920 \pm 680$  and this was the lowest oocysts counts among the infected groups. The positive control treated maintained the highest mean oocysts output from the second week post infection  $1748849 \pm 40869$  rising to  $29570 \pm 9290$  by the end of the experiment. The uninfected birds had no oocysts counts  $(0 \pm 0)$  first week post infection (Tables IV and V).

Group	Doses	Means (± SEM) Oocysts production/gramme of faeces
A (Extract)	11mg/kg	$156060 \pm 67020$
B (Extract)	33mg/kg	$261590 \pm 144310$
C (Extract)	99mg/kg	$211620 \pm 114280$
D (Amprolium)	1.2g/L	$276930 \pm 233650$
E (Positive Control)	0.2ml (water)	$159230 \pm 100970$
F (Negative control)	0.2ml (water)	$0\pm 0$

TABLE IV: Mean Experimental *Eimeria tenella* oocysts production one week post infection

**Key:** P > 0.05: Not statistically significant

Group	Doses	Means (± SEI	Means (± SEM) oocysts production/gramme			
		Week 1	of faeces Week 2	Week 3		
A (Extract)	11mg/kg	1389510± 479250	$13840\pm1600$	$16580 \pm 13100$		
B (Extract)	33mg/kg	1521280± 712960	$10060 \pm 1840$	$7120\pm3200$		
C (Extract)	99mg/kg	1680820± 52880	$9720\pm3180$	$1920\pm680$		
D (Amprolium)	1.2g/L	340600± 184780	$8600\pm40$	$7000\pm4900$		
E (Positive control)	0.2ml (water)	$1748849 \pm 40869$	$39420\pm28920$	$29570 \pm 9290$		
F Negative control)	0.2ml (water) -	$10 \pm 10$	$470 \pm 90$	800 ± 180		

 TABLE V: Mean Weekly Experimental Eimeria tenella Oocysts Production Post treatment

Key:Row factor (P=0.0233),Column factor (P=0.2592),P>0.05: Not statistically significant

#### Survival Rate of Experimentally Infected Birds

Analysis of the survival rate of the experimentally infected birds using Chi square showed that comparisons between the groups were not statistically significant (P>0.05). However, the survival rate was higher numerically (80%, 85%, 70% and 90%) in the medicated groups compared to the infected untreated group E (55%). Among the extract medicated groups, survival rate was numerically higher in the 33mg/kg treated group (85%) which was comparable to the untreated uninfected group (85%) while the least was in the 99 mg/kg treated group (70%). The conventional drug Amprolium treated group maintained the highest survival rate in the medicated group of 90% (Table VI).

#### **Histopathological Lesions**

The histopathological lesions observed were the sloughing of the mucosal surface into the intestinal lumen in the 11mg/kg treated group one week post infection (Plate 13) and desquamation of intestinal epithelium/villi with sloughing into the intestinal lumen in the infected untreated group one week post treatment (Plate 14). However, 4 weeks post treatment, there was reduction and desquamation of the intestinal villi with intact intestine in the 99mg/kg treated groups (Plate 15). No significant findings were seen in Amprolium, uninfected untreated groups as well as all the other groups.

GROUP	Doses	TOTAL	Alive	%	Dead	%	Chi- square	df	P value
A (Extract)	11mg/kg	20	16	80	4	20	9.606	5	0.0872
B (Extract)	33mg/kg	20	17	85	3	15			
C (Extract)	99mg/kg	20	14	70	6	30			
D (Amprolium)	1.2gm/L	20	18	90	2	10			
E (Positive control)	0.2ml(water)	20	11	55	9	45			
F (Negative control)	0.2ml(water)	20	17	85	3	15			

TABLE VI: Survival rate of experimentally infected birds with *E tenella* and treated with different doses of *Khaya senegalensis* 

**Key :** df- Degree of freedom, P>0.05: Not statistically significant

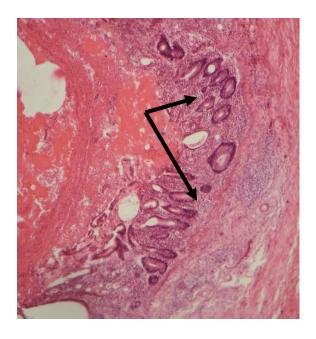

Plate 13: Sloughing of the mucosal surface into lumen of intestine of infected and extract treated (11mg/kg) group one week post infection (arrows) (H and E)  $\times$  40 magnification

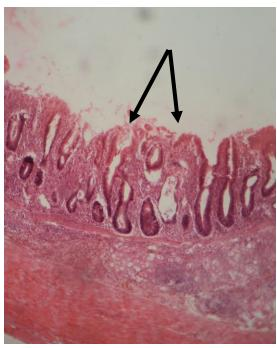

Plate 14: Desquamation of intestinal epithelium/villi with sloughing into intestinal lumen of Positive control (infected untreated group) one week post treatment (arrow). (H and E)  $\times$  40 magnification

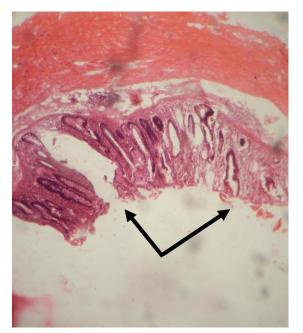

Plate 15: Reduced and desquamation of villi with intact intestines in infected and treated bird with 99 mg/kg four weeks post treatment (arrows). (H and E)  $\times$  40 magnification

#### DISCUSSION

The results of the chromatography showed that Khaya senegalensis has phenols and flavonoids which are secondary metabolites. Studies have shown that sources of natural antioxidants (Emami, 2007) are primarily plant phenolics such as flavonoids that exhibit antioxidant. antimicrobial. anti carcinogenicity and other biological activities (Aziman et al., 2012) and recent pharmacological studies have proven that flavonoids possess antiviral, antibacterial and anti inflammatory activities in vitro (Liu et al., 2015). They also have high antioxidant activity and may have anticoccidial effects (Ferreira et al., 2010). which defined Antioxidants are as substances present at low concentration relative to the oxidizeable substrate which significantly delay or prevent oxidation of the substrate (Anyasor and Ogunwenmo,

2010; Okugbo and Oriakhi, 2015). Free radicals inevitably produced are in biological systems and also exogenously when they are in excess cause damaging effects on cells and antioxidants combat free radicals by intervening at any one of the three major steps of the free radical mediated oxidative processes viz initiation, propagation and termination (Kedare and Singh, 2011). Studies show that the human body does not synthesize overwhelming amounts of anti oxidants (Halliwell, 1990) and this indirectly can be related to poultry to compensate for the damaging effects of reactive oxygen species (ROS) and oxygen free radicals (Anyasor and Ogunwenmo, 2010). The production of synthetic antioxidants such as butylated hydroxyl toluene, gallic acid esters and tertiary butylated hydroquinone which have the potential to neutralize free radicals, have been criticized due to possible toxic effects, solubility along with moderate low antioxidant activity (Kothari and Seshadri, 2010). Anti oxidant from plant sources are currently receiving increasing attention due to their potential health benefits, availability and affordability (Omoregie et al., 2014). Also anti oxidant compounds such as flavonoids containing compounds which inhibit growth of pathogens and are least toxic to host cells are good candidates for new drug developments (Aziman, et al., 2012). This can be applied to Khaya senegalensis which can have its natural compounds antioxidant harnessed for therapeutic purposes due to its availability and affordability as well as its beneficial health implications.

The greenish colouration obtained when Ferric chloride was sprayed on the plate is in agreement with Anyasor et al. (2010) in which he also obtained greenish colouration when ferric chloride was sprayed on flavonoids containing extracts. The result of the chromatography also implied the active ingredients were present mainly in the nbutanol and crude extract fractions. The high tendency of polyphenols to chelate metal ions may contribute to their antioxidant activity by preventing redox-active transition metals from catalyzing free radical formation and may be responsible for the greenish colouration seen when ferric chloride was sprayed on the extract (Aude and Edwards-Levy, 2011).

The large R<sub>f</sub> values obtained indicate that non polar compounds were mainly present in the n-butanol, aqueous and crude extract This implies that the phenolic fractions. compounds present in Khaya senegalensis were non polar and so would not easily dissolve in polar solvents example of which is water. Also the speed with which the spots easily moved up the plate suggested they had less attraction for the stationary phase. This is in agreement with Cannell who reported that (1998)non-polar compounds have less affinity for the stationary phase and will move comparative very quickly up the plate and therefore have relatively larger R<sub>f</sub> values.

The clinical signs and lesions observed in the birds challenged with *Eimeria tenella* such as bloody diarrhoea, high mortality and distended caeca with bloody faeces and mucous debris on the sixth day experimental infections are in agreement with the previous studies (Patra *et al.*, 2010; Zaman Otu et al.

*et al.*, 2012; Meskerem *et al.*, 2013). The severity of the lesions observed in this study could be as a result of the challenge of  $1 \times 10^5$  of sporulated oocysts of *Eimeria tenella* given to each of the experimental groups A-E respectively. This is similar to the results obtained by Conway *et al.* (1993) in a study in which he challenged birds with  $1 \times 10^4$  of sporulated oocysts of *Eimeria maxima* and *Eimeria acervulina*. However, Zulpo *et al.* (2007) in a later study had lower severity of infection when he challenged birds with  $2 \times 10^4$  of sporulated oocysts of *Eimeria tenella*, *Eimeria maxima* and *Eimeria acervulina*.

The high mean oocyst production (A;  $156060 \pm 67020$ , B;  $261590 \pm 144310$ , C; 211620 ± 114280, D; 276930 ± 233650 and E;  $159230 \pm 100970$ ) obtained among the infected groups one week post infection is in agreement with Myung-Jo. (2014) where the peak production of oocyst production for a comparative study on Eimeria tenella, Eimeria acervulina and Eimeria maxima showed that Eimeria tenella and Eimeria *maxima* both had peak productions on the 7<sup>th</sup> day. Also the irregular oocyst production observed in this study is in agreement with Myung –Jo. (2014) who had similar results. The higher mean oocysts count obtained in the infected untreated group (1748849 ± 40869) than the extract treated group in the first week post treatment indicated that the extract had some inhibitory effects on oocyst production. This however, depends on the dose of the extract administered. This is again in agreement with Myung-Jo. (2014) who stated that the inherent difference in reproductive potential is high for Eimeria tenella which are dependent on some factors

such as the potential to produce in a nonimmune host, immunity or resistance of the host, nutrition and strain differences of the host. Among the extract medicated group, the high mean oocyst production by the 11mg/kg group (13840  $\pm$  1600) 2 weeks post treatment suggests the dose was not adequate to prevent oocyst production in contrast to the 99mg/kg which had lower mean oocyst production (9720  $\pm$  3180) and was comparable to the Amprolium treated group (8600  $\pm$  40), thus was the effective dose. This was also in line with the statistical result which showed statistical significance (P<0.05) when the groups were compared with time. Also the anticoccidial effect of the extract on the reproductive potentials of the parasite could be seen in the infected untreated group which had a mean oocyst output of  $29570 \pm 9290$  at three weeks post treatment compared to the 99mg/kg treated with mean oocyst output of  $1920 \pm 680$ . Amprolium, however, in this case had a mean oocyst output of 7000  $\pm$ 4900 at three weeks post treatment. This result is in agreement with Nwosu et al. (2011) who reported that in a study conducted, K senegalensis had some anticoccidial effect mediated by reduction in oocyst production.

The presence of schizonts and merozoites seen in caecal scrappings showed that reproductive activities of the parasites were not completely halted even after treatment. It also shows that the endogenous stages were not susceptible to the extracts at all doses although the population in the medicated infected group were lower than those seen in the infected un medicated groups. However, grossly the extract had a

beneficial effect in alleviating the damages to the caecal epithelium of the infected treated group. This is in agreement with Al-FIfi, (2007) who suggested the phenolic contents of extracts possessed anti inflammatory properties which might act in the caecal epithelium cell protection which is detrimental to the coccidia reproductive activities. The shrunken caeca of the infected untreated group compared to the intact caeca of the medicated and un medicated groups is in agreement with Jordan (1990) who associated this with the effect of the coccidia organism on the caecal epithelium. The uninfected untreated group had no parasite found in them one week post infection.

The survival percentage was higher in the treated groups compared to the infected un treated group (55%). Comparisons of the groups with each other yielded no statistical significance **(P** > 0.05), however. Amprolium was highly efficacious in the *in* vivo studies with the highest survival rate (90%) among the infected and treated groups. Among the extract treated groups, the survival rate was numerically higher in the 33mg/kg (85%) treated group which was comparable to the un infected untreated group (85%) while the least was in the 99mg/kg treated group (70%). The inverse trend in the survival rate and the dose of the extract can also not be easily explained as the expectation should be higher dose, higher survival rate. The higher survival rate at lower doses could be as a result of the therapeutic effect of the phenolic components of the plant (Otu et al., 2016). These antioxidants could have played a role in the survival of the birds as they have been

identified in helping to block the action of/or inactivate lipid free radicals or by preventing the decomposition of hydroperoxides into free radicals which have been implicated in several stresses related to gastrointestinal injuries (Pourmorad *et al.*, 2006; Sani *et al.*, 2013). This potential mechanism makes the diverse group of phenolic compounds an interesting target in search for health beneficial phytochemicals (Akinpelu *et al.*, 2010).

The histopathological lesions observed in the infected birds in this study are consistent with those associated with Eimeria tenella infection in which the parasite induced very severe lesions including severe villous atrophy and fusion of the villi (McDougald and Reid, 1997; Khadim, 2014). The most pathogenic stage of Eimeria tenella is mainly due to the second generation schizonts which cause extensive tissue damage, bleeding, disruption of caecal glands and the destruction of the mucosa and the muscularis layer (McDougald and Fitz-Coy, 2008). The lesions still observed in the 99mg/kg group 4 weeks post treatment shows the irreversible damages done to the intestine by the Eimeria tenella parasite even though physically the birds appeared to have overcome the infection.

#### CONCLUSION

The anticoccidial efficacy of *Khaya* senegalensis in relation to oocyst shedding promises greater areas for research as it relates to drug development. This was demonstrated with some of the anticoccidial activity *in vivo* in which the n-butanol fraction of the extract at a dose of 99mg/kg reduced the mean oocysts counts of *Eimeria* 

*tenella* to  $9720 \pm 3180$  two weeks post treatment and this was comparable to the standard drug (Amprolium;  $8600 \pm 40$ ). Also the *in vivo* model was found to be useful for quick and verifiable anticoccidial potency of plant preparations against *Eimeria* parasites. It is recommended that *Khaya senegalensis* should be exploited further for its anticoccidial properties *in vitro* and *in vivo* using other parts of the

#### **Conflict of Interest**

plant.

The authors declare no conflict of interest.

#### Acknowledgment

The authors wishes to thank the Head of Department and staff Department of Veterinary Parasitology, and Entomology, Faculty of Veterinary Medicine, ABU Zaria, staffs of the Avian Clinic, Veterinary Teaching Hospital, Faculty of Veterinary Medicine, ABU Zaria and the Poultry Research Programme NAPRI/ABU, M. Bako, A. Mohammed, K. Kabiru, D. Leo, @@Kate Y,. Magaji, Y. Mohammed, for the assistance rendered during the course of the work.

#### REFERENCES

ABBAS, R.Z., IQBAL, Z., SINDHU, D., KHAN, M.N. AND ARSHAD, M.

> (2008): Identification of Cross Resistance and Multiple Resistance in *Eimeria tenella* Field Isolates to commonly used Anticoccidials in Pakistan. *The Journal of Applied Poultry Research.* **17** (3): 361-368.

#### ABEROUMAND, A. AND DEOKULE,

S.S. (2008): Comparison of phenolic compounds

of some edible plants of Iran and

India. *Pakistan Journal of Nutrition*. 7:582-585

ADEMOLA, L.O. AND ELOFF, J.N.

(2010): *In vitro* antihelminthic activity of *Combretum molle* (R.Br.ex G.Don) (*Combretaceae*) against *Haemonchus contortus* ova and larvae. *Veterinary* 

Parasitology.**169** (1-2): 198-203

- AKINPELU, D.A., AIYEGORO, O.A.
  - AND OKOH, A.C. (2010): The *in vitro* antioxidant property of Methanolic extract of Afzelia africana (Smith). Journal of Medicinal Plants Research. 4: 2021-2027
- AL-FIFI, Z.I.A. (2007): Effects of Leaves Extract of *Carica papaya, Vernonia amigdalina* and *Azadiratcha indica* on the coccidiosis in Free- Range Chickens. *Asian Journal of Animal Sciences.* **1**: 26-32.
- AL-QURAISHY, S., ABDEL-BAKI, A.S.
  - AND DKHIL, M.A. (2009): Eimeria tenella Infection among
    Broiler Chicks Gallus domesticus in
    Riyadh City, Saudi Arabia.
    Journal of King Saud University-

*Science*. **21** (3): 191-193.

- ANOSA, G.M. AND OKORO, O.J. (2011): Anticoccidial Activity of the Methanolic Extract of *Musa paradisiaca* Root in Chickens. *Journal of Tropical Animal Health Production.* **43**: 245-248
- ANYASOR, G.N. AND OGUNWENMO, K.O. (2010): Comparative Antioxidant, Phytochemical of Aqueous and Methanolic Extracts of *Vernonia*

amygdalina and Talinum triangulare. Pakistan Journal of Nutrition.

**9** (3): 259-264.

ANYASOR, G.N., OGUNWENMO, K.O., OYELANA, O.A., AKPOFUNURE,

B.E. (2010):

Phytochemical constituents and antioxidant activities of aqueous and methanol

stem extracts of *Costus afer* Ker Gawl (Costaceae). *African Journal of Biotechnology*. **9** (31): 4880-4884

- AUDE, M. AND EDWARDS-LEVY, F. (2011): Encapsulation of Natural Phenolic compounds: *A Review. Pharmaceutics.* **3** (4): 793-829
- AZIMAN, N., ABDULLAH, N., NOOR, Z.M., ZULKIFLI, K.S., KAMARUDIN, W.S.S.W. (2012): Phytochemicalconstituents and*In Vitro* Bioactivity of ethanolic aromatic herb extracts. *Sains Malaysiana.* **41** (11): 1437-1444.
- BRAIN, K.R. AND TURNER, T. D. (1975): The Practical Evaluation of Phytopharmaceuticals and Therapeutics. Wright-Scientechnica, Bristol. Pp10-30.CACHO, E., GALLEGO, M., LILLEHOJ, H.S., QUILEZ, J., LILLEHOJ, E.P.,

RAMO, A. AND SANCHEZ-ACEDO, C. (2014): IL-17A Regulates *Eimeria tenella* schizont maturation and migration in Avian coccidiosis. *Veterinary Research.* **45**: 25.

CANNELL, R.J.P. (1998): Natural Products Isolation. Humana Press Inc. 999

Riverview Drive, Totowa, New Jersey. Pp 15, 24-27 and 32-33. CHANDRAKESAN, P., MURALIDHARAN,K., KUMAR, V.D., PONNUDARAI, G., HARIKRISHNAN, T.J. AND RANI, K.S.V.N. (2009): Efficacy of Herbal Complex against coccidiosis in Broiler Caecal Chickens. Veterinarski Archiv. 79 (2): 199-123. CONWAY, D.P., SASAI, K., GAAFAR, S.M. AND SMOTHERS, C.D. (1993): Effects of Different Levels of oocyst inocula of Eimeria acervulina, E. tenella and E. maxima on plasma constituents, packed cell volume. lesion scores and performance in chickens. Avian Diseases. 37: 118-123. DAKPOGAN, H.B. AND SALIFOU, S. (2013): Coccidiosis prevalence and Litter-Based high intensity in stocking density layer rearing system of Benin. Journal of Animal and Plant Sciences. 17 (2): 2522-2526. EMAMI, S. (2007): Antioxidant activity of leaves and fruits of Iranian conifers. Evidence based Complementary and Alternative Medicine. 4 (3): 313-319 FERREIRA, J.F., LUTHRIA, D.L., SASKI, T. AND HEYERICK, A. (2010): Flavonnoids from Artemisia annua L. as antioxidants and their potential synergism with Artemisinin against malaria cancer. Molecules. 15 (5):

3135-3170

FORNACE, K.M., CLARK, E. L., MACDONALD, S. E., NAMANGALA, B., KARIMURIBO, E., AWUNI, J.A., THIEME, O., BLAKE, D.P. AND RUSHTON, J. (2013): Occurrence of *Eimeria* species Parasites on Small-Scale Commercial Chicken Farms in Africa and Indication of Economic Profitability. PLos ONE 8 (12):e84254.doi: 10.1371/journal.pone.0084254.

GEFU, J. O., ABDU, P.A AND ALAWA C.
B. (2000): Ethno Veterinary Practices Research and Development. In: Proceedings of an International Workshop on Ethno veterinary Practices held in Kaduna, Nigeria. Pp 62, 79

GYORKE, A., POP, L. AND COZMA, V. (2013): Prevalence and Distribution of *Eimeria* species in broiler chicken farms of different capacities. *Parasite*. **20**: 50

HALLIWELL, B. (1990): How to characterize a biological antioxidant. *Free Radical Research Communications Journal.* **9**: 1-32

IBRAHIM, M.A., MUSA, A.M., ALIYU, A.B., MAYAKI, H.S., GIDEON, A., AND ISLAM, M.S. (2013): Phenolic-rich fraction of *Khaya* senegalensis stem bark: anti trypanosomal activity and amelioration of some parasite pathological induced changes. Pharmaceutical Biology. 51: 906-913.

JORDAN, F.T.W. (1990). Poultry diseases.

- KADHIM, L.I. (2014): Histopathological changes of broilers Immunised with sonicated Oocysts against *Eimeria tenella*. *International Journal of Advanced Biological Research.* 4 (1): 31-35
- KEDARE, S.B. AND SINGH, R. P. (2011): Genesis and development of DPPH method of antioxidant assay. *Journal of Food Science and Technology*.
  48 (4): 412-422
- KOLAWOLE, O.T., KOLAWOLE, S.O., AYANKUNLE, A. A. AND OLANIRAN, O.I. (2012): Anti hyperglycaemic effect of *Khaya* senegalensis stem bark aqueous extract in Wister rats. *European Journal of Medicinal Plants.* 2: 66-73
- KOTHARI, V. AND SESHADRI, S.
  - (2010): Antioxidant activity of seed extracts of *Annona squamosa* and *Carica papaya*. *Nutrition and Food Science*. **40** (4): 403-408
- LAWAL, A.I., JATAU, I.D., MUSA, B. AND SALEH, U. (2008): Studies on Coccidia Infection in Local Chickens (Gallus gallus domesticus) in Zaria and the Implications for the Commercial Poultry Production. Journal of Advancement in and Pharmaceutical Medicinal Sciences. 2 (1): 62-65.
- LIU, L., GUO, L., ZHAO, C., WU, X.,

WANG, R. AND LIU, C. (2015): Characterization of Intestinal absorption of seven flavonoids from the flowers of *Trollius chinensis* using the Caco-2 cell monolayer model. PLos ONE 10(3); e0119263.

- MCDOUGALD, L.R AND FITZ-COY,
  - S.H. (2008): Protozoal Infection. In:
    Saif, Y.M. (ed). Diseases of Poultry.
    Twelfth Edition. Blackwell
    Publishing. Ames,
    Iowa. Pp 1068-1080.
- MCDOUGALD, L.R. AND REID, W.M. (1997): Coccidiosis in B.W.Calnek (Editor). Diseases of Poultry. Tenth Edition. Iowa State University Press, Ames.
- MESKEREM,A. AND BOONKAEWWAN, C. (2013): Protective Effect of *Moringa stenopetala* Leaf supplemented Diets on *Eimeria tenella* infected Broiler Chickens in Debre Zeit, Central, Ethiopia. *Kasetsart Journal* (*Natural Sciences*). **47**: 398-406.
- MESKEREM,A. AND BOONKAEWWAN, C., GONGRUTTANANUM, N. AND VONGPAKORN, M. (2013): Haematological, Biochemical and Histopathological changes caused by coccidiosis in chickens. *Kasetsart Journal (Natural Sciences).* **47**: 238-246.

MIKAIL, H.G. AND AJAGBONNA, O.P. (2007): Efficacy of Aqueous Bulbs Extract of Garlic (*Allium sativum*) in Experimental Infection of *Trypanosoma brucei brucie* in Rabbits. *Tropical Veterinarian*. 25
(4): 132 – 135

- MYUNG-JO, Y. (2014): The Comparative Analysis of Infection Pattern and Oocyst output in *Eimeria tenella*, *E. maxima* and *E. acervulina* in young broiler chicken. *Veterinary World*. *EISSN*: 2231- 0916
- NAIDOO, V., MCGAW, L.J., BISSCHOPS, S.P., DUNCAN, N., ELOFF, J.N. (2008): The value of plant extracts with anticoccidant activity in attenuating coccidiosis in broiler chickens.*Veterinary*

Parasitology.153: 214-219.

- NAKATANI, M., ABDELGALEIL, S.A., IWAGAWA, T., DOE, M. AND NAKATANI, M. (2002): Antifungal Limnoid from the fruits of Khaya senegalensis. Fitoterapia. 75: 566-572NDJONKA, D., AGYARE, C., LUERSEN, K., DJAFSIA, B., ACHUKWI, D AND NUKENINE, E.N. (2011): In vitro Cameroonian activity of and Ghanian medicinal plants on parasitic (Onchocerca ochegi) and free living (Caenorhabditis *elegans*) nematodes. Journal of *Helminthology*. **85**: 304-312
- NWOSU, C.O, YAHAYA, K. AND IGBOKWE, I.O. (2011): Toxicity and Anticoccidial Efficacy of Some Plants used in the Traditional Treatments of Avian coccidiosis in Semi-arid North eastern Nigeria. *Research Journal of Parasitology.* 6: 18-30.
- OBASI O. L, IFUT O.J. AND OFFIONG E. A. (2006): Outbreak of caecal coccidiosis in a Broiler Flock Post

New Castle Disease Vaccinations. Journal of Animal and Veterinary Advances. **5** (12): 1239 – 1241.

OKUGBO, T. AND ORIAKHI, K. (2015): A Comparative Study of *In Vitro* 

Antioxidant Activity and Phytochemical Constituents of methanol Extract of Aframomum melegueta and Costus afer leaves. Jordan Journal of Biological Sciences. 8 (4): 273-279

OMOREGIE, E.S., ORIAKHI, K., OIKEH, E.I., OKUGBO, O.T. AND AKPOBIRE, D. (2014): Comparative study of phenolic

content and antioxidant activity of leaf extracts of *Alstonia boonei* and *Eupatorium odoratum*. *Nigerian Journal of Basic and Applied Science*. **22** (3&4): 91-97

- OTU, M.O., LAWAL, A.I., SACKEY, A.K.B. AND GEORGE, B.D. (2009): Comparative Studies on the Trypanocidal Properties of Leaf extracts of *Khaya senegalensis*, *Gueira senegalensis* and *Tamarindus indica* plants on *Trypanosoma brucei* infection in Albino mice. M.Sc. Thesis. Ahmadu Bello University, Zaria.
- OTU, M.O., I.A. LAWAL, B.D.J., GEORGE AND M.S. ABUBAKAR (2016): *In vitro* and *in vivo* anticoccidial activities of extracts of *Khaya senegalensis* (Desr. A. Juss.) Against *Eimeria tenella* in Broiler Chickens. Ph.D Thesis. Ahmadu Bello University, Zaria.

PATRA, G., ALI, M.A., CHANU, K.V.,

# JONATHAN, L., JOY, L.M.,

- PRAVA, M., RAVINDRAN, R., DAS, G. AND DEVI, L.I. (2010): PCR Based Diagnosis of *Eimeria tenella* Infection in broiler Chickens. *International Journal of Poultry science*. **9** (8): 813-818.
- PEREZ-CARBAJAL, C., CALDWELL, D., FARNELL, M., STRINGFELLOW,
  K., POHL, S.,CASCO, G., PRO-MARTINEZ, A. AND RUIZ-FERIA, C.A. (2010): Immune
  Response of Broiler Chickens fed different levels of Arginine and
  Vitamin E to a coccidiosis vaccine and *Eimeria* challenge. *Poultry Science.* 89 (9): 1870-1877.
- POURMORAD, F., HOSSEINIMEHR, S.J. AND SHAHABIMAJD, N. (2006):

Antioxidant activity phenols, flavonoids, content of selected Iranian medicinal plants. *South Africa Journal of Biotechnology*. **5**: 1142-1145

RECK, M. AND MCQUISTION T.E.

(1994): The Anticoccidial Effects of Amprolium, Monensin, and Sodium sulfamethazine in Farm- Reared Chukar Patridges (*Alectons graeca*) in Illinois. *Transactions of the Illinois state Academy of Science*. **87** (1, 2): 51-59.

- SALE, M., DE, N., DOUGHART, J.H. and PUKUMA, M. S. (2008): *In Vitro* assessment of antibacterial activity of bark extracts of *Khaya senegalensis*. *African Journal of Biotechnology*. **7**: 3443-3446
- SANI, G.L., MOHAMMED, M., JALALI, S. J., ABOLGHASEMI, S. A. AND

ROOSTAIE, A. M.M. (2013):

Extract and leaf powder effect of *Artemisia annua* on performance, cellular and humoral immunity in broilers. *Iranian Journal of Veterinary Research, Shiraz University.* 14 (1):15-20

- SLOSS, M.W., KEMP, R.I AND ZAJAE,
  A.M. (1994): Veterinary Clinical
  Parasitology. 6<sup>th</sup>Edition. Iowa State
  University Press, Ames, IA. Pp 3-93
- TAHERI, H.R., RAHMANI, H. R. AND POURREZA, J. (2005): Humoral Immunity of Broilers is affected by Oil extracted propolis (OEP) in the diet. *International Journal* of Poultry Science. 4: 414-417.
- TAKAGI, M., KURIYAGAWA, T.,
  HIROSE, J., RYUNO, T., IMURA,
  Y., OKAMOTO, K., OMATA, Y.,
  YASUI, T.AND DEGUCHI, E.
  (2006): Anticoccidial Efficacy of
  Natural Herbs Extracts in Calves.
  Journal of Animal and Veterinary
  Advances. 5 (12): 1096-1100.
- WORLD HEALTH ORGANIZATION (1998): WHO monographs on the selected medicinal plants. WHO Geneva. WRIGHT, E. (2005): Coccidiosis. Publication of Queensland Department of EmploymentEconomic Development and Innovation. The State of Queensland, Primary Industries and Fisheries within the Department of Employment,Economic Development and Innovation.
- YAUN, C.M., TANG, G.H., WANG, X.Y., ZHANG, Y., HUA, H.M., GUO, F.,

Otu et al.

LIAO, J.H., ZOU, T., ZOU, G.Y., HE, H.P. AND HAO, X.I. (2013):

Two new compounds from *Khaya* senegalensis. Journal of Asian natural Products Research. **15** (6): 638-643

YOUN, H.J. AND NOH, J.W. (2001):

Screening of anticoccidial effects of Herb Extracts against *E tenella*. *Veterinary Parasitology*. **96**: 257-263.ZAMAN, M. A., IQBAL, Z., ABBAS,R.Z. AND KHAN, M.N.(2012): Anticoccidial activity of Herbal complex in broiler chickens challenged with *Eimeria tenella*. *Parasitology*. **139** (2): 237-243.

ZULPO, D.L., PERETTI, J., ONO, L.M., LONGHI, M., OLIVEIRA, M.R., GUIMARAES, I.G., HEADLEY, S.A., GUIMARAES JUNIOR, J.S. AND GARCIA, J.L. (2007): Pathogenicity and Histopathological Observations of Commercial Broiler Chicks Experimentally Infected with Isolates of *Eimeria tenella*, *E. acervulina* and *E. maxima. Semina: Ciencias Agrarias, Londrina.* 28 (1): 97-104.