

NIGERIAN VETERINARY JOURNAL

ISSN 0331-3026

Nig. Vet. J., December 2020 https://dx.doi.org/10.4314/nvj.v41i4.3 Vol 41 (4): 304- 312. ORIGINAL ARTICLE

# Pathomorphology of Liver and Kidney in Chronic Carbon Tetrachloride (CCl<sub>4</sub>) Toxicity in Splenectomised Female Albino Rats

Unamba-Oparah, I.C.<sup>1</sup>, Unamba-Oparah, C<sup>2\*</sup>., Okonkwo, J.C<sup>1</sup>., Njoku, N.U<sup>2</sup>., Nwagbara, N.D<sup>1</sup>.

<sup>1</sup> Department Of Veterinary Pathology, Michael Okpara University Of Agriculture, Umudike, <sup>2</sup> Department Of Veterinary Surgery and Radiology, Michael Okpara University Of Agriculture, Umudike, \*Corresponding author: Email: unambaoparahc@gmail.com, Tel No: +2348030942147

## SUMMARY

Splenic abnormalities including splenomegaly and hypersplenism are common findings in animals with liver fibrosis/cirrhosis. This work sought to investigate the effect splenectomy will have on the pathomorphology of the liver and kidneys of rats with carbon tetrachloride (CCl<sub>4</sub>) – induced chronic liver damage. Eighteen eight month old female albino rats were randomly assigned into three groups of six rats each. Group I was the untreated and served as the control. Group II was intact (not splenectomised), while Group III was splenectomised. Groups II and III were injected with 10 % CCl<sub>4</sub> at the dose of 3 ml/kg body weight intraperitoneally, every five days. After 90 days, both groups II and III liver and kidneys showed pathologic changes consistent with chronic liver damage. Grossly there were nodular lesions in the livers while microscopically fibrosis and regeneration were observed. In the kidneys, interstitial congestion and generalised nephrosis were observed microscopically. However, it was also observed that these gross and the microscopic changes progressed in the liver of the splenectomised (Group III) than that from the unsplenectomised (Group II), while the pathology seen in the kidneys of Group II was more severe than in Group III. This suggested advanced fibrotic and regenerative changes in the pathomorphology of both the liver and kidney of splenectomised rats with chronic liver damage.

Key words: splenectomy, chronic, pathomorphology, liver, kidney, regeneration.

#### **INTRODUCTION**

Many metabolic changes occur in the liver allowing for uptake of nutrients from food and for the metabolism of xenobiotics (Moore and Dalley, 2006). In the adult animal, the liver is the largest organ, the largest gland and one of the most vital organs sustaining the life of the animal. It lies mainly in the right upper quadrant of the abdomen where it is conveniently protected by the thoracic cage and the diaphragm (Ozougwu, 2017). The liver functions primarily to control or modulate the safety of all ingested substances, including drugs and food absorbed from the digestive system before the eventual distribution of these substances or their metabolites to the systemic circulation (Allen, 2002). Essentially therefore, the functions of the liver in adult species are to metabolise carbohydrates, proteins and fat, the detoxification of drugs and toxins, storage of glycogen, vitamins and minerals, as reservoir of blood, filtration of microbes, excretion of bile and urea, as well as immunological functions via the resident phagocytic kupffer cells (Guyton The liver is thus and Hal, 2006). continuously exposed to a lot of metabolic insults and metabolic stress and in spite of its functional and structural resilience, liver diseases still occur regularly in man and animal species.

The kidneys as found in all vertebrates primarily function to maintain homeostasis by regulating body fluid levels, electrolyte balance, and other factors that keep the internal environment of the body comfortable consistent and (William. 2000). They also serve to remove waste products from the body, regulate blood pressure (Pennabecker, 2004) in addition to the secretion of active compounds (Brattin, 1985). Because of its role in the filtration, metabolism, and excretion of compounds, the kidney remains one of the most important organs examined in toxicological studies and is often the site of test-article-induced lesions (Mebius and Kraal, 2005). Patients with liver cirrhosis are prone to acute kidney injury (Jiang, 2011). Hepato-renal syndrome as initiated by progressive portal hypertension, may be prematurely triggered by bacterial and non-bacterial systemic inflammatory reactions. excessive diuresis. gastrointestinal haemorrhage, diarrhoea or nephrotoxic agents (William, 2000). One of the last events in the natural history of chronic liver disease is acute kidney injury (Brattin, 1985).

The spleen is a secondary lymphoid organ that has been known to influence the progression of multiple diseases, notably liver cirrhosis (Li et al., 2017). Splenomegaly, usually revealed by ultrasonography, is a common finding in cases of chronic liver diseases involving cirrhosis and portal hypertension, as well as those with cystic fibrosis (Orlando et al., 2011). Hypersplenism, a clinical syndrome in which the spleen is overactive is characterized by splenomegaly, and is associated with the destruction of one or more cell lines in the peripheral blood (Ferri, 2007). It correlates with, and has postulated facilitate been to the progression of liver fibrosis to cirrhosis, although the precise mechanisms for this remain poorly understood (Li et al., 2017). In severe cases of splenomegaly and hypersplenism, splenectomy is performed to correct the effects of low blood cell and platelet counts (Yoshida et al., 2012) and can effectively improve liver function (Ushitoraet al., 2011).

Carbon tetrachloride (CCl<sub>4</sub>), commonly hepatotoxity used to induce in experimental models for studies in acute and chronic liver failure (Gregory, 2006), is a colourless and non-inflammable liquid chemical. and is an environmental pollutant known to cause tissue necrosis or cell damage causing leakage of the enzyme content into the general circulation where it is transported to other organs (Vidona et al., 2018). Carbon tetrachloride  $(CCl_4)$ undergoes biotransformation in the liver leading to the production of toxic metabolites; the highly reactive trichlormethyl free radical and the peroxytrichlormethyl radical both of which are strongly hepatotoxic (Vidona et al., 2018).

This work seeks to throw more light on what is known of the pathomorphologies of the liver and kidney in chronic carbon tetrachloride (CCl<sub>4</sub>) toxicity in splenectomised and non-splenectomised female albino rats.

### MATERIALS AND METHODS

**Study area:** The study was carried out in the teaching and research laboratory of the Department of Veterinary Pathology, College of Veterinary Medicine, Michael Okpara University of Agriculture Umudike, Abia State.

#### **Experimental animals**

Eighteen (18) female albino rats of about 8 months of age, with mean bodyweight of 180 g were obtained from the Laboratory Animal Unit of the Faculty of Veterinary Medicine, University of Nigeria, Nsukka. They were paired in stainless steel cages at room temperature in clean well ventilated, fly-proof animal houses in the Department of Veterinary Pathology, College of Veterinary Medicine, Michael Okpara University of Agriculture Umudike, Abia State, and provided commercial feed (Vital ® Growers feed, GCOML, Jos, Nigeria) and clean water adlibitum throughout the period of the study. Before the commencement of any procedures, the rats were acclimatized for 2 weeks in accordance with the permission and prescribed guidelines of the Institutional Animal Ethics Committee. They were then randomly allocated into three (3) groups of Six (6) rats each. Group I was the control, group II was the intact unsplenectomised, while group III was splenectomised.

### Splenectomy

The rats in group III were premedicated with Xylazine (5 mg/kg body weight intramuscularly), followed by induction 5 minutes later with ketamine hydrochloride (35 mg/kg body weight intramuscularly).

Each rat was placed on right lateral recumbency and the left lateral part of the body was liberally clipped and scrubbed with chlorhexidine solution.

The dorsal approach was adopted for this work. A skin incision (approx. 1 cm) was made parallel to the 13<sup>th</sup> rib beginning just below the spinal muscle. The abdominal muscle was incised to reveal the spleen

beneath, which was exteriorized. The splenic blood vessels were ligated with 5/0 vicryl and transected caudal to the ligatures to remove the spleen. The abdominal muscles were closed with 3/0 chromic catgut in a simple continuous suture pattern and the skin was routinely closed.

The rats were allowed three weeks to recover from the surgery before the commencement of carbon tetrachloride treatment.

### **Experimental design**

Carbon tetrachloride (CCl<sub>4</sub>) was diluted in paraffin oil to a concentration of 10% CCl<sub>4</sub> and administered to group Π (unsplenectomised) and group Ш (splenectomised) rats at the dose of 3 ml / kg body weight, intraperitoneally, every 5 days for 90 days using the modified method of Shetty and Anika, (2005). All groups of rats were humanely sacrificed after 90 days each.

#### **Gross examination**

The livers of all the rats in all the groups were carefully harvested and assessed grossly for any morphologic changes suggestive of chronic hepatic damage.

### Histopathology

Portions of the liver and kidneys from all groups of rats were cut and fixed in 10% phosphate-buffered formal saline for 48 hours. They were then dehydrated in ascending concentrations of alcohol, cleared in xylene for 1 h 30 min, and embedded in paraffin wax. Sections 5 µm thick were cut and mounted on slides. The slides were stained with haematoxylin, counterstained with eosin (H&E stains), and viewed under light microscope. The method used was that described by Drury and Wellington (1967).

### Fibrinogen test

The fibrinogen test was used to assess the functionality of the liver of the animals. One milliliter of blood was collected from

each rat and centrifuged to obtain the plasma. The plasma was then used to assess for blood fibrinogen levels for each group using the heat precipitation method (Stockham and Scott, 2008). Data obtained were analysed using one-way analysis of variance (ANOVA).

#### RESULTS

#### Liver pathomorphology

On gross examination of the liver of all the groups, the group II rats (unsplenectomised) showed generalised to multifocal areas of moderately raised / nodular lesions (Plate 1a). These nodular lesions were also present in the liver of group III rats, but were clearly more severe or distinct than in the group II livers (Plate 1b). Microscopically in the liver of both groups of rats, these nodular lesions were seen to represent multifocal areas of variably-sized pseudolobulation showing generalised hepatocyte degeneration and necrosis, interspersed with areas of hepatocytes regeneration and fibrous tissue formation (Fig 1). Fibrosis and hepatocyte regeneration are common findings in chronic liver damage. What was noteworthy was that the degree of pseudolobulation was more distinct and prominent in the livers of the group III rats than for group II rats. The fibrosis and regeneration in group III was more advanced with the hyperplasia of hepatocytes being more prominent in this group (Fig 1). Both sets of livers also showed clear evidence of bile duct proliferation around the peri-portal areas.

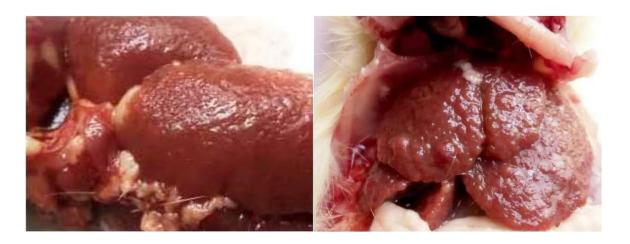

(Plate 1. Gross morphology of liver of experimental groups; (a) Group II (unsplenectomised): Mild to moderately raised areas (micronodules) were observed on the surface of the liver. (b) Group III liver (splenectomised): More severe raised/nodular areas (macronodules) can be observed on the surface of the

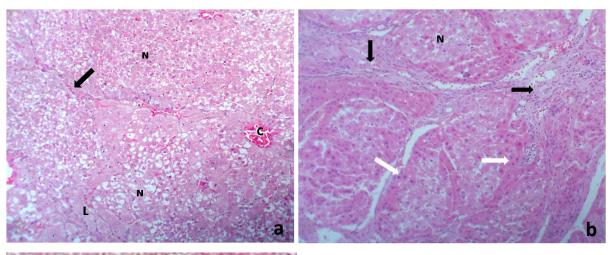

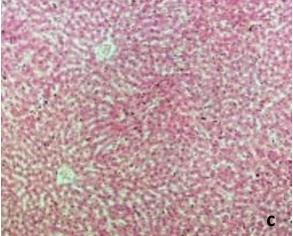

Plate 2. Liver histopathology: [a] Group II (unsplenectomised): Note generalised hepatocyte necrosis (N), widespread lobule formation (pseudolobulation) (L) with peri-acinar fibrosis (black arrows) and congestion (C). [b] Group III (splenectomised): Note the lobulated lung tissue, with generalised hepatocyte necrosis (N), widespread hepatocyte hyperplasia (white arrows), and severe peri-acinar fibrosis (black arrows) with bile duct proliferation. [c] Group I (control) (x 100, H&E)

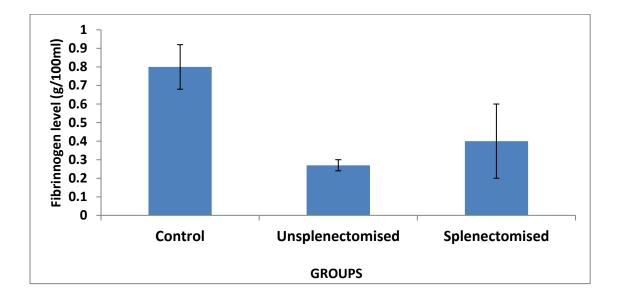

Fig 1: Fibrinogen test; both treatment groups were still able to produce fibrinogen. However, the unsplenectomised group produced significantly less fibrinogen than the splenectomised.

#### Fibrinogen

The fibrinogen test showed that although both groups of rats were still able to synthesize some fibrinogen, the levels of fibrinogen synthesis in the livers of both test groups dropped when compared to that of the control group. This drop in fibrinogen levels was more significant (p<0.05) in group II than in group, III (Fig 1).

## **Kidney pathomorphology**

The histopathology of group II kidney (unsplenectomised) showed there was generalised interstitial congestion and haemorrhage and generalised nephrosis with the glomeruli fully affected (Plate 3) whereas the group III kidney (splenectomised) also showed generalised congestion and haemorrhage and mild nephrosis but with the glomeruli fairly intact (Plate 3).

# DISCUSSION

Carbon tetrachloride (CCl<sub>4</sub>) hepatotoxicity in animals is characterised by hepatocyte necrosis with fat degeneration (Weber *et al*, 2003). Free radicals, resulting from the breakdown of CCl<sub>4</sub>, and the parent molecule itself, damage the endoplasmic reticulum of hepatocytes leading to build up of lipids, reduced protein synthesis and mixed function oxidases activity (Weber *et*  al, 2003). The conditions of fibrosis, hyperplasia and regeneration seen in the liver in this study are more or less typical of the liver under chronic conditions (Zimmerman and Ishak, 2002). What is interesting is that the degree of fibrosis and regeneration was marked in the splenectomised group (Gp III) than the unsplenectomised (Gp II) (Plate 2). Previous studies have reported splenic Transformation Growth Factor (TGF-β1) production in the context of liver cirrhosis and hypersplenism, and emphasized its critical role in the development of hepatic fibrogenesis (Liang et al., 2017). Splenic macrophages were proposed as a major source of TGF-β1 in that study. Splenectomy was reported to significantly decrease serum TGF-B1 levels whilst improving liver fibrosis and regeneration parameters (Akahoshi et al, 2002). The mechanism of CCl<sub>4</sub> nephrotoxicity is thought to be similar the to pathophysiology of its liver toxicity: i.e. bio-activation to the CCl<sub>3</sub> radicals, with resulting oxidative injury (Abraham et al., 1999; Ozturk et al., 2003).

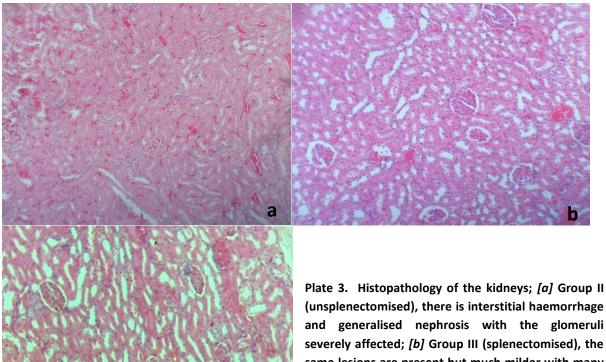

The intracellular and cell membrane damage seen as proximal tubule cell oedema and vacuolization, glomerular necrosis, and interstitial haemorrhage as observed, has been attributed to oxidative injury (Khan et al., 2010; El Denshary et al., 2012). Like with the liver, it is again interesting to note that the damage to the kidneys of the unsplenectomised (Grp II) more severe was than in the splenectomised (Grp III). It could be that the same factors that contributed to enhanced hepatocytes regeneration also prevented severe nephritis in the kidneys of the same animals. It could also be that the liver of the Grp III rats having showed better regeneration, was probably able to perform more of its detoxifying functions hence the lesser toxicity seen on the kidney downstream. As was evident by the fibrinogen test (Fig 1), it was obvious that at this level of chronic toxicity and

same lesions are present but much milder with many of the glomeruli still intact. [c] Group I (control) (x 100, H&E)

widespread fibrosis, while both groups of still retained some of their livers functionality, the splenectomised group III animals probably showed more functional competence, by their ability to synthesize more fibrinogen, due to the higher degree of hepatocytes hyperplasia/regeneration. It is known that the liver is still considered to be functionally competent in the midst of cell proliferations induced by chronic lesions (Callea et al., 1991). Also. Ushitoraet al., (2011) reported improved liver function following splenectomy (Ushitora et al., 2011).

#### CONCLUSION

In conclusion, the pathomorphology of the liver and kidneys of splenectomised rats in chronic carbon tetrachloride (CCl<sub>4</sub>) toxicityis characterised by increased fibrosis and advanced hepatocytes regeneration in the liver; and mild to moderate forms of tubular degenerations and glomerular necrosis in the kidney than in unsplenectomised rats.

## REFERENCES

- ABRAHAM P., WILFRED G., AND GATHRINE S.P. (1999). Oxidative damage to the lipids and protein of the lungs, testis, and kidney of rats during carbon tetrachloride intoxication. *Clin. Chem Acta.* 289:177-179.
- AKAHOSHI T., HASHIZUME M., AND TANOUE K. (2002). Role of the spleen in liver fibrosis in rats may be mediated by transforming growth factor β-1. J Gastroenterol Hepatol 17(1):59-65.
- ALLEN, S.E. (2002). The Liver: Anatomy, Physiology, Disease and Treatment, North Eastern University Press,U.S.A.
- BRATTIN, W.J., GLENDE, E.A. JR. AND RECKNAGEL, R..O. (1985). Pathological mechanisms in carbon tetrachloride hepatotoxicity *J. free Radic Biol med.* 27-38.
- CALLEA F. (1991). Cirrhosis of the liver. A regenerative process. *Digestive diseases and sciences 36(9) 1267-93*.
- DRURY, R.A.B., AND WELLINGTON E.A., (1967). Careton's Histological Technique, 4th ed. Oxford University Press. London, pp: 120-123.
- EL DENSHARY, E.S., AL-GAHAZALI, M.A., MANNAA, F.A., SALEM, H.A., HASSAN, N.S., AND ABDEL-WAHHAB, M.A. (2012). Dietary honey and ginseng protect against carbon tetrachlorideinduced hepatonephrotoxicity in rats.*Exp Toxicol Pathol.; 64*(7-8):753-60.
- FERRI, F.F. (2007): Ferri's Clinical Advisor 2007: Instant Diagnosis

and Treatment. 9th ed. Philadelphia, PA, Mosby, pp. 443.

- GREGORY, S.T. (2006). Toxicolpathol, Normal structure, function and histology of the bone marrow 34:54.
- GUYTON A.C. AND HAL J.E. (2006). Textbook of medical physiology, 11<sup>th</sup> Edition, Saunder Philadelphia, Pennsylvania. 1116 pp.
- JIANG, A., ZHANG, S., LI, Z., LIANG, R., REN, S., LI, J., PU, Y., AND YANG, J. (2011). miR-615-3p promotes the phagocytic capacity of splenic macrophages by targeting ligand-dependent nuclear receptor corepressor in cirrhosisrelated portal hypertension. *Exp Biol Med (Maywood);236:672– 680.*
- KHAN, R.A., KHAN, M.R., SAHREEN, S., AND BOKHARI, J. (2010). Prevention of CCl4-induced nephrotoxicity with Sonchus asper in rat. *Food Chem Toxicol.; 48(8-*9):2469-76.
- LI. L, DUAN, M., CHEN, W., JIANG A., LI, X., YANG, J., AND LI, Z. (2017). The spleen in liver cirrhosis: revisiting an old enemy with novel targets. *J Transl Med.; 15: 111.*
- LIANG LI, MUBING DUAN, WEISAN CHEN, AN JIANG, XIAOMING LI, JUN YANG, AND ZONGFANG LI. (2017). The spleen in liver cirrhosis: revisiting an old enemy with novel targets. J Transl Med. 2017; 15: 111.
- MEBIUS, R..E., AND KRAAL, G. (2005). Structure and function of the spleen. *Nat Rev. Immunol:5(8)213-222.*
- MOORE K.L, AND DALLEY, A.F., (2006). Clinically Oriented Anatomy. 5th Edition Lippincott Williams and Wukins 1209pp.

- ORLANDO, R., LIRUSSI, F., STEFANO, M., BASSO, M. AND LUMACHI, F. (2011). Splenomegaly as Risk Factor of Liver Cirrhosis. A Retrospective Cohort Study of 2,525 Patients who Underwent Laparoscopy. In Vivo November-December 2011 vol. 25 no. 6 1009-101.
- OZOUGWU, J. (2017) "Physiology of the Liver" International Journal of Research in pharmacyand Bioscience, vol 4 no 8,pp 13-24
- OZTURK F., UCAR M., OZURK I.C., VARDI N., AND BATCIOGLU K (2003). Carbon tetrachlorideinduced nephrotoxicity and protective effect of betaine in Sprape-Dawley rats. *Urology.*, 62(2) 353-356.
- PENNABECKER, T.L, ABBOTT, D.E, AND DANTZLER W.H. (2004). Three dimensional functional reconstruction of inner medullar thin limbs of Henle's loop. Renal physiol 286.
- SHETTY, S.N AND ANIKA, S.M. (1982). Laboratory Manual of Pharmacology and Toxicology. Fourth Dimension Publishers, Enugu, pp. 44-45.
- STOCKHAM, S.L. AND SCOTT, M.A. (2008). Fundermentals of Veterinary Clinical Pathology. 2<sup>nd</sup> Edition. Wiley-Blackwell, pp:928.
- USHITORA, Y., TASHIRO, H., TAKAHASHI, S., AMANO, H., OSHITA, A., KOBAYASHI, T., CHAYAMA, K., AND OHDAN, H. (2011) Splenectomy in chronic hepatic disorders: portal vein thrombosis and improvement of liver function. *Dig Surg.; 28:9–14.*
- USHITORA, Y., TASHIRO, H., TAKAHASHI, S., AMANO, H., OSHITA, A., KOBAYASHI, T., CHAYAMA, K., AND OHDAN, H. (2011). Splenectomy in chronic hepatic disorders: portal vein thrombosis and improvement of

liver function. Dig Surg. 2011;28:9–14.

- VIDONA, W.B. AND WADIONI, A. Assessment (2018).of liver Histomorphology and curative Effect of chloroform Extract of Telfaria occidentalis seed on carbon Tetrachloride (CCl4)induced liver toxicity in Wister J.Biomedical sci:vol7 Rats. No.1:4.
- BOLL L.W., М., WEBER AND **STAMPFL** A. (2003).Hepatotoxicity and mechanism of action of haloalkanes: carbon tetrachloride as a toxicological model. Crit Rev **Toxicol** 33(2):105-36.
- YOSHIDA, NAGAO. Y., D., TOMIKAWA, M., KAWANAKA, H., AKAHOSHI, T., KINJO, N., UEHARA, H., HASHIMOTO, N., HASHIZUME, М., AND MAEHARA, Y. (2012). Predictive factors for platelet count after laparoscopic splenectomy in cirrhotic patients. Hepatol Int.;6:657-661.
- ZIMMERMAN, H.J., AND ISHAK, K.G. (2002). Hepatic injury due to drugs and toxins. In MacSween RNM, Burt AD, Portmann BC, Ishak KG, Scheuer PJ, Anthony PP, eds., Pathology of the Liver, 4<sup>th</sup> ed. Churchill Livingstone, London, pp. 621-709.