

Case report

Supernumerary right kidney with it own urethra: a case report and literature review

Ilunga Kandolo Simon^{1,&}, Matungulu Matungulu Charles¹, Musau Nkola Angel¹, Kimba Mukanya Pascal², Mwarabu Much'apa Bienfait¹, Lumbu Nora¹, Ndaie Kabamba Julie¹, Kabange Umba Irene¹, Elmer Delgado⁴, Kabyla Ilunga Benjamin³, Mashini Ngongo Ghislain³

¹Ecole de Santé Publique de l'Université de Lubumbashi, Lubumbashi, République Démocratique du Congo,²Université de Kamina, Kamina, République Démocratique du Congo, ³Faculté de Médecine de l'Université de Lubumbashi, Lubumbashi, République Démocratique du Congo, ⁴Centre de Chirurgie et de Traumatologie de Lubumbashi, Lubumbashi, République Démocratique du Congo

[&]Corresponding author: Ilunga Kandolo Simon, Ecole de Santé Publique de l'Université de Lubumbashi, Lubumbashi, République Démocratique du Congo

Key words: Supernumerary, right kidney, own urethra

Received: 09/12/2015 - Accepted: 05/04/2016 - Published: 26/04/2016

Abstract

There are only a few reports on supernumerary kidney However, its discovery being difficult in places where diagnostic facilities are not easily accessible. We present a case of A 9 year old girl with a congenital malformation and supernumerary kidney at right upper pole of the right kidney with a mega urethra in which there is pus. The main complaint was a mild, persistent lower abdominal pain associated with virginal reflux. Urine analysis and culture as well as serum blood values were within normal limits. The diagnosis of visceral malformations, particularly a supernumerary kidney is not easy, especially in an environment where diagnostic facilities are not easily accessible.

Pan African Medical Journal. 2016; 23:231 doi:10.11604/pamj.2016.23.231.8595

This article is available online at: http://www.panafrican-med-journal.com/content/article/23/231/full/

© Ilunga Kandolo Simon et al. The Pan African Medical Journal - ISSN 1937-8688. This is an Open Access article distributed under the terms of the Creative Commons Attribution License (http://creativecommons.org/licenses/by/2.0), which permits unrestricted use, distribution, and reproduction in any medium, provided the original work is properly cited.



Introduction

Supernumerary kidney is a rare congenital anomaly, with about 100 cases reported in the literature [1]. Bilateral supernumerary kidney is an even rarer anomaly, with only four cases having been reported thus far [2]. Herein, we report a case of unilateral supernumerary kidney, which is being reported for the first time at the center for traumatology and surgery of Lubumbashi in the Democratic Republic of the Congo. This case had never been reported in the city of Lubumbashi. In this report, an attempt is made to describe the highlights in the diagnosis and management of patients with supernumerary kidneys as well as a thorough review of the literature.

Patient and observation

A 9 year old girl with a congenital malformation and supernumerary kidney at right upper pole of the right kidney with a mega urethra in which there is pus. The main complaint was a mild, persistent lower abdominal pain associated with virginal reflux. Urine analysis and culture as well as serum blood values were within normal limits. Rather, the presumptive diagnosis was: right vesico urethral reflux, mega urethra, urethral vaginal fistula. Cystoscopy and the exploration of the fistula were made. Contrast-enhanced computerized tomography (CT) scan revealed: Pancreas, liver and spleen were normal looking, viewing both urethras right and left and a duplication of pyelocaliciellious urethral right cavities; a lack of opacity and the upper right urethra which are significantly dilated. Para bladder cannulated structure corresponds to the urethra which measures 2.5 cm wide. The lower urethra is not dilated my side is ready inserted a bifid renal pelvis urethra without any obstruction. (Figure 1, Figure 2, Figure 3). No significant gangluons tiller.

Discussion

Embryologically, supernumerary kidneys are formed by aberrant division of the nephrogenic cord into two metanephric blastemas with bifurcartion of one bud. The supernumerary kidney may be either totally separate from the normal kidney or connected to it by loose areolar tissue. Supernumerary kidneys have been reported to be associated with various congenital anomalies; ectopic ureteric opening, horse- shoe and pseudo-horseshoe kidney [3], coarctation of the aorta [4], ureteral and vaginal atresia, complete duplication of the urethra and megaureter [5]. Because of the wide range of combined congenital anomalies and the relative rarity of such cases, it is difficult to standardize a protocol for diagnosis and, thus, overdiagnosis with many unnecessary imaging tests is done. Therefore, diagnosis of patients with supernumerary kidneys represents a challenge. In the literature, majority of these cases were diagnosed using many kinds of radiological imaging techniques, including ultrasound, CT scan, IVP, magnetic resonance imaging (MRI), CT angiography and dimercapto succinic acid (DMSA) and diethylene triamine pentacetate (DTPA) scans [6].

While some authors have reported that IVP, CT and ultrasound are adequate for the diagnosis of supernumerary kidneys, other studies have included MRI, DTPA, DMSA and CT angiography in addition [6]. However, sometimes, it is so difficult to diagnose supernumerary kidney in the low and middle income country especially because of the lack of appropriate tools or the fact of lack of knowledge in terms of interpretation of results from the CT scan, Ultra sound, magnetic resonance imaging (MRI), CT angiography. In our case, CT scan, cystoscopy and ultrasound have been made. Only the CT result shows both right and left urethras and the duplication of right urethra measuring 2.5 cm wide. The lower urethra is not dilated but is laterally inserted a bifid renal pelvis urethra without obstruction. (Figure 1, Figure 2, Figure 3). The diagnosis of supernumerary kidney at right upper pole of the right kidney with a mega urethra in which pus was found during the surgery with a birth defect (Figure 4).

Conclusion

The diagnosis of visceral malformations, particularly a supernumerary kidney is not easy, especially in an environment where diagnostic facilities are not easily accessible. The present reported case is not original but this attention to Lubumbashi where that case has been observed for the first time in Lubumbashi and especially the center of surgery and traumatology of Lubumbashi.

Competing interests

The authors declare no competing interest.

Authors' contributions

All authors have read and agreed to the final version of this manuscript and have equally contributed to its content and to the management of the case.

Figures

Figure 1: Abdomen uroscan portal phase

- Figure 2: Abdomen uroscan late stage
- Figure 3: Abdomen uroscan control
- Figure 4: Location of the supernumerary kidney during the surgery

References

- Oto A, Kerimoglu U, Eskiçorapçi S, Hazirolan TTS. Bilateral supernumerary kidney: imaging findings. JBR-BTR. 2002 Dec;85(6):300-3. PubMed | Google Scholar
- Pintér AB,Schäfer J, Varró J, Printer AB, Schafer J VJ. Two supernumerary kidneys with ureteral atresia. J Urol. 1982 Jan;127(1):119-20. PubMed | Google Scholar
- Gonzalvo Pérez V, Ramada Benlloch F, Blasco Alfonso JE, Donderis Guastavino C, Navalón Verdejo P, Zaragoza Orts J. Supernumerary kidney with ectopic ureteral opening to the vagina associated with horseshoe kidney. Actas Urol Esp. 1992 Nov-Dec;16(10):796-8. PubMed | Google Scholar
- Unal M, Erem C, Serçe K, Tuncer C, Bostan M, Gökçe M. The presence of both horseshoe and supernumerary kidney associated with coarctation of aorta. Acta Cardiol. 1995; 50(2):155-60. PubMed |Google Scholar

- Antony J. Complete duplication of female urethra with vaginal atresia and supernumerary kidney. J Urol. 1977 No; 118(5):877-8. PubMed | Google Scholar
- Mustafa M. Bilateral Supernumerary Kidneys in Conjunction with Horseshoe Anomaly. Saudi J Kidney Dis Transpl. 2012 Nov; 23(6):1243-5. PubMed | Google Scholar

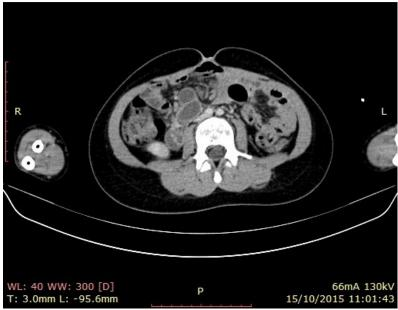

Figure 1: Abdomen uroscan portal phase

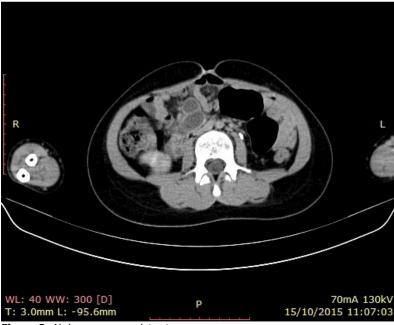

Figure 2: Abdomen uroscan late stage

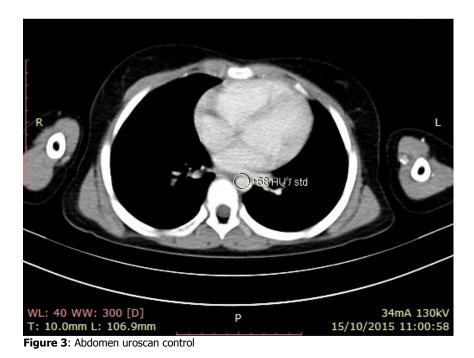

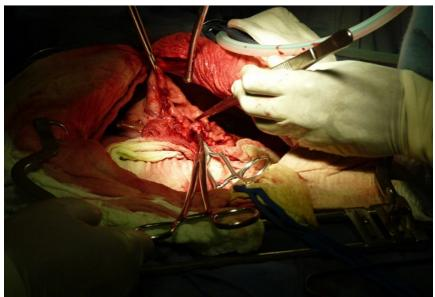

Figure 4: Location of the supernumerary kidney during the surgery