

Images in medicine

Corneal plates of fluoroquinolone

Mohammed El Mellaoui^{1,&}, Abdelkader Laktaoui¹

¹Ophthalmological Service, Moulay Ismaïl Military Hospital, Meknes, Morocco

[&]Corresponding author: Mohammed El Mellaoui, Ophthalmological Service, Moulay Ismaïl Military Hospital, Meknes, Morocco

Key words: Corneal plates, corneal deposits, fluoroquinolone

Received: 09/06/2014 - Accepted: 23/06/2014 - Published: 26/07/2014

Pan African Medical Journal. 2014; 18:249 doi:10.11604/pamj.2014.18.249.4790

This article is available online at: http://www.panafrican-med-journal.com/content/article/18/249/full/

© Mohammed El Mellaoui et al. The Pan African Medical Journal - ISSN 1937-8688. This is an Open Access article distributed under the terms of the Creative Commons Attribution License (http://creativecommons.org/licenses/by/2.0), which permits unrestricted use, distribution, and reproduction in any medium, provided the original work is properly cited.

Image in medicine

A 55-year-old man operated on for tractional retinal detachment secondary to proliferative diabetic retinopathy, receives topical treatment including ciprofloxacin eye-drops and ointment. Lost sight of for a month without stopping treatment, patient returns with a real crystallization of the cornea as central whitish and hard plates corresponding to deposits of fluoroquinolone. The treatment was stopped immediately and intense lubrication has been prescribed for two days to facilitate debridement of residual débrits. The évolution was marked by the persistence of a corneal opacification with impact on final visual acuity. The abusive use of fluoroquinolones must be avoided and it is wished that drugs for ophthalmic use are going to be less toxic to eye.

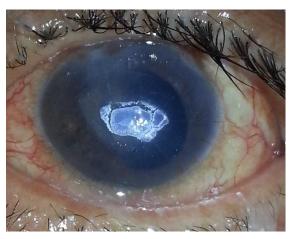

Figure 1 : corneal deposits of fluoroquinolone

