### Images in clinical medicine



# Common hepatic artery arises from superior mesenteric artery: bipode celiac trunk

#### 🔟 Danilo Coco, Silvana Leanza

**Corresponding author:** Danilo Coco, Department of General Surgery, Ospedali Riuniti Marche Nord, Pesaro, Italy. webcostruction@msn.com

Received: 14 Dec 2020 - Accepted: 22 Dec 2020 - Published: 04 Jan 2021

Keywords: Superior mesenteric artery, common hepatic artery, celiak bipode

**Copyright:** Danilo Coco et al. Pan African Medical Journal (ISSN: 1937-8688). This is an Open Access article distributed under the terms of the Creative Commons Attribution International 4.0 License (https://creativecommons.org/licenses/by/4.0/), which permits unrestricted use, distribution, and reproduction in any medium, provided the original work is properly cited.

**Cite this article:** Danilo Coco et al. Common hepatic artery arises from superior mesenteric artery: bipode celiac trunk. Pan African Medical Journal. 2021;38(2). 10.11604/pamj.2021.38.2.27425

Available online at: https://www.panafrican-med-journal.com//content/article/38/2/full

### Common hepatic artery arises from superior mesenteric artery: bipode celiac trunk

Danilo Coco<sup>1,&</sup>, Silvana Leanza<sup>2</sup>

<sup>1</sup>Department of General Surgery, Ospedali Riuniti Marche Nord, Pesaro, Italy, <sup>2</sup>Department of General Surgery, Carlo Urbani Hospital, Jesi, Ancona, Italy

#### \*Corresponding author

Danilo Coco, Department of General Surgery, Ospedali Riuniti Marche Nord, Pesaro, Italy

### Image in medicine

Classic Common Hepatic Artery (CHA) from the celiac artery and the proper hepatic artery into right and left is seen in 55-60% of the population. A classification method was described by Michel *et al.* in 1955: I: standard anatomy ~60% (range 55-61%), II: replaced Left Hepatic Artery (LHA) ~7.5% (range 3-10%) III: replaced Right Hepatic Artery (RHA) ~10% (range 8-11 %) IV: replaced RHA and LHA ~1%,V: accessory LHA from Left Gastric Artery(LGA) ~10% (range 8-11%),VI: accessory RHA from Superior Mesenteric Artery (SMA) ~5% (range 1.5-7%),VII: accessory RHA and LHA ~1%,VIII: accessory RHA and LHA ~2.5%, IX: CHA replaced to SMA ~3% (range 2-4.5%), X: CHA

## Article 👌



replaced to LGA ~0.5%. We present a case report of an 82-year-old Caucasian man who suffered from left colic tumor with a CHA, LHA, RHA arising from SMA: IX Michel Classification. Angio-CT Abdominal Scan demonstrated absence of complete celiac trunk. Bipode and CHA, LHA, RHA arising from SMA. 3D image: SMA+CHA, celiak bipode.

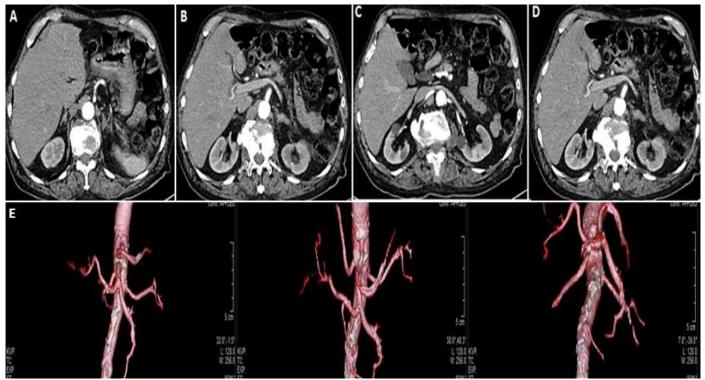

**Figure 1**: A) angio-CT abdominal Scan demonstrated absence of complete celiac trunk bipode; B) common hepatic artery (CHA); C) left hepatic artery (LHA); D) right hepatic artery (RHA) arising from superior mesenteric artery (SMA); E) 3D image: superior mesenteric artery (SMA) + common hepatic artery (CHA), celiak bipode