

Case report

Giant intraparietal inguinal hernia misdiagnosed as spigelian hernia in an old woman



Barbara Yordanis Hernandez Cervantes^{1,&}, Radisnay Guzmán Lambert¹, Duniesky Martínez Lopez², Mariuska Rodríguez Gonzalez², Frank Edwin¹

¹Department of Surgery, School of Medicine, University of Health and Allied Sciences, Ho, Volta Region, Ghana, ²Department of Internal Medicine, School of Medicine, University of Health and Allied Sciences, Ho, Volta Region, Ghana,

[&]Corresponding author: Barbara Yordanis Hernandez Cervantes, Department of Surgery, School of Medicine, University of Health and Allied Sciences, Ho, Volta Region, Ghana

Keywords: Intraparietal inguinal hernia, Spigelian hernia, giant inguinal hernia

Domain: General surgery

Received: 31 Jan 2020 - Accepted: 17 Jun 2020 - Published: 23 Jun 2020

Abstract

Intraparietal inguinal hernias are a rare variant of inguinal hernia in which the hernia sac lies between the layers of the abdominal muscles. Intraparietal inguinal hernias mimic Spigelian hernias clinically; the diagnosis presents superior difficulties than its treatment. We report a case of a giant intraparietal hernia misdiagnosed as a Spigelian hernia clinically. The patient was 83 years old woman presented with complain of a large swelling over right abdomen for around 25 years. The patient had a huge mass of 25 x 30 cm occupying right flank, right lumbar region extending up to the umbilicus and inguinal region, partially reducible with gurgling sounds. Surgery started with transversal incision over the mass, it was found to be an interstitial variety of intraparietal inguinal hernia with a long viable segment of the small bowel with their mesentery as content of the sac. Hernioplasty with a polypropylene mesh was achieved satisfactorily. The patient was discharged on third postoperative day without complications. It is challenging to diagnose intraparietal hernias preoperatively; intraoperative findings defined its definitive diagnosis and its surgical technique.

Case report | Volume 36, Article 117, 23 Jun 2020 | 10.11604/pamj.2020.36.117.21652

This article is available online at: http://www.panafrican-med-journal.com/content/article/36/117/full/

© Barbara Yordanis Hernandez Cervantes et al. Pan African Medical Journal (ISSN: 1937-8688). This is an Open Access article distributed under the terms of the Creative Commons Attribution International 4.0 License (https://creativecommons.org/licenses/by/4.0/), which permits unrestricted use, distribution, and reproduction in any medium, provided the original work is properly cited.

Published by the Pan African Medical Journal – ISSN: 1937- 8688 (www.panafrican-med-journal.com) The Manuscript Hut is a product of the PAMJ Center for Public health Research and Information.



Introduction

The inquinal hernia is one of the most common surgical diseases in clinical practice; giant inguinal hernia, however, is more unusual and significantly challenging in terms of surgical management when it is presented as a rare variant [1]. Intraparietal inguinal hernias are a rare variant of the inguinal hernia in which the hernia sac lies between the layers of the abdominal muscles [1]. The sac of the intraparietal hernia enters the internal inguinal ring in a manner similar to an indirect inguinal hernia but instead of passing downward a sac passes anteriorly between any two layers of the abdominal wall [2]. A Spigelian hernia is defined as a hernia occurring through the Spigelian aponeurosis. The herniation occurs through slit-like defects in the aponeurotic layer between the rectus abdominis muscle medially and the semilunar line laterally (so-called Spigelian fascia) [3]; it constitutes less than 2% of all hernias and is reported that more than 90% lie in the "Spigelian belt"[4]. Intraparietal inquinal hernias mimic Spigelian hernias clinically; although its treatment is very simple but pre-operative diagnosis is really a challenging issue [2]. We treated an old patient woman with a rare variant of the inguinal hernia, a giant interstitial intraparietal hernia misdiagnosed as a Spigelian hernia.

Patient and observation

An 85 years old black woman presented with complain of a large swelling over right abdomen for around 25 years. The swelling increased progressively over the years and it is associated with postprandial discomfort. Her bowel habits were normal and there was no urinary complain. There was no history of trauma or any surgical procedure in the past. Her past medical history included hypertension for the last 10 years ago with regular treatment. Her physical examination revealed a huge mass of 25 x 30 cm occupying right flank and right lumbar region extending up to the umbilicus and inguinal region. Cough impulse was present. The mass was round shaped, soft, mild tender and partially reducible with gurgling sound (Figure 1, Figure 2). Percussion notes were resonant, and bowel sounds were present over the mass. A clinical impression of a giant Spigelian hernia was made. Laboratory investigations were made, all within the normal limits. An abdominal ultrasonography was performed. The ultrasonogram report suggested the probability of Spigelian hernia and advised CT scan for confirmation. CT scan was not done because of financial limitation of the patient. The final diagnosis of Spigelian hernia was made. After establishing the diagnosis of Spigelian hernia operative open intervention was planned.

Intraoperatively it was found to be intraparietal inguinal hernia. Surgery started with transversal incision over the mass, after external oblique fascia opened careful exploration revealed that the hernia sac was lying in between external & internal oblique muscles; the hernia sac was coming out of a very widely dilated deep inguinal ring of about 5 cm diameter (Figure 3, Figure 4) and extending forward superiorly and laterally as well as medially. A long viable segment of the small bowel with their mesentery was the content of the sac (Figure 5). The hernia sac was ligated at the deep inguinal ring as in traditional inguinal herniorrhaphy. A polypropylene mesh placement at the posterior wall of the inguinal canal was done. Post-operative period was uneventful and the patient was discharged on third postoperative day, she has now been on our follow-up for the last 6 months and is doing well (Figure 6). Informed con-sent was taken from the patient for the publication of this case report and accompanying images.

Discussion

Intraparietal inguinal hernias form a group of rather unusual hernias located between the layers of the abdominal wall in the inquinal region [2,3]. The incidence of intraparietal hernias reported in three different studies is about 0.01-1.6% [5,6] and 0.08-1.6% [7]. It Have been described three different subtypes; they are preperitoneal (between peritoneum and transversalis fascia), interstitial (between transversalis fascia and transverse, internal oblique or external oblique muscles), and superficial (between external oblique and skin or within aponeurosis of the inguinal region) [5,6]. We presented a case of an interstitial variety, which is the most common of the three subtypes, comprising around 60 % [5,7]. In adults, the interstitial inguinal hernia is generally found after the four decades of life and the clinical diagnosis will be easy normally in the present of a large inguinal-iliac swelling [6]; however, accurate diagnosis of this anatomical type is rarely made preoperatively [6,8]. Another difficulty is the likelihood of confusing this anatomical variety of inguinal hernia with a Spigelian hernia [6] as in our case. Unspecific and variable presentation makes it liable for misdiagnosis preoperatively [9]. Lower Spigelian hernias are rare and should be differentiated from direct inquinal hernias and supravesical hernias [10]. CT and ultrasound have been used as a radiological adjunct for diagnosis in doubtful cases [11-13]; however, CT scan is issued as a gold standard diagnostic modality in the doubtful cases [14]. The low socio-economic situation of our patient was a limitation in our case, being impossible to carry out this study.

The clinical presentation with a partially reducible mass and the location of the mass in our patient mimicked a Spigelian hernia. Although diagnosis may be challenging but treatment is simple surgical exploration. The approach of surgical exploration may be laparoscopic or open depends upon the surgeon's choice and the facility available in hospital [14]. In our case the option was open surgery. The final diagnosis of the intraparietal inguinal hernia was made only after surgical exploration of the swelling with excision of the large hernia sac and mesh hernioplasty. Though intraparietal hernias have been reported by many authors but a case with the giant intraparietal hernia in an old woman is a very rare event with very little reported in medical literature.

Conclusion

We treated a patient with an interstitial intraparietal inguinal hernia that mimics a Spigelian hernia because of the huge size, anatomy location and ultrasonographic findings. The impossibility of performing a CT scan of the abdomen made more difficult to reach an accurate preoperative diagnosis. While clinical diagnosis may be challenging the treatment is always the surgical exploration; once the surgical anatomy is comprehended, the definitive diagnosis is determined and the surgical repair is simple as in our case.

Competing interests

The authors declare no competing interests.

Authors' contributions

Barbara Yordanis Hernandez Cervantes and Radisnay Guzman Lambert made the diagnosis and performed the surgery of the patient, as well conceived and designed the case report and were in charge of overall direction and planning. Duniesky Martinez Lopez and Mariuska Rodriguez Gonzalez reviewed the literature and wrote the manuscript with input from all authors. Frank Edwin was involved in the writing, revision and supervision the work. All authors read and approved the final manuscript.

Figures

Figure 1: giant intraparietal inguinal hernia (front view)
Figure 2: giant intraparietal inguinal hernia (lateral view)
Figure 3: hernia sac laying below the external oblique fascia
Figure 4: dilated deep inguinal ring
Figure 5: small bowels as content of the sac
Figure 6: abdomen after 6-months post operation

References

- Trakarnsagna Atthaphorn, Chinswangwatanakul Vitoon, Methasate Asada, Swangsri Jirawat, Phalanusitthepha Chainarong *et al.* Giant Inguinal Hernia: report of a case and reviews of surgical techniques. Int J Surg Case Rep. 2014; 5(11): 868-872. PubMed | Google Scholar
- Kumar Anil, Shiv Shankar Paswan, Anita Paswan, Rekha Kumari,Vimal Bhandari. "Giant interparietal inguinal hernia with undescended testis: a rare case report." International Journal of Surgery Case Reports. 2018; 42: 4-6. PubMed | Google Scholar
- Takeshi Hirabayashi, Shigeru Ueno. "A rare variant of inguinal hernia, interparietal hernia and ipsilateral abdominal ectopic testis, mimicking a spigelian hernia: case report.Tokai J Exp Clin Med. 2013 May; 38(2):77-81. PubMed | Google Scholar
- Ye Z, Wang MJ, Bai LF, Zhuang HX, Zhuang W. Spigelian hernia in the right upper abdominal wall: a case report. BMC Surg. 2018 Nov 27; 18(1):109. PubMed | Google Scholar
- Willian Lower E, Fred Hicken N. Interparietal hernia. Ann Surg. 1931 Dec; 94(6): 1070-1087. Google Scholar
- Ba P, Soumah S, Diop B, Mbaye E, Sylla C. Instertitial inguinal hernia in woman: an exceptional anatomy variety. The Internet Journal of surgery. 2012; 28(2):1-4.
- Andrzej M, Maciej S. Postoperative interstitial hernia as a cause of obscure incisional wound site pain. Open access article. 2012 Mar; 7(1):59-62. PubMed | Google Scholar

- Gungor B, Topgula k, Bilguin M, Malazgirt Z. interparietal hernation: a rare couse of intestinal obstruction. Cases J Med. 2010; 1:58-60. Google Scholar
- Prashant KS, Neeraj S. A rare case of ventral hernia. Journal of case report. 2015 Dec; 5(2):560-563. Google Scholar
- David Larson, David Farley. Spigelian hernias: repair and outcome for 81patients. World J Surg. 2002 Nov; 26(10):1277-81. PubMed | Google Scholar
- Evangelos Zacharakis, Vassilios Papadopoulos, Maria Ganidou, Emmanouil Zacharakis. Incarcerated spigelian hernia: a case report. Med Sci Monit. 2006 Jul;12(7):CS64-6. PubMed | Google Scholar

- Onal A, Selman Sokmen, Koray Atila. Spigelian hernia associated with strangulation of the small bowel and appendix. Hernia. 2003 Sep;7(3):156-7. PubMed | Google Scholar
- Mittal T, Kumar V, Khullar R, Sharma A, Soni V, Baijal M *et al.* Diagnosis and management of spigelian hernia: a review of literature and our experience. J Minim Acc Surg. 2008 Oct-Dec; 4(4): 95-98. PubMed | Google Scholar
- Deshka Foster, Sudhan Nagarajan, Lucian Panait. Richter-type Spigelian hernia: a case report and review of the literature. Int J Surg Case Rep. 2015; 6C:160-162. PubMed | Google Scholar

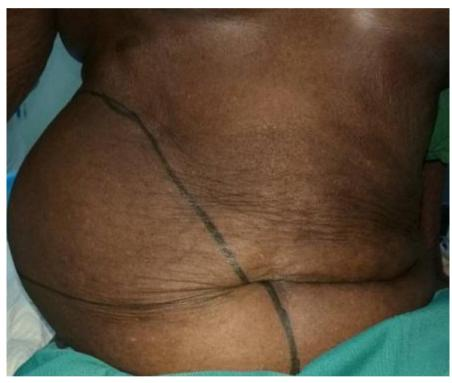

Figure 1: giant intraparietal inguinal hernia (front view)

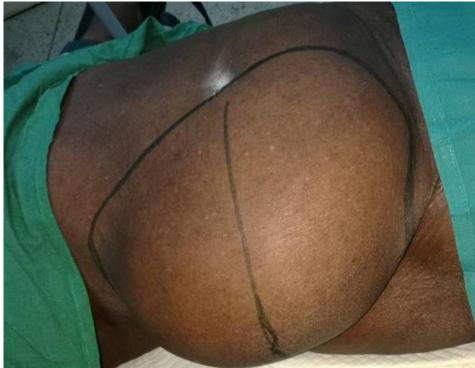

Figure 2: giant intraparietal inguinal hernia (lateral view)

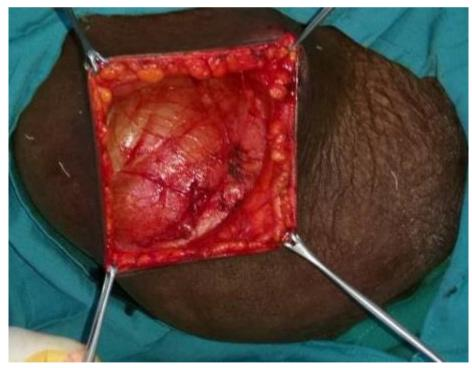

Figure 3: hernia sac laying below the external oblique fascia

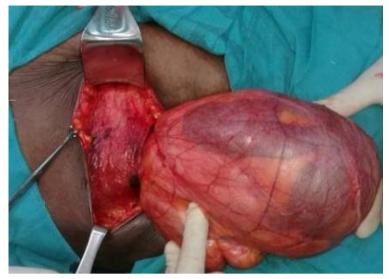

Figure 4: dilated deep inguinal ring

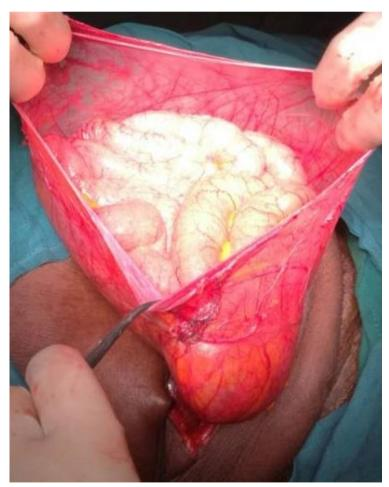

Figure 5: small bowels as content of the sac

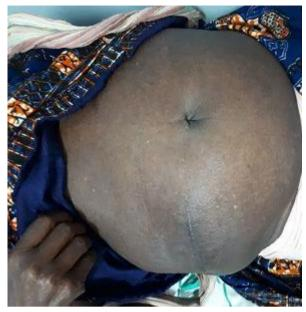

Figure 6: abdomen after 6-months post operation