

Images in clinical medicine

A rare case of Beckwith-Wiedemann syndrome with encephalocele

Rakesh Khatana, Anamika Khatana

Corresponding author: Rakesh Khatana, Mahatma Gandhi Ayurved College hospital and research Centre, Datta Meghe Institute of Medical Sciences, Wardha, Maharashtra, India. Rakesh.khatana2011@gmail.com

Received: 20 Sep 2020 - **Accepted:** 20 Oct 2020 - **Published:** 07 Dec 2020

Keywords: Macrosomia, macroglossia, encephalocele

Copyright: Rakesh Khatana et al. Pan African Medical Journal (ISSN: 1937-8688). This is an Open Access article distributed under the terms of the Creative Commons Attribution International 4.0 License (<https://creativecommons.org/licenses/by/4.0/>), which permits unrestricted use, distribution, and reproduction in any medium, provided the original work is properly cited.

Cite this article: Rakesh Khatana et al. A rare case of Beckwith-Wiedemann syndrome with encephalocele. Pan African Medical Journal. 2020;37(317). 10.11604/pamj.2020.37.317.26158

Available online at: <https://www.panafrican-med-journal.com//content/article/37/317/full>

A rare case of Beckwith-Wiedemann syndrome with encephalocele

Rakesh Khatana^{1,&}, Anamika Khatana²

¹Mahatma Gandhi Ayurved College hospital and research Centre, Datta Meghe Institute of Medical Sciences, Wardha, Maharashtra, India,

²Department of Rog-Nidan, Shri Dhanwantri Ayurvedic Medical College and Research Centre, Chhata, Mathura (UP)

&Corresponding author

Rakesh Khatana, Mahatma Gandhi Ayurved College hospital and research Centre, Datta Meghe Institute of Medical Sciences, Wardha, Maharashtra, India

Image in medicine

A premature female child was delivered with polyhydramnios, an unusually large placenta and long umbilical cord. The clinical examination revealed that there is macrosomia, macroglossia and encephalocele. The patient also had complains of hypoglycemia on 2nd day and on the clinical examination, the patient was diagnosed with a rare case of Beckwith-Wiedemann Syndrome with encephalocele.



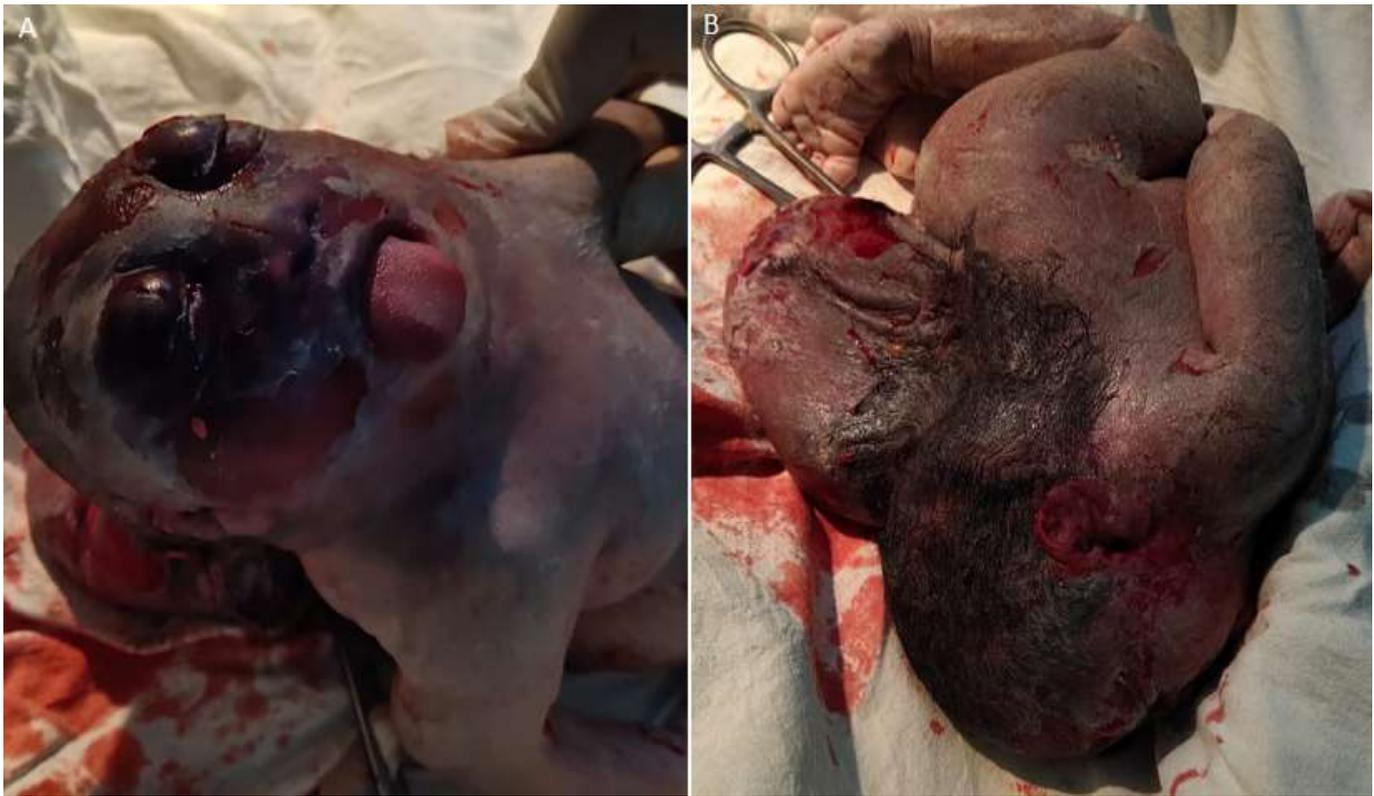

Figure 1: A) anterior view with macroglossia and macrosomia; B) posterior view with encephalocele