

Images in clinical medicine

Inflammatory myofibroblastic tumor of hard palate: a lesion of extreme rarity

Naman Kirit Pandya, Utsav Umang Bhatt

Corresponding author: Naman Kirit Pandya, Sharad Pawar Dental College and Hospital, Datta Meghe Institute of Medical Sciences Sawangi, Wardha, Maharastra, India. pandyanaman21@gmail.com

Received: 06 Feb 2021 - Accepted: 18 Feb 2021 - Published: 16 Mar 2021

Keywords: Palatal perforation, inflammatory myofibroblastic tumor, aggressive, root resorption

Copyright: Naman Kirit Pandya et al. Pan African Medical Journal (ISSN: 1937-8688). This is an Open Access article distributed under the terms of the Creative Commons Attribution International 4.0 License (https://creativecommons.org/licenses/by/4.0/), which permits unrestricted use, distribution, and reproduction in any medium, provided the original work is properly cited.

Cite this article: Naman Kirit Pandya et al. Inflammatory myofibroblastic tumor of hard palate: a lesion of extreme rarity. Pan African Medical Journal. 2021;38(267). 10.11604/pamj.2021.38.267.28236

Available online at: https://www.panafrican-med-journal.com//content/article/38/267/full

Inflammatory myofibroblastic tumor of hard palate: a lesion of extreme rarity

Naman Kirit Pandya^{1,&}, Utsav Umang Bhatt²

¹Sharad Pawar Dental College and Hospital, Datta Meghe Institute of Medical Sciences Sawangi, Wardha, Maharastra, India, ²Government Dental College and Hospital, Ahmedabad, Gujarat, India

*Corresponding author

Naman Kirit Pandya, Sharad Pawar Dental College and Hospital, Datta Meghe Institute of Medical Sciences Sawangi, Wardha, Maharastra, India

Image in medicine

A 19-year young female patient presented with the chief complaint of palatal perforation since 15 days. No significant medical or familial history. No h/o of trauma. On clinical examination (A) a single round perforation was present on hard palate extending antero-posteriorly from distal surface of upper left 1st premolar to mesial surface of upper left 2nd premolar and medio-laterally extending 1 mm medially from marginal mucosa of 1st premolar to 1 cm laterally from mid palatine raphe. Clinically, the extension was approximately 5×5 mm with normal surrounding mucosa. No tooth mobility was noted. No signs of fluid





discharge or nasal regurgitation was found. On palpation all inspectory findings were confirmed. No tenderness on palpation was present. Depth of the lesion was through and through from palatal buccal cortex. On further radiological to examination, cone beam computed tomography (CBCT) (B) showed a single round shape hypodense area between left maxillary premolars, approximately 1×1 cm in diameter. Aggressive destruction of buccal and lingual cortical plate with perforation in floor of maxillary sinus in left premolar region was noted (C and D). External root resorption was seen with both left premolars associated with the lesion. Differential diagnosis considering aggressive maxillary lesion was made

as lateral periodontal cyst, traumatic injury and malignant tumor. Patient was planned for excisional biopsy with extraction of involved premolars under local anaesthesia. Histopathological examination revealed plump spindle cells arranged fascicles in and myofibroblastic cells with occasional mitosis. Immuno histochemistry (IHC) further confirms the morphological findings, which were inconsistent with the findings of inflammatory myofibroblastic tumor (IMT). Thus, IMT of oral cavity should be included as a differential diagnosis of any aggressive lesions or for any localised palatal perforations.

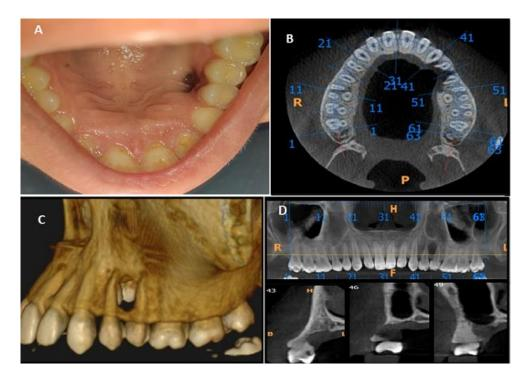

Figure 1: A) intraoral photograph showing palatal perforation in the maxillary left premolar region; B) axial section of cone beam computed tomography (CBCT) showing bony destruction between maxillary left premolar region; C) 3D reconstruction image showing through and through perforation in left maxillary premolar region; D) aggressive destruction of buccal and lingual cortical plate with perforation in floor of maxillary sinus in left premolar region was noted with external root resorption