

Images in clinical medicine (8)



A 57 years old male with giant retroperitoneal mass, lymphocytosis and anemia

Danilo Coco. Silvana Leanza

Corresponding author: Danilo Coco, Department of General Surgery, Ospedali Riuniti Marche Nord, Pesaro, Italy.

webcostruction@msn.com

Received: 31 Dec 2020 - Accepted: 07 Apr 2021 - Published: 30 Apr 2021

Keywords: Giant retroperitoneal mass, lymphocytosis, anemia

Copyright: Danilo Coco et al. Pan African Medical Journal (ISSN: 1937-8688). This is an Open Access article distributed Attribution the Creative Commons (https://creativecommons.org/licenses/by/4.0/), which permits unrestricted use, distribution, and reproduction in any medium, provided the original work is properly cited.

Cite this article: Danilo Coco et al. A 57 years old male with giant retroperitoneal mass, lymphocytosis and anemia. Pan African Medical Journal. 2021;38(413). 10.11604/pamj.2021.38.413.27670

Available online at: https://www.panafrican-med-journal.com//content/article/38/413/full

A 57 years old male with giant retroperitoneal mass, lymphocytosis and anemia

Danilo Coco^{1,&}, Silvana Leanza²

¹Department of General Surgery, Ospedali Riuniti Marche Nord, Pesaro, Italy, ²Department of General Surgery, Carlo Urbani Hospital, Jesi, Ancona, Italy

Corresponding author

Danilo Coco, Department of General Surgery, Ospedali Riuniti Marche Nord, Pesaro, Italy

Image in medicine

Retroperitoneal tumors give non-specific symptoms until they have reached a substantial size. Hystopathological types are: sarcomas such as liposarcoma (70%) and leiomyosarcoma (15%). Other retroperitoneal neoplasms include primary lymphoproliferative tumours (Hodgkin's and non-Hodgkin lymphoma) and epithelial tumours (renal, adrenal and pancreas) or metastatic disease. A 57year-old male was referred to the emergency department with acute onset of severe melena, right back pain and lipothymia. He had no medical history. On physical examination arterial blood pressure was 70/60mmHg, pulse rate was

Article 3



100b/min, oxygen saturation of 90%. Blood exams demonstrated lymphocytes 61 x 10³/mmc, hemoglobin 6g/dl. Physical examination of the abdomen revealed a giant non-tender mass in the right quadrant. The patient was transfused with 4 units of blood. Abdomen computed tomography (CT) scan revealed a retroperitoneal mass of 20cm

with calcification involving the liver, the kidney and surrounding the vena cava. He was referred to a multi-disciplinary team (MDT) to perform a CT scan fine-needle-aspiration (FNA) with a differential diagnosis of lymphoma, sarcoma or renal neoplasia.

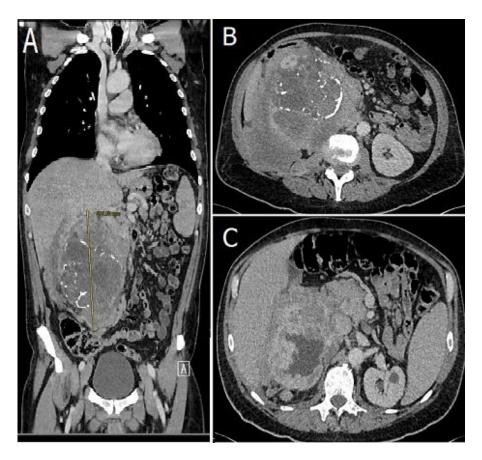

Figure 1: A) abdomen CT scan revealed a retroperitoneal mass of 20cm; B) abdomen CT scan revealed a retroperitoneal mass of 20cm with calcification involving the liver; C) abdomen CT scan revealed a retroperitoneal mass of 20cm with calcification involving the liver, the kidney and surrounding the vena cava