Article 3



Images in clinical medicine



Scrotal calcinosis: a rare clinical image

Anjali Alone,

Mayur Bhaskar Wanjari

Corresponding author: Mayur Bhaskar Wanjari, Department of Research and Development, Jawaharlal Nehru Medical College, Datta Meghe Institute of Medical Sciences, Sawangi, Wardha, Maharashtra, India. Wanjari605@gmail.com

Received: 02 May 2022 - Accepted: 06 May 2022 - Published: 18 May 2022

Keywords: Scrotal calcinosis, calcium, phosphate metabolism

Copyright: Anjali Alone et al. Pan African Medical Journal (ISSN: 1937-8688). This is an Open Access article distributed under the terms of the Creative Commons Attribution International 4.0 License (https://creativecommons.org/licenses/by/4.0/), which permits unrestricted use, distribution, and reproduction in any medium, provided the original work is properly cited.

Cite this article: Anjali Alone et al. Scrotal calcinosis: a rare clinical image. Pan African Medical Journal. 2022;42(53). 10.11604/pamj.2022.42.53.35253

Available online at: https://www.panafrican-med-journal.com//content/article/42/53/full

Scrotal calcinosis: a rare clinical image

Anjali Alone¹, Mayur Bhaskar Wanjari^{2,&}

¹Department of Medical Surgical Nursing, Smt. Radhikabai Meghe Memorial College of Nursing, Datta Meghe Institute of Medical Sciences, Sawangi, Wardha, Maharashtra, India, ²Department of Research and Development, Jawaharlal Nehru Medical College, Datta Meghe Institute of Medical Sciences, Sawangi, Wardha, Maharashtra, India

[&]Corresponding author

Mayur Bhaskar Wanjari, Department of Research and Development, Jawaharlal Nehru Medical College, Datta Meghe Institute of Medical Sciences, Sawangi, Wardha, Maharashtra, India

Image in medicine

Scrotal calcinosis is an uncommon benign disorder of the scrotal skin characterised by multiple calcified intradermal nodules that occur in the presence of normal calcium and phosphate metabolism. A 32-year-old male comes to the outpatient department with the complaints of progressively increasing multiple painless nodules in the scrotum area in 6 months. He did not have any other medical comorbidities. There was no any discharge from the nodule. On physical examination, multiple nodules on the scrotum and nontender, subcutaneous nodules were studded within the scrotal wall.

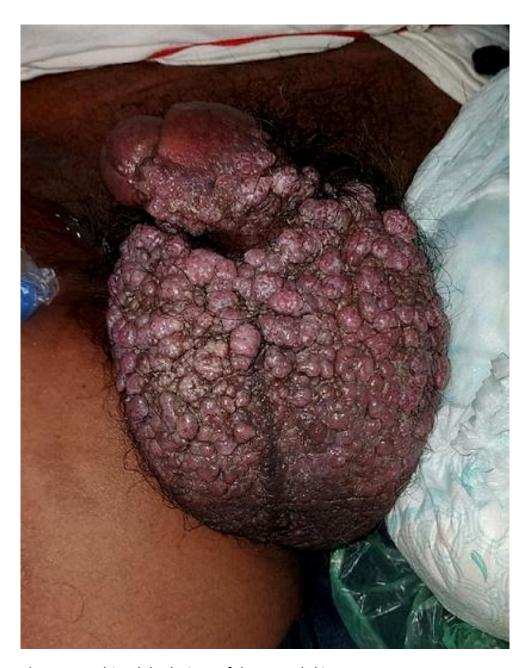

Figure 1: multinodular lesions of the scrotal skin