

Images in clinical medicine



Idiopathic left-sided diaphragmatic hernia: a rare clinical image

Anam Rajendra Sasun, PRashmi Ramesh Walke

Corresponding author: Rashmi Ramesh Walke, Department of Cardio-Respiratory Physiotherapy, Ravi Nair Physiotherapy College, Datta Meghe Institute of Medical Sciences (DU), Sawangi Meghe, Wardha, Maharashtra, India. rashmi20202@gmail.com

Received: 26 Apr 2022 - **Accepted:** 03 May 2022 - **Published:** 24 May 2022

Keywords: Diaphragmatic hernia, idiopathic cause, computed tomography

Copyright: Anam Rajendra Sasun et al. Pan African Medical Journal (ISSN: 1937-8688). This is an Open Access article distributed under the terms of the Creative Commons Attribution International 4.0 License (https://creativecommons.org/licenses/by/4.0/), which permits unrestricted use, distribution, and reproduction in any medium, provided the original work is properly cited.

Cite this article: Anam Rajendra Sasun et al. Idiopathic left-sided diaphragmatic hernia: a rare clinical image. Pan African Medical Journal. 2022;42(67). 10.11604/pamj.2022.42.67.35121

Available online at: https://www.panafrican-med-journal.com//content/article/42/67/full

Idiopathic left-sided diaphragmatic hernia: a rare clinical image

Anam Rajendra Sasun¹, Rashmi Ramesh Walke^{1,&}

¹Department of Cardio-Respiratory Physiotherapy, Ravi Nair Physiotherapy College, Datta Meghe Institute of Medical Sciences (DU), Sawangi Meghe, Wardha, Maharashtra, India

[®]Corresponding author

Rashmi Ramesh Walke, Department of Cardio-Respiratory Physiotherapy, Ravi Nair Physiotherapy College, Datta Meghe Institute of Medical Sciences (DU), Sawangi Meghe, Wardha, Maharashtra, India

Image in medicine

Idiopathic diaphragmatic hernia, which occurs without a traumatic etiology, is a very unusual condition with a wide spectrum of medical symptoms. Cough, chest pain, dyspnea, upper abdomen pain, bowel bladder problems, and vomitus are some of the common respiratory and gastrointestinal symptoms. To minimize lifethreatening morbidity and fatality, surgery is required. This is a case of idiopathic left-sided diaphragmatic hernia which is an extremely rare condition. A 60-year-old male with no history of trauma reported to have been experiencing pain in the left upper abdomen along with breathing difficulties for the past 15 days. The pain was insidious in onset and progressive. On physical examination, chest expansion revealed differences

Article 3



of 2 cm and 1 cm each along with tenderness in the epigastric area. On auscultation, air entry was reduced bilaterally over lung fields. On investigation computed tomography (CT) impression of the abdomen and pelvis showed: 1) Large defect noted in left crus of the diaphragm with herniation of stomach to the left thoracic cavity; 2) There is a shift of mediastinum towards the right side; 3) Herniation of abdominal contents into the thoracic cavity; 4) Mild left-sided-pleural effusion with the consolidation of the left basal lung.

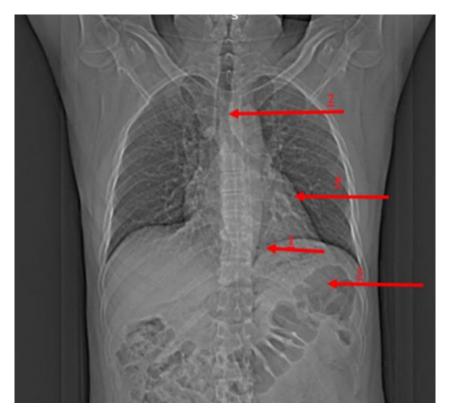

Figure 1: CT image of depicting herniation of abdominal contents into the thoracic cavity and shift of mediastinum towards right side