Article 3



Images in clinical medicine (



Hemiarhinia: a rare presentation of the unilateral absence of nasal structure



Corresponding author: Divya Ramamoorthy, Department of Pediatrics, Jawaharlal Nehru Medical College, Datta Meghe Institute of Medical Sciences, Sawangi, Wardha, Maharashtra, India. divyamedico93@gmail.com

Received: 30 Apr 2022 - Accepted: 08 May 2022 - Published: 30 Jun 2022

Keywords: Hemiarhinia, malformation, nasal

Copyright: Divya Ramamoorthy et al. Pan African Medical Journal (ISSN: 1937-8688). This is an Open Access article distributed under the terms of the Creative Commons Attribution International 4.0 License (https://creativecommons.org/licenses/by/4.0/), which permits unrestricted use, distribution, and reproduction in any medium, provided the original work is properly cited.

Cite this article: Divya Ramamoorthy et al. Hemiarhinia: a rare presentation of the unilateral absence of nasal structure. Pan African Medical Journal. 2022;42(166). 10.11604/pamj.2022.42.166.35225

Available online at: https://www.panafrican-med-journal.com//content/article/42/166/full

Hemiarhinia: a rare presentation of the unilateral absence of nasal structure

Divya Ramamoorthy^{1,&}, Sachin Damke¹

¹Department of Pediatrics, Jawaharlal Nehru Medical College, Datta Meghe Institute of Medical Sciences, Sawangi, Wardha, Maharashtra, India

*Corresponding author

Divya Ramamoorthy, Department of Pediatrics, Jawaharlal Nehru Medical College, Datta Meghe Institute of Medical Sciences, Sawangi, Wardha, Maharashtra, India

Image in medicine

Hemiarhinia is a rare congenital malformation of unknown aetiology, unilateral nasal aplasia that includes the absence of an external nose and internal nasal cavity. Around 75 cases have been reported to date. Here we presented a case of 2 years child who comes to the outpatient department with complaints of nose deformity since birth. There were no associated symptoms with the deformity. There were no associated anomalies. The child was mentally normal, and their growth was within normal limits.



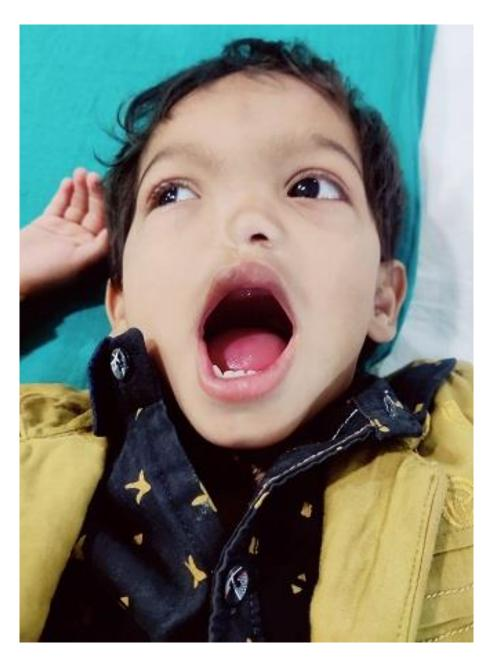

Figure 1: absence of nasal structure, including internal nasal cavity and external nose