Article 3



Images in clinical medicine



Bilateral cleft lip, alveolus, and palate deformity in an infant

Sharayu Vinod Nimonkar, Vikram Murlidhar Belkhode

Corresponding author: Sharayu Vinod Nimonkar, Prosthodontics, Crown and Bridge, Reader, Sharad Pawar Dental College and Hospital, Datta Meghe Institute of Medical Sciences, Deemed to be University, Sawangi, Wardha, Maharashtra, India. E-mail-snimonkar@gmail.com

Received: 03 Jan 2022 - Accepted: 22 Aug 2022 - Published: 29 Aug 2022

Keywords: Bilateral cleft lip and palate, presurgical nasoalveolar molding, natal teeth

Copyright: Sharayu Vinod Nimonkar et al. Pan African Medical Journal (ISSN: 1937-8688). This is an Open Access article distributed under the terms of the Creative Commons Attribution International 4.0 License (https://creativecommons.org/licenses/by/4.0/), which permits unrestricted use, distribution, and reproduction in any medium, provided the original work is properly cited.

Cite this article: Sharayu Vinod Nimonkar et al. Bilateral cleft lip, alveolus, and palate deformity in an infant. Pan African Medical Journal. 2022;42(316). 10.11604/pamj.2022.42.316.33040

Available online at: https://www.panafrican-med-journal.com//content/article/42/316/full

Bilateral cleft lip, alveolus, and palate deformity in an infant

Sharayu Vinod Nimonkar^{1,&}, Vikram Murlidhar Belkhode²

¹Prosthodontics, Crown and Bridge, Reader, Sharad Pawar Dental College and Hospital, Datta Meghe Institute of Medical Sciences, Deemed to be University, Sawangi, Wardha, Maharashtra, India, ²Prosthodontics, Crown and Bridge, Private Practitioner, Wardha, Maharashtra, India

*Corresponding author

Sharayu Vinod Nimonkar, Prosthodontics, Crown and Bridge, Reader, Sharad Pawar Dental College and Hospital, Datta Meghe Institute of Medical Sciences, Deemed to be University, Sawangi, Wardha, Maharashtra, India

Article 3



Image in medicine

A 20-day-old infant reported with his parents a complaint of an opening over the lip and trouble in feeding. The weight of the baby at birth was 2.8 kg and medical history was not remarkable. Clinical examination manifested bilateral cleft lip, alveolus, and palate deformity. A single natal tooth in the

upper anterior segment was present. The nasal rim was collapsed and the premaxilla was deviated and rotated to the left side. The alveolar segments were underdeveloped. Extraction of the natal teeth was advised followed by pre-surgical nasoalveolar molding for approximation of the lips, alveolus, and palate.

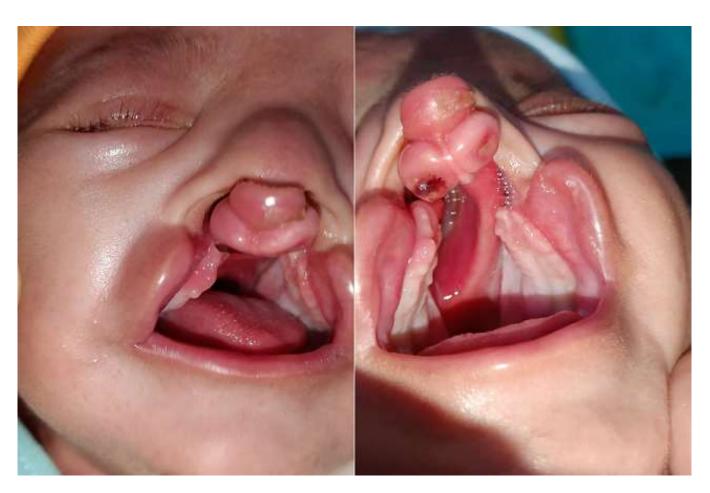

Figure 1: cleft lip palate and alveolus