





Proximal connection anomalies of the coronary arteries to the aorta: retrospective experience in a Moroccan university hospital and literature review

🕒 Nouhaila Lahmouch, Abdelmajid Bouzerda, Ilyasse Asfalou, Zouhair Lakhal, Aatif Benyass

Corresponding author: Nouhaila Lahmouch, Department of Cardiology, Mohammed V Military Hospital, Faculty of Medicine and Pharmacy of Rabat, Mohammed V University, Rabat, Morocco. nouhaila.9518@gmail.com

Received: 11 Feb 2024 - Accepted: 24 Jun 2024 - Published: 29 Jul 2024

Keywords: Connection anomalies, coronary arteries, computed tomography coronary angiography, myocardial ischemia, sudden death

Copyright: Nouhaila Lahmouch et al. Pan African Medical Journal (ISSN: 1937-8688). This is an Open Access article the terms of the Creative Commons Attribution International 4.0 distributed under (https://creativecommons.org/licenses/by/4.0/), which permits unrestricted use, distribution, and reproduction in any medium, provided the original work is properly cited.

Cite this article: Nouhaila Lahmouch et al. Proximal connection anomalies of the coronary arteries to the aorta: retrospective experience in a Moroccan university hospital and literature review. Pan African Medical Journal. 2024;48(139). 10.11604/pamj.2024.48.139.42943

Available online at: https://www.panafrican-med-journal.com//content/article/48/139/full

Proximal connection anomalies of the coronary arteries to the aorta: retrospective experience in a Moroccan university hospital and literature review

Nouhaila Lahmouch^{1,&}, Abdelmajid Bouzerda², Ilyasse Asfalou¹, Zouhair Lakhal¹, Aatif Benyass¹

¹Department of Cardiology, Mohammed V Military Hospital, Faculty of Medicine and Pharmacy of Rabat, Mohammed V University, Rabat, Morocco, ²Department of Cardiology, Avicenne Military Hospital, Faculty of Medicine and Pharmacy, Cadi Ayad University, Marrakech, Morroco

[®]Corresponding author

Nouhaila Lahmouch, Department of Cardiology, Mohammed V Military Hospital, Faculty of Medicine and Pharmacy of Rabat, Mohammed V University, Rabat, Morocco



Abstract

Proximal connection anomalies of the coronary arteries to the aorta represent a rare pathology, with an angiographic prevalence close to 1%. The prognosis of this condition is contingent upon its anatomical form. Some instances are linked to sudden deaths, while others may be associated with myocardial ischemia. Utilizing computed tomography (CT) coronary angiography as the optimal imaging tool, one can identify the origin and course of the ectopic artery. Current guidelines suggest surgical correction as the primary intervention for symptomatic abnormalities when a enhance risky form is identified. To management of these anomalies. establishment of comprehensive multicenter observational registers is imperative. Our study, a retrospective analysis spanning two years, focuses on 10 cases of proximal connection anomalies of coronary arteries to the aorta diagnosed in the Cardiology department of the Mohammed V Military Hospital of Rabat. By presenting this series and conducting a literature review, we elucidate the anatomical, epidemiological, physiopathological, clinical, angiographic, and CT angiography features of these anomalies, along with insights into therapeutic management.

Introduction

Congenital coronary anomalies (CCAs), also known as abnormal coronary connections (ACC), involve the anomalous connection of a matured coronary artery to the aorta. The preference for the term "connection" arises from its reflection of the developmental nature of coronary arteries, indicating their attachment to the aorta rather than originating directly from it. These anomalies are infrequent, affecting approximately 0.1 to 0.3% of the general population [1]. Diagnosis is often fortuitous, but certain anatomical variations can manifest with ischemia symptoms. Failure to recognize this anomaly may lead to severe consequences, including 15 to 20% of sudden

deaths in young individuals during intense physical exertion [2].

Our study, a retrospective analysis spanning two years, focuses on 10 cases of proximal connection anomalies of coronary arteries to the aorta diagnosed in the Cardiology department of the Mohammed V Military Hospital of Rabat. This study provides insights into the demographic and clinical characteristics of patients with proximal connection anomalies of coronary arteries to the aorta. The study underscores the need for individualized therapeutic management and multidisciplinary collaboration in treating patients with abnormal coronary connections.

Methods

We conducted a retrospective case series analysis to examine 10 cases involving proximal connection anomalies of the coronary arteries to the aorta. These cases were identified by the Cardiology Department of the Mohammed V Military Hospital in Rabat over two years. Patients included in this study were diagnosed with proximal connection anomalies of coronary arteries to the aorta. They were selected based on standardized diagnostic criteria, and cases with incomplete medical records or missing diagnostic imaging were excluded from the analysis. Data for this study were gathered from patient medical records, diagnostic reports, angiographic images, and CT angiography scans. examined various aspects, demographic information such as age and sex, clinical features, and detailed findings from angiographic and CT imaging related to coronary anomalies. The sample size of 10 cases was determined by the number of eligible patients available during the study period. Due to the small sample size and the retrospective nature of the study, we used descriptive statistics to summarize the data, focusing on presenting the demographic and clinical characteristics as well as documenting the specific details of each coronary anomaly. No inferential statistical analysis was performed. It is important to note that biases in case series studies



can be challenging to completely avoid due to the retrospective design and limited sample size.

Results

Demographics: the patients' ages ranged from 50 to 68 years, with a median age of 58.4 years, and a predominant 80% male involvement. Cardiovascular risk factors were heavily skewed toward active smoking, which was exclusively observed in males, constituting 70% of cases, followed by hypertension at 60%.

Clinical presentation: the predominant symptom among our patients was chest pain, observed in 90% of cases. This pain was further classified as infarct pain in 40% of cases, effort angina in 40%, and rest angina in 10%. In the remaining 10%, the chief complaint was exertional dyspnea, which correlated with tight mitral stenosis.

Discovery of anomalies: the abnormal coronary connections (AAC) in our patients were incidental findings during coronary angiography prompted by various clinical presentations. Among these presentations, there were four acute coronary syndromes: two cases of ST-segment elevation myocardial infarction (STEMI) and two cases of non-ST-segment elevation myocardial infarction (NSTEMI). Additionally, two patients presented with effort/rest angina. The other cases involved uncomplicated post-myocardial infarction, ischemic heart disease in the dilated stage, dilated non-ischemic cardiomyopathy, and mitral stenosis requiring surgical intervention. In 60% of our patients, atherosclerotic coronary involvement was detected, thus revealing the proximal connection anomaly of the coronary artery.

Imaging and identification of coronary anomalies: patients underwent trans-thoracic all echocardiography, but none of the examinations suspicions of connection raised coronary diagnosis anomalies. The was ultimately established through coronary angiography for all Complementary cardiac computed patients. tomography angiography (CCTA) was performed to

better understand the origin and pathway of the anomaly.

Types of coronary anomalies: the right coronary artery was the most common site of anomaly, occurring in 60% of cases. The circumflex artery and the left coronary artery each accounted for 20% (2 cases). The right coronary artery connected to the left main coronary artery in 2 cases, the anteroleft sinus in 3 cases (Figure 1A, B patient #2), and the junction of the left and non-coronary sinus in 1 case. Other anomalies involved the circumflex artery connected to the right sinus (1 case) (Figure 2, patient #7) and the left coronary artery connected to the right sinus (3 cases).

Pathways of the anomalies: regarding the type of coronary anomaly, connections to the contralateral sinus were the most frequent, accounting for 80% of anomalies (8 cases), while connections to the contralateral artery represented 20% (2 cases). The proximal pathway of the anomaly was studied in 50% of cases using CCTA, revealing an inter-aorto-pulmonary pathway for the right coronary artery (Figure 1B) in 30% of cases (3 cases) and a retroaortic pathway in 10% of cases (1 case) (Figure 3, patient #6). The circumflex artery exhibited a retro-aortic pathway in one case (Figure 4, patient #8).

Treatment and outcomes: conventional medical treatment was prescribed for all patients based on their clinical presentation. One patient with effort/rest angina and a normal coronary angiography, except for a circumflex artery connected to the antero-right sinus, received betablocker treatment. Primary angioplasty with drugeluting stent placement was performed in 75% of ischemic cases (Figure 5, patient #4). One patient underwent mitral valve replacement with a mechanical prosthesis, and two patients with triple-vessel coronary lesions, one of whom had a right coronary artery with an inter-aortapulmonary pathway, underwent triple coronary artery bypass surgery. Post-operative care for the operated patients was uneventful, with complications during hospitalization, and they



recovered well. None of the patients required readmission after discharge. All results are summarized in Table 1.

Discussion

Proximal connection anomalies of the coronary arteries are relatively rare, with an angiographic prevalence ranging from 0.6% to 3% in various Although studies [3-6]. these anomalies predominantly involve the left coronary artery trunk, they have been reported across the entire coronary network, exhibiting a computed tomography angiography (CCTA) prevalence of 1.3% in adult populations. The formation of coronary arteries involves a complex process during embryonic development. Sinusoids develop within the embryonic myocardium, while epicardial blood islets coalesce to form a rudimentary plexus. The final coronary network is shaped through a series of developmental stages, with coronary ostia joining the aorta at corresponding Valsalva sinuses [7,8]. In normal hearts, coronary arteries originate from the upper half of the aortic sinuses, typically near the sino-tubular junction [9]. However, the positioning of coronary orifices can vary, leading to proximal connection anomalies where the origin of an artery is in an atypical position relative to other sinuses, coronary arteries, or vessels.

There are two main types of proximal connection anomalies: those with a usual angulation greater than 45 degrees, and those with a very acute angle less than 20 degrees, forming an intramural segment that represents a shared wall between the aorta and coronary artery. Among these anomalies, the most prevalent involves the circumflex artery, with an incidence of 3 cases per 1000, followed by the right coronary artery at 1 case per 1000, and the left coronary artery at 2 cases per 1,000 [10]. The impact of these anomalies can range from benign to potentially life-threatening, depending on the location and the course of the abnormality. To describe these anomalies, we used a simplified fivetype classification [11]: i) type 1: abnormal connection to the appropriate sinus; ii) type 2: abnormal connection to the contralateral sinus; iii) type 3: abnormal connection to the contralateral artery; iv) type 4: abnormal connection to the non-coronary sinus; v) type 5: single coronary artery.

The most common anomaly is the connection of a coronary artery to the contralateral sinus, with a proximal segment coursing between the aorta and the pulmonary artery. This course can be within the aortic wall, leading to functional stenosis during exertion due to aortic distension and organic stenosis through intimal reshaping. The interatrial course carries the highest risk, with potential consequences like sudden death due to acute myocardial infarction or arrhythmias caused by coronary artery compression. Other aberrant pathways include retro-aortic, pre-aortic, and prepulmonic routes, which generally do not have significant clinical consequences. Diagnostic methods for coronary anomalies focus on detailed imaging. Coronary angiography is the most widely used method for studying coronary artery anatomy diagnosing anomalies. Complementary techniques like intravascular ultrasound (IVUS) and coronary CT angiography (CCTA) offer additional insights, especially in detecting and visualizing intramural segments or complex pathways. Stress echocardiography and scintigraphy are useful for identifying ischemia caused by coronary anomalies.

Therapeutic approaches for benign anomalies generally involve conservative management, unless atheromatous associated disease requires revascularization. High-risk anomalies often require surgical correction, typically involving unroofing or aortic enlargement with a patch. Risks associated these surgical approaches commissural dysfunction leading to aortic leakage, early thrombosis, and pseudoaneurysm formation. Beta-blockers may be used for anti-ischemic purposes, but their efficacy in this context is unclear. In cases of ischemic symptoms, the potential role of coronary angioplasty should be evaluated in adults over 30 years, as stenting is feasible with minimal periprocedural risk [12]. The most critical consideration is the risk of sudden death, which, although low, requires careful evaluation. Studies suggest that most sudden death



events occur between the ages of 10 and 30, though they can happen in older individuals with an annual incidence of around 0.3% for left ACC and 0.015% for right ACC [1]. Warning signs, such as chest pain or syncope, might precede the event but are often downplayed, especially among high-performance athletes.

The existing recommendations, which are North American and have undergone recent updates [13], suggest that correction is recommended for symptomatic or ischemic coronary anomalies (class I, level of evidence C) and that monitoring is appropriate for asymptomatic cases (class IIa for left ACCs and class IIb for right ACCs, level of evidence C and B respectively). The decision to correct should be made by a specialized multidisciplinary team, with age not being the sole determining factor. Ultimately, management of these anomalies relies on accurate diagnosis, careful risk evaluation, and tailored therapeutic strategies. Regular follow-up and ongoing evaluation are critical, especially for patients with high-risk features or prior surgical intervention. The decision algorithm currently employed during ANOCOR group meetings is presented in Figure 6.

Conclusion

Abnormal coronary connections (ACC) are relatively common, and the prognosis is contingent upon the specific anatomical form. Diagnosis often occurs incidentally, given the substantial number of coronary angiograms, CT scans, and MRIs conducted annually, leading to the discovery of a noteworthy number of these coronary anomalies. When a high-risk form is identified or when symptoms suggestive of ischemia are associated with the anomaly, consideration should be given to correction. The creation of a national registry that consolidates at-risk ACCs, along with their anatomical, clinical, and therapeutic nuances, may prove beneficial in the future by facilitating the delivery of optimal care.

What is known about this topic

- Abnormal coronary connections are rare but can lead to significant morbidity and mortality;
- Diagnosis often relies on imaging modalities such as coronary angiography and CT angiography;
- Therapeutic approaches vary based on the anatomical and clinical characteristics of the anomaly.

What this study adds

- This study provides insights into the demographic and clinical characteristics of patients with proximal connection anomalies of coronary arteries to the aorta;
- It highlights the importance of thorough diagnostic evaluation, including coronary angiography and CCTA, in identifying these anomalies:
- The study underscores the need for individualized therapeutic management and multidisciplinary collaboration in treating patients with abnormal coronary connections.

Competing interests

The authors declare no competing interests.

Authors' contributions

All authors have contributed to this work and have read and approved the final version of this manuscript.

Acknowledgments

We thank all the people who contributed to the realization of this work.

Table and figures

Table 1: summary of clinical cases



Figure 1: patient #2; (A) angiographic image depicting an ectopic connection of the right coronary artery to the left sinus (arrow); (B, C) CT images showing an unusual connexion of the right coronary artery 7.3mm in front of the birth of the common trunk (arrow) with a proximal inter aortopulmonary path

Figure 2: patient #7; A) angiographic image; B) a perioperative view of an ectopic origin of the left coronary artery from the antero-right sinus

Figure 3: A, B); patient #6 CT coronary images showing the connexion of the right coronary artery to the anteroleft sinus almost 20mm medial of the birth of the left coronary artery with an initial retroaortic course

Figure 4: patient #8 CT coronary angiography revealing the connexion of the circumflex artery to the right sinus with a proximal path between the aorta and the right atrium (arrow) without an intramural segment

Figure 5: A, B); patient #4 angiographic images of an ectopic connection of the left coronary artery with the antero-right sinus (black arrow) presenting significant stenosis of 70-90% (star) treated by angioplasty with placement of a drug eluted stent **Figure 6**: decision tree for aortic abnormal coronary connection (ACC); *IVUS: intravascular ultrasound

References

- Peñalver JM, Mosca RS, Weitz D, Phoon CKL. Anomalous aortic origin of coronary arteries from the opposite sinus. BMC Cardiovasc Disord. 2012 Oct 1;12: 83. PubMed| Google Scholar
- Thiene G, Carturan E, Corrado D, Basso C. Prevention of sudden cardiac death in the young and in athletes. Cardiovasc Pathol. 2010 Jul-Aug;19(4): 207-17. PubMed | Google Scholar
- 3. Yamanaka O, Hobbs RE. Coronary artery anomalies in 126,595 patients undergoing coronary arteriography. Cathet Cardiovasc Diagn. 1990 Sep;21(1): 28-40. PubMed | Google Scholar

- 4. Kardos A, Babai L, Rudas L, Gaál T, Horváth T, Tálosi L *et al*. Epidemiology of congenital coronary artery anomalies: a coronary arteriography study on a central European population. Cathet Cardiovasc Diagn. 1997 Nov;42(3): 270-5. **PubMed Google Scholar**
- Angelini P, Villason S, Chan Jr AV, Diez JG. Normal and anomalous coronary arteries in humans. Part 1: historical background. Lippincott Williams & Wilkins, Philadelphia. 1999. Google Scholar
- Rigatelli G, Docali G, Rossi P, Bovolon D, Rossi D, Bandello A et al. Congenital coronary artery anomalies angiographic classification revisited. Int J Cardiovasc Imaging. 2003 Oct;19(5): 361-6.
 PubMed | Google Scholar
- 7. Majesky MW. Development of coronary vessels. Curr Top Dev Biol. 2004;62: 225-59. PubMed | Google Scholar
- 8. Olivey HE, Compton LA, Barnett JV. Coronary vessel development: the epicardium delivers. rends Cardiovasc Med. 2004 Aug;14(6): 247-51. PubMed | Google Scholar
- 9. Muriago M, Sheppard MN, Ho SY, Anderson RH. Location of the coronary arterial orifices in the normal heart. Clin Anat. 1997;10(5): 297-302. PubMed | Google Scholar
- 10. Aubry P, du Fretay XH, Calvert PA, Dupouy P, Hyafil F, Laissy JP *et al*. Proximal anomalous connections of coronary arteries in adults. InCongenital heart disease: selected aspects 2012 Jan 18. Intech. **Google Scholar**
- Angelini P. Coronary artery anomalies--current clinical issues: definitions, classification, incidence, clinical relevance, and treatment guidelines. Tex Heart Inst J. 2002;29(4): 271-8.
 PubMed | Google Scholar
- 12. Aubry P, Degrell P, Du Fretay XH, Dupouy P, Barragan P, Nejjari M et al. Anomalous connection of the right coronary artery with interarterial course: Preliminary prospective experience of stenting in a selected adult population. Archives of Cardiovascular Diseases Supplements. 2018 Jan 1;10(1): 20-1. Google Scholar



13. Stout KK, Daniels CJ, Aboulhosn JA, Bozkurt B, Broberg CS, Colman JM et al. 2018 AHA/ACC guideline for the management of adults with congenital heart disease: executive summary: a report of the American College of Cardiology/American Heart Association Task Force on Clinical Practice Guidelines. Journal of the American College of Cardiology. 2019 Apr 2;73(12): 1494-563. PubMed | Google Scholar

Patient	Age, sexe	f clinical cases Cardiovascular Risk Factors	Clinical presentation	Coronary angiography+/- coronary CT scann	Treatment
1	50, Female	- Diabetes - Hypertension	Inferior ST-elevation myocardial infarction STEMI	- Right coronary artery connected to the left main artery - Significant lesion in the mid-circumflex artery	Primary angioplasty of the mid-circumflex artery with drug eluted stent
2	55, Male	- Smoking - Hypertension	Dilated cardiomyopathy LVEF=35%	- Right coronary artery connected to the left main artery - Non significant lesion in the mid-LAD	Medical treatment
3	65, Male	- Smoking	Non-ST-elevation myocardial infarction NSTEMI	- Right coronary artery connected to the sino-tubular junction of the left sinus with a 20 mm inter-aortopulmonary course - Significant stenosis of the proximal LAD	Primary angioplasty of the proximal LAD with a Drug eluted stent
4	59, Male	- Diabetes - Hypertension - Dyslipidemia - Smoking	Effort angina	- Left main coronary artery network connected to the right sinus - Significant stenosis of the mid-LAD - Significant stenosis in the right coronary artery	Aorto-coronary bypass
5	58, Male	- Smoking - Dyslipidemia	Non-ST-elevation myocardial infarction NSTEMI	- Right coronary artery connected to the antero-left sinus -Sub-occlusive stenosis of the marginal artery	 Primary angioplasty of the proximal marginal artery with drug eluted stent
6	52, Male	- Diabetes - Obesity	Dilated cardiomyopathy LVEF=25%	- Right coronary artery connected to the antero-left sinus - Normal coronary angiography	Medical treatment
7	55, Female	-Hypertension	Surgical repair of severe mitral stenosis	- Left main coronary artery connected to the right sinus	Surgical mitral valve replacement
8	63, Male	-Hypertension - Smoking	Effort and rest angina	- Normal coronary angiography - Circumflex artery connected to the anteroright sinus with retro-aortic pathway	Medical treatment
9	59, Male	- Smoking - Obesity	Antero-septal ST- elevation myocardial infarction STEMI	- Significant stenosis of the mid-circumflex artery connected to the right coronary artery -Occlusion of the proximal LAD	- Primary angioplasty of the proximal LAD and the circumflex with drug eluted stent
10	68, Male	-Smoking - Hypertension	Inferior post myocardial infarction	- Right coronary artery connected to the antero-left sinus with severe stenosis - Significant stenosis in mid and distal LAD - Significant stenosis of the first marginal artery	Triple aorto-coronary bypass



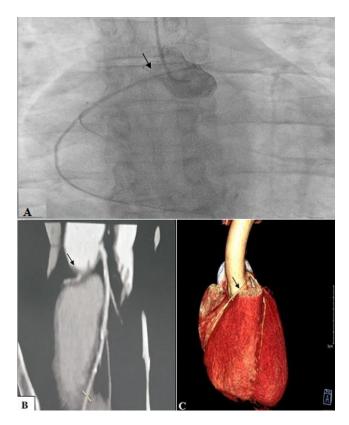

Figure 1: patient #2; (A) angiographic image depicting an ectopic connection of the right coronary artery to the left sinus (arrow); (B, C) CT images showing an unusual connexion of the right coronary artery 7.3mm in front of the birth of the common trunk (arrow) with a proximal inter aorto-pulmonary path

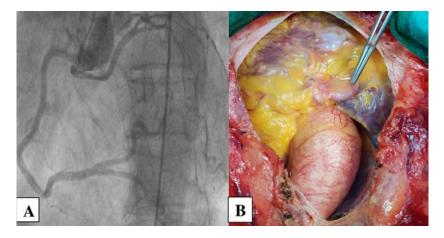

Figure 2: patient #7; A) angiographic image; B) a perioperative view of an ectopic origin of the left coronary artery from the antero-right sinus



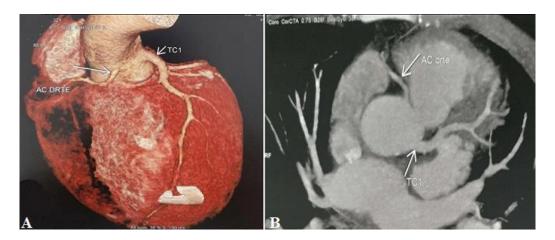

Figure 3: A, B); patient #6 CT coronary images showing the connexion of the right coronary artery to the anteroleft sinus almost 20mm medial of the birth of the left coronary artery with an initial retro-aortic course (A, B)

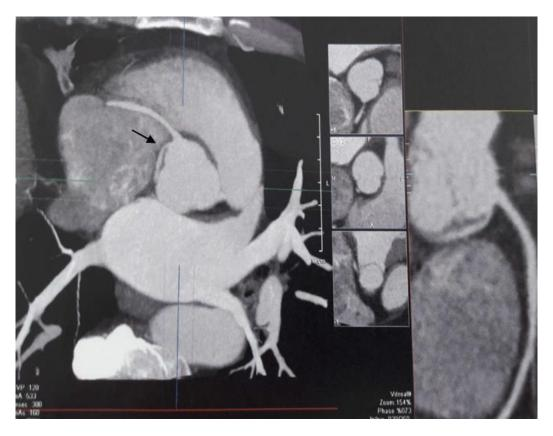

Figure 4: patient #8 CT coronary angiography revealing the connexion of the circumflex artery to the right sinus with a proximal path between the aorta and the right atrium (arrow) without an intramural segment



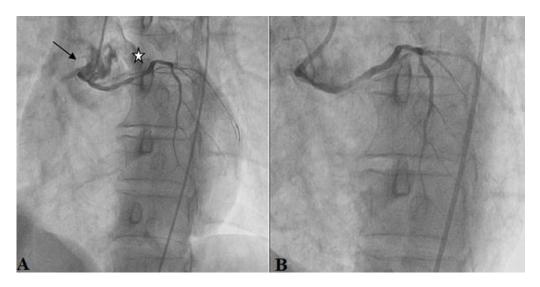

Figure 5: A, B); patient #4 angiographic images of an ectopic connection of the left coronary artery with the antero-right sinus (black arrow) presenting significant stenosis of 70-90% (star) treated by angioplasty with placement of a drug eluted stent





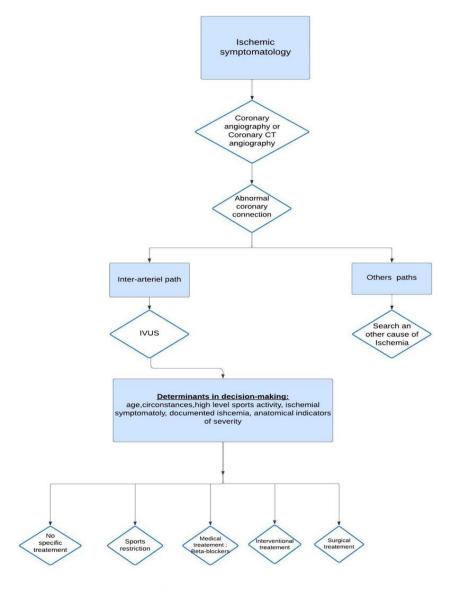

Figure 6: decision tree for aortic abnormal coronary connection (ACC); *IVUS: intravascular ultrasound