

# The ectopic posterior pituitary gland

N Mahomed, MB BCh, FCRad (Diag) (SA), MMed, DHN Fellow (Boston); T Motshudi, MB BCh, FCRad (Diag) (SA)

Department of Diagnostic Radiology, Faculty of Health Sciences, University of the Witwatersrand, Johannesburg, South Africa

Corresponding author: N Mahomed (nasreen.mahomed@wits.ac.za)

An ectopic posterior pituitary gland is a rare condition and may present with an empty pituitary fossa, hypoplasia or absence of the infundibular stalk and resultant short stature due to growth hormone deficiency. The location of the ectopic lobe can vary, but it is most commonly situated along the median eminence in the floor of the third ventricle. We report a case of an ectopic posterior pituitary gland, describe the causes and discuss the diagnostic imaging features.

S Afr J Surg 2013;51(4):148. DOI:10.7196/SAJS.1695



## Case report

An 8-year-old boy presented to paediatric endocrinology with short stature, delayed bone age and biochemical features suggestive of hypopituitarism. Magnetic resonance imaging of the brain demonstrated a flattened anterior pituitary gland within the sella, associated with absence of the infundibular stalk and an ectopic posterior pituitary gland (Fig. 1). There was associated tonsillar ectopia due to the small cranium.

## Discussion

An ectopic posterior pituitary gland is a rare condition and may present with an empty pituitary fossa, hypoplasia or absence of the infundibular stalk and resultant short stature due to growth hormone deficiency.<sup>[1]</sup> It may be associated with septo-optic dysplasia, Chiari I malformation, agenesis of the corpus callosum, Kallmann syndrome and peri-ventricular heterotopias.<sup>[1,2]</sup> The location of the ectopic lobe can vary, but it is most commonly located along the median eminence in the floor of the third ventricle.<sup>[1,2]</sup>

Causes of an ectopic posterior pituitary gland include defective neuronal migration during embryogenesis, tumours, trauma, or surgical transection of the pituitary stalk.<sup>[3,4]</sup> Usually the anterior pituitary gland is absent, or attenuated and reduced in height, and the infundibular stalk may not be visible.<sup>[3]</sup> The infundibular stalk is best assessed after injection of gadolinium. Signal hyperintensity in the posterior aspect of the pituitary gland on T1-weighted images is related to the paramagnetic effect of the vasopressin-neurophysin II co-peptin complex.<sup>[1]</sup>

## REFERENCES

1. Ginat DT, Meyers SP. Intracranial lesions with high signal intensity on T1-weighted MR images: Differential diagnosis. *Radiographics* 2012;32(2):499-516. [http://dx.doi.org/10.1148/rg.322105761]

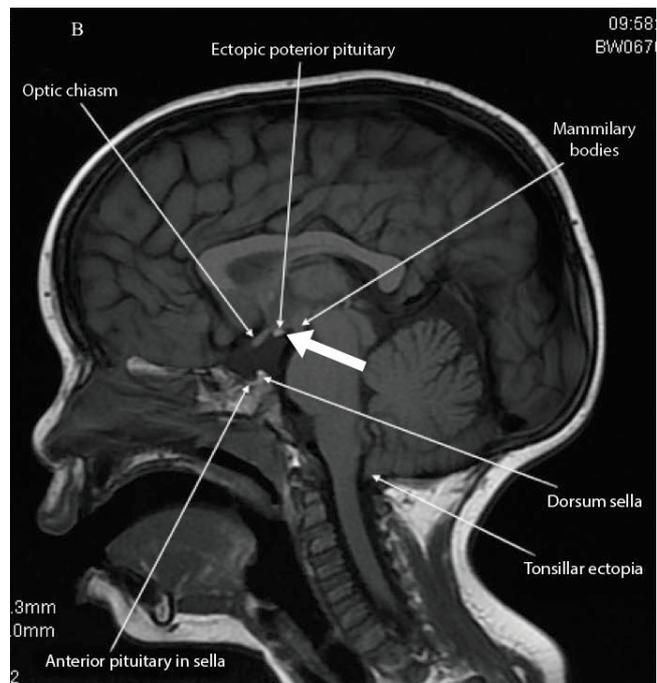

Fig. 1. Mid-sagittal T1-weighted magnetic resonance image demonstrates a flattened anterior pituitary gland within the sella associated with the absence of the infundibular stalk and an ectopic posterior pituitary gland which is hyper-intense (short arrow). There is associated tonsillar ectopia owing to the small cranium.

2. Mitchell LA, Thomas PQ, Zacharin MR, Scheffer IE. Ectopic posterior pituitary lobe and periventricular heterotopia: Cerebral malformations with the same underlying mechanism? *AJNR Am J Neuroradiol* 2002;23(9):1475-1481.  
 3. Saleem SN, Said AH, Lee DH. Lesions of the hypothalamus: MR imaging diagnostic features. *Radiographics* 2007;27(4):1087-1108. [http://dx.doi.org/10.1148/rg.274065123]  
 4. Van der Linden AS, Van Es HW. Case 112: Pituitary stalk transection syndrome with ectopic posterior pituitary gland. *Radiology* 2007;243(2):594-597. [http://dx.doi.org/10.1148/radiol.2432040385]