CASE REPORT

Bacillary angiomatosis: A rare finding in the setting of antiretroviral drugs

M C Madua, MB ChB, FCP (SA)

Rob Ferreira Hospital, Nelspruit, South Africa

Corresponding author: M C Madua (chasneyza@yahoo.com)

An HIV-positive 39-year-old man presented with generalised nodular lesions. He was apprexial and normotensive, with a normal respiratory rate. The rest of the examination was normal. He had been on antiretroviral therapy for >4 years; most importantly, he was on a second-line regimen (lopinavir/ritonavir (Aluvia) based). The appearance of the lesions, together with the history, led to the following possible diagnoses: bacillary angiomatosis, cutaneous cryptococcosis, nodular Kaposi sarcoma or cutaneous histoplasmosis.

S Afr Med J 2015;105(10):874. DOI:10.7196/SAMJnew.8766



An HIV-positive 39-yearold man presented with generalised nodular lesions (Figs 1 - 4). He was apprexial and normotensive, with

a normal respiratory rate. The rest of the examination was normal. He had been on antiretroviral therapy for >4 years; most importantly, he was on a second-line regimen (lopinavir/ritonavir (Aluvia) based). The appearance of the lesions, along with the history, led to the following possible diagnoses: bacillary angiomatosis, cutaneous cryptococcosis, nodular Kaposi sarcoma or cutaneous histoplasmosis.

Investigations revealed the following:

- absolute CD4 count: 15×10^6 /L (500 2010)
- HIV viral load: 1 764 copies/mL
- blood cultures: aerobic and anaerobic negative
- full blood count: normocytic anaemia, with haemoglobin: 8 g/dL (14.3 18.3)
- urea and electrolytes: normal
- liver function test: normal
- · calcium, magnesium and phosphate: normal
- urine microscopy culture and sensitivity: negative
- sputum for GeneXpert for tuberculosis: negative
- bone marrow trephine biopsy: multifactorial cause of anaemia, no obvious infiltrates
- skin biopsy vascular proliferative lesions in keeping with *Bartonella*, substantiated by a polymerase chain reaction (PCR)
- tissue culture: no growth
- chest radiography: normal.

A diagnosis of bacillary angiomatosis is clinical and can be confirmed by serology, blood culture and histology. [1-3] It is difficult to culture *Bartonella*; [1.2] serology cannot

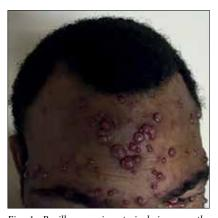

Fig. 1. Bacillary angiomatosis lesions on the forehead.

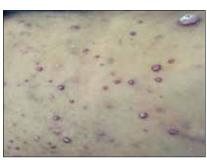

Fig. 2. Bacillary angiomatosis lesions on the back.

differentiate between species.^[1,2] Warthin-Starry silver staining is the gold standard for diagnosis, revealing clusters of bacilli.^[1,2]

Vascular proliferative lesions are typical histological features.^[1,2] In our case, however, Warthin-Starry silver staining did not reveal the bacilli; therefore, tissue was sent for PCR testing, which confirmed the diagnosis. Nested PCR yielded 19 positive results from 188 specimens from HIV-positive patients.^[4] After being treated with erythromycin and rifampicin for 1 month, our patient's lesions regressed.

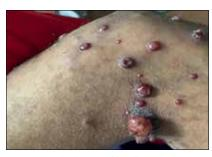

Fig. 3. Vascular lesions of bacillary angiomatosis on the right elbow.

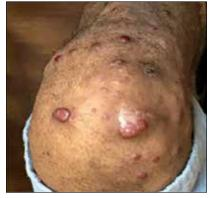

Fig. 4. Vascular lesions of bacillary angiomatosis on the right knee.

Discussion

There are >30 different species of *Bartonella*, ^[1,2] of which 13 have been isolated in humans. ^[1,2] *Bartonella* species are fastidious, facultative, intracellular, slowgrowing Gram-negative bacteria that cause a broad spectrum of diseases in humans. ^[1] The two most commonly associated with HIV are *B. quintana* and *B. henselae*. ^[1,2,5] Transmission of *Bartonella* to humans occurs via a cat scratch that is contaminated with *Bartonella*-infected fleas. ^[1,2,5,6] The prevalence of *Bartonella* in HIV-positive persons is reported to be very

CONTINUING MEDICAL EDUCATION

low.^[1,2,6] Various organs or systems may be involved in *Bartonella* infection, ranging from skin, subcutaneous tissue, bones, mucosa, central nervous system, lymph nodes, liver and spleen.^[1,2,7-10] Unspecific manifestations, such as bacteraemia, endocarditis and unexplained fever, have also been reported.^[1,2]

References

- 1. Longo D, Fauci A, Kasper DL, et al., eds. Harrison's Principles of Internal Medicine. 18th ed. New York: McGraw-Hill, 2011.
- 2. Goldman L, Schafer AI. Goldman's Cecil Medicine. 24th ed. New York: Saunders, 2012.
- 3. Koehler JE, Sanchez MA, Garrido CS, et al. Molecular epidemiology of *Bartonella* infections in patients with bacillary angiomatosis-peliosis. N Engl J Med 1997;337(26):1876-1883.
- 4. Frean J, Arndt S, Spencer D. High rate of Bartonella henselae infection in HIV-positive outpatients in Johannesburg, South Africa. Trans R Soc Trop Med Hyg 2002;96:549-550.
- Tappero JW, Perkins BA, Wenger JD, et al. Cutaneous manifestations of opportunistic infections in patients infected with human immunodeficiency virus. Clin Microbiol Rev 1995;8(3):440-450.
- Plettenberg A, Lorenzen T, Burtsche BT, et al. Bacillary angiomatosis in HIV-infected patients an epidemiological and clinical study. Dermatology 2000;201:326-331.
- Koehler JE, Quinn FD, Berger TG, et al. Isolation of Rochalimaea species from cutaneous and osseous lesions of bacillary angiomatosis. N Engl J Med 1992;327:1625-1631.
- Perkocha LA, Geaghan SM, Yen TSB, et al. Clinical and pathological features of bacillary peliosis hepatis in association with human immunodeficiency virus infection. N Engl J Med 1990;323:1586.
- Spach DH, Panther LA, Thorning DR, et al. Intracerebral bacillary angiomatosis in a patient infected with human immunodefiency virus. Ann Intern Med 1992;116:740-742.
- Mohle-Boetani JC, Koehler JE, Berger TG, et al. Bacillary angiomatosis and bacillary peliosis in patients infected with human immunodeficiency virus: Clinical characteristics in a case-control study. Clin Infect Dis 1996;2:794-800.