

EVALUATION OF A NEW TYPE OF DIRECT DIGITAL RADIOGRAPHY MACHINE

S J Beningfield, J H Potgieter, P Bautz, M Shackleton, E Hering, G de Jager, G Bowie, M Marshall, G Cox, G Pagliari, N Coetzee

Objective. To evaluate a recently developed low-dose, large-field, direct digital X-ray scanning system for medical use.

Method. Radiation dose, image quality, diagnostic capability and clinical utility of the unit were compared with those of conventional radiography.

Results. Radiation doses ranged from 3% to 5% of conventional radiographic values, and a mean of 1 line-pair per millimetre could be detected. Ease of use, anatomical coverage and tolerance to patient motion were advantages. However, image quality was inferior to that of conventional radiographs, with limited fine detail visibility and penetration. Only 67 of 156 (42.9%) pathological features seen on conventional radiographs were detected, including 13 of 41 fractures (31.7%) and 11 of 18 pneumothoraces (61.1%).

Conclusion. Although image quality and diagnostic performance were not ideal, potential roles in triage, foreign body detection and possibly screening were promising. Radiographic factors may have affected sensitivity. This machine demonstrated useful attributes that may, with improvement, be beneficial in the imaging of trauma and other patients.

S Afr Med J 1999; 89: 1182-1188.

Department of Radiology, Groote Schuur Hospital, and University of Cape Town S J Beningfield, MB ChB, FFRad (D) SA G Bowie, Nat Dip Rad (SA) (D), DTR M Marshall, MB ChB, FCRad (D) SA Debex (Pty) Ltd, PO Box 38991, Booysens, Johannesburg J H Potgieter, BSc Eng (Elect), MSc Eng (Elect) G Cox, BSc Eng (Elect) Trauma Unit, Department of Surgery, Groote Schuur Hospital and University of Cape Town P Bautz, MB ChB, FCS (SA) Department of Medical Physics, Groote Schuur Hospital and University of Cape Town M Shackleton, PhD E Hering, PhD N Coetzee, BSc Hons Department of Electrical Engineering, University of Cape Town G de Jager, PhD, MBL G Pagliari, BSc Eng (Elect)

The advantages of digital information technology, together with the greater tolerance to a range of radiation exposures of digital detectors, have led to significant recent interest in digital radiography.¹³ A variety of direct and indirect methods of digitally capturing X-ray photons as they exit the human body have been used, but so far none has proved ideal.⁴⁷

A low-dose, whole-body digital X-ray scanning security system (known commercially as Scannex) was recently developed. It uses X-ray doses of under 6 micro-Sieverts — less than the average natural daily background exposure in the UK,⁸ or approximately one-twentieth of the conventional X-ray dose.

As this technology was thought to have medical applications, a more versatile 'Modified Scannex' machine was built to allow a pilot study including both medical physics and clinical testing. Alternative clinical applications arising from the device's unique combination of features were also explored.

MACHINE CONSTRUCTION

The entire unit (Fig. 1) consists of (*i*) the X-ray scanner; (*ii*) a viewing and operating console; and (*iii*) an electronics cabinet. An X-ray tube and detector array are mounted at either end of a C-arm (Fig. 2), forming the scanning arm. An integral carbon-fibre bed supports the supine patient over the detector array (Fig. 3). A thin, transversely orientated fan-beam of X-rays is directed vertically through the patient onto the detector array.^{19,10} The scanning arm traverses the full length of the bed during radiation, producing a direct digital image in 10 seconds. The X-rays are adjustable from 60 to 160 kVp; no scanning equalisation¹ is used. There are 2 000 transverse pixels, with 14 bits of contrast resolution. The image is displayed on a 35 cm high-resolution monitor (Model M212H5S01; Image Systems) (Fig. 1), using a



Fig. 1. Components of the 'Modified Scannex' digital radiography unit, showing user console with viewing and operating display monitors (curved arrows). The patient bed (broad arrow), scanner housing (long arrow) and electronics cabinet (short arrow) are also seen.

ORIGINAL ARTICLES

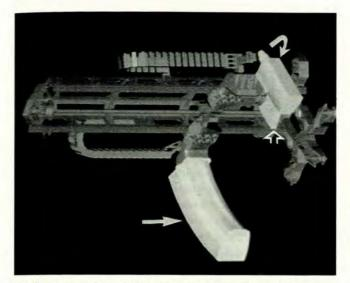

Fig. 2. Diagram of the X-ray tube housing (curved arrow), X-ray collimator (open arrow) and detector array (closed straight arrow) mounted on a C-arm.



Fig. 3. Unit after removal of patient bed and machine housing showing detector array (broad arrow), X-ray tube housing (small white arrow) and collimator (black arrow).

screen driver displaying 256 grey levels. Interactive trackball and menu controls permit window level and width adjustment, together with display of patient identification information.

METHOD

Detailed image quality testing and radiation dose measurement using standard medical physics equipment and techniques were undertaken.

A variety of clinical conditions in consenting patients were imaged by both conventional and digital radiography, with an emphasis on subtle pathology.¹¹ The user interface, image quality, diagnostic performance and potential impact on clinical protocols were evaluated. Images on the monitor were compared directly with conventional radiographic images by a radiologist (SJB) with 10 years of experience. Access to clinical information was permitted. Observations were recorded on both a case-by-case and feature-by-feature basis, and rated as worse than, equal to, or better than the conventional radiographs. As free-form observations were recorded, sensitivities¹² rather than receiver operating characteristic (ROC) curves¹³ were derived.

RESULTS

Medical physics

The overall radiation dose was very low, both in the direct beam and from scattered radiation. The mean entrance surface dose to the patient was 6.2 micro-Sieverts, approximately 3% (range 0.3 -13%) of the standard conventional dose. The mean dose to staff adjacent to the X-ray unit was 0.64 micro-Sieverts, 3% of that for conventional X-ray machines. Average effective doses for abdomen, skull and chest examinations were approximately 5% of those for conventional X-ray techniques. A mean of 1 and a maximum of 1.3 line-pairs per millimetre (lp/mm) were detectable.

Clinical evaluation

Both radiographic and medical staff found the unit easy to use after approximately 30 minutes of tuition. Image retrieval and manipulation were satisfactory, although the user interface was felt to require simplification.^{14,15}

A total of 65 trauma, medical and paediatric patients were evaluated between May 1996 and July 1997 (Table I). Patient ages ranged from 0 to 86 years, with a mean of 36 years. The average interval between conventional and digital imaging was 33 hours. However, only conventional and digital images taken within 10 hours were permitted for assessment of surgical emphysema and lung opacification, while for a pneumothorax the interval was required to be less than 5 hours. Alternatively, conventional images showing the pathological features both before and after the digital image were acceptable.



Gunshot wound	21	32.3%	
Stab wound	14	21.5%	
Motor vehicle accident	13	20.0%	
Fall	3	4.6%	
Blunt injury — other	2	3.1%	
Other conditions	12	18.5%	
Total	65	100.0%	

On a case-by-case basis, the digital machine performed as well as conventional radiography in 26 of 64 cases (40.6%), while in 1 case (1.6%) digital imaging was superior to conventional radiography (Table II).

Digital performance was equal to that of conventional radiographs in 67 of 156 (42.9%) specific pathological features, and in 20 (12.8%) it provided additional information compared with conventional imaging. The digital images allowed detection of 13 of 41 fractures (31.7%), 11 of 18 pneumothoraces (61.1%), 11 of 16 examples of surgical emphysema (68.8%) and 13 of 24 areas of lung opacification (54.2%). All haemothoraces were seen (Table II).

Image quality was subjectively rated as moderate. In view of the unfavourable rating of the digital images despite access to conventional images and clinical details, further image evaluation was not undertaken. Examples illustrating diagnostic issues are presented (Figs 4 - 8).

Digital image processing appeared subjectively beneficial, in particular unsharp-mask subtraction for fracture detection.^{1,16-18} The roles of image compression and picture archival were not specifically addressed.

DISCUSSION

Rapidly acquired, large-field digital radiographs of moderate quality combined with exceptionally low radiation dose to patients and staff were considered to be the most important advantages of the unit.¹⁹⁻²¹ The doses required were of the order of 6 to 10 micro-Sieverts. This is compared with typical effective dose equivalents (in micro-Sieverts) of 50 for chest, 1 400 for abdominal, 2 100 for lumbar spine and 7 700 for barium enema examinations.²²

The digital radiographic depiction of fractures,² pneumothoraces²³ and lung disease was judged clinically suboptimal in this study. Rib fractures that were readily visible on conventional radiographs were only detected in 5 of 13 instances (38.5%). Specific further areas of difficulty were the cervicothoracic junction, the lateral lumbar spine and the pelvis, where penetration was inadequate.²⁴ The lack of a horizontalbeam lateral view excluded lateral projections in patients who could not safely be rolled into a lateral decubitus position.

In addition, finer details that may lead to specific conditions being considered could not always be visualised.²⁵ In one case, degenerative shoulder joint changes could not be determined clearly, although the joint was seen to be abnormal. In 2 patients with bladder tumours, a subtle indentation of the bladder contour in one case and a papillary tumour configuration in the other could not be resolved on the digital images.

The lack of dedicated radiographic positioning on the digital equipment may have reduced the detectability of some features. The supine position used in all patients on this digital machine is known to reduce detection rates of pneumothorax,^{25,32} pleural fluid³³ and subphrenic air. However, differences in positioning may also have improved detection in some cases. Reporting from

	Disease present: conventional	True positive: digital	%	Binomial distribution	Digital additional	%	Total disease
Patients	64	26	40.6	1 1 1 2 C . 1	1	1.6	65
Specific features							
Fractures	41	13	31.7	0.014*	4	9.8	45
Rib fractures	13	5	38.5		2	15.4	15
Skull fractures	2	0	0.0	and the second second	0	0.0	2
Pneumothorax	18	11	61.1	0.239	2	11.1	20
Haemothorax	7	7	100.0	0.010*	0	0.0	7
Pneumomediastinum	3	2	66.7	-	1	33.3	4
Surgical emphysema	16	11	68.8	0.100	2	12.5	. 18
Extraluminal air	2	1	50.0		0	0.0	2
Opacification	24	13	54.2	0.460	3	12.5	27
Bullae	6	0	0.0	0.021*	0	0.0	6
Other	55	18	32.7	0.007*	9	16.4	64
Total	156	67	42.9	0.048*	20	12.8	176

ORIGINAL ARTICLES

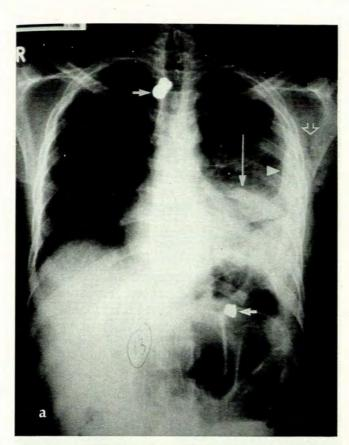

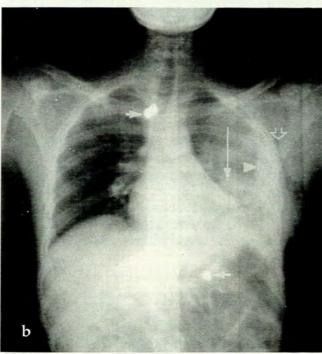

Fig. 4. Conventional (a) and digital (b) radiographs of a patient following a gunshot wound, showing bullets (short arrows), pleural fluid (arrowhead), lung opacification (long arrow) and surgical emphysema (open arrow). Vertical linear bands are due to a 'butting' artefact arising from the method of detector construction.

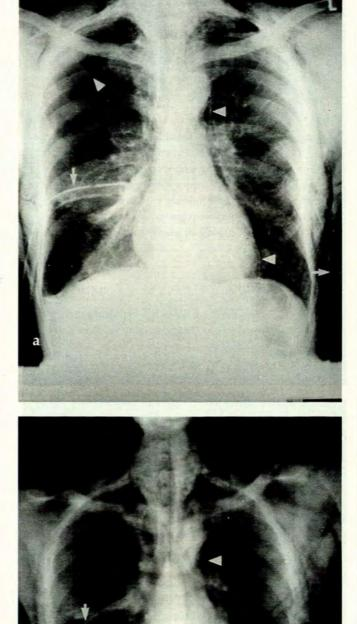

Fig. 5. Conventional (a) and digital (b) radiographs in a patient following a stab wound to the chest, showing pneumothoraces (arrowheads) and intercostal chest drains (short arrows), with the left misplaced in the subcutaneous tissues. Note that the right apical pneumothorax is not visible on the digital radiograph. Retrocardiac structures are better visualised on the digital image. Also present is extensive surgical emphysema.



1185



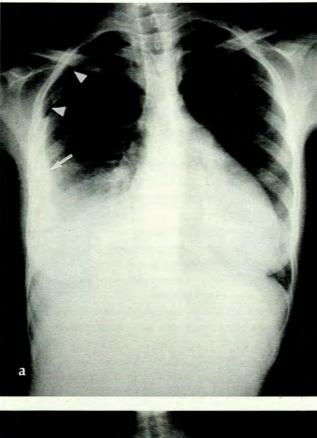

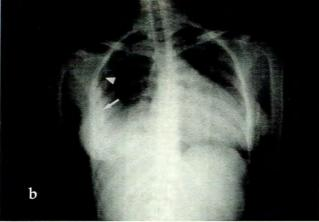

Fig. 6. Conventional (a) and digital (b) chest radiographs of a patient with a stab wound to the chest, clearly showing right-sided pleural fluid (short arrow) and pneumothorax (arrowheads).

monitors is also considered to impair accuracy.134-39

86

Although radiographic lesion conspicuity is difficult to define in technical terms, the study confirmed one of the initial theoretical concerns regarding lack of spatial resolution. With approximately 1 000 pixels used across the average chest, this is one-half of the 2 000 (or 2.5 line-pairs per mm) generally thought to be required.¹⁴⁰⁻⁴⁴ Conventional chest radiography captures information at 5 lp/mm or better;¹ conventional skeletal imaging can detect up to 12 lp/mm,² although these resolutions are in

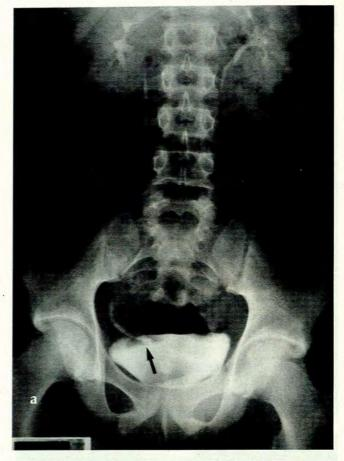

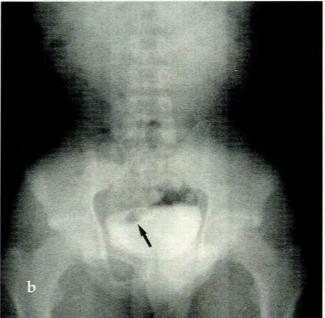

Fig. 7. Conventional (a) and digital (b) abdominal radiographs following intravenous pyelography, demonstrating a filling defect (arrow) at the right ureterovesical junction. Note the poorer demonstration of the pelvic bony detail on the digital image.

ORIGINAL ARTICLES



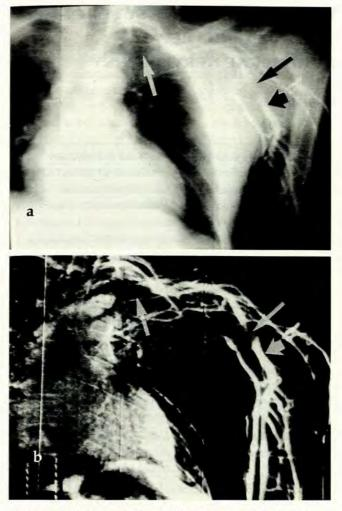

Fig. 8. Digital radiograph of upper limb venography before (a) and after (b) digital subtraction. Note the improved visualisation of the veins (broad arrow) and areas of venous obstruction (medium arrows) on the subtracted image (b).

excess of that required. An increase in radiation dose should improve image quality, although reduction in detector element size may also be needed.

Gas-filled structures such as the airways were well demonstrated. The machine was tolerant to large patient movements, which produced only slightly bowed appearances on the image.^{9,45}

The use of the unit for metallic foreign body detection (particularly for bullets, where the possibility of bullet migration or embolisation exists) and trauma triage was encouraging, potentially obviating multiple conventional radiographs. The same overview technique is possible with computed tomography scan localisation systems, although spatial resolution is less than 1 lp/mm.^{1,46} A role in screening may exist. Previous publications have proposed digital imaging in a trauma service,^{47,48} including an emphasis on dose reduction.⁴⁹ Two arteriograms and two venograms, including digital subtraction angiography, were of reasonable quality (Fig. 8). As the speed of movement of the scanning arm is coincidentally fairly close to that of a vascular contrast medium bolus, this could facilitate vascular applications. Practical difficulties include the lack of real-time visualisation and the timing of the scan.

CONCLUSION

The quality of the images produced on the 'Modified Scannex' digital X-ray machine is currently less than that required by some clinical imaging tasks. This low-dose and convenient digital radiology imaging system does appear suited to triage of patients with multiple injuries and/or gunshot wounds, allowing the more selective use of conventional radiographs. The technology is felt to have substantial promise that could lead to new, clinically relevant applications.

ADDENDUM

A wholly redesigned version of the machine, known as LODOX, has recently been commissioned at Groote Schuur Hospital for clinical evaluation. This is intended to meet the quality requirements of medical radiology at low radiation doses, and features selectable spatial resolution, high contrast resolution and the ability to acquire oblique or lateral projections.

The authors wish to thank the management of De Beers Consolidated Mines Limited for permission to publish this paper, and the management and staff of Groote Schuur Hospital and the University of Cape Town for permitting and undertaking the test work. Thanks to Dr Sedick Isaacs, Head of the Groote Schuur Hospital Medical Informatics Department, for statistical advice. Special recognition goes to the team of dedicated engineers and scientists at De Beers Diamond Research Laboratories who developed and modified the original Scannex machine.

References

- Goodman LR, Wilson CR, Foley WD. Digital radiography of the chest: promises and problems. AJR 1988; 150: 1241-1252.
- 2. Buckwalter KA, Braunstein EM. Digital skeletal radiography. AJR 1992; 158: 1071-1080.
- 3. Freedman MT, Artz DS. Digital radiography of the chest. Semin Roentgenol 1997; 32: 38-44.
- Oestmann JW, Prokop M, Schaefer CM, Galanski M. Hardware and software artifacts in storage phosphor radiography. *Radiographics* 1991; 11: 795-805.
- Bragg DG, Murray KA, Tripp D. Experiences with computed radiography: can we afford the cost? A/R 1997; 169: 935-941.
- Volpe JP, Storto ML, Andriole KP, Gamsu G. Artifacts in chest radiographs with a thirdgeneration computed radiography system. AJR 1996; 166: 653-657.
- Chotas HG, Floyd CE, Ravin CE. Memory artifact related to selenium-based digital radiography systems. Radiology 1997; 203: 881-883.
- Hughes JS, O'Riordan MC. Radiation Exposure of the UK Population —1993 Review. Chilton Didcot, Oxon.: National Radiological Protection Board, NRPB-R263, 1996.
- Tesic MM, Sones RA, Morgan DR. Single-slit digital radiography: some practical considerations AJR 1984; 142: 697-702.
- Sones RA, Lauro KL, Cattell CL. A detector for scanned projection radiography. Radiology 1990; 175: 553-559.
- Rockette HE, King JL, Medina JL, Eisen HB, Brown ML, Gur D. Imaging systems evaluation: effect of subtle cases on the design and analysis of receiver operating characteristic studies. AJR 1995; 165: 679-683.
- 12. Kushner DC, Cleveland RH, Herman TE, et al. Low-dose flying spot digital radiography of the



1187

chest: sensitivity studies. Radiology 1987; 163: 685-688.

13. Metz CE. ROC methodology in radiologic imaging. Invest Radiol 1986; 21: 720-733.

- 14. Stewart BK, Gillespy T, Spraggins TA, Dwyer SJ. Functionality of gray-scale display
- workstation hardware and software in clinical radiology. Radiographics 1994; 14: 657-669.
- Lou SL, Huang HK, Arenson RL. Workstation design. Image manipulation, image set handling, and display issues. *Radiol Clin North Am* 1996; 34: 525-544.
- Correa J, Souto M, Tahoces PG, et al. Digital chest radiography: comparison of unprocessed and processed images in the detection of solitary pulmonary nodules. Radiology 1995; 195: 253-258.
- Moore CJ, Eddleston B. Fast computer processing for tissue highlighting in computed tomographic cross-sectional imaging and digital scan projection radiography. Br J Radiol 1986; 59: 577-582.
- Prokop M, Galanski M, Oestmann JW, et al. Storage phosphor versus screen-film radiography: effect of varying exposure parameters and unsharp mask filtering on the detectability of cortical bone defects. Radiology 1990; 177: 109-113.
- Marshall NW, Faulkner K, Busch HP, Marsh DM, Pfenning H. An investigation into the radiation dose associated with different imaging systems for chest radiology. Br J Radiol 1994; 67: 353-359.
- Strotzer M, Gmeinwieser J, Volk M, et al. Clinical application of a flat-panel X-ray detector based on amorphous silicon technology: image quality and potential for radiation dose reduction in skeletal radiology. AJR 1998; 171: 23-27.
- Oppelt A. Possibilities for dose reduction with modern X-ray systems. Electromedica 1997; 66: 58-61.
- Robinson A, Griffiths C. Radiation protection and patient doses in diagnostic radiology. In: Grainger RG, Allison DJ, eds. Grainger and Allison's Diagnostic Radiology – A Textbook of Medical Imaging. 3rd ed. New York: Churchill Livingstone, 1997: 169-189.
- Elam EA, Rehm K, Hillman BJ, Maloney K, Fajardo LL, McNeill K. Efficacy of digital radiography for the detection of pneumothorax: comparison with conventional chest radiography. AJR 1992; 158: 509-514.
- Murphey MD, Quale JL, Martin NL, Bramble JM, Cook LT, Dwyer SJ. Computed radiography in musculoskeletal imaging: state of the art. AJR 1992; 158: 19-27.
- Fajardo LL, Hillman BJ, Pond GD, Carmody RF, Johnson JE, Ferrell WR. Detection of pneumothorax: comparison of digital and conventional chest imaging. AJR 1989; 152: 475-480.
- Kehler M, Albrechtsson U, Andresdottir A, Larusdottir H, Lundin A. Accuracy of digital radiography using stimulable phosphor for diagnosis of pneumothorax. *Acta Radiol* 1990; 31: 47-52.
- Morgan RA, Owens CM, Collins CD, Evans TW, Hansell DM. Detection of pneumothorax with lateral shoot-through digital radiography. *Clin Radiol* 1993; 48: 249-252.
- Carr JJ, Reed JC, Choplin RH, Pope TL, Case LD. Plain and computed radiography for detecting experimentally induced pneumothorax in cadavers: implications for detection in patients. *Radiology* 1992; 183: 193-199.
- Tocino IM, Miller MH, Fairfax WR. Distribution of pneumothorax in the supine and semirecumbent critically ill adult. AJR 1985; 144: 901-905.
- 30. Gordon R. The deep sulcus sign. Radiology 1980; 136: 25-27.
- 31. Ziter FMH, Westcott JL. Supine subpulmonary pneumothorax. A/R 1981; 137: 699-701.
- Cummin ARC, Smith MJ, Wilson AG. Pneumothorax in the supine patient. BMJ 1987; 295: 591-592.
- Hehir MD, Hollands MJ, Deane SA. The accuracy of the first chest X-ray in the trauma patient. Aust N Z J Surg 1990; 60: 529-532.
- Thaete FL, Fuhrman CR, Oliver JH, et al. Digital radiography and conventional imaging of the chest: a comparison of observer performance. AJR 1994; 162: 575-581.
- MacMahon H, Metz CE, Doi K, Kim T, Giger ML, Chan HP. Digital chest radiography: effect on diagnostic accuracy of hard copy, conventional video, and reversed gray scale video display formats. *Radiology* 1988; 168: 669-673.
- Anenson RL, Chakraborty DP, Seshadri SB, Kundel HL. The digital imaging workstation. Radiology 1990; 176: 303-315.
- Dawood RM, Craig JOMC, Todd-Pokrapek A, et al. Clinical diagnosis from digital displays: results and conclusions from the St Mary's evaluation project. Br J Radiol 1994; 67: 1-10.
- Otto D, Bernhardt TM, Rapp-Bernhardt U, Ludwig K, Kastner A, Liehr UB, Dohring W. Subtle pulmonary abnormalites: detection on monitors with varying spatial resolutions and maximum luminance levels compared with detection on storage phosphor radiographic hard copies. *Radiology* 1996; 207: 237-242.
- Wilson AJ, Hodge JC. Digitized radiographs in skeletal trauma: a performance comparison between a digital workstation and the original film images. *Radiology* 1995; 196: 565-568.
- Seeley GW, Fisher HD, Stempski MO, Borgstrom M, Bjelland J, Capp MP. Total digital radiology department: spatial resolution requirements. AJR 1987; 148: 421-426.
- Hayrapetian A, Aberle DR, Huang HK, et al. Comparison of 2048-line digital display formats and conventional radiographs: An ROC study. AJR 1989; 152: 1113-1118.
- MacMahon H, Vyborny CJ, Metz CE, Doi K, Sabeti V, Solomon SL. Digital radiography of subtle pulmonary abnormalities: an ROC study of the effect of pixel size on observer performance. Radiology 1986; 158: 21-26.
- Fraser RG, Sanders C, Barnes GT, et al. Digital imaging of the chest. Radiology 1989; 171: 297-307.
 Cox GG, Cook LT, McMillan JH, Rosenthal SJ, Dwyer SJ. Chest radiography: comparison of
- high-resolution digital displays with conventional and digital film. *Radiology* 1990; **176**: 771-776. 45. Brody AS, Saks BJ, Field DR, Skinner SR, Capra RE. Artifacts seen during CT pelvimetry:
- implications for digital systems with scanning beams. Radiology 1986; 160: 269-271.
 Wiesen EJ, Crass JR, Bellon EM, Ashmead GG, Cohen AM. Improvement in CT pelvimetry.
- Wiesen EJ, Crass JK, Beiton EM, Ashmead GG, Cohen Adv. Improvement in C1 pervimetry. Radiology 1991; 178: 259-262.
- Templeton AW, Dwyer SJ, Cox GG, et al. A digital radiology imaging system: description and clinical evaluation. AJR 1987; 149: 847-851.
- Vandemark RM, Fay ME, Porter FR, Johnson GA. Digital image-intensifier radiography at a level 1 trauma center. AJR 1997; 168: 944-946.
- Curtis DJ, Ayella RJ, Whitley J, Moser RP, Rugh KS. Digital radiology in trauma using smalldose exposure. *Radiology* 1979; 132: 587-591.

Accepted 19 Sep 1999.

November 1999, Vol. 89, No. 11 SAMJ

88