

# **Echocardiography in helping to determine the Causes of Pericardial Effusion in the Sudanese patients**

M S Alkhalifa<sup>1</sup>, Maha Elnima<sup>2</sup>, S A Ismaeel<sup>3</sup>

#### **Abstract:**

Pericardial disease is not uncommon in Sudan and the etiology may impose a diagnostic problem.

The aim of this study is to determine the etiology of isolated pericardial effusion and to assess the usefulness of the echocardiographic features of the effusion in helping to determine the etiology.



### **Patients and Methods:**

This is an observational cross-sectional prospective study done from Jan. 2002 to Aug. 2003. Fifty one patients were collected from four centers in Khartoum State. Chest X-ray, Echocardiogram and ECG were done for all patients. Pericardiocentesis was done for 35 patients [68.6%]. Specific investigations for the etiological diagnosis were done when appropriate.

### **Results and Conclusion:**

Male to female ratio was 1.3:1. The age ranged between 4 and 80 years with 68% of patients in the age group 11-40 years.

Forty one Patients [82%] were referred with a correct diagnosis of pericardial effusion. The etiology was evident clinically or by specific investigation in 31 patients [61%] and 20 patients [39%] needed pericardiocentesis.

The common etiologies were tuberculosis, malignancies, rheumatological, idiopathic and bacterial infection consecutively.

The result showed useful echo features to differentiate between tuberculous, occult malignancy and idiopathic etiologies. Thickened Effusion, fibrin strands and shaggy pericardium are suggestive of tuberculosis while thickened Effusion without fibrin strands or shaggy pericardium makes malignancy a competitive diagnosis and the thin appearance of the effusion with shaggy pericardium and no fibrin strands goes more with idiopathic effusion while the features of massive effusion, tamponade or the hemorrhagic appearance of the fluid although common in these three etiologies has no much differential value.

**Key words:** Tuberculous, malignant and idiopathic effusions, thickened appearance, fibrin strands, Shaggy pericardium

rimary pericardial effusion is not rare and may be suspected in any patient with unexplained chest pain, dyspnoea or cough, especially in the presence of pericardial friction rub, increased cardiac dullness and/or muffled heart sounds<sup>1-8</sup>.

- 1. Prof of Medicine. Omdurman Islamic Universty. Sudan.
- 2. Consultant physician Ministry of Health.
- 3. Prof of Medicine Khartoum University. Khartoum Sudan

The plain chest radiograph and electrocardiogram (ECG) may add to the diagnosis <sup>9-12</sup>.

The most sensitive, rapid and widely used technique for detecting pericardial effusion is Echocardiography. M-mode echocardiography appears to be sensitive in detecting as little as 20ml of pericardial fluid but few studies evaluated the role of the echocardiographic features of the pericardial effusion in helping in the etiological diagnosis<sup>1, 7, 13-15</sup>.

The etiological diagnosis may be evident clinically or by specific investigations but in some patients pericardial fluid analysis or even a pericardial biopsy may be needed. On the other hand knowing an etiological condition of pericardial effusion in a patient may give a clue to it as the cause of the patient's cardiac symptoms and/or signs <sup>16-18</sup>.

The dilemma arises when the etiology is not obvious clinically or by special investigations. This is specially encountered when one want to differentiate between tuberculous, occult malignancy and idiopathic causes<sup>1, 4, 6, 7</sup>.

# Objective:

The objective of this study is to identify the causes of isolated pericardial effusion in the Sudanese patients and to assess the usefulness of the echocardiographic features of the effusion in helping to determine the etiology.

# Patients and methods:

This is an observational, prospective, cross-sectional study, performed in El Shaab teaching hospital Khartoum Sudan. The patients were referred from four centers in Khartoum state, in the period from January 2002 to August 2003. Fifty one patients were studied.

The inclusive criteria were patients with pericardial effusion and no other primary cardiac problem. Patients with pericardial effusion due to a primary cardiac problem or as part of a generalized edema were not included. Data were collected including history, general and full cardiovascular assessments. Investigations included electrocardiogram, chest roentgenogram and echocardiography for all patients.

The Echo characteristics were defined as follows:

The size of the Effusion was categorized by measuring the fluid strip as small when it is less than 10 mm, moderate-sized when it is 10 to 15 mm and large when it is more than 15 mm.

Tamponade was defined by early diastolic right atrial and/or ventricular collapse or dipping. Thickened Effusion was diagnosed when the pericardial fluid appears as

spontaneous contrast with the normal echo density [Fig1].

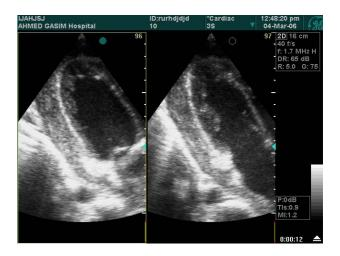

Fig1: Thickened Appearance of the Pericardial Effusion

Shaggy pericardium was considered when there is speckled appearance of the visceral pericardium.

Fibrin strands appears as freely floating strands radiating from one or both layers of the pericardium into the pericardial space [Fig2].

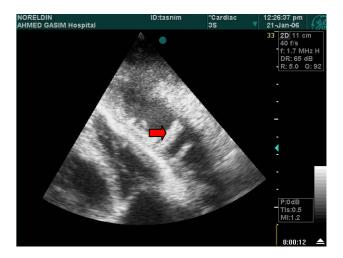

Figure 2: Fibrin Strands == Arrow head ==

Pericardiocentesis was performed safely in 35 patients, in 15 of them for both therapeutic and diagnostic purpose, in further 15 mainly for therapeutic goal, while it was done primarily for diagnostic information in five patients. All the samples were sent for

biochemical, microscopical, microbiological and cytological analysis.

Investigations to determine the etiology included ESR, blood urea and Mantoux test which were done for all patients. Sputum for AAFB, serum albumin, rheumatological studies and other special investigations were done when relevant.

Tuberculous etiology was diagnosed on the basis of most of the following features: clinical picture, the presence of pulmonary tuberculosis, strongly positive Mantoux test, pericardial fluid analysis and strict therapeutic trial with anti tuberculous drugs with no steroids or anti failure drugs added and the demonstration of a good clinical, biochemical, radiological and Echo response. Malignant effusion was diagnosed by a positive cytology of the pericardial fluid or the presence of a primary focus and no positive clue for other etiology. The diagnosis of idiopathic etiology was based on the clinical picture, the pericardial fluid analysis including serology and exclusion of other etiologies.

The data were analyzed using statistical package of social sciences [SPSS] program. Significance testing of difference between proportions was conducted using the Chi-square test where applicable, adjusted by Pearson's or Fisher's exact test, depending on the number of observations, with a value corresponding to p <0.05 for significance unless otherwise stated.

# Results

In this study the number of patients was 51, 22 were females with female to male ratio of 1:1.3.

The age ranged from four to 80 years, with mean age  $\pm SD$  of  $34.2\pm 17.2$  years . 68% of the patients were in the age group 11-40 years.

Forty one patients [82%] were referred with a correct diagnosis of pericardial effusion on the basis of the clinical, CXR and ECG findings while the rest were detected by Echo. Shortness of breathing, cough, chest pain,

increased pericardial dullness, muffled heart sounds, enlarged cardiac shadow in CXR and low voltage ECG, were the most common presenting features.

The most frequent Echo features of the pericardial effusion were thickened appearance, massive effusion and signs of tamponade.

The common etiology was tuberculosis [table1]

Table1: Etiology of the Effusion:

Etiology	No. of patients[%]
Tuberculous	15 [29.4]
Malignant	9[17.6]
Rheumatological	7[13.7]
Idiopathic	6[11.8]
Bacterial	5[9.8]
Uraemic	4[7.9]
Others	5[9.8]
Total	51[100]

The sensitivity of the Echo characteristics in relation to the etiology showed tuberculosis to be the commonest cause of massive effusion, tamponade and thickened fluid appearance. Fibrin strands were found mainly with tuberculosis [80%]. The shaggy pericardium was associated with tuberculous, idiopathic, and bacterial etiologies [table2].

Pericardiocentesis was done safely for 35patients [68.6%]. Macroscopically the fluid was haemorrhagic in 14 patients (40%), serous in 17 patients (48.6%), and purulent in four patients (11.4%). Cytology for malignant cells was positive in six patients [75%], out of the eight patients with malignant etiology who had pericardiocentesis.

The Echo characteristics of the pericardial effusion were helpful to differentiate between the tuberculous, malignant and idiopathic etiologies [table3] and [Fig 3].

Table 2: Etiology versus echo characteristics of the effusion

	Thick Fluid	ened	Fibrin Strands		Shaggy Pericardium		Massive Effusion		Signs of Tamponade	
Etiology	NO	%	NO	%	NO	%	NO	%	NO	%
Tuberculous	14	50	8	80	5	50	10	39	7	41
Bacterial	5	17.8	1	10	2	20	2	7.8	0	0
Malignant	5	17.8	0	0	0	0	5	19.5	4	23.6
Idiopathic	0	0	0	0	3	30	3	11.7	2	11.8
Rheumatological	1	3.6	0	0	0	0	4	15.6	1	5.9
Uraemic	1	3.6	0	0	0	0	0	0	2	11.8
Others	2	7.2	1	10	0	0	2	7.8	1	5.9
Total	28	100	10	100	10	100	26	100	17	100

Table 3: Relationship between the Etiology and the Echo features and the macroscopic appearance of the effusion:

Echo feature	Tuberculous (N=15)			Mali	gnant (N	=9)	Idiopathic (N=6)		
	No.	%	P	No.	%	P	No.	%	P
Fibrin strands	8	53.3%	< 0.001	0	0%	0.03	0	0%	0.09
Shaggy pericardium	5	33.3%	0.11	0	0%	0.03	3	50%	0.04
Thick fluid	14	93.3%	< 0.001	5	55.5%	0.4	0	0%	< 0.001
Signs of tamponade	7	46.7%	0.19	4	44.4%	0.44	2	33.3%	1.00
Massive effusion	10	66.6%	0.36	5	55.5%	0.6	3	50%	0.4
Bloody effusion	4	27%	0.29	6	66.6%	0.04	2	33%	0.4

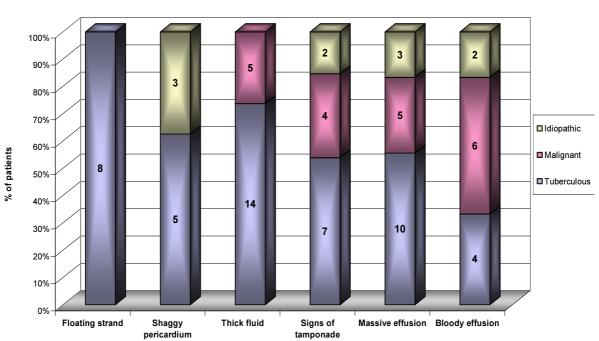

Relationship between Etiology of Pericardium effusion and Echo findings & macroscopic appearance (N=51)

## Fig 3: Etiology and echo findings of effusion.

#### **Disscusion:**

The age, sex and clinical picture in our study are agreeing with many large international studies with a slight male preponderance and a wide age range. The slight difference in the mean age and in the frequency of the clinical symptoms and signs between these studies may be a reflection of the difference in the etiology in the different areas <sup>19-29</sup>.

In our study, the commonest cause was tuberculosis (29.4%). This goes with the studies of Vithalani, in India, and Asir group, in Saudi Arabia, who found tuberculosis as the commonest cause of effusion accounting for 48% and 17% of the cases respectively. This high frequency of tuberculosis in these studies probably reflects the high incidence of tuberculosis in these areas<sup>22,  $\overline{2}3$ </sup>. In the west and in Hong Kong, malignancy was the commonest cause, affecting 40% to 80% of the patients, while in our study malignancy was second to tuberculosis while in Spain and Turkey Idiopathic effusion was found to be the cause in 73% of patients, which is different from our results<sup>25, 28.</sup>

We found tuberculosis the commonest cause of massive effusion and tamponade this was followed by malignancy. Asir study found tamponade secondary to tuberculous in 40%. Guberman et al in USA, found that malignancy was the commonest cause of tamponade (32 %).From these studies it seems that there is no specific correlation between the etiology and massive effusion or tamponade<sup>23,24</sup>. Haemorrhagic effusion was strongly associated malignant, but to a lesser extent with tuberculous, uraemic, and idiopathic effusions [table 3]. In the literature bloody effusion was very common among cases of malignant, tuberculous and uraemic etiologies<sup>23, 24</sup>

Interestingly in this study three out of four patients who had malignant pericardial effusion as the first manifestation of metastatic adenocarcinoma of the lung had tamponade. This goes with some reports in literature<sup>30, 31</sup>.

In our study there was a strong positive correlation between the thickened appearance of the fluid and tuberculous

etiology [P 0.001] but it was also seen in 55% of the malignant cases which makes this feature not highly specific for tuberculosis. This Echo feature was not mentioned in the literature. A strong negative correlation [p<0.001] between the thickened appearance of the fluid and idiopathic etiology was also noted. The feature of fibrin strands was strongly correlated with tuberculosis [P <0.001] and specific for it, as it was negative for both malignant and idiopathic etiologies [P < 0.001] but it has low sensitivity as it was detected in only 53% of the tuberculous patients. The shaggy pericardium correlated with the idiopathic [P <0.04] and tuberculous [P 0.1] etiologies and was negative for malignancy but again it is rather insensitive sign [detected in 50%, of the idiopathic and 33% of the tuberculous cases]. These signs seem to be inflammatory and the fibrin strands related to the bacterial infections [acute and chronic] while the shaggy pericardium incorporates the viral infections as well. In George study they found fibrin strands, exudative coating and deposits i.e. shaggy appearance were more common in tuberculous than idiopathic pericardial effusion<sup>32</sup>.

The signs of tamponade and massive effusion were common for these three etiologies and showed no significant correlation to any of them. The haemorrhagic appearance of the pericardial fluid correlated with malignancy [P <0.04] and again although the P value was not significant for both tuberculous and the idiopathic etiologies this feature was seen in 27% of the tuberculous and 33% of the idiopathic cases which makes it of no great value as a differential sign.

Fluid analysis in this study gave a high yield of positive results in malignant etiology.

So in essence, for the Echo features, tuberculous effusion was associated with the thickened appearance and the inflammatory signs of fibrin strands and shaggy pericardium while the thickened appearance without the inflammatory signs makes malignancy a competitive diagnosis.

The lack of the thickened appearance and/or the fibrin strands with the presence of the shaggy appearance goes more with the idiopathic effusion. These results go with Sagrista and Sauleda study who concluded that massive effusion and/or tamponade without inflammatory signs is associated with malignant effusion<sup>25</sup>.

# **Conclusion:**

The clinical diagnosis of pericardial effusion is not difficult, if considered and echocardiography can readily reveal the undiagnosed patients and add useful information regarding the etiology and the presence of tamponade.

The common etiology was tuberculosis, followed by malignancy, rheumatological, idiopathic, bacterial and uraemic respectively

Although the sample size was relatively small there were significant echo correlates for the etiology i.e. the thickened appearance, the fibrin strands and the shaggy pericardium which were helpful differentiating tuberculous from malignant and idiopathic etiologies. The signs tamponade. massive effusion and haemorrhagic appearance although common for these three etiologies, were not helpful as differential signs. Further studies were needed to support the significance of the thickened effusion, the fibrin strands and the shaggy pericardium as predictors to the etiology.

#### References:

- 1. Daves ML. Shadows of the heart. In: Cardiac Roentgenology.  $1^{\rm st}$  ed. Chicago: Year Book Medical Publishers Inc.; 1981. p. 467-473.
- 2. Goldberger E. Diseases of the pericardium. In: Essentials of Clinical Cardiology.1 $^{\rm st}$  ed. Philadelphia: Lippincott Company; 1990. p. 312-324.
- 3. Hampton JR. Infective endocarditis and other infection. In: Integrated Clinical Science: Cardiovascular Disease. London: William Heinemamm Medical Books; 1985.p. 246 247.

- 4. Guyton CA. The body fluid and kidneys .In: Textbook of Medical Physiology.6<sup>th</sup> ed. Philadelphia: W.B, Saunders company; 1981.p.339.
- 5. Kumar v, Cotran RS, Robbins L. The heart. In: Robbins' Basic Pathology.  $7^{\rm th}$  ed. Philadelphia; W.B. Saunders; 2003.p. 393 394.
- 6. Williams PL, Warwick R. Angiology. In: Gray's Anatomy.  $36^{th}$ ed. Edinburgh: Churchill Livingstone; 1986.p. 634-635.
- 7. Underwood JCE. Cardiovascular System. In : General and systemic Pathology. 2<sup>nd</sup> ed. Edinburgh : Churchill Livingstone; 1997. p. 651 352.
- 8. Armstrong P, Wastie ML . Cardiovascular System. In : Diagnostic Imaging .4th ed. Oxford : Blackwell Science Ltd; 1998. p. 116-118.
- 9. Marinella MA . Electrocardiographic Manifestation and Differential Diagnosis of Acute Pericarditis. www.aafp.org/afp/980215 ap/marinell.html.
- 10. Goldman MJ. Miscellaneous Abnormal Electrocardiographic pattern. In : Principles of clinical Electrocardiography. Los Angelos; Lange Medical Publication; 1986.P. 300 397.
- 11. Fouci AS, Braunwald E, Isselbacher KJ et al. Pericardial Disease In . Harrison's Principles of Internal Medicine. 14<sup>th</sup> Ed. New York: McGraw Hill Health Professions Division; 1998. p. 1334 1341.
- 12. Blaivas M. Incidence of Pericardial Effusion in Patients Presenting to the Emergency Department with Unexplained Dyspnoea. Academic Emergency medicine 2001; 8: 1143-1146.
- 13. Fernandes F , Ianni BM , Arteaga E et al. Value of pericardial biopsy in the etiologic diagnosis of pericardial diseases . Arq Bras Cardio 1998 ; 70: 393-395.
- 14. ChiaBL, Choo M, Tan A, et al. Echocardiographic abnormalities in tuberculous pericardial effusion. Am Heart J 1984;107:1034-5. [Medline]
- 15. Liu PY, Li yh, Tsai WC, et al, Usefulness of intrapericardial abnormalities in the diagnosis of tuberculous pericardial effusion. Am J Cardiol 2001;87:1133-5. [Cross Ref] [Medline].
- 16. Aghababian RV. Pericardial Diseases. In : Emergency Management of Cardiovascular Disease. 1st ed. Boston: Butterworth Heinemann ; 1994. p. 217 238.
- 17. Millair A, Wurtz A , de Groote P et al Malignant pericardial effusion: usefulness of pericardioscopy. Am Heart J 1992; 124: 1030-1034.
- 18. Oh KY , Shimizcc M, Edwards WD et al. Surgical pathology of the parietal pericardium : a study of 344 Cases ( 1993-1999). Cardio Vasc Pathol 2001 ; 10: 157-68.

- 19. Merce J, Sagrista-Sauleda J, Permanyer Miralda G, et al. Pericardial effusion in the elderly: A different disease? Rev Esp cardiol 2000; 53: 1432-1436.
- 20. Tsang TS, Barnes ME, Gersh BJ et al. Outcomes of clinically significant idiopathic pericardial effusion requiring intervention. Am J Cardiol 2003; 91: 704-707.
- 21. Campione A, Cacchiavelli M, Ghiribelli C et al. Which treatment in pericardial effusion? J cardio Vasc Surg (Torino) 2002; 43: 735-739.
- 22. Vithalani GK . A study of 40 cases of pericardial effusion. Indian Journal of Tuberculosis 1992; 39: 128 129.
- 23. Cheema MA, Gholib MB, Shatoor AS et al. Pattern of Pericardial Disease in the Asir Region of Saudi Arabia.www.kfshrc.edu.da/annals/192/98-166.html.
- 24. Guberman BA, Fowler No, Engel PJ et al. Cardiac tamponade in medical patients. Circulation 1981; 64: 633-640.
- 25. Sagrista Sauleda J, Merce J, Permanyer- Miralaa G, et al. Clinical clues to the causes of large pericardial effusions. Am J Med 2000 Aug l; 109(2): 95 101.
- 26. Mok GC, Menhamen S. large pericardial effusions of inflammatory origin in childhood. Cardiol Young 2003; 13: 131-136.
- 27. Noureddine M, Bennis A, Raquim S et al. [Cardiovascular abnormalities of antiphospholipid antibody syndrome][French].Arch Mal Coeur Vaiss 2003;96:324–331.
- 28. Komsuoglu B, Goldeli O, Kulan K et al. Tuberculous pericarditis in north-east Turkey: An echocardidographic study. Acta Cardiol 1994; 49: 157 163.
- 29. Barakovic B, A bdovic E , et al. Echocardiography as a diagnostic method for pericardial effusion. Proceeding of the  $2^{\rm nd}$  congress of cardiology and angiology of Bosnia and Herzegovina, 2001 Jun 30 Jul 2 ; Sarajevo. Bosnia and Herzegovina .
- 30. Balghith M , Taylor DA , jugdutt Bl . Cardiac tamponade as the first clinical manifestation of metastatic adenocarcinoma of the lung. Can J Cardiol 2000; 16: 925-927.
- 31. El Allaf F , Buretta R , Pierard L et al. Cardiac tamponade as the first manifestation of cardiothoracic malignancy : a study of 10 cases . Eur Heart J 1986 ; 7 : 247-253.
- 32. S George, A L Salama, B Uthaman et al. Echocardiography in differentiating tuberculous from chronic idiopathic pericardial effusion. Heart 2004;90:1338-1339.